# VISCERAL MANIPULATION |

#### REVISED EDITION



Jean-Pierre Barral

# VISCERAL MANIPULATION |

### REVISED EDITION

In this BOOK, Jean-Pierre Barrai. further develops the concepts, techniques, and approaches first described in his pioneering work *Visceral Manipulation*. While that text focused on the fundamental anatomical and physiological background of this approach to treatment, along with the basic manipulative techniques, *Visceral Manipulation II* is centered around clinical signs, diagnostic methods, emotional connections, and more advanced techniques.

The first chapter introduces the concept of lesional chains and reflexogenic zones that are crucial to the litilization of visceral approaches in the context of osteopathy. There is an indepth discussion of such unique diagnostic methods as general and local listening, proper uses of the Adson-Wright and other orthopedic tests, the relationship between the emotions and the organs, techniques for restoring proper visceral viscoelasticity, and strategies for treatment, including some special problems associated with manipulation in children.

Other chapters discuss such structures as the peritoneum, spleen, and pancreas that were not covered in *Visceral Manipulation*. There are also discussions of the gastroesophageal junction, stomach and duodenum, liver, gallbladder and bile ducts, jejunoileum and colon, and kidneys. Each of these chapters complements and expands upon those in the first book by providing fresh and more detailed perspectives on important aspects of using visceral manipulation in the clinic.

In this revised edition, all of the illustrations have been updated, photographs have been added, and the text revised to more closely follow Jean-Pierre Barral's present approach to visceral manipulation. New techniques are introduced, and background

information provided on such topics as the relationship of the different organs to the emotions.

Visceral Manipulation II is an important book for all practitioners who wish to advance their skills in visceral manipulation.

"It is such a relief to finally find works on alternative approaches to medicine written by and for scientifically-oriented minds. The language is beautiful, clear and to the point."

— Massage

#### ABOUT THE AUTHOR

Jean-Pierre Barral, D.O. (U.K.) is a graduate of the European School of Osteopathy in Maidstone, England. A distinguished clinician in his native France, and a world-renowned teacher, he has authored and contributed to many osteopathic textbooks. His published works in English include Visceral Manipulation, Visceral Manipulation II, The Thorax, Urogenital Manipulation, Manual Thermal Diagnosis, Trauma: An Osteopathic Approach, and Visceral Manipulation: The DVD.

Cover illustration by A. Chapuis, based on a photograph by P.F. Couderc.

#### EASTLAND PRESS

Seattle



Copyrighted Material

### Visceral Manipulation II

REVISED EDITION

# Visceral Manipulation II

#### REVISED EDITION

JEAN-PIERRE BARRAL

EASTLAND PRESS • SEATTLE

Originally published as Manipulations viscerales (II), Maloine (Paris), 1987, 2004

English language edition © 1989, 2007 by Eastland Press, Inc.
P.O. Box 99749
Seattle, WA 98139, USA
www.eastlandpress.com

All rights reserved. No part of this book may be reproduced or transmitted in any form or by any means, electronic or mechanical, including photocopying, recording, or by any information storage and retrieval system, without the prior written permission of the publisher, except where permitted by law.

Library of Congress Control Number: 2007931139

ISBN: 978-0939616-61-9

Printed in the United States of America

Edited by Stephen Anderson, Ph.D.; Daniel Bensky, D.O.; and Allan Kaplan
Translated by Regine MacKenzie
Photographs by Susanne Kracke
Illustrations by Gerda Raichle

2 4 6 8 10 9 7 5 3

Book design by Gary Niemeier

### **Table of Contents**

Preface ... vii

```
CHAPTER ONE: Introduction ... 1
CHAPTER TWO: The Peritoneum and Greater Omentum ... 31
CHAPTER THREE: The Gastroesophageal Junction ... 41
CHAPTER FOUR: The Stomach and Duodenum ... 57
CHAPTER FIVE: The Liver ... 79
CHAPTER SIX: The Gallbladder and Bile Ducts ... 107
CHAPTER SEVEN: The Pancreas and the Spleen ... 127
CHAPTER EIGHT: The Jejunoileum and Colon ... 147
CHAPTER NINE: The Kidneys ... 173

Bibliography ... 201
List of Illustrations ... 203
Index ... 207
```

### Preface

**AS THE TITLE** *Visceral Manipulation II* indicates, this book is the second book on this subject and not a recapitulation of *Visceral Manipulation I*. This is not a slightly rewritten copy intended to make sure that the osteopathic publishing houses are kept busy. Indeed, we have something else in mind.

The first book was dedicated especially to the articular physiology of the viscera: mobility tests, motility tests, basic anatomical landmarks, as well as direct and indirect manipulation techniques. This book is centered around clinical signs and diagnostic methods (medical diagnosis associated with osteopathic diagnosis, indications, contraindications, and differential diagnosis). We also described several maneuvers that we were able to refine or develop due to our clinical experience.

As is our habit, we have moved away from pure theory and only addressed the clinical aspects and practical application of visceral manipulation. This profession is a difficult one and manual apprenticeship is long and thankless at the beginning. But, oh, how joyful the moment when there are first signs of improvement and relief in a patient! And the joy of balancing the spirit with your hands (as a practitioner) as these hands obey your intentions. This book is designed to help the reader more quickly realize these practical applications.

In this book, we have not included any basic anatomical landmarks or articular physiologies. We assume that the reader has the anatomical knowledge necessary and that he or she has assimilated the first book in order to approach this book, which is intended for experienced/certified practitioners. However, we will mention a few basic physiological facts, which may help clarify the dysfunction of an organ and its therapeutic application. We have described these in the context of some specific disorders to underline their effects on a major visceral problem. There are frequent occurrences of relatively minor underlying physiologies affecting functional pathologies. You as a reader have to be aware of the fact that some serious diseases may be hidden behind insignificant clinical indications.

We also should not forget that we have a responsibility toward our patients, which should motivate us to work more and study harder every day. We may be lauded for our successes and forgiven for our various failures, but there is no excuse for letting a serious disorder go by unnoticed during diagnosis. Acute lumbar pain, for example, is sometimes due to other causes than just mechanical problems. They often mirror a visceral pathology. We have to see beyond the simple mechanical problem and possibly direct the patient toward other medical professionals. Let

us all work towards being fluent in the language of modern medicine and towards recognizing the amazing progress it is constantly undergoing. It is important that osteopathy becomes a part of the medical field and we have to earn this status.

We emphasize that you should recognize major signs as we all may see patients with serious diseases wander into our practices. We need to be able to give an early diagnosis, which can change a patient's attitude from "condemned" to "hopeful." Intestinal pathologies are a prime example.

Currently, we practice manipulations of the sacro-coccygeal joint and the cervix via the rectal route; and *more than 50% of all rectal cancers are located in an area that is accessible via the index finger.* These cancers account for about 10% of all gastrointestinal cancers. Additionally, through tactile exam of the rectal area, you can feel the size and firmness of the prostate. *A hard and fibrous prostate has to be a part of every medical check-up.* By this I mean that it is not enough to manipulate two bony areas while ignoring the surrounding region.

Often, serious disorders are found when they are already deeply rooted in the body and have damaged the system. Before this organic period there is a functional period where there are subjective signs that you need to be able to recognize. Doctors often give up on these sick people and relegate their problem to the large family of psychiatric disorders. Our clinical experience has showed us that it is prudent not to immediately accept such a diagnosis. We have seen numerous cases, where these patients have developed a serious illness after suffering through several years of pain, which the doctors have disregarded.

Certain labels seem to be geared more toward removing any guilt from the practitioner than actually helping understand the patients' problems. We have described a number of symptoms predictive of serious latent illnesses. As a general rule, let us stay alert and watchful and let us guard against hasty diagnoses.

That said, our profession is a difficult one and we constantly fight a battle between practitioners that rely almost solely on their practical experience and those that just rely more on their intellectual knowledge. We don't have an easy answer for this problem, other than the fact that the more manually oriented practitioners should read more and that the intellectuals do more hands-on work in order that both types benefit their patients.

The medical field is constantly evolving and we are pleasantly surprised by the fact that mainstream doctors speak more and more of the ill patient rather than just of the illness. It is our obligation to be visible in the medical culture and environment so that we can show where we are deficient and still affirm our specific role in the field. Osteopathic medicine helps and brings relief and must continue to exist and thrive according to its original concept: Anatomy at the service of the hand, and the hand at the service of the patient.

Mainstream medicine is not the only medicine and patients have a need for all those alternative branches that can assist them. It should not be up to medical doctors to decide who belongs and who does not; the patient is the only one who should decide that.



#### **CHAPTER 1**

### Introduction

#### CHAPTER CONTENTS

Lesional Chains 3
Excretion/Secretion 4
Pressures 4
Reflexogenic Zones ··· 5
Peripheral Nerves ··· 6
Diagnostic Tests and Methods 6
General Listening 6
Diagnostic angle ··· 7
Inhibition points 7
Completing the general listening 8
General listening: patient standing 8
General listening: patient seated (1st method) 9
General listening: patient seated (2nd method) 9
Local Listening · · · 10
Adson-Wright Test ••• 13
Completing the Adson-Wright test 15
Blood Pressure ··· 15
Causes of unequal blood pressure · · · 15
Hypertension 16
Hypotension · · · 16

#### CHAPTER 1 / INTRODUCTION

Lasègue Test ··· 16
Glenohumeral Articulation Test 17
Manual Thermal Evaluation 18
Radiography · · · 18
Recoil ··· 19
Our Responsibility in Diagnosis 20
Treatment 20
Recoil · · · 20
Induction ··· 21
Local induction · · · 21
General induction 21
Relationship between Organs and Emotions 22
Emotional Listening · · · 22
General emotional listening 22
Local emotional listening 23
Emotional Induction ··· 23
Cranio-visceral Relationships 23
Techniques for Visceral Viscoelasticity 24
Treatment Strategy 25
Treatment of Children · · · 26
Jacques-Marie Michallet's Research · · · 27
Recommendations 28

### 1 / Introduction

I WILL PRESUME at the outset that the reader is familiar with the earlier book (Visceral Manipulation) by myself and Pierre Mercier, and will therefore not explain in detail the essential concepts of mobility, motility, listening, induction, etc. I would, however, like to clarify several aspects of the osteopathic visceral concept and its applications. One thing that is vitally important is that when you examine a patient you are always on the same side. Topographical anatomy requires precision, and a change in sides changes one's orientation and perspective. In general, right-hand dominant people should place themselves on the patient's right.

#### Lesional Chains

As stated by Rollin Becker, D.O., and repeated by me many times, "Only the tissues know." It is not uncommon for tissues to lose their normal functions, including their contractile, elastic and distensible properties. When the structure of these tissues is modified, an area of stronger mechanical tension is created which I refer to as a restriction. In osteopathic parlance this phenomenon is also known as a lesion. A restriction has a detrimental effect on all neighboring struc-

tures, and affects the axes of motion of organs, as well as the directions of force lines in the body. As an experienced practitioner can feel, restrictions may literally attract the hand. These tissue restrictions are the beginning of *lesional chains*.

An injured tissue does not remain isolated. Because of an imbalance of its environmental mechanical tensions, the organ's attachments lose their usual distensibility and give rise to a membranous restriction or lesion. This may result from direct or indirect trauma, or secondarily from an inflammatory illness. For example, during and especially after viral hepatitis, Glisson's capsule and the suspensory ligament of the liver lose their normal elasticity.

Pressure, mobility, motility and other forces are poorly transmitted through a restriction, with resulting disturbance of the balance of both local and whole-body membrane systems. This distorted reciprocal tension causes peritoneal/visceral articulation problems and internal organ dysfunctions.

A tissue or membrane which has lost its elasticity contributes to the creation of a general mechanical problem where normally one would find an orderly process. This is the lesional chain where one link disturbs another, and so on, until a symptom appears.

Such imbalances take place in stages, following the laws of compensation and adaptation associated with the body's perpetual state of change. As long as compensation is possible, the progression of the problem is imperceptible. It is when all the adaptive processes have been exhausted that the symptom suddenly appears. Sometimes this happens with a speed and severity disproportionate to the most recent provocation; an example is acute low back pain which develops during a seemingly ordinary movement. Because of the lesional chain process, a symptom can appear at a site distant from the primary lesion.

One can try to trace this chain by going from the symptom to the cause. But be wary of intellectual exercises which provide a neat, connected explanation for everything. It would not be helpful to trace a lesional chain from the fifth metatarsal to the sella turcica by many different routes, each more logical and attractive than the last. It would be better for you and your patient if you followed with careful palpation and listened to the tissues instead of getting carried away by memorized theoretical strategies.

#### Excretion/Secretion

Interestingly, my best results have been obtained on those organs which have an excretory canal or at least an emptying system. Using fluoroscopy, we have been able to see the effects of visceral manipulation on the gallbladder, common bile duct, pylorus, bladder, and uterine tubes.

All excretory canals need to retain good longitudinal axial extension in order to perform their functions properly. These canals, which include the duodenum, common bile duct, and ureter, have a variety of shapes and diameters. We have found that the best way to improve the emptying ability of a tube is to stretch it along its longitudinal axis. In

general, this means anchoring the proximal part while pushing the distal part even more distally along the axis, or vice versa. Clinical experience has often confirmed transit improvement in, e.g., the common bile duct and pylorus.

We performed experiments in 1980 with the common bile duct in which stretching appeared to increase the evacuation of bile. The only published data of a similar nature that I know of involved the ureter, whose efficiency was increased 40% by stretching (Scali & Giraud, 1986). When one improves transit through or excretion by an organ, one should be certain that nothing disturbs the distensibility of the various tubes in all the different planes, taking special care not to ignore the transverse plane.

On the other hand, we have never been able to convincingly demonstrate its efficacy on organs lacking excretory canals, such as the spleen and the thyroid gland. We have manipulated these organs with the thought to stimulate their functions. While we have noted certain improvements, but it would be presumptuous to state that these are due to our actions. For example after stimulating the thymus of a young infant, the parents may tell us that afterwards the child is better, has less respiratory infections, etc. However, in the meantime the child is a few months older and their immune system is more developed. So we wonder how much improvement is really due to our treatment.

It will always be difficult to prove the efficacy of manipulation. This should not keep us from doing manipulations in order to help patients.

#### Pressures

In the human body, different pressures, which originate from the pulmonary system, confront and harmonize with each other (*Visceral Manipulation*, pp. 12-13).

The membranes of the body transmit and integrate the different pressures. The redistribution of pressures takes place via transversely-oriented structures such as the diaphragm, thoracic inlet and pelvic inlet, as well as via longitudinally-oriented ligamentous structures such as those interconnecting the diaphragm, liver, intestines, stomach, etc. These transmitters and shock-absorbers can only fulfill their roles when they have adequate elasticity and distensibility. Fibrosis and sclerosis cause problems in the distribution of pressures and contribute to the disruption of visceral cohesion.

Reported values for these pressures vary little regardless of the source of information. Averages for various areas of the body are:

• skull: +15cm H<sub>2</sub>O

thorax: -5cm H₂O

• upper abdomen: +5cm H<sub>2</sub>O

• middle abdomen: +10cm H<sub>2</sub>O

• lower abdomen: +15cm H<sub>2</sub>O

pelvis: +20cm H₂O

An abnormality in these pressures disturbs an organ's excretions and, I believe, its secretions as well. Coughing produces pressures of +100cm  $H_2O$  in the bladder, and hard pushing for defecation can bring the intrarectal pressure up to +200 instead of the normal +50cm  $H_2O$ . The body can only support these high pressures briefly.

Increased pressure in the intestine increases the likelihood of diverticulosis. Chronic increases of abdominal pressure may lead to development of hiatal hernias, inguinal hernias, varicose veins, and hemorrhoids. The latter are partly due to increases of abdominal and portal vein pressure.

#### Reflexogenic Zones

These are zones that demonstrate the greatest reaction to visceral techniques because

of their dense innervation. Included within this group are the junction zones between the different parts of the digestive tract and their visceral attachments, i.e., mesenteries, ligaments, and omenta.

We observed early in our studies that manipulation of certain junction zones has a rapid and general effect on spasms and visceral pain, and, in addition, rapidly affects the digestive system. These are "sphincter zones." Some are true sphincters, others are just sphincter-like. Although not everyone accepts this concept, I believe that it is valid, particularly for the pylorus. It is true that this junction is almost permanently open, a fact that we have verified using endoscopy. Nonetheless, it is surrounded by circular muscle fibers which, when in spasm, can be felt by palpation. The pylorus also has the distinctive ability to move laterally from one side of the midline to the other during peristalsis, due to a combination of rotational and transverse contractions. This increases the efficiency of gastroduodenal transit.

Such highly reflexogenic zones affect each other strongly. Eating, for example, stimulates intestinal functions via the gastrocolic reflex. As another example, spasms of the duodenojejunal flexure can be treated by manipulating the ileocecal junction. In terms of general treatment, one must utilize these zones to involve the entire visceral system and to enhance the body's response to treatment. The following are, in my experience, the most effective sphincter-like junctions:

- · upper esophageal sphincter
- gastroesophageal junction and gastric cardia
- pylorus
- · sphincter of Oddi
- duodenojejunal flexure
- ileocecal junction
- rectal area

Over the course of many years of palpating abdomens we have discovered certain common "critical zones." I consider them critical because when they are tight or in spasm, the functioning of the body is significantly impaired. Of particular interest are the gallbladder, sphincter of Oddi, and ileocecal junction. These are frequent "targets" for somatization of stress, i.e., environmental stressors are particularly likely to produce irritation and spasm in these critical zones. For some reason, the mind likes to use the sphincters as an outlet. If I were forced to choose only two areas to work on to release a patient's abdomen, I would, without hesitation, choose the sphincter of Oddi and the ileocecal junction. They should always be stretched; freeing them creates a general relaxation whereby digestion and abdominal circulation are improved.

The peritoneal attachments also have powerful reflexogenic possibilities. For example, concentrating your manipulation on the roots of the mesentery or sigmoid mesocolon will result in a response from the associated organs. The parietal peritoneum has a sensitive innervation which should be utilized as much as possible. The ligaments and mesenteric roots are the best intermediaries for obtaining a quick release of the peritoneum in general.

#### Peripheral Nerves

Without the nervous system, manipulations would not affect the body, because every time you manipulate an organ and its surrounding tissues, messages are transmitted via sensory nerves. These nerves act at the same time as tension, pressure, and volume receptors. Some of the visceral nerves share nerve endings with peripheral nerves of the limbs. We will mention these when we talk about the organs they are linked to. Some of these connections are obvious: others work

in ways that are definitely more difficult to understand.

## Diagnostic Tests and Methods

In Visceral Manipulation we discussed mobility and motility tests. I will now describe other tests which facilitate general and local diagnosis. I would like to emphasize that when performing these tests you should always approach patients consistently from the same side. Generally speaking, right-handed practitioners should position themselves on the right side of the patient. The use of topographical anatomy in visceral manipulation necessitates precise reference marks. Changing sides modifies your orientation and your perspective of the organs, which can lead to errors and make your treatment less effective.

#### **GENERAL LISTENING**

Osteopathic diagnosis involves using the hands to "listen" to the patient's body. When a particular tissue is ill, it loses its elasticity, disrupts the patient's membranous equilibrium, and becomes a new axis or pivot point for the motions of mobility and motility. On palpation, as you concentrate on the motion of the tissues, you will feel your hands being drawn to dysfunctional areas because they move much less than do the healthy tissues. This is the same phenomenon you experience when you touch an abdomen which has a scar: you quickly feel your hand being drawn to the scar because it is much more tense and rigid than the surrounding tissues.

You can perform the general listening test with the patient standing or sitting, with eyes shut so that he or she is as passive as possible. The patient can also be in a reclining position. We believe that the seated position works equally well.

When performing listening (either general or local) it is vitally important that you be as passive and accepting as possible. Be careful not to project yourself onto the patient. One way to accomplish the proper mindset is to imagine that the hand you are listening with is attracting or absorbing the body rather than extending your sense of touch through the person's body (which is done to feel for motility as well as to perform cranial osteopathy). Another helpful hint is to inhale while you are listening; this makes it easier to be passive and to focus on the attraction between your hand and the body. Conversely, while extending your sense of touch it helps to exhale. One final hint: when listening, pay attention to the first motion that you feel because that is the correct response.

For example, if the liver is very tense and heavy (as is the case in hepatitis) it will attract the right pleura, the right lung, the attachments of the lung to the right cervical vertebrae, and the head. By listening from the head, as described below, you will be able to feel this attraction immediately and pinpoint its origin.

General listening consists simply of placing your hands on the patient in such a way that you can collect information about the entire body. By doing this you can feel where the major areas of restriction are. The hands are passive and searching for soft tissue tensions. In order for the information to be reliably transmitted, the patient's body must be somewhat precariously balanced so that it will move in response to a small amount of force. I recommend doing the test with the patient in either the standing or seated position; when the body is supine it is supported at too many points. However, one problem with the standing position is that it is usually more difficult for the practitioner (particularly short practitioners working on tall patients).

#### Diagnostic angle

Suppose that the patient is bending forward; this would indicate an anterior problem. The more that the patient is bending forward, the lower you would look to find the problem. If his forward bending is accompanied by a sidebending to the left, the restriction will be situated on the left, and the extent of bending to the left will indicate the distance of the restriction from the midline. The combination of these two bending motions will enable you to locate the restriction rather precisely. That is, the bending motions will form an angle, the apex of which will be situated at the site of the restriction. The apex can be found by using the angle between the cervical spine and thoracolumbar spine, the cervicothoracic and lumbar spine, the entire spine and the table top, etc. There are many possibilities.

This technique is very useful because it enables you to rapidly locate the pathological region without having to search for it point by point. I want to emphasize that this method is useful to find any pathological area, not just those involving the viscera. One can also use it for articular pathologies. In this manner, an injury to R7 gives rise to an angle formed by the thoracic and lumbar spines, the apex of which will be found on the seventh costovertebral articulation.

#### Inhibition points

An injured tissue draws the body and your hand toward it. However, by gently pressing against the tissue you can inhibit its effect on the rest of the body. Do not press too hard or you will reinforce the attracting tension. For example, if on general listening you feel a pull toward the right hypochondrium, place the fingers of one hand under the liver to push it very slightly posterosuperiorly, keeping the other hand in the general listen-

ing position. If the body is no longer bent forward and to the right, this would strongly tend to confirm the presence of a hepatic problem. If, on the other hand, the position is retained, a rib restriction is probable. You could also inhibit the rib restriction by exerting a slight pressure on the transverse process which articulates with the rib. A halt or modification in the movement would signify a restriction of that rib.

Try this technique yourself and you will be surprised by both its speed and its wide applicability. As always, it is best to follow the tissues, for they are better guides than your own reasoning. While using inhibition points will allow you to pinpoint the main organ that is involved in a problem, this does not necessarily mean that the problem is primarily a mechanical one. For example, liver involvement could be due to the use of birth control pills, hepatitis, etc., and not necessarily to ligamentous restrictions. If the birth control pills are the problem, visceral manipulation will have no lasting effect.

#### Completing the General Listening

Utilizing inhibition allows you to differentiate between different structures in the same area. To continue with the example above where the patient is bending to the right (R7), you may hesitate between diagnosing an injury to R7 or a restriction of the liver. In this case, you can test an inhibition point for the liver or that on the rib to see which makes the biggest difference to the listening.

#### General listening: patient standing

Stand behind the patient, who has their eyes shut. Place your dominant hand on the top of the head and the other hand on the thoracolumbar junction of the spine (*Illustration 1-1*).

You can detect the side of the restriction by observing the inclination of the body. When the hand stays flat on the top of the head, this indicates that the restriction is located in that area. Depending on the angle of sidebending of the patient's body, you can approximate the restriction. If the body moves posteriorly, you can usually deduce a vertebral restriction and more rarely a kidney restriction. If the body makes a large sidebending, where the entire weight of the body moves toward one foot, a problem of the lower limbs is indicated.

You can analyze the direction and intensity of the directional change. A clear understanding of the body's message will often result in an effective treatment.

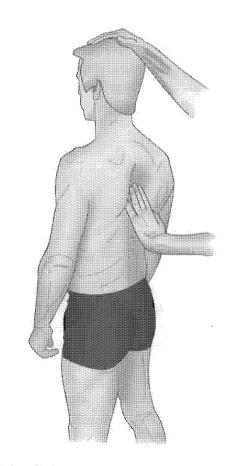

ILLUSTRATION 1-1
General Listening: Standing Position

### General listening: patient seated (1st method)

In the seated position (Illustration 1-2), the patient sits with her legs hanging down from the examining table and the practitioner standing behind her. Place one hand flat on the posterior parietal region of the skull, either along the axis of the vertebral column. or perpendicular to it. The other hand either remains free or is placed under the coccyx; if the latter, that forearm is oriented along the spine. The seated position short-circuits the information coming from the lower limbs and can help you confirm your diagnosis. Consider the example of a patient where the general listening test in the standing position indicates that the problem comes from the lower limbs. When the listening test in the seated position is negative, this indicates that the problem lies indeed in the lower limbs.

The patient's body will spontaneously direct itself toward the restriction; slight pressure from your hand will reveal and slow down the movement. The patient must be passive; unfortunately, your request that she remain passive will sometimes cause her to unintentionally contract some part of the body, distorting your perceptions and interfering with the process of listening. The purpose of this exercise is to feel a relatively stronger muscular/membranous tension which very subtly pulls the body toward it. Therefore, it is sometimes better to subtly encourage or amplify the movement of the body toward the restriction in order to overcome these slight, unintentional contractions. This is a motion on the order of motility, not mobility; i.e., the amount of force you use to start and follow this procedure through is similar to that used for induction, and much less than that used for mobilization. You can always check your findings by repeating the procedure with your other hand on the head; if you are truly feeling the correct motion, it will feel the same with either hand. If you are projecting your own belief onto the patient's body, it will usually feel differently depending on which hand you are using. With a little experience, you can easily overcome this difficult starting point.

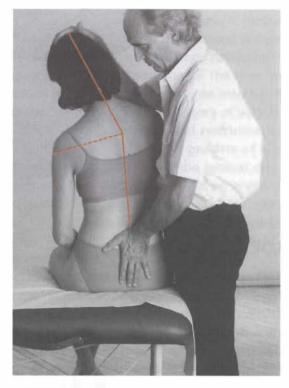

ILLUSTRATION 1-2
General Listening Seated: Diagnostic Angle

### General listening: patient seated (2nd method)

Stand opposite the patient who is sitting on the treatment table. The patient's forearms and hands are pronated and rest on your forearms (*Illustration 1-3*). Ask him or her to relax completely, especially the shoulders.

The hand which is immediately attracted toward the patient indicates the side of the restriction. Make sure that you stay passive. This test, which produces significant results, is fairly simple to perform.

ILLUSTRATION 1-3
General Listening
Seated: 2nd Method

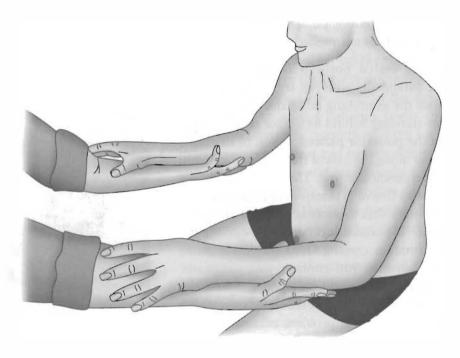

#### **LOCAL LISTENING**

This approach consists of using local listening in order to precisely locate the injured attachment or organ. Please note that here I am using the word "listening" in a slightly different sense than in Visceral Manipulation. In that book we used the term to describe what you do to detect motility, which is an ongoing process; here the term "local listening" is used to describe how you feel the state of the body or a particular organ. The main difference is actually in the thought process involved with the procedure. For local listening, the hand passively receives information from the neighboring tissues. You do not try to extend your sense of touch through your hand; rather you passively attract the body up through your hand. This difference is crucial because if you extend your touch through your hand you will be picking up motility or the craniosacral rhythm, rather than doing local listening. While you are listening, it often helps to breathe in, as this makes it easier to be accepting and passive. Pay attention

only to what you feel in the heel and palm of your hand, not the fingers. And again, focus on what you first feel, as this is the correct perception.

To listen to the abdomen, have the patient lie supine and place your more sensitive hand on the midline, with the heel just above the umbilicus and the fingertips below the xiphoid process. Right-handed practitioners usually use the right hand and therefore sit or stand on the right side of the patient. When a particular tissue is too tense, it attracts the hand. You will actually feel the hand move toward the restriction. This is often a step-by-step process. For example, with your hand on the midline you may feel the heel of your hand move toward the right costal margin. You should follow this motion until it cannot move any farther, perhaps to a point 2cm to the right and 2cm superior to the umbilicus. Then reposition your hand so that it is placed parallel to the midline with the heel at that point, and repeat the procedure until there is no more movement. If there is no significant restriction in the trunk, your hand will not be attracted to any particular place during local listening; nor should you feel attraction when rechecking following a treatment.

Local listening can also be applied to a specific organ or tissue. Describing this will clarify the difference between local listening and listening to motility. For example, to listen to the motility of the kidney, place your thenar or hypothenar eminence over the surface projection of the organ, then push slightly posterior and extend your sense of touch until you can feel the alternating external and internal rotation of the organ (Visceral Manipulation, p. 144). If there is no problem, both phases of motility will have good amplitude and a smooth quality. Thus, listening to motility tunes you in to the ongoing process of the organ's inherent motion. Local listening of the kidney is quite different, however. Placing your hand in the same position, you attract the kidney, listening for just one motion. In general, and to oversimplify: if there is no problem, you will feel nothing; if there is a second degree ptosis, you will feel an external rotation; if there is a third degree ptosis, you will feel an internal rotation. Local listening therefore enables you to check the state of the tissues.

Inhibition points (see above) are very useful when combined with local listening. To continue with the example given above, your hand has moved toward the right upper quadrant of the abdomen, which contains many structures such as the liver, ascending colon, and hepatic flexure. If you think that the movement you are feeling upon local listening is pulling your hand toward the hepatic flexure, inhibit that structure by applying a gentle pressure just below the lateral aspect of the costal margin. If the hand is no longer attracted in that direction, you may conclude that there is a restriction of this flexure. The complete procedure, therefore, consists of using an inhibition point to confirm the location of a restriction. If

the attraction of the hand is negated, this confirms that there is a restriction of that structure.

When a problem is present, after determining which organ is involved, you then assess the motility of that organ to further refine your diagnosis. For example, if the liver has no motility at all, it means that the patient has a severe, general energy problem (usually with a large psychological component); restriction of the liver in inspir (meaning that it goes into inspir, but not into expir) indicates a history of inflammation such as hepatitis; and restriction of the liver in expir indicates a problem of bile evacuation. In fact, this is the general concept of organ restriction: when an organ is restricted in inspir, it is primarily a problem of the organ itself; when it is restricted in expir, it is primarily a problem of fluid evacuation.

I have checked my diagnoses numerous times in order to confirm the value of local differential diagnosis by examining patients suffering from various well-documented illnesses such as hepatitis, peptic ulcer, and renal lithiasis. You can test your own ability by trying to find a surgical scar on a patient who is dressed. In addition, you should practice with colleagues using artificial restrictions. For example, have the colleague create a "restriction" of a patient's right knee with hand pressure and try to discover which knee is involved by placing your hands on the patient's abdomen. Repeat this procedure about ten times (obviously with your eyes shut). It is necessary to constantly practice in order to acquire palpatory skills which are reproducible, and to gain confidence. I repeat that the hands are the osteopath's only tool. You should train them and continually develop their sensitivity. It is wise to recheck your ability at periodic intervals.

One method of corroborating the results of general listening is accomplished with the

ILLUSTRATION 1-4
Listening: Lower Limbs

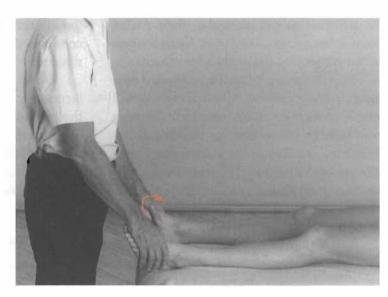

patient in the supine position. Using both hands, plantar flex the feet, maintain the flexion, and then release the pressure without taking your hands off the feet. The foot which dorsiflexes itself faster will be on the same side as the most important restriction. To assure accuracy, you should apply quite a bit of flexion. You can also perform this test simply by listening. Place both hands on the superior surfaces of the feet. The foot which seems to dorsiflex is on the injured side (*Illustration 1-4*). This will not be a strong movement, but rather an intention of a movement which is very distinctly perceived with practice.

Listening through the feet is extremely important because many people have significant lower extremity restrictions. Consider a patient who, upon general listening, bends far forward anteriorly and rotates to the right in the standing position. From this test alone it is extremely difficult to differentiate between right lower quadrant abdominal problems and those of the right lower extremity. When the patient sits down, the lower extremities relax and lose their effect on the rest of the body. Therefore, if the patient sits down and the results of general listening remain the same, you can be sure

that the restriction is in fact an abdominal one. However, if the results of general listening change dramatically or even become normal, the significant restriction is likely to be in the right lower extremity. Use of the ankle flexion test and inhibition points on the lower extremity (ankle, knee, etc.) will enable you to pinpoint the location of the restriction.

To test the sensitivity of my students I create an artificial restriction: I gently pinch the patient's skin or muscle without the student seeing it, and then ask the student to locate the affected area. Students who are accustomed to this exercise perform it without error. I would like to remind skeptics that all the senses, including touch, can be trained to a high level of acuity. The ability of a wine taster to use the power of his senses to identify a bottle of wine to its appropriate time and place is not commonly contested; is this not much more subtle and challenging than the skills I am discussing here?

What you find on general listening is just the area of the body that requires treatment at that time. It is not necessarily a "key lesion" that is written in stone. I usually repeat general listening after each phase of treatment or after working on the indicated area.

In these circumstances, the general listening will often change during the course of the session. For example, you may first feel the stomach and later the right kidney. This is normal and you should only treat what you find. Do not focus on more than three organs during one session. This is more than the body can take and you can create new restrictions. When I say "focus on" I am not implying that you should only touch two or three organs, but rather that you should only treat that number. Naturally, you can and should work on their attachments to other organs. For example, to work on the right kidney it is necessary to work on its attachments with the liver, ascending colon and cecum, but I would still consider this as treating one organ only.

#### ADSON-WRIGHT TEST

The Adson-Wright (also known as Sotto-Hall) test consists of palpating the patient's radial pulse in the seated position while taking that arm into external rotation and abduction. At the end of the movement, the patient is asked to rotate his head first to one side and then the other. During this movement the pulse should remain constant in

intensity and frequency. The test is positive when the pulse is diminished or suppressed, a phenomenon attributed to compression of the subclavian artery. This artery, with the brachial plexus, goes through the "inter-scalene passage," which is bounded at the front by the anterior scalene muscle and at the back by the middle and posterior scalenes (Illustration 1-5). If there is a thick pleural ligament or a minor scalene muscle (only occasionally present) between the plexus and the artery, and if the angle at which R1 comes off the vertebra is particularly oblique, the passage closes up. The plexus and the artery are already close together. In women, the angle at which R1 comes off is more obliquely than in men. We have also obtained positive results in cases involving extra ribs or enlarged cervical transverse processes. Problems such as radicular pain or circulatory disturbances occur where there is compression.

When the patient holds the position of abduction and external rotation of the arm, the passage shrinks and the patient feels a sensation of heavy or "dead" fingers. He then wriggles his fingers and moves his arm to activate circulation. When this type of paresthesia occurs upon awakening, it

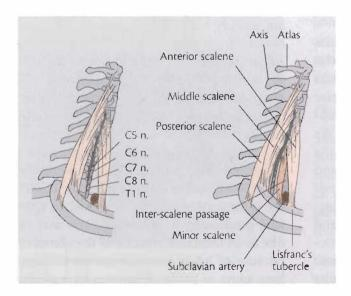

ILLUSTRATION 1-5
Inter-scalene Passage (after Lazorthes)

may be accompanied by headaches which stop within several hours. These phenomena are caused by certain sleeping positions, e.g., lying on the stomach with the head on the forearms, or in the supine position with the hands behind the back of the neck. In such cases, sleep does not perform its usual healing function and is often interrupted by nightmares. The patient cannot remain for prolonged periods of time with arms raised or head tilted back. Twenty-five years ago, operations were often performed on such patients, usually without success.

I use the Adson-Wright test in my osteopathic practice, and am surprised by how often I obtain positive results. After thousands of cases. I realized that the test was positive on the side of the restriction whether the restriction was of articular or visceral origin. When the pulse diminishes with 30° of external rotation or less, the problem is usually related to the mechanics of the thoracic outlet. When it diminishes with 30° to 90° of rotation, it is often due to a visceral restriction. If it only diminishes when the patient turns his head, it is usually due to a mechanical restriction of the upper thoracic or cervical region. However, I occasionally take the precaution of obtaining X-rays to eliminate the possibility of any skeletal abnormalities.

My late colleague Louis Rommeveaux, D.O. and I selected several patients who presented positive Adson-Wright test results to undergo experiments using the Doppler device, which makes it possible to look objectively at arterial blood circulation. We performed these studies in 1982 with the help of Dr. Morzol of Grenoble, France, and chose to examine the radial and vertebral/basilar arteries. We first recorded the objective results of the Adson-Wright test and then treated the patients with cranial, articular and visceral manipulation techniques. The visceral manipulations gave best results

when the forces used were so minimal as to be incapable of restoring arterial circulation by themselves. We also carried out several placebo manipulations which had no effect. Doppler testing showed, without any doubt, that improvement or restoration of blood flow was possible, but there was no explanation for the mechanism. How can a slight manipulation of an abdominal organ immediately restore arterial circulation to the head or arm?

My theory is that the effect involves the parietal peritoneum as intermediary. The peritoneum receives certain sensory fibers arising from the phrenic nerve, which interconnects with the subclavian nerve. Abnormal stimulation of these nerves can cause contraction of the subclavius muscle and vasoconstriction of the subclavian artery. By freeing these tissues, one can release these abnormal effects. The inter-scalene passage, no longer shrunken by the contraction of the subclavius muscle, regains its normal depth and the artery assumes its normal tone.

I am aware that this is merely speculation, and encourage other researchers to share their conclusions with us. I am certain of one thing: that the speed of the arterial response can only be explained by a reflex effect. The spasms mentioned above are surely pathological for the passages, which are already anatomically narrow. My conclusion from this study is that a positive Adson-Wright test often indicates the side of the restriction. An ipsilateral restriction is often due to a reflex. Very slight forces are most effective for visceral manipulation, but you have to be precise.

As I am seeing more and more babies in my practice, I am becoming aware of the fact that one of the causes for problems with the inter-scalene passage is related to tight fetal positioning in the womb. This may be due to an increased tonicity of the uterus or because of heavy pressure on the kidneys, liver, spine, or pelvis. When you treat a baby,

you should always check the clavicles and all the structures involved in the inter-scalene passage.

#### Completing the Adson-Wright test

To complete the Adson-Wright test, continue taking the radial pulse with one hand, and with the other hand create inhibition points and note subsequent changes. For example, let's say you obtain an Adson-Wright test result which is positive on the right, and general listening implicates the liver. Very gently push the liver posterosuperiorly (*Illustration 1-6*). If the pulse comes back, you should consider a hepatic problem. (Later, we shall see how to refine this diagnosis.) If the Adson-Wright test is still positive (i.e., the pulse does not come back), try inhibition points on other locations until you find the causal restriction.

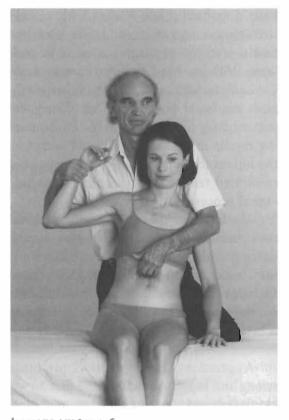

ILLUSTRATION 1-6
Completed Adson-Wright Test

As another example, assume your vertebral motility tests have indicated a transverse process restriction at C5/C6. You can apply an inhibition point here, note subsequent effects on the Adson-Wright test, and so on. An inhibition point which liberates subclavian arterial flow indicates the area of the restriction, which you can then pinpoint by local differential diagnosis, as explained above.

#### **BLOOD PRESSURE**

In osteopathy, blood pressure should be recorded in a consistent manner: I take the blood pressure in both arms. In a young patient, the values are normally equal. If there is a difference in systolic pressure of more than 10mm Hg between the two sides, the one with the lower value is the site of a restriction. This conclusion is based on my observations of several thousand cases. In older patients, where arteries may differ in hardness, a difference must be more than 15mm Hg to be considered significant. This difference is not commonly utilized in conventional medicine, in which it is attributed to a few rare cases of arterial coarctation (stricture) and to problems of the fibrous arterial sheath. Compression of the aortic isthmus is thought to be demonstrated by arterial hypertension of the upper limbs, contrasting with arterial hypotension of the lower limbs.

#### Causes of unequal blood pressure

Shrinkage and fibrosis of soft tissues: Shrinkage and fibrosis of soft tissues may result from trauma to the upper limbs, such as sprain, fracture, or dislocation. Certain pleural-pulmonary injuries can also cause this type of unequal blood pressure.

Cervical sprains and arthrosis of the cervical spine: My theory is that these condi-

tions cause an irritation of the brachial plexus and its minor branches, which innervate the tunica intima of the arteries. This seems to be the most reasonable explanation of the numerous cases we have encountered of unequal blood pressure that frequently changes.

Visceral restrictions: These are most often ipsilateral restrictions. We believe that this type of unequal blood pressure exists due to the phrenic nerve and some fibers connecting with the solar plexus. It is obviously absurd to imagine that the heart would change blood circulation from the right to the left side. This difference in blood pressure must be a result of changes in arterial tension, under the control of the nervous system. We may also suspect an involvement of the vagus nerve and the sympathetic nervous system.

As with the Adson-Wright test, it can be explained by a phrenic or vagal reflex action, or a fibrous injury to the inter-scalene passage or various associated ligaments. With other important injuries, both the Adson-Wright test and arterial pressure are affected. It is easy to take arterial pressure and to feel a radial pulse. A positive (i.e., abnormal) result from either test is enough to tell me that something is amiss. Proper manipulation should normalize these values. These are two of the few objective tests available for evaluating the effects of manipulation.

If the test results don't change following manipulation, start the diagnosis over again. For example, in the case of quasi-calcified fibrosis of a pleurovertebral ligament following tuberculosis, very precise manipulation does permit improvement of blood flow. At the beginning of my career in Grenoble, I tested and treated many tuberculosis patients in a respiratory re-education center to confirm this fact.

#### Hypertension

In case of idiopathic hypertension, we sometimes have spectacular results when one or both of the kidneys have restrictions. We have obtained particularly good results in hypertensive patients with restrictions of the left kidney.

#### Hypotension

It is much more difficult to have an effect on hypotension due to manifold reasons. For example, hypotension could be linked to periods of depression or to iron deficiencies due to menorrhagia (profuse menstruation) or to the use of an IUD.

#### LASÈGUE TEST

This well-known test for sciatica can be refined by my approach. Let's say that you have diagnosed a left sciatica with a positive Lasègue sign of 30°, and that other test results lead you to suspect a left renal prolapse. With one hand, flex the hip to evaluate the Lasègue sign, and with the other gently push the lower pole of the left kidney superomedially (*Illustration 1-7*). If this pushing results in gradually increased flexion at the hip on the side of the sciatica, you have confirmed renal participation in the pathological process.

The Lasègue test can also utilize inhibition points. This approach enables one to confirm a diagnosis and avoid falling into the classic "sciatica = L4/L5 or L5/S1" trap. Experienced osteopaths know that there are numerous other possible causes and that it is better to avoid manipulation in this region in acute cases.

A genuine disc protrusion produces strong and rapid pain within the first 30° of hip flexion and is not modified by inhibition points. The Lasègue technique can be performed on all organs and articulations and is

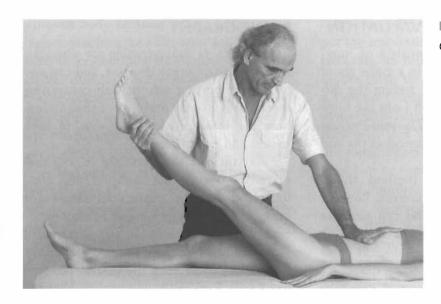

ILLUSTRATION 1-7
Completed Lasègue Test

a valuable addition to our diagnostic testing arsenal. For example, you may suspect T9 as the cause of a restriction. Use a bilateral facet inhibition point and note any Lasègue improvements. Do not allow your patient to become aware of the results that you expect to obtain; this will encourage the placebo effect. Perform this test with gentleness and share your conclusions only when the technique is completed. Use of inhibition points will quickly let you know if your treatment has any chance of succeeding.

### GLENOHUMERAL ARTICULATION TEST

The shoulder often reflects latent visceral pathologies. Glenohumeral periarthritis can be of traumatic origin following a fall on the shoulder, elbow, or hand, or arise from irritation of the cervical or brachial plexus. However, it is most frequently of reflex origin. In order to find evidence of a visceral restriction, I use the glenohumeral articulation test, which is performed with the patient seated and consists of testing the abduction and external rotation of the arm with one hand, while creating a visceral inhibition point with the other.

- On the right side, the glenohumeral joint is very often connected with the hepato-biliary system, more rarely with the head of the pancreas.
- On the left side, the glenohumeral joint is most often linked to the heart, the cardia, and the body and tail of the pancreas.

Take the example of a right glenohumeral periarthritis in which you suspect involvement of the liver. First test the abduction and external rotation of the right arm. Next, lift the liver slightly (see Chapter 5). If you obtain an increase in mobility of 20% or more, you can say that the cause of the shoulder problem is the liver, or the right kidney which is attached to it.

If your suspicions tend toward the cervical spine, test the irritated shoulder with one hand, and, with the other, create an inhibition point on the intervertebral joint of the cervical vertebra which you found to be restricted during mobility testing. An improvement of mobility verifies that the cause is the cervical restriction (which could in turn be only a reflex). You will be surprised by the resulting improvements in mobility in such cases. Usually transient, they are merely indications for further treatment.

#### MANUAL THERMAL EVALUATION

This diagnostic method consists of moving the palm of your hand in a circle about 10cm above the body and feeling the different thermal flows emitted from the body (see also my book *Manual Thermal Evaluation*, cited in the list of references at the end of this book).

Experience with this method shows us that there are different thermal flows in pathological areas. The hand can perceive temperature differences of 1/10 of a degree Celsius. Most often, the pathological areas are warmer than the surrounding tissue.

This is a diagnostic tool that can produce astonishingly precise results concerning the location of a restriction. Once you have topographically explored the thermal zones with your hands, you have to interpret the results.

ILLUSTRATION 1-8
Gastric Prolapse (Standing Position)

#### RADIOGRAPHY

Radiography is indispensable for diagnosis of physiological organ diseases, and can also provide important information concerning mechanical visceral problems. I shall discuss here the interpretation of X-rays of both gastric and renal prolapse.

As you can see, prolapse is well displayed by X-rays. But interpretation must include attention to important nuances. For example, Illustrations 1-8 and 1-9 show a 35-year-old man who was tall and slender and suffered from dyspepsia. In the upright position (*Illustration 1-8*), the gastric prolapse has a sock form, with its lower body in the pelvic area. The X-ray in the supine position (*Illustration 1-9*) shows that the stomach quickly finds its original form, and thus that it is not fixed on the neighboring organs. If, in the supine position, the lower part of the

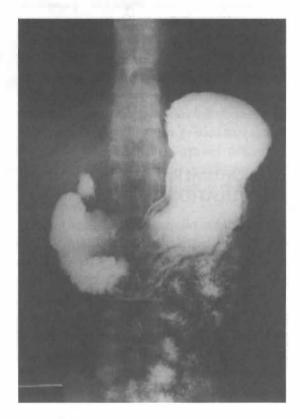

ILLUSTRATION 1-9
Gastric Prolapse (Supine Position)

stomach body remains pelvic, it signifies a bigger problem, i.e., the stomach must be fixed to neighboring structures such as the greater omentum, small intestine, peritoneum, or bladder. The fixed stomach is often the origin of more serious gastric problems. My conclusions in looking at these X-rays are quite different from those of the gastrointestinal specialists who are only vaguely interested in this type of problem. In their minds, prolapse is not a pathological phenomenon.

Osteopaths are interested in how the viscera work as structural elements of the body; however, we should be more interested in discovering a restriction than a prolapse.

A prolapse by itself is of no great importance, but when accompanied by a fixation it becomes pathological. The osteopathic concept attaches little importance to posi-

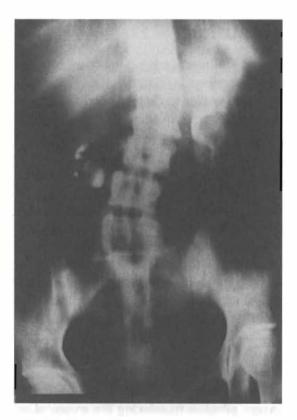

Right Renal Prolapse

tion. One only looks for mobility. I do not put the emphasis on lifting an organ, but on restoring its mobility; of course, my techniques often do have a positional effect on a visceral prolapse. For example, there are many well-documented cases of a lesser tuberosity that was originally at the level of the pubic symphysis being raised by 10cm after two or three sessions over a period of several months.

The standing kidney X-ray (*Illustration 1-10*), from a scoliotic young nulliparous woman, shows a renal prolapse without obvious cause. The patient had urinary problems with recurrent urinary tract infections. The X-ray taken in the supine position showed the kidney remaining in exactly the same position, proving that it was fixed. A very mobile, or floating, kidney poses less problems than a fixed kidney and is easier to mobilize and release. However, once a fixed kidney is mobilized, the effect is easier to maintain.

#### RECOIL

Recoil consists of mobilizing an organ in such a way as to either compress it or stretch its attachments as much as possible, and then suddenly letting go. This technique can be used in either diagnosis or treatment. Let us first consider the diagnostic aspect, for which this technique is sometimes used in conventional medicine. In cases of acute appendicitis, recoil is utilized to check for rebound tenderness, to help determine whether or not the peritoneum is affected.

As another example, consider a case in which you hesitate between diagnosing a pathology of the liver itself or of its attachments. When compression and mobilization of the organ is painful, it signifies that the organ itself is affected (e.g., viral hepatitis). If compression and mobilization cause no pain, but the sudden return to its original

position does, you should think more of a ligamentous problem. Recoil is painful, e.g., with fibrosis of the suspensory ligaments of the liver.

Similarly, diaphragmatic movement can be used to expose a restriction. Pain provoked by forced inhalation (which compresses an organ in the abdominal cavity, the equivalent of direct pressure) indicates an injury to the organ. Pain provoked by forced exhalation indicates greater probability of an injury to the supporting tissues. For example, the attachments of a prolapsed kidney are stretched during exhalation and shortened during inhalation. If the patient holds his breath for a short time during inhalation or exhalation, you can better localize the injury.

Another technique involves general stretching in backward bending. The patient is seated with both hands behind the neck. elbows close together. Standing behind him, bring the patient into a backward bending position by lifting both elbows, and maintain this position for several seconds. This stretching often reveals zones of fixation of the viscera and their attachments. The patient may be surprised by the localized areas of discomfort he feels in the trunk. Those who have tried reverse Trendelenburg tables have perhaps felt the same type of sensation. You should be able to locate irritable zones with great precision on ulcer patients. Using this technique, all restrictions related to scars will reveal themselves and their different depths.

### OUR RESPONSIBILITY IN DIAGNOSIS

The patients we see in osteopathic practice have not always been through other medical "filters," and we therefore have an important responsibility in terms of diagnosis. Patients suffering from joint pain may or may not have benign visceral problems, and we must

be sure to distinguish which is the case. Leg pain along the course of the femoral nerve almost always has some visceral involvement; our credibility as healers cannot remain intact with the facile generalization that all such leg pain is due to restrictions of L3. In each of the following chapters I will describe the pathology and symptomatology of a few diseases of the organ under discussion. I have chosen those that are most common and share signs and symptoms with the functional problems I often treat. For example, significant thirst on awakening is frequently due to a renal problem, such as a prolapse, but can also occur in more serious pathologies. We should not become paralyzed by this responsibility in diagnosis, but should, on the contrary, be encouraged to work even harder to enhance our understanding of medicine.

#### **Treatment**

Direct, indirect, and induction techniques were described in *Visceral Manipulation*. I would now like to discuss some additional techniques, modifications, and therapeutic considerations.

#### RECOIL

Recoil, whose diagnostic value was discussed above, can also provide a means of treating a restriction. The technique consists of bringing a tissue to the apex of its course and then suddenly releasing it. I think that the effect occurs through nerve reflex. The stretching and abrupt release of a structure causes the muscular and membranous tensions surrounding it to relax. This is easy to understand when a muscle is involved, but more difficult in the case of fascia. Recoil is very effective in relaxing the spasm of an organ such as the small intestine. The muscles of the intestine react well to mechanical

provocations (Bayliss' law). Any stretching stimulates the proprioceptors, mechanoreceptors, and baroreceptors, which have well-documented effects on the smooth muscle.

The kidneys have few solid attachments like the liver does. They are mostly kept in place by the pressure of the abdominal muscles. The recoil technique has effects on the mechanoreceptors of the renal fascia and pararenal fatty tissue. One does not often think of the role adipose tissue plays in the body. In the case of the kidneys, it serves as a gliding surface to help prevent any friction or collision. Since the kidneys are not located inside the peritoneal cavity, they do not benefit from the viscosity of the peritoneal fluid, from the same turgor effect and intervisceral cohesion of the other organs. When you use the recoil technique on the kidneys, you also stimulate the portion of the posterior parietal peritoneum, which separates them from the colon (especially on the right).

I regard the recoil technique by itself as having only a transient effect: it creates a central stimulation, which will make other manipulations easier. My colleague Paul Chauffour uses it as his principal treatment modality and has excellent results with it, but nobody else using the same approach has achieved comparable results. Recoil, by producing immediate relaxation, increases our ability to reach and manipulate the desired organ or tissues. Stimulation of the proprioceptors facilitates topographical awareness of the body, and the body focuses its response toward the area of the restriction. I use recoil at the beginning of treatment and often at the end, to focus the body's awareness of the main viscera treated.

#### INDUCTION

Induction consists of exaggerating the movements that the practitioner feels during the listening test. *The listening test is a diagnos-* tic tool, whereas induction is a treatment modality. There are two types of induction: local and general.

#### Local induction

Local induction always involves a specific organ or soft tissue. For example, during the treatment of the liver you carry out a listening test, and, during expir, the hand that is placed on the liver is pulled away from the midline of the body.

Local induction consists of increasing this expir movement until it weakens and stops. Most often, the hand resumes its initial position and then moves in the same direction again; sometimes this movement weakens progressively and stops altogether. At times, there will be a still point, where the listening movement stops for several moments and then resumes. The induction finishes when the listening test does not show any more results.

#### General induction

General induction is always based on the listening of the tissues, but it involves a group of tissues and organs.

Example: You want to do a general induction of the liver. The patient sits with the legs hanging down and the hands resting on the thighs. Place your fingers under the ribcage on the medial and lateral edges of the liver. Gently release your pressure and follow the listening movement of the tissues under your fingers. Initially, you will feel how the liver starts moving, and, little by little, this movement will become more general in the abdomen and the thorax. It feels like the entire body of your patient starts to move against your fingers, which carry out an induction of the liver.

Note that this is a physical maneuver and not a maneuver for freeing emotional restrictions. General induction allows you to release tissue; once a specific tissue is released, your hands will be attracted by other tissues, until all the abnormally tense tissues of the body have spoken to your hands.

The body of the patient will turn around your fingers, which are used to detect and release the restrictions. As the technique progresses, you will feel a melding between your hands and the patient's body so that they feel like a single entity. The motion will initially become more and more rapid and will gradually slow down as the tissues are freed.

Do not "let go" of the patient too much, as is common in the somato-emotional techniques John Upledger is so fond of. In these techniques, the goal is to physically manifest an emotion by releasing psychological tensions. My only aim to is to release visceral restrictions.

In American osteopathy, a similar type of general induction, applied to the cranio-sacral system, is called "unwinding." This is an appropriate term in that the process is similar to the unwinding of a bobbin or tangled telephone cord, during which the primary restriction is revealed.

# Relationship between Organs and Emotions

In my earlier book (*Visceral Manipulation*), I did not discuss this vital aspect of our work in any detail. This will be done in this book.

Each organ is associated with a set of specific emotions, which may be evoked and stimulated by visceral manipulation. Mobilizing an organ already connects this organ to the limbic system. However, there is a technique that is specifically designed to make these emotions burst forth and be released. This technique consists of emotional listening followed by induction.

I did not determine these emotional relationship patterns based on some information sources that I derived from other people. Instead, I started out by observing the behavior and reactions of different patients with specific disorders. In this way I was able to establish some general ideas by studying hundreds of people with such problems as ulcers, hepatitis, colitis, and pyelonephritis. Patients with problems of the spleen and pancreas were rarer and I had to be content with only seeing several dozens of these patients.

In the emotional world of humans, nothing is 100% certain. That may be a simplistic attitude, but it is also realistic.

#### **EMOTIONAL LISTENING**

With this technique, your hand rests on the body, but the pressure applied is so gentle as to be almost non-existent (where you are close to losing physical contact with the body). The sensation you feel is very different from the normal listening. You may often have the impression that your hand is slightly lifted off the body. During the local physical listening test, your hand is most often attracted deeper and slides inward. During emotional listening, your hand slides superficially, but it always remains in contact with the body, even though the contact may be very slight.

#### General emotional listening

For general emotional listening, have the patient stand, just like in the general physical listening test. The most difficult part is to always apply a very slight pressure with the hand, and to avoid letting the hand be drawn into closer, more physical, contact.

The following are more general findings of an emotional listening test. You will note

that the body will often undergo a rather fast sidebending-rotation movement.

- If the patient moves backward, and sometimes even loses his balance, this means that in their life the past is stronger than the present or the future. These people are so marked by past events that they tend to dwell on them. The reaction is egocentrism and introversion.
- If the patient moves forward, the future is very important for them. These people find their balance in a mad headlong rush, often without having tried to resolve past problems. This is a reaction of extroversion.
- If the patient moves sideways, they have a strong need for protection. The movement often goes in the direction of the organ which is connected with the patient's problems and emotional reactions. For example, sidebending to the right can show a participation of the liver.

Generally, the organ is not only the emotional reservoir, but also becomes one of the causes of the emotional imbalance, through a loop connection with the limbic system.

#### Local emotional listening

Local emotional listening helps you to determine if an organ is connected with the emotional imbalance that you have detected. For example, your physical local listening test leads you to the duodenum, and you want to know if the duodenum also contributes to any emotional imbalance. Release the contact with the body so you can go into emotional listening mode. If the hand stays motionless, it almost certainly rules out the duodenum as a major emotional reservoir. Of course, there is always a small emotional connection with each organ, but it is of greater importance when you can detect it with the emotional listening test.

#### **EMOTIONAL INDUCTION**

This technique works according to the same principle as physical induction. You exaggerate the emotional listening test by moving with it in the same direction and prolonging it slightly. This test is not done in the standing position because the patient may lose their balance. Have the patient lie down, and put your dominant hand on the skull or on the part of the body which reacted during emotional listening. This induction produces a slight emotional release which helps the patient to better adapt to the problem at hand. You can also work with both hands. Place one hand facing the affected organ and the other on the skull and let the two hands work with each other in concert.

Right before the release, there is often an acceleration of the listening and then it suddenly stops. When the emotional induction ceases, stop the maneuver.

#### CRANIO-VISCERAL RELATIONSHIPS

There are two types of cranio-visceral relationships: they either correspond to areas of skeletal, sutural, or membranous restrictions, or to the cranium itself, either structurally or functionally.

It is not my intent to define strict types with perfectly fitting pieces, because the body never falls into any pure and logical structure. However, it is possible to come up with a few general observations:

- *Ipsilateral relationships*: skeletal, sutural, and membranous restrictions often occur on the side of the restricted organ.
- *Inferior cranial relationships:* the more inferior the visceral restriction, the higher the chances of an inferior cranial restriction. For example, a hepatic problem often shows up close to the right coronal suture or the right squamous

suture. Gynecological problems most often show up close to the lambdoid suture and the occiput.

Try this experiment. First, carry out a local listening test on the skull of the patient and keep in mind how it feels. Then manipulate an organ and immediately test the skull again. If the local listening causes your hand to be attracted differently and deeper, this area is very likely to correspond to the central cerebral projection of the organ you manipulated. It is fascinating that you can work simultaneously on the organ and its cerebral connection in order to optimize the results.

However, if the second cranial listening stays superficial, the relationship is membranous (fascia, dura mater, muscle, etc.). Only if the palm of the hand is attracted deeper into the cranium is there a cerebral relationship.

### TECHNIQUES FOR VISCERAL VISCOELASTICITY

Remember that viscoelasticity is the delayed elasticity of a structure. In the realm of elasticity, a structure normally returns to its initial shape immediately. This return is more gradual in viscoelasticity (*Illustration 1-11*).

To work with this viscoelasticity of an organ means to compress the organ between both hands or against another structure, to prevent it from immediately restoring its initial shape. You control the return to its original shape by letting go gradually. It is as if the organ slowly but surely pushes back your hands. This technique is more effective in restoring the function of an organ than techniques for perivisceral treatment of connective tissue, even though we should not neglect those techniques either. It seems to have an effect on the vitality of the organ.

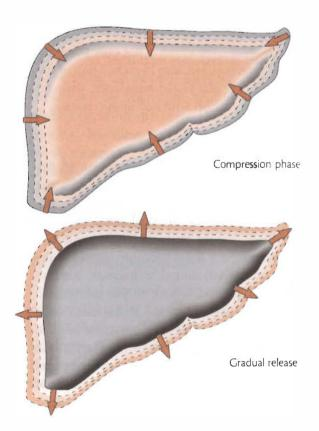

ILLUSTRATION 1-11
Viscoelastic Manipulation of an Organ

#### **Treatment Strategy**

In osteopathy, it is sometimes difficult to find the restriction that is the key to the patient's problem. Should one first manipulate the skull, vertebral column, viscera, or limbs? Personally, I do not believe in the inevitable discovery of the primary restriction. There are so many possible causes that we can only hope to discover the "least secondary" of these, even if we refer to it as the "primary" restriction. Nonetheless, the order of treatment is important, and I would make the following suggestions:

Do not begin treatment by an adjustment of the vertebral column, but rather by cranial and visceral techniques. Vertebral manipulation should be performed only after you have tried to free all the other zones, better enabling yourself to find the primary vertebral restriction.

Always look for restrictions of the feet and the sacrococcygeal articulation. These are particularly pathogenic for the visceral system. The importance of the sacrococcygeal joint was discussed in Chapter 11 of Visceral Manipulation. I often find foot restrictions in patients with visceral problems. I can think of two reasons for this. One is the neurological connection: many abdominal and pelvic organs are innervated by nerves that also go to the lower extremities, and disorders in one area can therefore have a reflex effect on the other. There are also mechanical connections: visceral restrictions upset the balance of soft tissues which affect the stance and, therefore, the feet. Conversely, problems of the feet may have a cascade effect that upsets the mechanics of the viscera.

When there are several restrictions (particularly in the upper abdomen) or a large restriction (e.g., in the aftermath of peritonitis), general induction is usually preferable. For single restrictions it is better to

work locally. For example, if there is only a restriction of the sphincter of Oddi, you will obtain the best results by working on that area; however, if in addition the gallbladder and right triangular ligament are involved, you should use general induction and move your fingers slightly to work on all the affected areas

With osteopathy, one begins with local treatment and ends with general manipulation in order to harmonize the reaction of the body. When you start locally, you can be relatively discrete and gentle (thus stimulating the patient's energy), and gradually involve more and more of the body. If a practitioner (particularly a beginner) starts right in with general manipulation, there is a tendency to work too suddenly and quickly; such treatment will exhaust part of the patient's energy without stimulating the self-healing mechanisms. In other words, if you start on a general or systemic level and make a mistake, you will dissipate the energy of the patient without obtaining results and therefore waste that treatment session. However, if you start locally you can gently correct any reaction of the body which you feel is unhealthy while the patient still retains enough energy to allow continuation of the treatment.

The general state of the patient's energy is a very important determinant of the success of the treatment. Of all the visceral manipulative techniques, motility is the one that interacts most with the patient's energy. For this reason, I end treatment sessions by working on motility. Of course, this does not imply that motility is more important than mobility, nor does it allow you to skip treatments for mobility. Without the ability to move freely and smoothly through its anatomical environment, an organ cannot attain good motility.

Osteopathic treatment should not be overly prolonged. Never ask a patient to

come on a weekly basis over a period of many months. This is particularly true when working on the deep energy of the body through such organs as the liver and kidneys. If you work on these often (even on a weekly basis) instead of letting the body do the work, you may get good results initially, but the body will soon stop responding. The excretory canals, such as the gallbladder, sphincter of Oddi, and cecum, can be worked on every week without ill effect; however, I still believe that such frequent treatment is unnecessary.

Osteopathy is not a form of "nursing," wherein you work without letting the patient's body express itself. Your hands must stimulate and inform the body, without ever replacing it. The often-quoted statement by A.T. Still, "find it, fix it and leave it alone," means for our purposes that you must find the restriction, treat it, and then let the body carry on from there. M. Michallet's experiments, described below, demonstrate that the effects of manipulation continue over time.

#### TREATMENT OF CHILDREN

Infants and small children require special consideration and gentleness. They are especially cherished patients, not only because of their delicacy, but also because we can learn so much from them. For example, I have observed that at the exact moment that the umbilical cord is cut in newborns and they become dependent on the external environment for oxygen, there is a strong restriction of T4 as the lungs come into action. This has deepened my appreciation of the mechanics of breathing. It is interesting to listen to the motility of the mother's uterus post partum and compare it to the general motion of the baby's tissues: you can usually deduce the position of the baby in utero. This underscores the fact that the tissues have an active memory.

In general, I do not treat mobility in infants as there is a real risk of damaging the organs, especially the liver, which is relatively large and delicate. I have to admit that I myself have made this mistake. When a child is over seven months old and has begun to roll around and/or crawl, you can begin to work with mobility as long as you do so with extreme gentleness. Even when using induction, be very careful, since applying too much pressure can create restrictions that are difficult to resolve.

I often use visceral manipulation in the treatment of children. The liver and kidneys are very important organs in children. I treat the liver in cases of recurrent infections, chronic fever, poor digestion, hypotonia, and dehydration. Children who are weak or whose development is delayed usually benefit from kidney manipulation, as do those with problems of the lower limbs. I combine treatment of the kidneys and bladder for enuresis.

In my experience the most common restrictions in young children affect the cranium, shoulders, and digestive system. For the first of these, cranial treatment is most effective; induction is recommended for the other two. I prefer to work on small children with the feet in my right hand and the head in my left. For example, to treat the very common right first rib problem, I twist the legs and lower body to the left to focus on the rib.

In children there is a strong link between problems of the digestive organs and cranial restrictions. Often, after two or three visceral manipulation sessions, I have observed the disappearance of reflux, regurgitation, and other malfunctions in infants. These could be resolved as well by cranial manipulation. I usually treat such cases with one hand over the stomach (specifically the hiatus) and the other over the lower occiput (foramen magnum). The technique consists

of establishing a smooth connection between the two hands. At the beginning of a treatment session when you pull the dura cephalad (using a slight "induction-like" pressure), the hiatus moves posteriorly; by the end of the session this does not occur.

Honesty obliges me to point out the frequent occurrence of neurological immaturity of various sphincters, which often resolves as time goes by. However, I have obtained results immediately after treatment sessions, which to me indicates a cause and effect relationship.

I have had much success treating relatively mild cases of pyloric stenosis; however, if the child cannot swallow without vomiting, manipulation is not useful. During treatment, it is important to have one hand anterior and the other posterior, working through both hands in both the transverse and sagittal planes.

Children with tenderness of the hepatic and splenic flexures or the sigmoid colon often have parasites. These are more common in the industrialized countries than most people think. Parasite-infested children will usually pick their nose, scratch various parts of their body (often including the anus, forearms, or eyelids), pull their ears, etc.

For children with chronic sinusitis (a common disorder), I order removal of all dairy products from the diet. Treatment aimed at improving the motility of the liver is often successful. On the other hand, I believe that children with chronic sore throats have problems of the immune system, and have used induction of the thymus and appendix very successfully in these cases.

Low back pain in children is rarely due to musculoskeletal causes. In children with low back pain, check the function of the viscera of the lower abdomen carefully; you will almost always find the cause there.

Babies always cry for a reason. A child who cries repeatedly should be checked thoroughly.

### JACQUES-MARIE MICHALLET'S RESEARCH

One problem in osteopathy is that we observe clinical results but are usually unable to document them in an objective fashion. The kidneys, however, are easily detected by ultrasonography, and their mobility can thus be precisely measured. Jacques-Marie Michallet used ultrasound to study the effects of visceral manipulation on the kidneys as his thesis project for his Diploma of Osteopathy here in France. I was honored to serve as his sponsor, and we are grateful to the imaging specialist Dr. Serge Cohen of Grenoble for making this research possible.

Michallet selected 25 subjects (seven men and 18 women) who had been treated by various osteopaths for presumed renal ptoses with symptoms such as extreme fatigue, dizzy spells, back pain, abdominal distention, muscular spasms, problems with arterial pressure, etc. The proportion of men and women in this study was fairly typical of that in our practice. Generally, 60% of our cases are women, but with renal cases the proportion is closer to 70% (see Chapter 9).

Because air in the colic flexures interferes with ultrasound, mobility of the right kidney was measured at its superior pole and that of the left kidney at its inferior pole. Mobility was measured after several forced inhalations and exhalations and the largest measurement was recorded. Of the 25 cases, 24 involved the right kidney; the left kidney tends to become more restricted rather than prolapsed.

Michallet's goal was to gather objective data concerning the extent of kidney mobility following manipulation. Some of the patients had previous intravenous urography showing strong evidence of a positive renal prolapse that subsequent ultrasonography failed to reveal. With the patient in a seated position, the kidneys were manipulated at about 7 P.M., before dinner. This time was chosen because the effects of gravity during the day increase ptosis (accentuating the problem), and because the abdomen is most easily manipulated when the stomach is empty.

In every case, the mobility of the treated kidney showed an immediate increase in amplitude (mean 18.7mm). The increase was less striking in brevilineal patients. Michallet did not stop at this stage of experimentation, but asked the patients to come back two months later. Of the 25 patients, 18 complied; in 16 of them, Michallet observed a further, delayed increase in mobility (mean 10mm). Thus, the mean increase in mobility among these 16 patients was 28.7mm!

The protocol for this experiment was quite strict. Dr. Cohen imposed many precautions to avoid any artifacts or placebo effects. Under these circumstances, the probability that the observed increase in mobility was due to chance is very low. These results bear witness to the undeniable effects of manipulation on the mobility of an organ. Some therapists had assured me that it was impossible to reach a kidney manually by the anterior route! I had to demonstrate the technique numerous times with fluoroscopy before they ultimately accepted the facts.

The delayed effect which was noted is proof that one needs merely to give the information to the body and to free the restriction, not treat the patient repeatedly over a prolonged period. We have nothing to do with re-education; let the body correct itself. From my experience, treatment once every three weeks seems to be enough, and positive results should be observable within four sessions. If not, the osteopathic treatment should be modified, or totally abandoned in favor of other approaches.

#### Recommendations

The absolute contraindications involve those organic lesions for which manipulation presents the risk of initiating an invasive process or causing vascular injury. For example, manipulation of a duodenal ulcer which is beginning to perforate could cause hemorrhage. Chapter 4 presents a detailed discussion of clinical symptoms of the stomach and duodenum which demand caution.

Another contraindication of abdominal manipulation is an aneurysm of the abdominal aorta. I have encountered several cases of aortic aneurysm in my practice and believe that this discovery and the subsequent surgery saved the life of the patients. You should be able to recognize aneurysms so that direct manipulation, which could be dangerous for the patient, can be avoided. I have never heard of manipulation leading to rupture of an aneurysm, but the walls of some aneurysms are so thin that this risk must be considered.

Another important point is that while patients may experience some tenderness during visceral manipulation, there should never be severe pain. If there is, stop the manipulation immediately and determine the reason for the pain. If you cannot do so, refer the patient to someone who can.

Advice to patients should reflect your clinical experience and lead to prevention of avoidable recurrences. Improving the subclavian circulation of a patient who, later that day, paints a ceiling, will not be particularly helpful. The patient must be careful in how he uses his body. Nonetheless, apart from a few specific movements to be avoided, I usually recommend to my patients that they change nothing in their normal physical routine.

Some patients with low back pain whose cause is neither discovered nor treated may be obliged to live at a slower pace for sev-

eral years in order to prevent a recurrence. Osteopathic treatments which address the cause can make this change in lifestyle unnecessary. Be careful with your advice and always assume that it will be followed; it should not be harmful to the physical harmony of the patient, nor pointlessly restrictive.

I believe that all problems come about from the compensation of the body to

chronic stresses. Treatment should be aimed at relieving those stresses and less concerned with the effects of recent trauma. For example, I live in an area surrounded by the Alps, yet I see more instances of acute low back pain resulting from bending to pick up small objects than from skiing dangerously. Is it really reasonable to keep a patient from doing a physical activity that helps them feel good?



# **CHAPTER 2**

# The Peritoneum

# CHAPTER CONTENTS

Greater Omentum 33
Mechanical Problems 34
Parietal Peritoneum ··· 34
Diagnosis of Restrictions 35
Listening · · · 35
Distensibility Test 36
Motility Test ··· 37
Treatment 37
Induction of the Peritoneum-Omentum 39
Conclusion · · · 39

# 2 / The Peritoneum

PROBLEMS WITH PERITONEAL structures rarely constitute a primary or causal pathology; however, these structures are almost always affected by problems of the abdominal organs, including laparotomy, infection, and trauma. In this chapter I shall augment the anatomical descriptions in *Visceral Manipulation* and describe several mobilization techniques for the peritoneum. These techniques should be performed before treatment of other organs. The greater omentum and anterior parietal peritoneum are manipulated by the same techniques.

# **Greater Omentum**

This division of the peritoneum originates as two visceral peritoneal folds covering the anterior and posterior surfaces of the stomach; the two folds unite at the greater curvature of the stomach and descend from there. The greater omentum then spreads out to cover most of the anterior surface of the small intestine, folds back on itself, and runs upward to attach to the anterior surface of the transverse colon (*Illustration 2-1*). It is continuous with the visceral peritoneum of the transverse colon and thereby with the mesocolon, which attaches the colon to the

posterior parietal peritoneum at the level of the kidneys. Laterally, the attachments of the greater omentum are often confused with the phrenicocolic ligaments.

The greater omentum is riddled with numerous vascular orifices, carries the vessels which supply the stomach, and is normally laden with adipose tissue which makes it easy to find upon dissection. It can be described as having four edges and two surfaces. The upper edge is fixed to the transverse colon, to the greater curvature of the stomach, and often to the phrenicocolic ligaments. The lateral edges rest upon the ascending and descending colons. The irregular lower edge hangs above the pubis and inguinal ligament, extending farther down on the left. The anterior and posterior surfaces face the anterior abdominal wall and the small intestine respectively.

The greater omentum undeniably has a mechanical protective role in the abdomen, i.e., acts as a shock absorber. It also has an important vascular function in the digestive system, as evidenced by the numerous vessels running through and across it. The adipose layer acts as an insulator, preventing rapid gain or loss of heat from the intestines. The greater omentum also contains large numbers of lymph nodes and therefore has

an immune function; it is affected by conditions such as appendicitis, other abdominal infections, tuberculosis, and abdominal cancers.

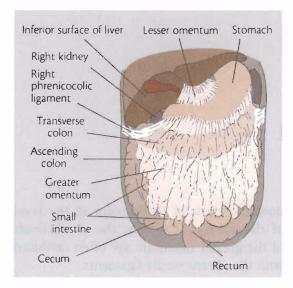

ILLUSTRATION 2-1
Greater Omentum (after Testut)

### **MECHANICAL PROBLEMS**

The greater omentum falls easily into the hernial "tracts" and often constitutes the major portion of hernias associated with the small intestine. As it extends lower down on the left, it penetrates more easily into the left hernial tracts.

Since it is often involved in cases of infection, the greater omentum can also create adhesions. Those affecting the small intestine can disturb intestinal transit, and produce a harmful effect on abdominal vascular circulation, particularly during periods of digestion or intense physical activity. These adhesions can also disturb intestinal mobility and motility. When you walk, bend over, etc., the intestine must be able to move freely within the abdominal cavity. A restriction of the greater omentum prevents this movement from taking place and produces spasms of the digestive and circulatory sys-

tems. When a patient has acute pain after running, consider a mechanical problem of the greater omentum. If the pain tends to be dull during digestion or after physical effort, think more of a reflex vascular abdominal problem originating in the greater omentum.

For various reasons, such as a prolapse of the stomach or transverse colon, the greater omentum can also prolapse. With a freely mobile prolapse, the patient feels only slight abdominal discomfort. However, if it is fixed by adhesions, the effects are more disabling and may affect the digestive or urinary organs and cause spasms of the diaphragin.

Prolapses of the greater omentum and stomach typically occur together and produce the same clinical symptoms. There is pulling of the phrenicocolic ligaments, which causes spasms of the colic flexures and accumulation of air in the colon. Movement of the diaphragm is affected, particularly with exhalation, because it is during this phase that there is an increase in tension of these structures.

# Parietal Peritoneum

The peritoneum is by far the most complex of the serous membranes. Its visceral portion covers the abdominal organs and forms structures such as the greater omentum and mesentery, while its parietal portion lines the abdominal cavity. Visceral manipulation requires the ability to reach and treat the parietal peritoneum.

Anteroinferiorly, the parietal peritoneum is supported by the median and medial umbilical ligaments (*Visceral Manipulation*, p. 160). Thin at the front, it thickens posteriorly, particularly in the lumbar area, and is lined by a subperitoneal adipose layer.

A part of the peritoneum called mesothelium secretes serous fluid which facilitates movement of the organs and sliding of the parietal and visceral layers. Let us also remember that the serous fluid plays a role in the transport of the ovum. It flows through the fimbriated end of the fallopian tube and enables the gliding of the ovum through the tube. If there is irritation or infection, secretion of this fluid may increase considerably and it becomes more viscous. This is why adhesions can develop very quickly, sometimes within only a few hours.

Surgical procedures often cause restrictions of the peritoneum. Laparoscopy often causes anterior peritoneal adhesions, usually 3-4cm below the umbilicus. These adhesions can lead to many problems, which are manifested when the patient bends backward. Because this moves the umbilicus farther from the pubis and stretches the anterior peritoneum, it will provoke pain at the point of restriction.

These adhesions are often the cause of visceral mechanical disturbances, as they disrupt sliding between the organs. Stretching of organs and ligaments then causes local pain and vascular spasms which disturb the patient and lead him to seek treatment. Because there are no objective signs, the symptom is treated as subjective and the patient as a hypochondriac. One such patient who complained of acute abdominal pain during digestion was found, on postmortem dissection (which I participated in), to have numerous abdominal adhesions which could have disturbed vascular circulation and intestinal transit.

# Diagnosis of Restrictions

It is not possible to distinguish with the fingers between the greater omentum and anterior parietal peritoneum, both of which are located just deep to the abdominal muscles. They are spread out like a cloth and to test

them you must choose two pressure points, the first being a fixed point and the second chosen to enable you to stretch the peritoneum and evaluate its elasticity. In order to avoid muscular contractions, you must initially choose pressure points at the intersection of muscles.

Anteriorly, such points are found along the external edges of the rectus abdominis muscle, directly underneath the costal attachments of the abdominal muscles, along the midline and inguinal ligament, around the umbilicus, and in the area above the pubic symphysis and in the groin (lateral to the inguinal falx). Laterally, such points are found in a triangular area bounded by the anterior edge of the latissimus dorsi, posterior edge of the external abdominal oblique muscle, and iliac crest. The posterior points are in Grynfeltt's triangle (also known as Lesshaft's space), which is bounded superiorly by R12 and the serratus posterior muscle, posteriorly by the quadratus lumborum, and anteriorly by the posterior edge of the internal abdominal oblique muscle.

#### LISTENING

Local listening can also be utilized here. To listen to the anterior peritoneum and greater omentum, put your two index fingers and thumbs at the superolateral and inferolateral aspects, respectively, of the rectus abdominis muscle, and focus on the anterior part of the body. For the lateral aspect of the peritoneum, the thumbs and index fingers are similarly placed but the little fingers are located as far laterally as possible. To listen to the posterior peritoneum, the middle fingers are placed just lateral to the transverse process of L3, and the rest of the hands on the posterolateral aspects of the trunk. If your hands are big enough, you can listen to the entire peritoneum without moving your hands. Local listening is performed as discussed in Chapter 1, i.e., your hands and mind are passive and attracting the patient's body. If there are problems with the peritoneum, they will usually be at the "corners" of the box formed by your hands (e.g., the right superolateral corner of the rectus abdominis). Always listen to the peritoneum after completing your other techniques.

#### **DISTENSIBILITY TEST**

This test involves fixing part of the peritoneum with one hand and stretching with the other, trying to eliminate all muscular participation by working between two muscles or two layers of muscles. It can be performed in either the seated (*Illustration* 2-2) or supine position.

For the anterosuperior test, place the fingers of your left hand on the left superolateral edge of the rectus abdominis and push them slightly posterior. The fingers of your right hand are symmetrically placed on the right superolateral edge of the same muscle. Either move one hand away from the other (which is being used as a fixed point), or move both of them away from each other, stretching the peritoneum and the greater omentum. Try to avoid any participation of the small intestine by not pushing too far posteriorly.

For another variation of this test, leave your left fingers in the superior position as described above and place the right hand on the inferolateral edge of the rectus abdominis, near the ileocecal junction or even lower. Stretch these two zones to evaluate the distensibility of the peritoneum. Alternatively, you can exert pressure at a point below the xiphoid and at another just behind the pubic symphysis and stretch the peritoneum between these points. There are many other possible variations to this test which I shall leave to your imagination.

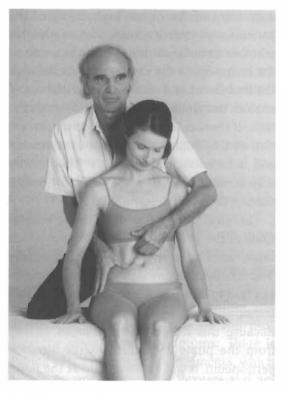

ILLUSTRATION 2-2
Peritoneum-Omentum Distensibility Test
(Seated Position)

Two important considerations are to avoid any involvement of adjacent viscera, and to cover the largest surface possible in order to obtain a true stretching effect, as if straightening out a tablecloth. Compare the elasticity of the left plane with that of the right plane, remembering that the omentum covers more of the left part of the abdomen.

Be aware of what the patient is feeling. The parietal peritoneum receives sensory fibers from the phrenic nerve, vagus nerve, and lumbar plexus; stretching should not be painful. Pain is often an indication of a restriction. Sometimes the patient is aware of deeper sensations which indicate zones of adhesion of other peritoneal folds (e.g., mesocolon, mesentery, lesser omentum). These folds are tested in the same manner as the viscera which they partition and support.

#### **MOTILITY TEST**

Peritoneal motility tests can be performed with the patient in the supine position with legs bent, or in the seated position. In the supine position (*Illustration 2-3*), place your two hands flat, fingers spread, on either side of the midline. Only their weight should be felt; let them listen. When the peritoneum is free of any adhesion or restriction, your hands will perform a slight supination, as if the thumbs were lifting up and the pisiforms were pushing into the abdomen. In the case of an adhesion or restriction, the palm moves toward the affected area.

Diagnosis for lesions located more deeply involves greater pressure from the hands. If you think you have found a peritoneal restriction, increase the manual pressure. If the motility test returns to normal, the restriction is confirmed to be relatively superficial. In practice, peritoneal lesions almost always affect the small intestine, while that is not necessarily true of the those of the greater omentum.

In a variation of this test, the patient is in the seated position with legs hanging down. Stand behind the patient and place your hands with the thumbs posteriorly in Grynfeltt's triangle and the fingers on the lateral part of the abdomen, avoiding the ribs. An advantage of this technique is that you have an important part of the abdomen under your fingers; however, a drawback is that it is relatively imprecise, since in this position the patient is relatively unbalanced and moves rather easily. Therefore, this version of the motility test lacks specificity. When there is restriction, you will usually feel the cylinder of the abdomen rotating around it. Corroborate this test with the supine version.

## Treatment

A direct treatment technique with the patient in the supine position consists of freeing the fixed planes implicated by the diagnostic tests, using stretching with one or both hands. For example, in the case of an omental restriction around the ileocecal junction, you can fix the area under the lateral edge of the rectus abdominis facing the cecum, and use the symmetrically opposite point for stretching. You may also fix the ileocecal area and stretch the right inguinal area, following with the area found above the pubic symphysis. You may even create counter-



ILLUSTRATION 2-3
Peritoneum-Omentum Motility Test
(Supine Position)

pressure at the level of Grynfeltt's triangle, on the subcostal peritoneal attachment, in front of the left or right phrenicocolic ligament, or in any suitable area. The treatment consists of rhythmic, gentle repetition of the stretching until the tissues release. In addition to these direct manipulations, you can perform indirect ones combining rotations of the torso or the lower limbs.

As a general rule, first try to stretch the superficial planes of the abdomen. All too often, I see students direct their fingers too deeply, liberating the sagittally-oriented deep peritoneal restrictions, but neglecting the superficial restrictions. The loosening of a deep restriction may have no influence at all on a superficial restriction.

A variation of this technique is performed with the patient in the seated position, both hands joined behind the head. Let us assume again that a restriction has been localized near the ileocecal junction. You pull both elbows to bring the patient into backward bending, left sidebending, and right rotation. With your free hand, fix the ileocecal zone to increase the stretching.

As noted above, the anterior and posterior portions of the greater omentum are attached to the stomach and transverse colon

respectively. To mobilize the omentum, one can mobilize these two viscera. Taking a pressure point slightly medial to each colic flexure (i.e., hepatic and splenic), lift the medial parts of the flexures superolaterally. If you do not use too much pressure, you can avoid affecting the colon. At the end of the movement, bend the patient backward. The transverse colon seems little affected by this technique because of its great natural mobility.

In a third version of the direct technique, the patient rests on his knees and elbows. Stand beside and slightly behind him (righthanded people usually work better if they stand to the patient's left with this position), and place the heels of each palm just lateral to the lateral edges of the rectus abdominis, with the fingers interlaced (Illustration 2-4). Stand close to the patient so that you can use your entire body to move him instead of just the hands. Draw the palms together (sometimes pulling them posteriorly first to increase the amount of flesh you can grasp), then move them anteriorly (i.e., toward the table top) while remaining focused on the restrictions. This technique stretches the skin, peritoneum, and small intestine. Because of the great amplitude of the stretch-

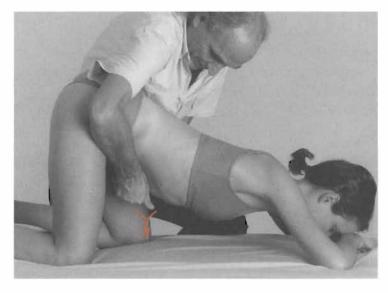

ILLUSTRATION 2-4
Peritoneum-Omentum Stretching
(Knee/Elbow Position)

ing, it affects the lateral and posterior, as well as anterior, parts of the peritoneum, and increases the efficacy of the technique. You can selectively focus on the anterior, lateral, or posterior part depending upon the location and direction of the restriction. It is often helpful to perform recoil at the beginning and end of this treatment.

Although manipulation of both kidneys affects the posterior parietal peritoneum, it is difficult to obtain simultaneous mobilization. In order to free posterior peritoneal restrictions, I use stretching of the psoas muscle, diaphragm, lower ribs, or upper lumbar and lower thoracic vertebrae. The latter are often restricted and their stretching is not always sufficient. A direct action thrust of these structures may be required to release posterior peritoneal restrictions.

# INDUCTION OF THE PERITONEUM-OMENTUM

The principle of this technique is always the same. First, perform some direct stretching of the area to stimulate the mechanoreceptors. Then follow the direction of the listening test while exaggerating the movement.

This technique is very suitable for pregnant women. It releases the tension of the tissues, which are constantly compressed. Use the position on elbows and knees for best results, which also helps the baby to be at ease in a bigger environment: a foretaste of the liberty outside the womb!

# Conclusion

I urge you to always remain aware of the important mechanical role of the peritoneum. A peritoneal restriction will disturb the cohesion and functioning of the abdominal organs. Even expert manipulation of the cecum without release of the peritoneum does not bring significant results! Finish your treatment with induction techniques. Remember the general rule for induction, i.e., in the beginning you follow or go toward the restriction; as the restriction releases, you progressively go away from it; at the end, the release is complete and the movement stops.



# **CHAPTER 3**

# The Gastroesophageal Junction

# CHAPTER CONTENTS

Physiology and Anatomy ··· 43
Pathology ··· 44
Hiatal Hernia 45
Clinical signs · · · 46
Esophageal Reflux 46
Symptoms · · · 47
Etiology · · · 48
Other Disorders 49
Diagnosis ··· 50
Diagnostic Manipulation 51
Aggravation/relief 51
Associated Skeletal Restrictions 52
Other Diagnostic Considerations 53
Treatment · · · 54
Direct Technique · · · 54
Recoil 54
General Induction of the Liver 55
Induction of the Cardia 55
Recommendations · · · 55
Advice to the Patient · · · 56

# 3 / The Gastroesophageal Junction

# Physiology and Anatomy

THE GASTROESOPHAGEAL JUNCTION and the bladder are the areas most subject to mechanical stresses, because both are located at zones of conflicting changes in pressure. The gastroesophageal junction is located where the thorax meets the abdomen, and the bladder where the abdomen meets the pelvis.

Intrathoracic pressure is negative (about -5cm H<sub>2</sub>0) to allow pulmonary expansion. Intraabdominal pressure is positive (about +5 to +10cm H<sub>2</sub>O). These two zones of opposing pressures are separated by the diaphragm, which contains several openings. The esophageal opening is surrounded by muscular and fibrous connective tissue, and can vary in diameter depending on respiratory and digestive activity. This opening must allow liquids and solids to pass into the stomach but prevent anything from returning into the esophagus; it is particularly important in preventing reflux of gastric secretions (esophageal reflux).

The gastroesophageal junction functions as a sphincter (I often refer to it as the "lower esophageal sphincter"), although technically it is not. It is an area of high pressure (between +5 and 10cm  $H_3$ 0) compared to that

within the stomach. It relaxes on swallowing before the esophageal peristaltic wave arrives, and remains closed during the night. Numerous factors (to be discussed) may interfere with its optimal functioning.

The diaphragm is in permanent motion and its esophageal opening must function while following this motion. This increases the forces that result from opposing pressures. With even slight changes of tone, elasticity, or extensibility of the fibromuscular system in this area, esophageal tissues are stretched and worn away because of diaphragmatic pounding. In acute periods they will be inflamed and irritated; when healed they will be fibrous and sclerosed. As a result, the shock-absorbing and occlusive functions of the gastroesophageal junction are impaired and malfunctions or illnesses (described below) develop. In order to clearly visualize the mobility of this junction, it is necessary to understand that in inhalation it is intra-abdominal, and in exhalation it is intrathoracic.

The gastroesophageal junction is an anatomical and physiological entity. Its proper function requires good tone and elasticity of the muscular fibers of the esophagus and of the cardia (upper part of the stomach), and that the cardia be neither too dilated nor

too contracted. The junction should not suffer abnormal constraints from its anatomical environment, which includes the heart, mediastinum, pleura, lungs, diaphragm, liver (spigelian lobe), gastric fundus, peritoneum, vertebral column, and ribs. Opening and closing of the junction are associated with clockwise and counterclockwise (respectively) rotation of the esophagus, viewed from above.

During dissections I have had the opportunity to see many types of connections between the mediastinal area and the gastroesophageal junction. The majority of autopsies were of subjects who had suffered from tuberculosis or other serious pulmonary illnesses. The junction exchanges fibers with the pleura and the mediastinum; when scar tissue is present, the anatomical harmony of the area is disrupted. Next to the junction is found the left triangular ligament of the liver, which can become fibrosed following hepatitis or trauma. In Visceral Manipulation, we described the incessant hammering action of the diaphragm and, to a lesser extent, of the heart. Restrictions in this area lead to problems with elasticity and distensibility and, as a result, structural lesions.

As it passes through the diaphragmatic opening, the abdominal esophagus is accompanied by the vagus nerves (left anterior and right posterior). A mechanical disturbance may cause pulling on these nerves and consequent serious vagal problems, which I will discuss later. Surgeons take great care when approaching this area because of the richness of the nerve supply here. The celiac plexus is very close (posterior and to the right) to the cardia.

The connective tissues of the hiatal region are peculiar in that they contain several contractile fibers. It may be that, some time ago when men were still walking on all fours, the gastroesophageal junction was supported by a real muscle and that the

contractile fibers constitute the vestiges of this muscle.

# Pathology

The forces of negative intrathoracic pressure attract the diaphragmatic region and the organs which hang from it. When the mechanical harmony of the gastroesophageal junction is broken, it is always the stomach which migrates toward the esophagus, and not the opposite. With certain ruptures or hernias of the anterior fibrous part of the diaphragm, the splenic flexure of the colon may enter the thorax (I have actually seen this). Pierre Mercier, my colleague, brought me a case of a migration of part of the pancreas into the thorax, another example of the strength of the forces in this area.

For normal functioning of the gastroesophageal junction, the following general elements must be present:

- · elastic and tonic diaphragm
- good longitudinal tension of the esophagus
- supple and distensible tissues which indirectly affect the junction (e.g., the psoas muscles via the diaphragm)
- a balance between thoracic and abdominal pressures
- · good general condition of the body.

There are other more specific requirements. The angle of the cardiac notch must be acute. This angle is reinforced by a fold of the mucosa. The stomach's air pocket contributes to the formation of the cardiac notch, the gastric fundus being found higher than the cardia. The portion of the diaphragm which forms the fibrous ring around the esophageal opening must have good tone and elasticity. The lining of the subdiaphragmatic aponeurosis, which anchors the esophageal base, must be intact. The existence of pressure

which compresses the portion of the diaphragm below the junction is necessary in order that the anatomical boundary between esophagus and stomach be maintained. This phenomenon (pressure reinforcing a sphincter-like function) is reminiscent of the pelvic manometric enclosure of the bladder.

When these conditions are not met, a hiatal hernia or esophageal reflux may occur.

#### HIATAI HERNIA

Normally, the entire stomach is inferior to the diaphragm (*Illustration 3-1*). In a hiatal hernia, some portion of the stomach passes into the thorax through the esophageal opening of the diaphragm. These hernias may be divided into sliding and unfolding types.

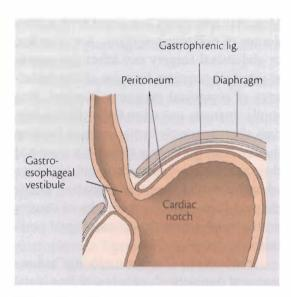

ILLUSTRATION 3-1
Diaphragmatic Hiatus (Normal Relationships)

The sliding (or esophageal) type (Illustration 3-2a) is the most common. In this type, the stomach and gastroesophageal junction migrate together into the thorax, sometimes to such an extent that they are

found above the diaphragmatic opening. On radiography, the esophagus seems to be shortened, the gastroesophageal junction being found in the thorax where abdominal pressures cannot reinforce it. In the unfolding (or paraesophageal) type of hernia (*Illustration 3-2b*), the cardia of the stomach passes through the diaphragmatic opening next to the gastroesophageal junction. This type of hernia is seen mostly in women. There can also be mixed hernias.

I have treated numerous patients who presented the symptoms of a hiatal hernia but without radiological confirmation. This situation may result from a spasm of the gastroesophageal junction or abnormal tension of the surrounding tissues, i.e., abnormal elasticity or distensibility of fibrous connective tissues, or disturbed tonus of muscular tissues. Consider the example of a spasm of the left hemidiaphragm due to too large a pocket of air in the stomach, or a restriction of the left sixth costovertebral articulation. These both present functional mechanical problems similar to those of a hiatal hernia; the diagnosis can only be made by osteopathic means.

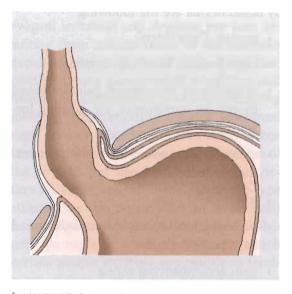

ILLUSTRATION 3-2A
Sliding (Esophageal) Hiatus Hernia

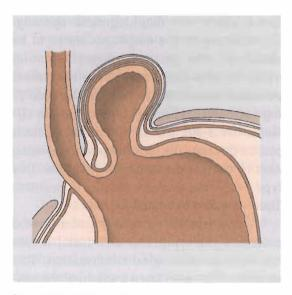

ILLUSTRATION 3-2B
Unfolding (Paraesophageal) Hiatus Hernia

## Clinical Signs

A frequent manifestation of hiatal hernias, especially the sliding type, is esophageal reflux (see below). Unfortunately, one cannot distinguish between hiatal hernia and simple esophageal reflux by using listening. Among the symptoms of esophageal reflux caused by hiatal hernia are the following:

- pyrosis ('heartburn')
- · regurgitation, belching, dysphagia
- epigastric or retrosternal pain worsened by certain movements, e.g., leaning forward
- stomach pain, watery and stringy vomiting, acidic breath
- · lower chest pain
- pain which is increased by coughing and enforced exhalation
- pain accompanying eating
- headaches which are often relieved by vomiting.

### **ESOPHAGEAL REFLUX**

I should note that a minor physiological esophageal reflux may exist normally when the gastroesophageal junction relaxes during sleep or after eating. This type is quickly overcome by esophageal peristalsis (which counters the reflux action) and saliva (which neutralizes the residual acid).

Other types of reflux are of more concern. The gastroesophageal junction needs good neurohormonal control and a good anatomical environment. There are several possible mechanisms for reflux. Periods of chaotic relaxation of muscle tissue around the gastroesophageal junction interfere with its sphincter-like function. Pressure within the stomach may exert too strong an effect on a hypotonic sphincter. Any abnormality of the mechanical pressures around the sphincter can also disturb its functioning. Muscular alterations can occur with scleroderma or following surgery. Any thoracic or abdominal surgery can affect the gastroesophageal junction because of the imbalance of reciprocal pressures involved. In a similar manner, one often finds inguinal hernias after seemingly benign surgery because the fibers of the rectus abdominis have had their normal interaction disrupted. However, when I mention muscular alteration in this chapter, I am referring to results of surgery on the esophagus or gastroesophageal junction.

Mechanisms of reflux involving "bad anatomical disposition" include a sliding hiatal hernia where the gastroesophageal junction is found in the thorax and abdominal pressure no longer reinforces it. A sliding hiatal hernia is the obvious example, but the slightest abnormality of tissues around the gastroesophageal junction can disturb it.

Neurohormonal alterations have an effect on the whole basic tone of the gastroesophageal junction. Common causative states are depression and pregnancy. Other circumstances which alter this tone are certain drugs (e.g., oral contraceptives, antidepressants, tranquilizers, sedatives), foods (e.g., chocolate, citrus fruits, coffee, cigarettes, wine, sulfites), and restrictions of supporting tissue which affect transmission of nerve impulses into and away from this area. Esophageal reflux associated with pregnancy is well known, and is often attributed to an increase in abdominal pressure. However, a more likely explanation may be a hormonal inhibition of sphincter-like function, analogous to stress incontinence of pregnancy.

Poor esophageal clearance is another possible mechanism. In all disorders involving alteration of the esophageal mucus (esophagitis, esophageal sclerosis, scleroderma, fibrous periesophageal tissues, idiopathic megaesophagus, etc.), clearance is abnormal. The gastroesophageal junction, as well as the esophagus itself, can be affected in this way.

With esophageal reflux, the pressure of the gastroesophageal junction is usually normal. This demonstrates that the cause of the problem must be somewhere else. Problems with neighboring organs may also produce reflux. When the stomach is prolapsed or fixed by adhesions, e.g., as the result of an ulcer, its attachments are strained. Stretching, particularly at the level of the gastrophrenic ligament and upper fundus, creates abnormal tensions of the cholinergic gastric fibers and vagus nerves. The gastroesophageal junction is thereby mechanically restricted and secretion of gastric acid increases, two conditions which can favor esophageal reflux. Other organs can pull the vagus nerves, e.g., the left extremity of the liver, or the membrane systems of the lungs and heart. Restrictions of L1-L2 are often found with abnormal anatomical tensions of the gastroesophageal junction.

### Symptoms

Pyrosis (heartburn) is the major digestive symptom of esophageal reflux. Regurgitation of food or stomach acid is often associated with a burning sensation starting below the xiphoid process and extending up behind the sternum. These symptoms are exaggerated by bending forward or by wearing tight belts or clothing which causes abdominal compression. Pyrosis is commonly found in pregnancy because of abdominal compression and hormonally-induced hypotonus of the sphincter (see above), and often increases after meals. Patients may incorrectly call this reflux burning sensation a "gastritis." Reflux may also cause indigestion and increased saliva production, perhaps because of vagal excitation and a physiological attempt to neutralize esophageal irritation. Patients suffering from pyrosis do not like sour foods (especially at the end of the meal) and are attracted to sweets. The breath is often acidic. Esophageal reflux often causes a spasm of the gastroesophageal junction and the diaphragm.

There are a variety of other symptoms without obvious relationship to the digestive system. They include: morning pharyngeal irritation and dryness; ear pain resulting from inflammation of the auditory canal; sensitivity of the left side of the face; nocturnal and postprandial coughing; and bronchitic, asthmatic-type attacks occurring mostly during periods of maximal nocturnal vagal activity (2 to 4 A.M.). The latter symptom results not only from acid irritation of the bronchi, but also from bronchoconstriction of vagal origin. These asthmatic-type attacks can also occur after an abnormally large meal or one eaten too quickly. This perhaps explains some good results which certain people attribute too readily to treatment of true asthma due to sensitivity or other problems of the bronchioles. These patients should be instructed to sleep with their head and upper back propped up.

Other symptoms include pseudo-angina (these lower chest pains are of vagal origin or possibly a symptom of esophageal irritation) and cardiorespiratory distress in the newborn. The latter was described in 1986 by Professor Charpoy of Marseille (Symposium at the Collège des Ormeaux at Le Havre). Esophageal reflux in infants is more often related to neurological maturation than to somatic development. That is, neurological maturation of the gastroesophageal junction is completed very late in intrauterine development. In the postpartum period, the sphincter may take six to eight weeks to become fully functional. Before the age of fifteen months, reflux is manifested primarily as digestive problems; after that time, respiratory problems surface. Other symptoms include sore throat, pharyngeal irritations, and asthma, which occurs in the morning and gets better as the day progresses. Sore throats from infection or other types of asthma do not improve over the course of the day.

Regurgitation is the rejection of esophageal or gastric contents, via the mouth, without particular effort or discomfort. It is not the same as esophageal reflux nor is it necessarily a sign of that condition. It is sometimes seen as early morning vomiting in alcoholics. Everyone, at some time, may have experienced regurgitation, often after breakfast. It is a common phenomenon which, typically, is due to the stomach having difficulties adapting to a large quantity of liquid.

Chronic esophageal reflux may result in peptic esophagitis, in which the lining of the esophagus is slowly destroyed. In this condition, the normal lining of the esophagus is replaced by sclerosed scar tissue to the point where stenoses result.

Any surgery may affect the esophageal hiatus. The peritoneum and all the thoracic

and abdominal tissues require a harmony between the mechanical forces they are exposed to. Every time this harmony is disrupted close to or even further away from the hiatus, the balance of reciprocal forces is disturbed and abnormal mechanical stresses result. These stresses will always affect the naturally weaker areas of the body, e.g., the inguinal canal and its orifices or the esophageal hiatus.

Dysphagia (difficulty in swallowing) after ingestion of solids, and especially liquids, can be a warning sign of cancer. There is a risk of cancer developing with chronic esophageal lesions. If there is any possibility of this, don't hesitate to obtain a radiographic or endoscopic exam.

## Etiology

Hiatal hernia and esophageal reflux do not always occur together. However, they do share similar predisposing factors. One important cause is loosening of connective tissues and loss of basic tonus with increasing age. Age per se is probably not the causative factor; these conditions are typically seen in patients around 35 and again around 50 years of age, and to me seem to be correlated with hormonal cycles. With acquired thoracic kyphosis, there is a change in the relationship between the gastroesophageal junction and the diaphragm, reducing the efficiency of the sphincter-like function.

Depression and other general disorders which affect the general tonus of the patient can be a factor in hypotonus of the gastroesophageal junction. Unusual efforts (coughing, sneezing, defecation, expectoration) which provoke significant rises in abdominal pressure (50 to 100cm  $\rm H_2O$ ) can irritate and injure the junction and its attachments. During pregnancy the increase of abdominal compression and hormonal changes cause esophageal reflux.

Menopause and the male climacteric

are periods of hormonal imbalance in which problems often occur. There are also other cycles, such as the changes that occur with the seasons, or changes in testosterone levels, which occur in the late 30s. Clinically, these cycles seem to be associated with development of reflux, but the mechanisms are not clear.

Surgery results in imbalanced tensions in all tissues associated with the scars. Certain occupations (besides the classic example of the pneumatic drill operator) can contribute to destabilization of the gastroesophageal junction, e.g., activities such as painting which necessitate raising the arms in the air. Sedentary work, particularly the vibrations associated with frequent traveling, contributes to loosening of the gastroesophageal junction attachments. Finally, a certain category of patients seems to be predisposed toward this type of pathology, for no obvious reason. Do they suffer from a congenital or hereditary malposition of the gastroesophageal junction?

Osteopaths know that asymptomatic restrictions can create lesions at a distance. Thus, restrictions of the diaphragmatic crura can affect the gastroesophageal junction. In fact, it is my experience that when there are upper lumbar restrictions in patients with problems of the gastroesophageal junction, therapeutic results will be better (when mobilization of those restrictions is included in the treatment) than with such patients without upper lumbar restrictions.

Cranial trauma can also have repercussions on the gastroesophageal junction, through abnormal stimulation of the vagal nerves as they exit through the jugular foramen. I have no objective proof of this etiology but the clinical facts speak for themselves. Still, the successes which I have had utilizing cranial manipulation with newborn infants should be interpreted with caution; sometimes the problem is a neurological

immaturity of the gastroesophageal junction which resolves itself in time. Does manipulation merely accompany a favorable evolution, or does it accelerate it?

Letting a hernia evolve by itself can sometimes cause serious risks. Surgical intervention may be necessary in cases of obstruction, perforation, strangulation, and hemorrhage. However, surgery should be avoided whenever possible and gentler techniques used instead.

### OTHER DISORDERS

At the beginning of this section, I wish to emphasize the care and reserve which a practitioner should always use in the presence of a pathology which may appear to be routine. As the reader has observed, disorders ranging from the trivial to the lifethreatening may share similar symptoms.

Cardiospasm refers to disordered motor function of the distal esophagus and failure of the gastric cardia to relax. This can lead to esophageal reflux because of abnormal tension of the cardia as well as the esophagus. Peristalsis is disrupted and the junction shortens. Subsequently, normal peristaltic contractions are replaced by disorderly stationary contractions and the junction does not shorten any more, reflecting a change in the esophagus' cholinergic innervation. One notices a rarefaction of Meissner's and Auerbach's plexuses. The stasis and dilatation of the esophagus result in its abnormal enlargement.

In cardioesophageal laceration (Mallory-Weiss syndrome), the mucosa of the gastroesophageal junction is longitudinally torn, a laceration which is accompanied by massive hemorrhage. This syndrome can be found after any process that adversely affects the gastroesophageal junction, e.g., vomiting, coughing, childbirth, difficult defecation, thoracic trauma, alcoholism, hiatal

hernia, and surgery in the area of the esophagus.

Esophageal perforations, which occur following intense coughing or vomiting, shock, or infection, are characterized by intense pain, air in the mediastinum accompanied by subcutaneous emphysema, and respiratory complications such as hemopneumothorax. The mediastinal pleura is attacked or even digested by the gastric juices. The results of these perforations indicate the significance of the pressures in this area.

*Subphrenic abscess* is characterized by retroscapular pain, abdominal pain, uncontrollable hiccoughing episodes, bronchial congestion, and fever.

Cruveilhier-Baumgarten syndrome is characterized by a very dilated paraumbilical venous system (like a medusa's head), portal hypertension, liver atrophy, splenomegaly, and varicose veins of the esophagus and cardia. These phenomena appear when stasis of the portal vein causes part of the venous blood to use the portal-cava anastomosis, leading to esophageal varicose veins and hemorrhoids. This syndrome is found with advanced age, pregnancy, depression, weight loss, liver problems, general fatigue, overeating, alcoholism, and unfavorable work positions.

Esophageal cancer is the fifth most common cancer in adult males, who are at greater risk than females. Symptoms include: progressive dysphagia that begins with solid foods and gradually progresses to include semisolid foods and finally liquids; anorexia; significant weight loss over a short period of time; retrosternal, thoracic, and cervical pain; retrosternal burning sensations after ingestion of hot drinks; blood-stained regurgitations; lymph node metastasis, particularly in the left supraclavicular fossa (known as a signal node or Virchow's node); and subcutaneous emphysema of the neck from mediastinitis.

Be very alert to any of the above conditions (except cardiospasm). They are absolute contraindications for direct manipulation of this area because of the risk of overwhelming hemorrhage.

In conclusion, most common disorders of the gastroesophageal junction are structural in origin. Osteopaths, of course, delight in structural lesions as we are most effective in treating them. You must check thoroughly for lesions of the junction itself, as well as neighboring structures. Your actions and degree of success will depend on the extent to which the tissues are fibrous. The more fibrous the tissues, the more structure you have to work with and therefore successful manipulation will lead to more dramatically significant changes.

# Diagnosis

In terms of general listening, it is difficult to differentiate problems of the gastroesophageal junction from those of the stomach. In both situations, the patient bends directly forward and then gently rotates to the left. With problems of the gastroesophageal junction, forward bending is more pronounced than it is for the stomach.

For local differential diagnosis of the gastroesophageal junction, place your hand on the patient's abdomen with the middle finger along the midline, heel on the umbilicus, and fingers slightly spread. The middle finger is pulled toward the xiphoid process and, gradually, the palm also moves up. The palm is then pulled backward, toward the vertebral column (T11) and very slightly to the left (the cardia is found a little to the left of the median line). At the end of the process the palm is flattened against and compresses the xiphoid process.

For diagnosis of the celiac plexus, the palm remains slightly inferior and to the right of the xiphoid process and rocks ei-

ther antero-posteriorly or from side to side. Celiac plexus problems are marked by superficial emotional problems or vagal dysfunction. For the liver, the middle finger is drawn to the right and the palm contacts the lower right costal margin. For the stomach, the middle finger moves to the left of the midline, and the palm is found between the umbilicus and the lower left costal margin.

Differential diagnosis is difficult with injuries to the lower parts of the pulmonary area. The palm does not stay against the xiphoid process but tends to move above it. With lateral pulmonary injury, the diagnosis is easier; the hand moves unmistakably onto the thorax. For the esophagus, the hand is attracted by and goes past the xiphoid process. At the same time, the hand is not pulled as deeply posterior as when listening to the gastroesophageal junction.

### DIAGNOSTIC MANIPULATION

In the presence of a hiatal hernia, pain in the area of the cardia increases with exhalation. With exhalation, the gastroesophageal junction is already in an intrathoracic position and forced exhalation increases its thoracic penetration, causing the pain sensation. However, forced inhalation also creates pain by forcing the supporting tissues of the junction to lengthen. During inhalation, the patient will stop before the end of the movement in order to prevent this stretching. Coughing and sneezing, as well as visceral manipulation causing the abdomen to move during periods when the diaphragm is still, will also stimulate this area and cause pain.

# Aggravation/relief

For hiatal hernia, an aggravation technique can be performed with the patient in the seated position. Place yourself behind the patient and place your fingers slightly below

and to the left of the xiphoid, and then move them in deeply as if you wished to reach the vertebral column (Illustration 3-3). The more the patient leans forward, the easier it is to go in deeply because of the relaxation of the rectus abdominis muscle, peritoneum, greater omentum, and stomach. At maximum penetration, without the technique being painful, bring the fingers superiorly and slightly to the right. The stomach is thus pushed posterosuperiorly (this has been verified by fluoroscopy). In the case of a hiatal hernia, you will immediately set off a sensation of retroxiphoidal pain comparable to that which the patient knows. This pain is often accompanied by nausea and a distinct malaise. If you need further confirmation because the patient's pain is more subtle, ask the patient to exhale deeply at the end of the technique. The pain may come back when you stretch the stomach inferiorly, especially if adhesions are present.

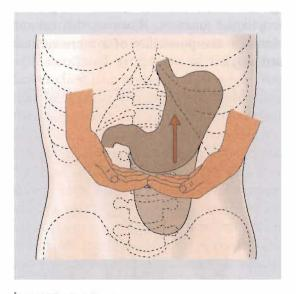

ILLUSTRATION 3-3
Aggravation Technique

At the end of the aggravation technique, quickly release the pressure (recoil technique). If the patient feels a deep irritation,

it means that the gastroesophageal junction and surrounding tissues are irritated, and probably fibrosed. If pain is felt during manipulation, it means that the stomach itself is irritated. Alternatively, press strongly on the left 11th costovertebral articulation or the posterior angle of R11 on the left. When there is irritation of the cardia, you will increase the discomfort or pain that the patient is feeling. This technique can be performed in isolation or actively accompanying inhalation.

The relief technique (*Illustration 3-4*) is performed in the seated position with the fingers subcostal, as with the aggravation technique. Move the abdominal fingers anteroinferiorly so as to relax the pressure of the gastroesophageal junction in the thorax. If the patient feels relief, this suggests a problem involving the gastroesophageal junction.

A diminution or accentuation of the symptoms in this manner supports the diagnosis of a mechanical lesion of the gastroesophageal junction. However, this cannot eliminate the possibility of a more serious pathology.

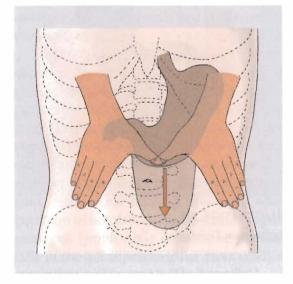

Relief Technique

# ASSOCIATED SKELETAL RESTRICTIONS

Restrictions of the cervical column frequently accompany problems of the gastroesophageal junction. Restrictions are a little more common on the left, accompanied by those of the sternoclavicular joint, and may reflect abnormal tension of the fasciae which join the cervical column and gastroesophageal junction, or alternatively irritation of the vagus and phrenic nerves.

Restrictions of the thoracic vertebrae and ribs may also be involved. The 11th left costovertebral articulation, and R7 on the left, correspond to the posterior and anterior anatomical projections of the cardia respectively. Sensitivity or pain upon palpation of the 7th costochondral articulation suggests restriction of the cardia.

T12, L1, L2, and L3 can become fixed because of mechanical irritation and correspond to the diaphragmatic crura. These restrictions are more serious when on the left and decrease the mobility of the left hemidiaphragm, as you can see when watching the patient breathe. These reflex restrictions of thoracic vertebrae produce sensitivity but not complete loss of mobility. In such cases, backward bending causes retroxiphoidal pain through stretching of the gastroesophageal junction. The patient often reacts by holding his breath. Forward bending will immediately stop this type of pain.

The gastroesophageal junction may also affect certain parts of the body that are known to become restricted for a wide variety of reasons. For example, the left sacroiliac articulation may become restricted secondarily to problems in many other areas, and for this reason is sometimes referred to as the body's "waste basket." Similarly, the psoas muscles are often involved in various disorders, but are seldom a cause themselves. The left psoas is often spasmed in

patients with gastroesophageal problems, in part because its attachments exchange fibers with the diaphragm. The sympathetic nerves which traverse it can also become irritated in this situation.

# OTHER DIAGNOSTIC CONSIDERATIONS

Patients with problems of the gastroesophageal junction have a tendency to stand bent forward with the right shoulder slightly forward, and the left shoulder back and lowered. The slight left rotation seems to result from the cardia bending obliquely at the bottom on the left.

Perhaps because of the involvement of the vagus and phrenic nerves, the Adson-Wright test is usually positive on the left when there are problems of the gastroesophageal junction. It is instructive to perform an Adson-Wright test while also performing a relief movement. Take the pulse in one hand, and with the other create a compression/inhibition point of the anterior projection of the cardia, toward the 7th costochondral cartilage. With a mechanical problem of the gastroesophageal junction, this technique will cause the radial pulse to quickly improve or return. With a hiatal hernia, the cervical/thoracic fasciae are often more tense on the left. These tensions can also render the Adson-Wright test positive. Left systolic pressure is sometimes lower, but this is more rare than with problems of the stomach itself.

Problems of the gastroesophageal junction can produce many other distant symptoms. Left cervical neck pain and cervical/brachial neuralgia may occur, due to irritation of the cervical/brachial plexuses provoked by the phrenic nerve and excessive tension of the cervical fasciae. There may also be isolated arm pain, classified as ten-

dinitis or epicondylitis. These may be due to an irritation of the radial nerve transmitted from the cervical spine at the level of C6-C7. The 4th left costochondral space is often sensitive. This is manifested in women as mammary pain and in men as lower chest pain. For the same reason as with neck pain, glenohumeral periarthritis may be found on the left. You can perform a glenohumeral test using one hand to test the left shoulder and the other to inhibit the anterior projection of the cardia, or by using a relief movement.

The most common cranial lesions related to gastroesophageal dysfunction are found at the level of the left temporomandibular joint, left occipitomastoid suture, and, in newborns, the jugular foramen. As mentioned above, neurological maturation of the gastroesophageal junction in infants takes place gradually, and esophageal reflux generally resolves over time.

A hiatal hernia can be responsible for vagal irritations which can cause a feeling of faintness or even brief loss of consciousness and associated symptoms of indigestion. Lower chest pain is also of vagal origin. You may treat patients (usually men) who have the disagreeable sensation of "feeling their heart" and sometimes an electric, daggerthrust type of tearing sensation in the chest. Such patients may be convinced that they suffer from a heart disease, and request various cardiological examinations, which are all negative. They may then have their symptoms labeled as "psychosomatic" and feel abandoned. We all know how worrying it is to feel cardiac pain. Stretching of the vagus nerve can irritate the heart, and chest pain is almost always accompanied by a restriction of the 4th left costochondral articulation. This type of restriction is rare in real cardiac problems, while restrictions of T4 itself are relatively common.

## Treatment

The purpose of treatment is to reinforce and relax the gastroesophageal junction by induction focused on this area, and to free any fibromuscular restrictions of the junction and surrounding structures.

## **DIRECT TECHNIQUE**

Place the patient in the seated position, hands behind the base of the neck with fingers interlaced. At the beginning, this is the same position as for the relief technique described above.

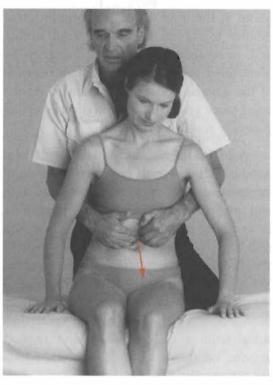

Local Direct Technique

Place your fingers 3-4cm under the xiphoid process and slightly to the left of the midline. Delicately and progressively push the fingers inward past the liver until you reach the limit of discomfort. Gently relax the pressure so as not to create a guarding

reflex. If you cannot reach the liver, get as close as you can. Leave your left hand in place, using it as an anchor point for the stomach. With your right hand, backward bend the patient by using the elbows. The distance from the xiphoid to the umbilicus is thus increased and the stomach is pulled downward, lowering the cardia and pulling the gastroesophageal junction out of the thorax.

Repeat this technique 5-6 times until pain is reduced. In a few sessions, the tissues of the gastroesophageal junction will recover their natural distensibility. Since the cardia faces downward and to the left, stretching of the thorax upward and to the right will increase the efficiency of the technique.

A variation of this technique is performed in the same position (*Illustration 3-5*). Place both hands in the abdominal position and apply movements of the fingers downward and slightly anteriorly. Move the fingers from top to bottom to reach the areas (there are usually three or four) which feel tight. With thin and supple patients you can perform this technique with the fingers very high up, underneath the left extremity of the liver (which is anterior to the stomach), against the gastroesophageal junction.

#### **RECOIL**

A hepatic recoil technique is very helpful in treating gastroesophageal restrictions. It is also performed in the seated position. Establish a pressure point under the liver, with the two hands near the attachments of the left and right triangular ligaments. Push the liver posterosuperiorly, release it quickly, and repeat the movement 3-4 times. Initially, this movement will be painful as it goes toward the lesion, but the pain will progressively disappear. This very effective technique frees the connective fibers around the gastroesophageal junction which affect the liver

# GENERAL INDUCTION OF THE LIVER

In my opinion, this is the most effective technique for freeing the gastroesophageal junction. As we have seen above, the liver is located anterior to the junction and the two are closely linked to each other. The purpose of this technique is to lift the liver in order to free all the fibers of the gastroesophageal junction.

Have the patient sit in front of you. Place the fingers of your right hand under the liver, facing the right triangular ligament, and the fingers of your left hand facing the left triangular ligament. Directly lift the liver to stimulate the mechanoreceptors of its attachments. This maneuver should not cause any pain. Slightly let go of the liver and let it move in the direction of the listening, while exaggerating the movement. You will frequently feel how the liver actually changes its position. If that happens, the gastroesophageal junction immediately recovers its mechanical harmony with the liver, causing high hopes for a positive outcome.

## **INDUCTION OF THE CARDIA**

For an induction technique of the cardia, place the patient in the seated position. Put one hand posteriorly at the level of the 11th left costovertebral articulation, and the other anteriorly on the 7th left costochondral cartilage. Initially, the anterior hand presses on the thorax in the direction of the posterior hand, and both hands move slightly inferiorly. Sometimes there are also slight lateral movements. The hands work in concert, and, as the tissues begin to release, you will feel a separation between the hands, signaling the end of manipulation. This technique has a passive aspect (the induction consists of following the tissues), but you also move your hands actively toward the cardia. The technique seems to act above all on spasms of the gastroesophageal junction and is a very powerful treatment for all the attachments in the area (including those of the pericardium, pleura, stomach, and liver). You can also perform this technique with the patient in the supine position, which is less work for you but not quite as effective, since the pull of gravity toward the feet is not utilized.

# Recommendations

When dealing with a particularly fibrosed gastroesophageal junction which is limited by the left hemidiaphragm, try stretching the psoas. Such stretching has a pronounced effect on a hiatal hernia. There are many effective ways to stretch the psoas. I prefer either the prone or lateral recumbent position, where one hand stabilizes the sacrum and pelvis while the other extends the thigh.

For greatest effectiveness, these techniques must be performed in a specific order:

- Free the areas of attachment of the liver.
- Free the pylorus and the stomach (fundal area).
- Free the gastroesophageal junction.
- Perform a general induction of the liver.
- Manipulate major skeletal restrictions which persist, particularly those of the costochondral articulations.
- Use the induction technique for the cardia described above.
- Normalize cranial restrictions.

This sequence allows the successive elimination of all vertebral and cranial restrictions which are reflexive in nature, and enables you to concentrate on those which are most primary.

Beware of these symptoms: rapid weight loss, dysphagia, blood-stained regurgitation, left supraclavicular nodes, or subcutaneous

### CHAPTER 3 / THE GASTROESOPHAGEAL JUNCTION

emphysema. Any of these may indicate malignancy or some other serious condition.

### **ADVICE TO THE PATIENT**

In cases of hiatalhernia or esophageal reflux, the patient should be advised as follows:

- Do not go to sleep immediately after a meal.
- Do not wear tight belts or clothing.
- · Sleep on a fairly high pillow.
- Avoid staying in a forward bending or reverse Trendelenburg position.
- Sleep with the head and upper thorax on a pillow.
- Do not hold the arms in the air and head tilted back for a long time.

- When straining, try to hold onto the lower part of the ribs with the hands.
- Avoid constipation. Be careful about eating oranges, chocolate, coffee, tea, alcohol, fats, vinegar, mustard, and tobacco.

These foods may, however, be well tolerated depending upon the hour of ingestion. For example, oranges are better tolerated at the beginning of a meal. Chocolate and alcohol should be especially avoided in the evening before going to bed. Other foods may be toxic in specific combinations or depending on specific physiological conditions. Female patients should avoid all these foods just before menstruation because of the hormonal effects on the gastroesophageal junction.



# CHAPTER 4

# The Stomach and Duodenum

### CHAPTER CONTENTS

```
Physiology and Anatomy ... 59
Pathology ··· 61
    General Symptoms ... 61
         Vomiting · · · 61
         Bleeding ... 61
    Gastric Prolapse ... 62
         Symptoms ... 64
    Other Disorders ... 64
    Ulcer ··· 66
    Cancer ··· 67
Diagnosis ... 67
    Local Differential Diagnosis -- 67
    Diagnostic Manipulation ... 79
    Associated Skeletal Restrictions -- 70
    Other Diagnostic Considerations ... 70
Treatment ··· 71
    Indications -- 71
    Local Treatment ... 71
         Gastric prolapse ... 71
         Recoil ... 72
```

# **CHAPTER 4 / CONTENTS**

Mobility · · · 72
Induction ··· 72
Direct Frontal Techniques 72
Pylorus · · · 74
Direct technique 74
Induction · · · 76
Duodenum ··· 76
Sphincter of Oddi 77
Induction · · · 77
Remarks · · · 77
Recommendations · · · 77
Emotional Relationships 78
Gender · · · 78
Appearance and ambition 78
Aggression 78
Guilt · · · 78
Advice to the Petient 79

# 4 / The Stomach and Duodenum

I HAVE SEPARATED the discussion of the stomach from that of the gastroesophageal junction purely for didactic reasons. The cardia and gastric fundus are integral parts of the stomach. Naturally, their mechanical conflicts (see Chapter 3) are also applicable to this chapter.

# Physiology and Anatomy

The stomach is drawn toward the diaphragm as if by a magnet and is flattened underneath it. Forces associated with respiration pull the fibers of the cardia, cardiac notch, and gastric fundus upward and slightly toward the back. The stomach's superior attachment system is essentially represented by the gastrophrenic ligament which is often overutilized and becomes fibrosed, thereby exerting too great a tension on the gastric mucosa and muscles into which it is inserted.

Pressure immediately below the diaphragm is around -5cm  $\rm H_2O$ , but increases rapidly toward the central abdomen, up to + 10cm near the umbilicus. Thus, within a few centimeters, the pressures exerted on the stomach are reversed. If the superior attachments and the portion of the stomach next to the diaphragm become irritated,

swollen, etc., transmission of these pressures via the diaphragm is disturbed. The negative pressures adjacent to the diaphragm become positive and mechanical conflicts inevitably result.

The stomach is contiguous with the left hemidiaphragm, which is more fibrous anteriorly and receives most of its innervation from the phrenic nerve, which also receives sensory information from the peritoneum to which it is attached.

The stomach leaves a large impression on the left lobe of the liver, both organs being connected by the lesser omentum. Because of this interdependence, the two organs must always be considered together in diagnosis and treatment.

Via the diaphragm, the stomach has a relationship with the heart and its coverings, as shown by the common occurrence of lower chest pain originating with the stomach but perceived near the heart. The lungs and pleurae are also attached to the diaphragm. Thus, pulmonary pathologies can affect the stomach via the diaphragm.

The area where the anterior surface of the stomach is in direct contact with the anterior abdominal wall is called Labbe's triangle. This triangle is bounded inferiorly by a horizontal line through the lower edge of the cartilage of R9, laterally by the costal margin, and on the right by the liver. Listening usually takes place between the liver and the left costal margin. Traube's semilunar space is found in the left anterior part of the lower thorax. This space is bounded medially by the left side of the sternum, superiorly by an oblique line going from the sixth costal cartilage to the lower aspect of R8-9, and inferiorly by the costal margin. In this space there are no vibrations which can be felt with palpation, and respiratory noises can be heard with auscultation.

Restrictions of the costovertebral articulations are pathogenic for the stomach. Manipulation of the stomach without adjustment of such restrictions is not a complete treatment. Osteopaths are always conscious of vertebral articulations but often forget the costovertebral articulations, which, in my opinion, are equally (or possibly more) important. As with the other viscera, dysfunctions of many distant parts of the body may affect the stomach. Specifically, the clavicle and the first and second sternocostal articulations are often involved.

The stomach is protected against chemical, mechanical, and (particularly) thermal damage by a mucous membrane. For example, most people are able to drink coffee at temperatures of 50-70°C, more than the maximum temperature that the skin can support. Paradoxically, the stomach is better at withstanding this type of abuse than it is at handling stress-related reactions. It is likely to be irritated when acid and basic secretions are present simultaneously (or serially); ulcers are often found in these cases. When the stomach is distended, the pylorus secretes the hormone gastrin. Gastric evacuation increases when the ileum is active or externally stimulated, which allows us to utilize certain techniques applied to the ileum for treatment of the stomach.

The upper part of the stomach is cholinergic (i.e., stimulated by acetylcholine from autonomic nerve fibers). Mechanoreceptors in the stomach, when excited, release gastric secretions such as HCl which, in large quantities, can become toxic. Cholinergic reactions of the fundal area may be involved in some stomach pains and diseases of mechanical origin. Contrary to popular belief, practically no iron is absorbed in the stomach. However, HCl and an "intrinsic factor" secreted by the stomach lining are essential for absorption of vitamin B12, which is needed for red blood cell formation.

The pylorus prevents reflux into the stomach when the pressure in the superior duodenum increases, and brings large particles back toward the stomach for more mechanical digestion. When the pylorus is open (e.g., when the stomach is empty), it is located to the left of the midline; when the pylorus is contracted (or the person is nervous and tense), it is to the right. I believe that the pylorus, like the gastroesophageal junction, may act as a sphincter, although few gastroenterologists would agree with me. I must admit that, seen from the inside, it does not resemble a sphincter. During several experiments using fiber optics, I noticed that it is nearly always open. However, it is in fact a contractile muscular structure with a few circular fibers. If these remain contracted, they can cause pyloric spasms which can be easily felt externally. For this reason, I consider the pylorus as having sphincter-like reflexogenic properties.

When the pyloric area is mechanically distended or exposed to an alkaline solution, gastrin is secreted. Gastrin has the effect of increasing gastric acid and peptic secretions, gastric and intestinal motility, exogenous pancreatic secretions, biliary output, and tonus of the gastroesophageal junction.

Slight mechanical disturbances or spasms may cause major physiological dis-

orders. Finding and treating a pyloric restriction sometimes gives us unexpectedly great results. Remember that 55% of duodenal contractions take place when the antral region contracts or is stimulated. This gives the pylorus a major influence on the duodenum. During digestion, the pylorus allows transit from the stomach to the duodenum approximately three times per minute.

Anatomy of the duodenum has been described previously (*Visceral Manipulation*, pp. 103-104). The four portions of the duodenum, leading from the stomach to the large intestine, will be referred to here as the superior, descending, inferior, and ascending duodenum respectively.

# **Pathology**

### **GENERAL SYMPTOMS**

The most common general symptom of stomach and duodenal dysfunction is epigastric pain. This will be discussed at length below, in the sections on ulcer, cancer, and prolapse. Here we will cover a number of systemic symptoms relating in various degrees to the stomach. They should be well understood before manipulation of the stomach is considered.

Aerophagy (swallowing of air), abdominal distention, and flatulence are symptoms (not diseases) accompanied by diverse indispositions. They may be associated with compulsive belching after swallowing air (also known as swallower's twitch), gastric atonia or hypotonia, or pyloric spasms. These symptoms may result from dyspepsia, prolapse, ulcer, neoplasms, etc., or disorders of other organs (e.g., cholecystitis, appendicitis, angina pectoris, hepatic insufficiency, etc.). One could even say that they exist with each of these illnesses and that you cannot use them as conclusive evidence to diagnose any one of them.

## Vomiting

Vomiting caused by stomach pain immediately relieves that pain. It is often provoked in cases of hypersthenic or ulcerous stomach disorders, and is often acidic. For projectile vomiting without nausea, malaise, anxiety, or faintness, one must consider direct stimulation from the medulla resulting from endocranial hypertension (tumor, abscess, meningitis, etc.). Aqueous vomiting, made up of nearly pure gastric juices, is very acidic and accompanied by intense pyrosis. It is found with hyperchlorhydria and ulcers with significant acid secretion. Mucous and stringy vomiting is the classic early morning vomiting of viscous secretions observed in alcoholic gastritis.

Odorless vomiting of intact food suggests an esophageal diverticulum. Vomiting of acidic and burning partially-digested food with a sour smell, on the other hand, suggests hyperchlorhydria. Delayed vomiting of little-digested food indicates a reduction in gastric juice secretion, whereby the bolus is inadequately digested. Very delayed vomiting involves remnants of food ingested one or more days before and suggests a stenotic disorder of the pylorus. Recent physiological studies show that food can take up to five days to pass through the digestive system.

Vomiting of bile is often found in gastric pathologies when the patient has already vomited his gastric contents, and thereafter vomits a green liquid which is made up of vesicular bile and then of hepatic bile which is pale yellow. With vomiting of blood, you must make the proper studies to be sure that it is of gastric (and not respiratory, esophageal or duodenal) origin.

## **Bleeding**

A gastric ulcer involves abundant hemorrhaging of bright red, fresh blood. With a duodenal ulcer, there is hematemesis (vomiting

of blood of all origins), always followed by a significant melena (anal evacuation of black blood, which looks like tar, mixed with the stools). With cancer, there are small repeated hemorrhages of black (occasionally red) blood which has been more or less digested. If melena is abundant, one must consider a pyloric or duodenal ulcer which evacuates by the intestinal route. Discrete or repeated melena suggests small hemorrhages from an ulcer. However, copious melena may reflect a neoplasm or, more rarely, gastritis resulting from a hiatal or diaphragmatic hernia.

### **GASTRIC PROLAPSE**

There are, essentially, two types of mechanical gastric pathology. The superior type involves the movement of part of the stomach into the diaphragmatic opening through which the esophagus passes (see Chapter 3). The superoinferior type is illustrated in the case of a gastric prolapse. This is really more a case of excessive lengthening of the stomach than of a true prolapse, in which the fundus is no longer contiguous with the diaphragm (very rare). I use the term here because of its common usage. Traditional gastroenterologists do not generally consider gastric prolapses pathological. I believe that this view comes from paying insufficient attention to the functional aspects of the body. To be sure, some prolapses remain asymptomatic, but others produce obvious dysfunction, especially when gastric mobility is affected. I believe that the difference is in this mobility itself, i.e., prolapses without disturbance of mobility are often asymptomatic, while those with disturbance of mobility are likely to be pathological.

The upper part of the stomach is drawn upward by the diaphragm and the lower part downward by gravity (*Illustration 4-1*). With age, the organs tend to slide downward: movement of even a few centimeters

is enough to alter the pressures which affect the stomach.

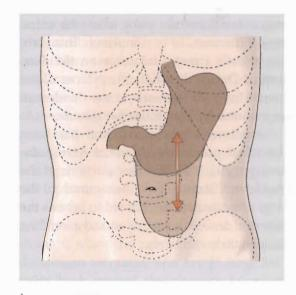

ILLUSTRATION 4-1
Pressures on the Stomach

As noted (Chapter 3), pressure adjacent to the diaphragm is negative (approximately -5cm H<sub>2</sub>O), but increases quickly to +5 to 10cm H<sub>2</sub>O in the superior fundal region and +10 to 15cm H<sub>2</sub>O at the level of the umbilicus. Pressures may increase further below the umbilicus, from +20 to 30cm H<sub>2</sub>O at the junction of the abdomen and pelvis. Clearly, the superior and inferior extremes of the stomach are subject to different pressures and mechanical restrictions. Movement of the inferior part downward, past its normal anatomical limits, results in stretching of all the mechanical structures which attach to it.

There are various causes of gastric prolapse. The tension of pleural and pulmonary tissues diminishes with age and disturbs the balance of abdominal pressures. The greater omentum and small intestine move gradually downward, pulling the stomach with them. This type of prolapse often involves the mesenteric root following a line going from the ileocecal junction to the umbilicus. Look carefully at your patients and you will note this phenomenon. With age, the tissues of the abdominal wall lose their tonicity, elasticity, and extensibility. Acquired kyphosis (exaggeration of the normal curve of the thoracic spine) can also contribute to gastric prolapse, in a manner analogous to that of a tie which moves down as you lean forward.

Pregnancy and childbirth are also frequent causes of gastric prolapse. Increases of abdominal pressure may be involved, but the major causes are hormonally-induced hypotonus of the supporting tissues and the processes of labor and childbirth. Delivery which takes place too quickly and which is carried out via heavy-handed obstetrical techniques such as artificial hormonal induction, without taking the natural uterine contractions into consideration, is very likely to cause prolapse of the stomach, as well as of other organs (kidneys, bladder, uterus). I have been struck by the high number of gastric prolapses seen in postpartum patients. Fortunately, however, they often resolve themselves.

Uterine retroversion is so common (*Visceral Manipulation*, p. 178) that one forgets that it can affect other visceral articulations. It leaves a space which the greater omentum and small intestine tend to fill up, taking the stomach with them. The perineum (playing the role of an inferior diaphragm) and certain pelvic muscles (e.g., internal obturator) loosen after pregnancy and uterine retroversion. This allows all the organs of the digestive and urogenital systems to move downward.

Abdominal scars, whether of surgical, traumatic, or infectious origin, contribute to the destabilization of good visceral disposition.

Predisposing factors listed for hiatal hernia and esophageal reflux in the previous chapter may contribute to gastric prolapse as well. Depression and other debilitating illnesses, which may affect postural tone via changes in connective tissues and muscle, are also possible factors.

Some stomachs are congenitally prolapsed. I have seen children in whom the stomach reached the level of the pubis. Often, congenital prolapse is better tolerated than that which is acquired.

I cannot say that skeletal restrictions are causes of prolapses, but their existence does affect gastric mobility. This can be utilized when faced with the failure of manipulating only the stomach itself.

Trauma from falls on the sacrum or coccyx are more likely to affect dense organs, such as the kidneys, but may also affect the stomach. I believe that restrictions and even prolapses of the stomach are more due to effects on the sympathetic and parasympathetic systems, which may also affect the general tonicity of the stomach and contribute to gastric spasms.

There are also restrictions within the stomach. This organ is like a water-filled balloon inside another water-filled balloon. Air in the stomach rises, forming a superior air pocket. Liquids and solids, on the other hand, collect at the bottom and often lower the level of the pyloric antrum, a phenomenon which can be verified with barium fluoroscopy. The stomach can be filled up without any change in the pressure against its walls. This is because as more is ingested, the walls of the stomach expand, volume increases, and pressure remains constant.

Given a certain density of food (e.g., mashed potatoes), and bad ingestion habits (fast eating without chewing), internal forces exerted upon the stomach may become excessive. After thousands of meals eaten too quickly, the stomach may become distended more rapidly. I don't believe that this is a major cause of prolapse, but it certainly contributes.

### Symptoms

Among the symptoms of gastric prolapse are the following:

- A constant sensation of heaviness in the abdomen, which is worse after meals.
- Deep inspiration increases the discomfort and produces a sense of malaise. I believe that the discomfort is caused by excessive stimulation of the vagus nerve fibers supplying the cardia. Sometimes, expiration can also be difficult.
- A classic symptom is the need to loosen the belt or some article of clothing while eating.
- Discomfort with straining (coughing, defecation, etc.) is a frequent symptom of prolapse. Stomach pain is often wrongly diagnosed as gastritis (destruction of the stomach cells). I have found through the objective means of endoscopy that irritation and inflammation of the gastric wall can occur without the cellular damage necessary for a diagnosis of gastritis.
- Pyrosis, esophageal reflux, and duodenal reflux only accompany serious prolapses.
- Positional discomfort from the arms-up or head-backward positions is common to all prolapses. This is due to the generalized stretching of visceral ligaments and membranes, and probably to stimulation of the vagus and phrenic nerves as well.
- Commonly, the patient begins a meal with normal appetite and suddenly is no longer hungry.
- Headache occurring at the end of a large meal.
- When gently shaking the abdomen, one hears a sloshing sound like water being stirred. If this continues long after ingestion of a meal, it signifies incomplete emptying of the stomach.

- The stomach functions at a reduced rate and the patient has the impression of never having finished digesting. This dyspepsia is accompanied by flatulence and frequent belching, which are attempts by the body to normalize gastric pressure.
- The patient complains of vertebral and rib pain focused around T6.
- For relief, the patient deliberately induces vomiting in order to empty the stomach and thereby avoid the pulling in the epigastric region due to a full stomach.
   Vomiting also relieves headaches.
- The patient limits what he eats (because he knows it causes discomfort) and consequently loses weight. Anorexia is not really the appropriate term in this situation as there is no psychological component. The word "hyporexia" would be more accurate.
- Radiography may reveal a very long stomach in the form of an egg-timer, the pyloric antrum reaching the pubis (see *Illustration 1-8*).
- The patient assumes a position of forward bending (more pronounced after a meal or at the end of the day) in order to shorten the distance between the gastric fundus and the pyloric antrum. The patient requires a pillow for sleeping.
- A typical patient is tall and slim (especially men) and with little muscle tone (especially women).

#### OTHER DISORDERS

Stomach pains may be of muscular origin (exaggerated stomach contractions and spasms), mucosal origin (burning pain), nervous origin (pain as in the above two types accompanied by nerve pain from the celiac plexus), or a combination.

Functional dyspepsia may be of two types. Hypochlorhydric dyspepsia is characterized by:

- dry mouth with the sensation of an object in the throat
- dysphagia, nausea, headaches, or anorexia
- belching, swelling, or distention
- discomfort or pain before or after breakfast
- good general condition (nervous people have sudden attacks)
- slow and laborious digestion accompanied by a sense of sickness.

Hyperchlorhydric dyspepsia (often confused with gastritis) is characterized by:

- · gastric hypertonia
- · painful and difficult digestion
- a burning sensation and sour or acid belching after ingestion of sauces, spices, fats, alcohol, or tobacco.

The distinction between the two types of dyspepsia is for convenience only. Clinical experience has shown that the hypochlor-hydric type can turn, in the space of several days, into the hyperchlorhydric type and vice versa. In reality, dyspepsia is merely a syndrome which accompanies other illnesses (e.g., neoplasms and appendicitis).

Chronic gastritis is a somewhat abused term, used by some people to refer to a variety of unrelated conditions characterized by stomach pain. In fact, chronic gastritis is a specific disorder characterized by inflammatory infiltration of the submucosal layers of the stomach and atrophy and dysplasia of the stomach lining. It is a syndrome which may accompany other disorders, including cancer, anemia, polyps, pituitary gland dysfunction, Sjogren's syndrome, etc. It may also be associated with excessive consumption of nitrosamines (in pork or sausages),

alcohol, or non-steroid anti-inflammatory drugs, or with duodenal reflux or pernicious anemia. Its symptoms include nausea, rapid loss of appetite on eating, anorexia, vomiting or gastric distention after eating, dyspepsia, bad breath, disagreeable taste in the mouth, and back pain.

Antral gastritis is an antral deformation caused by concentric stenosis, in which the antrum is edematous, hypertrophic and hypomobile.

Duodenal reflux is very frequent in people who drink and smoke. One also finds it in association with restrictions of the pylorus or superior duodenum, ulcers, or surgery on digestive organs. It produces gastritis with atrophied antral mucosa, and may favor development of an ulcer at the acidalkaline junction at the level of the lesser curvature. I believe that gastric prolapse can produce this problem through liquid aspiration (a type of reflux) caused by an imbalance of intragastric pressures. However, this is merely conjecture based on my clinical observations.

Hypertrophic pyloric stenosis is an uncommon condition in adults, often associated with peptic ulcer near the pylorus. The pylorus is lengthened and stenosed, causing obstruction or retention of the bolus. Sometimes an infiltrating tumor in this area has a similar presentation. In benign conditions, osteopathy is most effective. Another sign is the observation of an abnormal peristalsis which reveals a pyloric obstacle. I occasionally see cases of pyloric stenosis in children. However, I only see mild cases, as more serious ones require surgery. As a diagnostic test, place the child in the supine position, give him a bottle, and observe the abdomen while standing to the right. With pyloric stenosis, you will see the peristaltic waves moving from left to right across the top of the abdomen. Their frequency and amplitude will increase as ingestion continues. At some point, projectile vomiting will occur. Briefly, you will be able to feel the deep pyloric mass, the size of an olive, in the right hypochondrium. The vomiting takes place when stenosis becomes significant. I have treated several cases successfully when the pylorus was only fibrosed and in spasm, rather than completely stenosed. With adult stenoses due to ulcers, neoplasms, or adhesions, antral dilatation is possible.

#### ULCER

Gastric ulcer is less frequent than that of the duodenum and typically affects men between 45 and 55 years of age. It is found most commonly on the lesser curvature and the antrum, and results from some defect in gastric mucosal resistance, or mucosal injury. The stomach is hypermobile and produces excessive secretions. Symptoms include dyspepsia and postprandial nausea. The pain/feeding/relief cycle takes place but is much less predictable than in duodenal ulcer; often, eating actually increases the pain. There is also less nocturnal pain than with a duodenal ulcer. It is difficult to establish the diagnosis, and difficult to distinguish benign from precancerous ulcers, except by a combination of radiography and endoscopy.

Duodenal ulcers are a common affliction, found in 6-15% of the population in the United States and representing approximately 75% of all ulcers. It is slightly more common in males, and the incidence is highest for men in their late 30s and early 40s. This type of ulcer is usually found in the transition zones between the fundal/antral or antral/duodenal mucosa. In one-third of the cases, duodenal ulcers are associated with gastric ulcers. Acid secretion is more abundant than with a gastric ulcer (men secrete more than women) and dimin-

ishes after 50 years of age, which explains why this disorder is more common in the younger age groups.

Causes include hypersecretion of gastric juices (notably during nocturnal vagal activity); genetic, emotional, and endocrine factors (hyperparathyroidism increases the chance of ulcer formation ten-fold); cirrhosis, pancreatitis, and chronic lung disorders; iatrogenic factors (e.g., use of anti-inflammatory drugs); pancreatic or duodenal reflux; costovertebral restrictions; and seasonal rhythms (equinoctial increases in pain are well known). There are also more curious rhythms. Often, for example, pain reappears every five years without apparent explanation. In my opinion, these phenomena underscore the importance of gastric dependence on the endocrine system.

Many ulcers, perhaps 20-30%, are asymptomatic. The most common symptom is epigastric pain that is burning or gnawing in nature (it can also be boring, aching, or vague). Typically, the pain occurs 1.5 to 3 hours after eating and is relieved within a few minutes by ingestion of food. An exception to this is sugar, which often makes the pain worse, especially when eaten on an empty stomach. The pain frequently awakens the patient between 2 and 4 A.M., and occasionally occurs just before breakfast. The pain is usually on the midline and may radiate mildly to the right. These patients often experience alternating constipation and diarrhea as well as regurgitation and frequent belching. Weight loss is rare because the patient eats a lot to alleviate the pain.

Major complications of a duodenal ulcer include perforation, which often happens on the anterior side of the duodenum. Pain is sudden, intense, and continuous, and is epigastric or slightly to the right, with possible radiation to the clavicles. The stomach is immobile because of a defensive contraction. Abdominal palpation, therefore, is difficult

or impossible. The rectal exam is painful as the gastric juices collect in the Douglas pouch. There is the possibility of confusion with appendicitis or peritonitis. In addition, an ulcer can cause hematemesis, melena, or fainting (which may signify the loss of 1-1.5 liters of blood). In 20% of hemorrhage cases there have been no prior symptoms. This is one good reason for taking the patient's arterial pressure before manipulation. If systolic pressure is too low, always consider a bleeding ulcer.

An ulcer can sometimes be localized based on the area of projected pain, as follows (Dousset, 1964): epigastric (ulcer of the lesser curvature); xiphoidal (ulcer of the cardia); right subcostal (pyloric or duodenal ulcer); left subcostal (ulcer of the greater curvature or the pyloric antrum); thoracic or lumbar (posterior ulcer). This topography is not always accurate or reliable, but I do find it interesting.

Alternatively, the ulcer can be localized on the basis of time and circumstance, as follows: at the beginning of a meal (simple stomach pain or gastritis); cramps when fasting calmed by food intake (gastric hypersecretion); hunger pains calmed after a meal (pyloric or duodenal ulcer); pain 1-2 hours after the meal, calmed by food intake (hypochlorhydria with or without an ulcer); pain about 3-4 hours after the meal (low-placed ulcer, juxtapyloric or duodenal).

The general time of occurrence of the pain is also of diagnostic importance. Cyclical pain is usually from ulcers. In cases of pain occurring without any known precipitant and in no particular cycle, cancer must be considered and ruled out. Positional pain or that occurring after a hastily-eaten meal is often due to gastric prolapse. Reflex stomach pain, accompanying pain in other areas, is probably due to other pathologies such as those involving the gallbladder and pancreas.

#### **CANCER**

Gastric cancer is twice as frequent in men, especially those with type A blood. The prevalence of this disease, fortunately, is diminishing. Perhaps this is due to increasing use of refrigerators, which lessen the need for nitrosamines as food additives. Over 90% of gastric cancers are carcinomas. found most commonly in the antrum and lesser curvature of the stomach. Symptoms of gastric cancer are: anorexia with particular distaste for meat and fatty foods; weight loss, general fatigue, anemia, and yellowish complexion; abdominal malaise, diarrhea, and low grade fevers; hepatomegaly, nodular liver with parietal induration which adheres to neighboring formations; and enlargement of the left supraclavicular lymph nodes and left pectoral node. In my experience, any patient complaining of alternating diarrhea and constipation accompanied by epigastric pain should always be examined carefully for gastric cancer.

# Diagnosis

In general listening with a stomach restriction, the patient goes into forward bending, the chin practically resting on the sternum. With restriction of the pyloric and duodenal regions, this forward bending is accompanied by a slight right sidebending which finishes with a very slight left rotation. General listening gives only approximate results, and must be completed by local differential diagnosis.

#### LOCAL DIFFERENTIAL DIAGNOSIS

This is performed with the patient in the supine position. Place the palm of your hand over the umbilicus, the middle finger on the midline, fingers slightly apart (*Illustration 4-2*). For the stomach (arrow 1), your en-

#### CHAPTER 4 / THE STOMACH AND DUODENUM

Local Differential Diagnosis: Stomach

1. Stomach 2. Pylorus 3. Duodenum

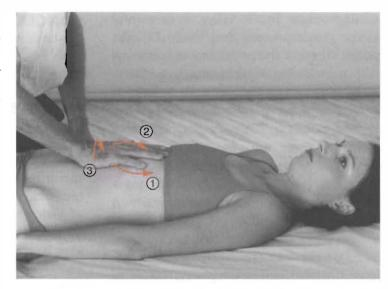

Local Differential Diagnosis: Duodenojejunal Flexure

1. Duodenojejunal flexure 2. Left kidney 3. Pancreas

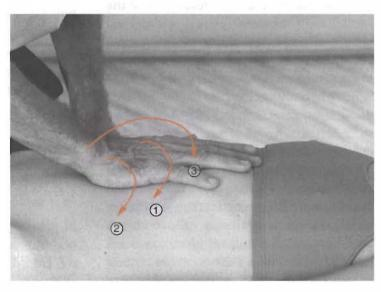

tire hand moves upward and to the left, the palm tending to go toward the lower costal margin. For problems of the greater curvature, the hand moves into slight supination (or for the lesser curvature, into pronation), the index finger resting on the lateral edge of the midline. With a prolapse, the palm is drawn toward the pubic region. For the gastroesophageal junction, the middle finger moves toward the xiphoid process and goes past it, the palm moving toward the xiphoidal angle. For the pylorus (arrow 2), the thumb is drawn toward the superior part of

the midline below the xiphoid and moves slightly to the left or the right of the midline depending upon the position of the pylorus. It may seem strange to separate the pylorus and the duodenum, but my experience has shown that for ulcers and duodenitis, the hand is drawn to the descending duodenum (arrow 3), and, notably, the sphincter of Oddi (possibly reflecting the role of bile in ulcer formation), in spite of the fact that more than 95% of duodenal ulcers occur in the superior duodenum. The hand moves to the right, the thumb pushing onto the

sphincter of Oddi's projection 2-3cm above the umbilicus, on a line connecting the umbilicus to the nipple or mid-clavicle. Ulcers, particularly those of the stomach, may attract the hand directly and rotate in a manner similar to the sphincter-like areas.

For restrictions of the duodenojejunal flexure (Illustration 4-3), the hypothenar eminence fixes itself upon the anterior projection (which is symmetrically opposite that of the sphincter of Oddi) and moves deeper until it feels a round mass (arrow 1). For the left kidney (arrow 2), the hand carries out approximately the same movement as described above. However, it remains closer to the umbilicus and goes much deeper posteriorly. Mistakes are commonly made between the duodenojejunal flexure and the left kidney. For the right kidney, the hand is laterally drawn to the right of the umbilicus. It goes past the projection of the sphincter of Oddi and moves posteriorly, while at the same time being subtly drawn toward the thorax if the kidney is in place. For restrictions of the pancreas (arrow 3), the thenar eminence moves toward the projection of the sphincter of Oddi, the hand rotating clockwise until the middle finger makes a 30° angle with the transverse plane perpendicular to the midline at the level of the umbilicus (i.e., a 60° angle with the midline itself).

I cannot review all the situations in which nearby organs confuse or falsify diagnosis. You must learn to recognize "red herring" noises or attractions which have no diagnostic import. Common examples are the stomach's air pocket and the cecum.

#### DIAGNOSTIC MANIPULATION

If your listening tests suggest a stomach prolapse, confirm this by creating an inhibition point on the lower part of the stomach, pushing it slightly upward. In the case

of a prolapse, this inhibition of the stomach will stop the prolapse feeling on listening. The stomach's air pocket is a physiological phenomenon and contributes to maintaining the cardiac notch. Sometimes, for trivial reasons (emotion, eating in a hurry, etc.), it enlarges and consequently interferes with your listening. In this case, with your free hand, gently compress the inferior left costal margin. This is sufficient to remove the irrelevant "noise." For example, let's say your hand is being drawn upward, and you hesitate between implicating the pylorus or the gallbladder. Inhibit the anterior costal projection of the gallbladder; if your hand continues to be drawn upward, you can assume that there is a problem with the pylorus. Alternatively, inhibit the pyloric projection, which should stop the attraction of your hand. Following ulcers, zones of fibrous scar tissue often develop on the lesser omentum, greater omentum, or duodenum. Local listening will allow their detection.

A gastric recoil technique should enable you to differentiate between injury to the attachments vs. the mucosa of the stomach. With the patient in the seated position. place yourself behind him, insert your fingers under the left costal margin, and bring the gastric fundus upward and slightly to the right. At the extreme of this movement, suddenly release the pressure. If the patient feels pain when you compress the stomach, it means that the mucosa is irritated. If the pain occurs during recoil, the attachments (gastrophrenic ligaments, lesser omentum, etc.) are injured. Generally speaking, the patient will be sensitive to both these actions. Make him clearly explain the sensitive point; this way he can indicate to you the zone to be manipulated. Recoil can create sensitivity (and a feeling of nausea) at the level of the gastroesophageal junction because of stretching of the vagus nerves.

As for hiatal hernias (Chapter 3), there is

an aggravation technique to test for gastric prolapse. Place yourself behind the patient (who is seated and leaning forward) and again insert your fingers under the anterior left costal margin. Bring the fingers slightly upward to collect part of the stomach which you then push downward, toward the umbilicus. With a prolapse, the patient will feel the symptoms he knows only too well, accompanied by a feeling of malaise. For the relief technique, in the same position, gently bring the stomach upward and maintain it there. It is very important to do this gently because these patients often also have hiatus hernias and too vigorous an upward motion could exacerbate that condition. The patient often carries out this relief movement subconsciously.

To manifest a gastric problem, exert compression on the posterior angle of R6 or on the corresponding left costovertebral articulation. For duodenal problems, the compression should be done slightly to the right of the midline. The patient will feel some difficulty in breathing and an onset or increase of stomach pain. In an alternative backward bending technique, the patient sits with both hands behind the neck. Place vourself behind him and take both elbows. pulling them into passive backward bending. This technique stretches the stomach fibers and irritates points of restriction. In the case of a duodenal problem, the patient will feel discomfort slightly to the right of the midline and will usually try to oppose the movement.

Gastric problems often prevent adequate respiration, mostly of the left hemidiaphragm. In the characteristic relief position of the ulcer sufferer, the patient holds himself in forward bending, the left shoulder downward and slightly forward. If the injury is duodenal, the right shoulder is slightly lowered. Gradually, as mealtime approaches, this position is accentuated. While sleeping,

he requires a fairly high pillow (to avoid stretching the stomach fibers) and prefers the right lateral decubitus position with the knees against the chest.

# ASSOCIATED SKELETAL RESTRICTIONS

Problems exclusively of the stomach tend to create lower left cervical restrictions, whereas injuries to the pylorus or duodenum give bilateral restrictions, often more evident on the right. In more severe cases, one finds an effect on C7/T1 and R1. The 6th left costovertebral articulation is the epicenter of stomach-related restrictions for this region. For problems with the duodenum, the restrictions are one level lower (at T7 and R7). These are initially on the right, but later extend to both sides. There are seldom lumbar vertebral restrictions with pure gastric problems, but more often so with duodenal injury.

Left glenohumeral periarthritis is less common on the left than on the right and can be manifested with the glenohumeral articulation test (Chapter 1). If the action of slightly bringing the stomach upward improves shoulder movement, you can assume there is gastric reflex injury to the shoulder.

# OTHER DIAGNOSTIC CONSIDERATIONS

Minor gastric disorders or inflammation have little effect on the Adson-Wright test, probably because there are relatively few adhesions with surrounding tissues. However, with antropyloric injury resulting from ulcer, the test is generally positive on the left. With injury of the duodenum, it can be positive on the right. You can perform this test in order to confirm the stomach's participation. When there are significant gastric problems,

the systolic pressure will be slightly lower on the left.

Other restrictions seen in association with those of the stomach include:

- Left cervical/brachial neuralgia which is due to irritation of the brachial plexus and particularly of the median and radial nerves. A typical example is a patient with a stomach ulcer. His entire nervous system is hyperactive and irritated. The innervations of the forearm are in a constant state of stimulation so that one extended physical activity, such as playing tennis or doing construction work, can very quickly trigger tendonitis. The patient would never be able to figure out the relationship between the two disorders. That is one of the reasons why I prefer "manual" tests to "oral" ones, i.e., I prefer palpating to interviewing the patient.
- Headache (most often on the left, following the rhythm of gastric peristalsis)
- Lower chest pain (less frequent than with hiatal hernia)
- · Problems of bile transit, which begin with extrahepatic biliary problems caused by spasm or restriction of the descending duodenum, whose tension then disturbs flow from the pancreas and gallbladder. All excretory orifices need good openings for passage of the secreted liquids. At the level of the sphincter of Oddi, nearly three liters per day of secretions from the pancreas and gallbladder should be able to enter the descending duodenum. An imbalanced tension prevents satisfactory opening of the sphincter and circulation cannot take place normally. These digestive fluids then stagnate, irritate their channel. and cause dyspepsia.

# Treatment

#### **INDICATIONS**

The stomach is an organ for which many problems can be resolved by appropriate osteopathic manipulation. A stomach which is dysfunctional and in pain loses its mobility and motility; it becomes "frozen" to avoid pain and also because of the fibrosed tissues adhering to it. The posterior part of the stomach, cardia, or pylorus may be fixed to nearby structures. The stomach may also suffer from contractions, usually focused around the antropyloric area. I believe that any gastric injury can benefit from osteopathic treatment. The mechanical problems usually involve gastric secretion and general digestive circulation.

#### **LOCAL TREATMENT**

# Gastric prolapse

For local treatment of gastric prolapse, place the patient in the seated position, and apply subcostal pressure. Place the fingers slightly to the left of the midline and direct them posterosuperiorly and very slightly to the right. Relax the pressure and repeat this about ten times. Then leave your fingers in the upper position and bring the patient's entire thorax posterosuperiorly to increase stretching. This is the opposite technique to that for hiatal hernia. I have performed this technique under fluoroscopy, and once obtained superior movement of 15cm for a pyloric antrum which had descended to the level of the pelvis.

Everywhere I go, people ask me, "What is the point of lifting a stomach, and does it always remain in place?" The osteopathic concept of mobility is relevant here. A "lifted" stomach does not, in reality, stay in a superior position, but, on the other hand, never returns to its original position; I have

confirmed this many times. More importantly, the stomach regains its mobility and no longer opposes diaphragmatic movement. Through release of the diaphragmatic attachments, the muscle and nerve fibers supplying the stomach are stretched less. A prolapsed stomach means that the whole mass of digestive organs is prolapsed. This phenomenon triggers vasoconstrictive reflexes. The disturbed local circulation (particularly bad venous circulation) causes abdominal pain and digestive problems. Results from visceral manipulation are usually very good in such cases.

#### Recoil

Recoil can be used when the stomach is unusually sensitive and prolonged pressure is painful. When utilizing recoil, you must treat all parts of the stomach that require work. It may be necessary to shift the focus of your pressure so that you can work on both the left and right parts of the stomach.

# Mobility

I would like you to review the different techniques discussed previously (Visceral Manipulation, pages 95-100). Here, I will describe several direct techniques specifically directed to the superior attachments of the stomach, which are very reflexogenic. These techniques consist of mobilizing the attachments on frontal, sagittal, and transverse planes.

#### **INDUCTION**

Manipulation of the stomach mainly works with the following two areas:

• Gastrophrenic attachments: For this manipulation, have the patient assume the seated position. Apply pressure to a fairly large area of the superior part of the stomach to pull it toward the dia-

phragm. Then gently relax the pressure below the diaphragm. This technique comprises an induction of the stomach first and of the thoracoabdominal region second.

• Lesser curvature of the stomach: Place the palm of the hand on the area attracted by listening; stretch this area several times to stimulate its mechanoreceptors and then perform an induction. This is the most efficient technique for treating scar tissue from stomach ulcers. Generally, the palm slides toward the left.

When performing an induction of the duodenum, treating its descending portion brings about the best results, especially with respect to the sphincter of Oddi's projection.

Have the patient assume the supine position and stand on the patient's left side. First, push the duodenum several times toward the midline, which may cause some tenderness. Then perform an induction.

This should be a standard technique for treating:

- stomach ulcers and duodenal ulcers
- gastric and pancreatic reflux
- problems with the exocrine functioning of the pancreas.

# **DIRECT FRONTAL TECHNIQUES**

Have the patient assume the right lateral decubitus position, and stand behind her. Place both hands on the left hemithorax, with the palms below R5 and the fingers over the anterior costal margin. Mobilize the ribs in the direction of the umbilicus, gather as much of the stomach as possible and put it under the ribs, then stretch it obliquely in a superolateral and posterior direction by bringing your hands back toward you (*Illustrations 4-4* and *4-5*). Repeat this rhythmically, each time trying to gather more of the

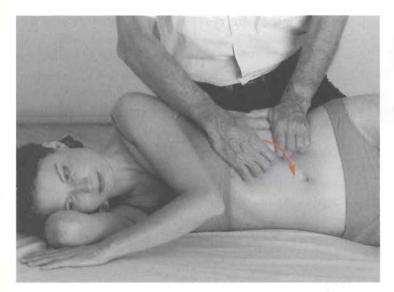

ILLUSTRATION 4-4
Direct Frontal Technique
(Lateral Decubitus Position)

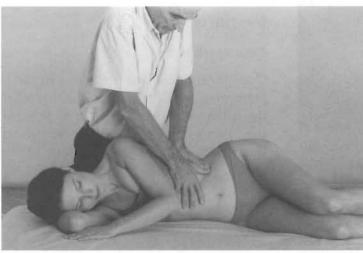

ILLUSTRATION 4-5
Direct Frontal Technique with
Double Lateral Pressure

stomach, until you feel a release. You then continue the technique by moving your hands farther down the ribs and repeating the movement.

Recoil can be performed when you have carried the ribs as far as possible toward the umbilicus. This is very effective because it enables you to free all the soft tissues on the left which surround the diaphragm, the ribs, and the pleura. I often do this two or three times when I begin treating stomach mobility. Alternatively, with the patient in the seated position, sit on her right side and surround her left hemithorax with both hands (*Illustration 4-6*). Strongly press the

ribs inferomedially while supporting the patient against you, and relax suddenly.

A sagittal technique with the patient in the right lateral decubitus position is also possible. Place your right thumb and hand on the posteroinferior part of the left hemithorax. The left hand is in front of the thorax pressing on the 7th through 9th costochondral cartilages. The posterior hand pushes the hemithorax forward while the anterior hand brings it backward, and then vice versa (Illustration 4-7). The gastrophrenic ligaments are thereby engaged. Recoil consists of waiting until both hands have moved as far as possible, and then re-

#### CHAPTER 4 / THE STOMACH AND DUODENUM

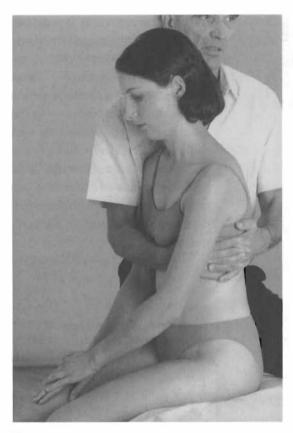

ILLUSTRATION 4-6

Direct Frontal Technique (Seated Position)

leasing them simultaneously. This is an efficient and aesthetically pleasing technique as your hands are working separately. When

they are synchronized well, there is a perceptible beneficial effect on the body.

The direct transverse technique is also performed with the patient in the right lateral decubitus position. Place both hands on the anterolateral aspect of the left hemithorax, fingers toward the midline, thumbs toward the back. Both thumbs at the back mobilize the lower ribs, not toward the umbilicus, but toward the xiphoid process (Illustration 4-8). This technique has the advantage of mobilizing the posterior gastrophrenic attachments and the sternocostal articulations. Recoil occurs when the hemithorax is at maximal rotation.

#### **PYLORUS**

#### Direct technique

One direct technique for the pylorus is performed with the patient supine. When the patient has eaten recently, or is tense, the pylorus is found slightly to the right of the midline (*Illustration 4-9*), four or five fingers' width above the umbilicus. It will generally go into spasın as a result of any type of ulcer, or inflammation of the antrum or duodenum. Pyloric spasm stops gastric mobility and motility, and also brings about

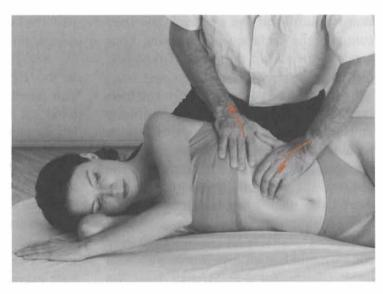

Direct Sagittal Technique (Lateral Decubitus Position)

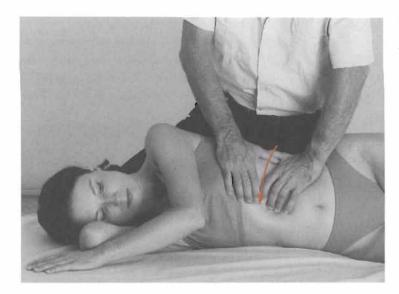

ILLUSTRATION 4-8

Direct Transverse Technique
(Lateral Decubitus Position)

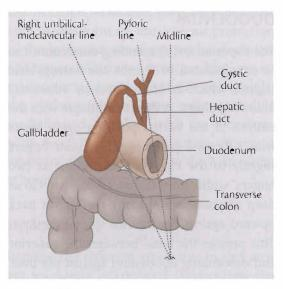

Pylorus: Reference Marks

spasms of the descending duodenum, which will disrupt transit of digestive fluids from the pancreas and gallbladder. Direct manipulation is performed with a clockwise and counterclockwise compression/rotation combined with transverse pressure. Bring the pylorus toward the left at the end of the clockwise rotation (opening), and toward the right at the end of the counterclockwise movement (closing) in order to increase the stretching effect and help open the pylo-

rus (Illustration 4-10). Recoil is performed when you have finished bringing the pylorus transversely to the right or the left as far as you can. It is also used to "awaken" a frozen pylorus. Usually, best results are achieved when your hand moves to the left at the end of the clockwise rotation and to the right at the end of the counterclockwise rotation. Recoil must be very quick here in order to have any effect. After two or three repetitions, finish with an induction technique.

Another direct technique for the pylorus has the patient in the right lateral decubitus position. Put both your thumbs in deeply and to the left of the midline, fingers on the medial aspect of the descending duodenum. In order to reach this they have to go past the peritoneum, greater omentum, and small intestine. If you are unsure of the location of these organs, begin by looking for the medial part of the ascending colon; against it is the lateral part of the descending duodenum, which serves as a guide for finding the medial part. Your thumbs stretch the pylorus toward the right, while your hands push the duodenal mass to the left. Carry out this technique rhythmically until the spasm ceases and you can move the pylorus without producing pain. This area becomes restricted very deeply and you must be able

ILLUSTRATION 4-10
Pylorus: Compression/Rotation

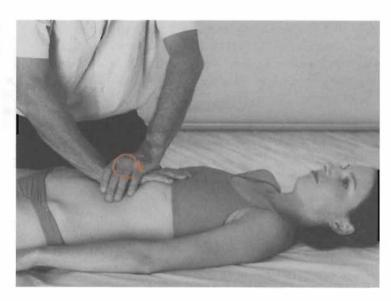

to explore it at every level. For the recoil technique, let go with the thumbs when they have moved maximally to the right.

The pylorus can be in spasm, fibrosed, even stenosed, the latter condition being manifested by an absolute hardening. The pylorus is a highly reflexogenic zone like the sphincter of Oddi, gallbladder, duodenojejunal flexure, and ileocecal junction. Manipulation of the pylorus stimulates general circulation of the small and large intestine.

If you have problems getting a reaction, don't hesitate to stimulate the other reflexogenic zones. For example, ileocecal mobilization increases gastric evacuation. Good loosening of the pylorus provokes a characteristic noise from evacuation of liquid (sometimes mistakenly attributed to the gallbladder).

#### Induction

Induction of the pylorus consists of exaggerating the clockwise and counterclockwise movements of the pylorus. Be careful not to impose any direction on the pylorus. You have to follow the direction that the pylorus takes on its own. Induction is finished when your hand is not pulled into rotation anymore.

#### DUODENUM

The superior and descending duodenum can be manipulated to stretch the antropyloric region, which is often fixed by adhesions following ulcers. A direct technique with the patient in the seated position again starts with subcostal pressure. Place your fingers slightly to the right of the midline at two fingers' width from the costal margin. Go as deep as possible and bring the fingers back upward against the inferior side of the liver. This presses the bend between the superior and descending duodenum against the liver. Leaving them in this position, pull the patient into backward bending. In this manner you create a vertical longitudinal stretching of the superior and descending duodenum. The lengthening is painful in the case of a restriction. After five or six repetitions, the pain disappears. The recoil technique is performed by quickly letting go after you have pressed the superior and descending duodenum under the liver with your fingers.

The same technique as for the pylorus (the right lateral decubitus position) can be used for the superior and descending duodenum. However, the fingers move from the

intersection of the superior and descending duodenum toward the intersection of the descending and inferior duodenum.

## Sphincter of Oddi

The sphincter of Oddi, another highly reflexogenic zone, is always fixed with injury to the stomach or duodenum. It is found posteroinferiorly inside the descending duodenum, two or three fingers' width above the umbilicus and slightly to the right. It is reached by going across the descending duodenum, and can be transversely manipulated in association with this organ or by direct compression/rotation. For the compression/rotation technique, exert deep pressure with the pisiform on the anterior projection of the sphincter, accompanied by clockwise and counterclockwise rotation, until maximal pressure is reached. At this point, make the pisiform (or the thenar eminence) slide medially and laterally. Finish the technique with recoil and then induction. Again, if loosening takes too long, use the help of the other reflexogenic zones.

#### INDUCTION

Because the different structures in this area are so closely interrelated (particularly the different parts of the stomach, the duodenum, and the sphincter of Oddi), restriction of one area usually affects the others. This is the situation in which general induction is particularly useful. General induction is usually performed with the patient in the seated position, your left hand on the left costal margin against the gastrophrenic attachments, and your right hand under the liver near the junction of the superior and descending duodenum. Allow the body to move as in an exaggerated form of general listening and it will manipulate itself in concert with your manual pressure.

#### REMARKS

As a general approach, I like to begin with the sphincter of Oddi, then the pylorus and cardia, because of their reflexogenic properties. Then I manipulate the stomach on its three planes and, finally, the duodenum. As mentioned at the beginning of the chapter, manipulation of the stomach should always be combined with that of the liver (Chapter 5). Don't forget the left triangular ligament, which often helps restrict the motion of the stomach.

At the end, listen to the cardia and pylorus. They should both have a clockwise rotation on local listening, i.e., be open. If this is not the case, treat (by induction) the one that goes counterclockwise and check them both again. Repeat this until they both go in a clockwise direction. If this does not happen, you have left something undone that relates to the stomach. Using this technique ensures that the entire stomach is working well at the end of the treatment.

# Recommendations

Always undertake stomach manipulation with care. In the presence of a muscular spasm or irritation of the mucosa, you may increase the irritation, which will set off the patient's defense mechanisms.

The stomach and gallbladder are very closely related because of their shared innervations. Surprisingly, you may find that successful manipulation of the stomach is followed by development of gallbladder problems, or that improvement in the functioning of the gallbladder is accompanied by new stomach problems, and so on. This underscores the importance of treating these structures together.

You must be cautious when treating the stomach, as 30% of ulcers are asymptomatic. Gastric tumors can easily be confused

with ulcers. Above all, be wary of cervical and supraclavicular adenopathy, low systolic pressure, short inexplicable syncopes, and enlargement of the spleen or liver, which may indicate more serious pathologies.

# **Emotional Relationships**

#### Gender

The stomach is the organ of "masculinity," even if some women can be rather masculine. The statistics are staggering: stomach problems are by far more common in menthan in women. They are especially prevalent in young men.

## Appearance and ambition

Stomach ulcers occur more frequently in young men, who are working on their position in life and want to succeed. It is them against society and against others; they do not yet confront themselves. They have to assert themselves and achieve a certain professional status.

### Aggression

When directed outward, aggression may result in violence; when directed inward, it results in internal problems (violence against oneself). Stomach pains often occur more frequently at home, in the evening, or on weekends. At that point sympathetic activity is released and replaced by activity of the vagus nerve.

#### Guilt

These people often feel guilty vis-à-vis their families, whom they neglect somewhat in

favor of their professional ambition. They do not try to express this problem consciously. Rather they unconsciously work on it and act with deep inner conflict.

# Advice to the Patient

Advise patients with stomach problems to avoid clothing and belts which are too tight, and maintaining positions with the arms in the air. In order to counteract stomach acidity, many patients drink large quantities of milk. Initially, this does help relieve the pain. Subsequently, however, the liver and intestines will pay dearly for this short-term improvement. For one thing, the decreased acidity of the stomach will reduce the amount of digestion that occurs there (thereby increasing the load on the small and large intestines). For another, many people have sensitivities or allergies to milk, which puts a burden on the liver.

Sugar taken on an empty stomach (particularly in the late afternoon) is very irritating to the gastric mucosa. Oranges are also badly tolerated in the afternoon. The effects of acidic food and drink depend on the state of acid secretion of the stomach. The more the stomach secretes, the less it accepts these foods, whereas it could need them in the case of hypochlorhydria.

Alcohol and tobacco are not good friends to the stomach. But whose friends are they anyway? I am less dogmatic concerning coffee. It sometimes helps evacuation of the stomach by stimulating smooth muscle activity. However, the long-term harmful effects of caffeine and other components of coffee are undeniable.



# CHAPTER 5

# The Liver

#### CHAPTER CONTENTS

```
Physiology and Anatomy ... 81
Pathology ··· 83
     General Clinical Signs ... 83
     Hepatitis ... 84
         Symptoms and etiology ... 84
    Cirrhosis ... 85
         Alcoholic · · · 85
         Biliary ... 86
    Other Disorders ... 86
         Portal hypertension ... 86
         Lipid infiltration · · · 86
         Hepatoma · · · 87
     Associated Factors ... 87
         Oral contraceptives ... 87
         Diet ... 87
         Joint pain ... 88
         Vascular aspects ... 88
         Mental issues ... 88
         Skin problems · · · 88
     Other Clinical Signs --- 88
Diagnosis · · · 89
```

Initial exam ... 89

#### **CHAPTER 5 / CONTENTS**

```
Evaluation of symptoms ... 90
         Palpation ... 91
Osteopathic Diagnosis ... 92
    General Listening ... 92
    Local Listening: Differential Diagnosis ... 92
         Liver ··· 92
         Differential listening tests for the liver ... 92
         Adson-Wright test ... 94
    Diagnostic Manipulation ... 95
         Inhibition ... 95
         Aggravation/relief ... 95
         Lift ... 96
    Associated Skeletal Restrictions ... 96
         Thorax ··· 96
         Cervical vertebrae 96
         Glenohumeral periarthritis ... 96
         Diaphragm ... 97
         Sciatica ... 97
         Lower limbs ... 98
Treatment ... 98
    Local Treatment ... 98
          Recoil ... 98
         Indirect techniques ... 99
    Combined Technique ... 101
    Viscoelastic Treatment ... 102
    Induction ... 102
    Treatment Strategy ... 102
Emotional Relationships ... 103
         Real self ... 103
         Purpose of life ... 103
         Uniqueness of life ... 104
         Relationship with the mother ... 104
          Depression · · · 104
          Anger ... 104
          Frustration ... 104
          Fear ... 104
Recommendations ... 104
```

# 5 / The Liver

THE LIVER IS a large organ with a reputation for being fairly inaccessible. It is protected by the rib cage; its anteroinferior edge does not usually go below the lower costal margin in adults, although in children it may extend 2-3cm below this margin. Thanks to subcostal techniques (Visceral Manipulation, pp. 74-76), it is not difficult to manipulate the liver. Students are always surprised that they are able to put their hands under the liver and lift it up. This organ performs an astonishing variety of functions for the circulatory and digestive systems, and is unfortunately subject to a corresponding variety of restrictions and dysfunctions.

Depending on which medical fad or philosophy you listen to, the liver may be involved in all pathologies or in none. Some so-called healers have actually published statements to the effect that "liver problems" (mal au foie) do not exist, and that the disorders commonly attributed to the liver are just part of folklore. However, those of us who work with patients on a daily basis and pay attention to the liver know that it plays a central and crucial role in health, and in the diagnosis and treatment of disease.

# Physiology and Anatomy

The liver contacts and is shaped by most of the subdiaphragmatic organs: the hepatic flexure of the colon, right extremity of the transverse colon, right kidney, superior duodenum, gastroesophageal junction, and stomach. It also has close relationships with the peritoneum, pleura, mediastinum, pericardium, and the important blood vessels that go through the diaphragm.

Many liver disorders are related to the fact that it is very heavy. Its average weight is probably around 1.5kg, but this can vary considerably depending on age, stage of the digestive cycle, medical history, etc. Actually, because of the "attraction" exerted by the diaphragm (*Visceral Manipulation*, p. 57), the effective weight of the liver is probably around 400g.

The liver is highly vascularized, and may process as much as 1.5 liters of blood per minute. This amount of blood might seem to further exacerbate the problem of heaviness. Actually, the "magnetic" influence of diaphragmatic pressures is reinforced by two circulatory phenomena: a force from

the back (the propulsive force of the blood coming from the heart), and another from the front (the aspirational force of the blood leaving the liver as it flows through the vena cava to the heart). These forces of venous circulation contribute to pushing the liver upward against the diaphragm if the heart, blood vessels, etc. are functioning normally.

Circulation within the liver, which normally reinforces diaphragmatic attraction, can become an obstacle if the liver is not flush with the diaphragm, or if it is congested. As previously discussed (Chapter 4), pressure immediately below the diaphragm is negative in relation to pressure further down in the abdomen. If the liver is slightly prolapsed (even a few millimeters), heavier because of congestion, or fixed onto a neighboring structure, diaphragmatic attraction cannot play its proper role. The weight of the liver can thus become harmful, increasing its likelihood of separation from the diaphragm.

The forces from the back and the front lose their efficiency when the liver becomes congested. Circulatory stasis affects the sinusoids of the liver and its anastomotic connections to the vena cava (see below), and the patient's entire circulatory system is impaired. You may have noticed that in patients with hepatic dysfunction, the right side is heavy and respiration is impaired, which is not the case with gastric dysfunction.

Proper mechanical functioning of the liver requires the following:

- · healthy pleurae and lungs
- supple and tonic diaphragm
- extensible ligamentous attachments
- · elasticity of the liver itself
- correct subdiaphragmatic position
- elasticity of hepatic blood vessels
- · healthy heart

- a spinal column that is free of any restrictions
- healthy eating habits.

With an adult, the simple fact that the practitioner is easily able to palpate the liver in the supine position signifies hepatomegaly or prolapse. It is not easy to differentiate between a hepatomegaly or a liver prolapse. Prolapse, also known as a low-lying liver, means that the liver is not enlarged, but merely lower than normal. Liver prolapses are rare. They may be found after severe trauma or during liver toxicity where its real weight is increased. To check for liver prolapse, have the patient inhale deeply and hold his breath. Now percuss the liver area. Hepatic dullness can be heard lower than normal. Usually, on percussion, hepatic dullness will begin at the fourth or fifth intercostal space. With prolapse it may not start until the sixth or even seventh intercostal space. In addition, we have noted that with a prolapse the liver has vertical mobility of 2cm on palpation in the seated position, whereas vertical mobility in the normal liver is not more than 1cm. As I have mentioned, the osteopathic concept is more concerned with the mobility of an organ than with its position. Simple detection of a prolapse is not sufficient: is it low and mobile, or low and immobile? The difference is significant.

The liver plays indispensable roles in bile production, formation of plasma proteins, phagocytosis of worn-out blood cells, and metabolism or storage of nutrients and toxins from the digestive system. Innervation of the liver is mostly from the left vagal nerve, celiac plexus, and right phrenic nerve. I will not attempt to describe hepatic physiology in detail here; this is a tremendously complex subject, and my purposes are limited to visceral manipulation and osteopathy. I would, however, like to highlight a few points relevant to discussions of function and pathology presented later in this chapter.

The liver contains roughly 300 billion hepatocytes and has a cumulative secretory pressure of 30cm H<sub>2</sub>O. Biliary secretion is not a simple ultrafiltration, but an active process. Individual cells in the liver last 300 to 500 days and consist of approximately 60% parenchymal hepatocytes, the rest being mostly Kupffer's cells (fixed phagocytic cells found in the sinusoids) and structural framework cells.

The liver is able to accumulate and distribute 1.5 liters of blood per minute, of which 70% comes from the portal vein. The latter is 8cm long and 1.5cm wide, and brings to the liver the nutrients absorbed from the small intestine, stomach, and large intestine. The portal system communicates with the inferior vena cava via four groups of anastomoses: esophageal, rectal, umbilical, and peritoneal. Balance between flow in the portal vein, hepatic artery, and suprahepatic veins, along with vascular resistance, maintains low pressure in the portal system.

There is a complex system of intrahepatic bile capillaries and ducts which merge and leave the liver as the right and left hepatic ducts. These combine to form a common hepatic duct, which in turn unites with the cystic duct from the gallbladder to form the common bile duct emptying into the duodenum. By freeing restrictions of these various ducts, and stretching the surrounding connective tissues, biliary transit is improved. In view of the large quantity of blood circulating through the liver, as well as amount of bile excreted, this restoration of elasticity is clearly important.

# Pathology

Factors which can disturb the liver's mechanical functions are of extrahepatic, hepatic, and general origin.

There are many possible extrahepatic mechanical factors. A few common ex-

amples are scarring or sclerosis of the lungs and pleurae, and hypotonia or fibrosis of the diaphragm. Scars cause adhesion of the liver to adjacent organs after, e.g., cholecystectomy or even appendectomy (which increases tension on the ascending colon and thereby destabilizes the lateral part of the liver).

Hepatic factors include the effects of various toxic substances including alcohol and certain drugs and foods. Infections such as viral hepatitis can also cause the liver to lose its natural elasticity. The presence of abnormal fibrous hepatic tissues hinders good circulation and optimal distribution of pressures.

Various general bodily disorders can interfere with hepatic mobility and circulation. For example, hypertrophy of the right ventricle can produce heaviness and blood stagnation in the liver. The coughing associated with chronic bronchitis or asthma, because of the mechanical hammering and enormous pressures it creates, is a source of mechanical liver disorders. Depression, pregnancy, childbirth, sedentary lifestyle, and occupational demands are other commonly implicated factors.

#### GENERAL CLINICAL SIGNS

Initially, at the beginning of your career, medical intake is very important. Ultimately, it is the answers of your patients which lead you to a diagnosis. As you gain experience, you become more and more confident in your palpatory perceptions so that the time spent with your patient will focus more on the treatment and less on the medical intake, which is of great benefit to the patient. We should not neglect the intake. But remember, it should be short and to the point and it should not restrict your final diagnosis of the patient's condition.

One might expect that an osteopath would see only functional problems. Sometimes, however, we are the first to detect a

serious illness, either because it was missed in a medical checkup or because the patient comes to see us first. In this section I will describe some serious liver diseases and specific symptoms which you should learn to recognize as "red flags."

#### **HEPATITIS**

There are several types. Type A hepatitis particularly affects children and young adults. Contamination comes from water, milk, and seafood, and apparently most people are exposed to this type. Incubation takes 30 days and the disease, if properly treated, usually presents no great danger. It can, however, leave the patient with hepatic hypersensitivity and great fatigue. Type B hepatitis is transmitted via blood (and its derivatives). sperm, or saliva. This type is increasing in frequency. It is more serious than type A and leads to a chronic condition in approximately 50% of cases. Some investigators believe that it can favor the development of liver neoplasms.

Type C hepatitis is transmitted via blood (and its derivatives), sperm, or saliva. This type of hepatitis is spreading fast throughout the world. In developed countries it mainly affects I.V.-drug users who share contaminated needles. It is a much more serious disease than type A hepatitis and may cause liver neoplasms. In France, numerous patients contracted it through surgical procedures, blood transfusions, and endoscopies. It develops slowly and increases a patient's chances of contracting liver cancer.

In addition, there is a hepatitis *type D* (also known as the delta agent), which either coinfects with type B hepatitis or superinfects a chronic carrier of that disease, making the infection more serious and accelerating the destruction of the liver. Finally, some cases of hepatitis do not seem to belong to either of the two common types and are

referred to as *non-A non-B* hepatitis. This form is transmitted in a similar manner to type B and constitutes a very large percentage of the transfusion-related cases of hepatitis in the United States.

## Symptoms and etiology

In hepatitis, the hepatic cells are changed and necrosed, while the reticular network stays intact during the incubation period and the beginning of the acute stage. There is biliary stasis because of bile "corks" and microthrombi in the biliary canaliculi. Prodromes include:

- general feebleness (fatigue, anorexia)
- gastrointestinal problems such as nausea, vomiting, diarrhea
- distortion of the olfactory sense and taste, and aversion to food and tobacco
- joint pain, epigastric discomfort, or a burning sensation in the right hypochondrium.

Type A hepatitis may also be characterized by 39-40°C fever, flu-like symptoms, coughing, coryza, pharyngitis, muscle soreness, photophobia, dark urine (from bilirubin), discolored stools, severe itching, or enlargement and sensitivity of the liver.

In any type of hepatitis, a jaundiced or icteric phase can occur after six weeks. In this phase, there is a 3-5kg weight loss, the stools get darker, the climax of the disease occurs during the second week, and the liver is enlarged and painful (this diminishes in 15 days). In 20% of cases one also finds posterior cervical adenopathy and splenornegaly.

When there is no jaundice (anicteric hepatitis), the disease may be characterized by fever, intestinal transit problems, gastroenteritis, respiratory infections (in children), hepatomegaly, hepatic pain on palpation, and anorexia. Unfortunately, any or all of these symptoms may be absent. Nonicteric

hepatitis may be confused with influenza, gastroenteritis, or mononucleosis (which causes serious and painful adenopathy, pharyngitis, and splenomegaly).

In *persistent chronic hepatitis*, which comprises about 10% of cases, hepatomegaly can last several years. The function of the liver is only intermittently normal. With biopsy one sees mononuclear infiltration, slight portal fibrosis, and degeneration of the hepatocytes.

In drug-induced hepatitis, the liver is hypersensitive to certain chemicals or drugs. Immunological responses are apparently involved in these cases, which are often characterized by joint pain, intense itching, and fever. The liver is often sensitive to testosterone and estrogen, and it has been suggested that its excretory functions are reduced by oral contraceptives. Barbiturates are known for their hepatic toxicity, but this results more from the interaction of the medicine and the person, rather than the medicine itself (unless it is taken in enormous doses). For example, some people are able to tolerate large doses of phenobarbital while others become ill from a very small amount. Hepatitis-like illnesses may also be caused by other viruses (Epstein-Barr, cytomegalovirus, etc.), alcohol, hypotension, or biliary tract disorders.

Active chronic hepatitis follows or results from acute hepatitis, drug intoxication, or disturbance of immune function. This is a progressive, inflammatory, destructive liver disease, affecting mostly adolescents and young women, which leads to fibrosis, necrosis, and finally cirrhosis. Its early symptoms (fatigue, acne) are unremarkable, but these are followed by jaundice, fever, diarrhea, amenorrhea, abdominal and joint pain, hepatomegaly, splenomegaly, and spider angiomas. Pain is felt in the major joints, and this is often the symptom leading the patient to seek treatment.

#### **CIRRHOSIS**

Cirrhosis can result from a variety of long-term pathologies affecting the liver, e.g., hepatitis, biliary cirrhosis, Wilson's disease (hepatolenticular degeneration), chronic congestive heart failure, or schistosomiasis. Histological characteristics of cirrhosis include reduction in hepatocyte number, destruction and fibrosis of the reticular support system, and anomalies of the vascular layer. General clinical symptoms include jaundice, edema or ascites, disorders of coagulation, portal hypertension with esophageal and gastric varicose veins, splenomegaly, encephalopathy, and cachexia.

#### Alcoholic

Alcoholic cirrhosis (also known as Laënnec's cirrhosis) is the common type in the industrialized world. A result of chronic and excessive alcohol consumption, it causes fine and diffuse sclerosis of the liver, along with decreasing density, progressive loss of hepatocytes, and fatty infiltration. Several small areas of healthy or regenerated parenchyma can persist and form nodules. Clinical symptoms may include some (but not necessarily all) of the following: general fatigue, anorexia, weight loss, hepatomegaly and splenomegaly, distended abdomen, edema at the ankles, muscular atrophy, hair loss, pigmented skin, testicular atrophy, gynecomastia, distention of the parotid and lacrimal glands, clubbing with round nails, palmar erythrosis, Dupuytren's contracture, jaundice, spider angiomas, purpura, and hepatic encephalopathy with confusion.

Other cirrhoses do exist, including cardiac cirrhosis, metabolic cirrhosis, and forms that develop after infectious diseases such as brucellosis or schistosomiasis. However, I am not trying here to replace a textbook of internal medicine. I will describe one additional type which is relatively frequent.

#### **Biliary**

Biliary cirrhosis results from disruption of bile excretion, with histological evidence of hepatocyte destruction occurring around the intrahepatic bile ducts. It is often asymptomatic. Approximately 90% of symptomatic cases occur in women between the ages of 35 and 60. We can differentiate primary and secondary biliary cirrhosis. The primary form involves chronic hepatic cholestasia (stoppage of bile excretion), apparently under the partial influence of female hormones. The secondary form involves obstruction of the principal bile ducts (by gallstones, tumor, postoperative stricture, etc.).

Obstruction of the extrahepatic bile ducts in biliary cirrhosis causes a number of secondary effects, including centrolobular biliary stasis, degeneration or necrosis of hepatocytes, proliferation and dilatation of ducts and ductules, and inflammation of the bile ducts with infiltrations. Cholesterol deposition increases, and the portal fissure dilates because of edema and becomes fibrosed. Bile can collect and form biliary lakes. The liver changes color to yellow and green and, as the disease progresses, becomes nodular.

Clinical symptoms of biliary cirrhosis may include:

- hepatomegaly, progressive and prolonged jaundice
- dark urine, intense itching, diarrhea or steatorrhea
- purpura, periorbital xanthelasma, or cutaneous xanthomas
- malabsorption of lipid-soluble vitamins, leading to night blindness (vitamin A), dermatitis (vitamin E and/or essential fatty acids), bone pain from osteomalacia (vitamin D), or easy bruising (vitamin K).

#### **OTHER DISORDERS**

## Portal hypertension

This condition usually results from cirrhosis, or mechanical obstruction of the portal vein due to thrombosis or tumor proliferation. It leads to development of a collateral venous circulation, which in turn may cause hemorrhoids, or varicose veins of the gastroesophageal region, retroperitoneal space, ligamentum teres (round ligament of the liver), or periumbilical region (in the latter case producing a venous rosette [caput medusae] around the umbilicus).

Major complications of portal hypertension include (1) rupture of the varicose veins in the gastric fundus and lower esophagus, with massive hematemesis or melena; and (2) hepatic encephalopathy.

Once, in a pulmonary ward, I witnessed a case of ruptured esophageal varicose veins due to coughing. The patient lost approximately one liter of blood, which was projected as far as the ceiling, due to combined forces of coughing and pressure in the varicose veins. Such dramatic cases are rare; more common are small functional portal hypertensions.

The mechanism of hepatic encephalopathy is not well understood. However, since ammoniemia (excessive concentration of ammonia in the blood) is sometimes associated with encephalopathy, it is believed that ammonia plays an important part. With ammoniemia, nitrated substances (primarily protein) absorbed in the intestine are not metabolized by the liver before being sent back into general circulation, and the patient must be told to severely limit protein ingestion.

# Lipid infiltration

The mild hepatomegaly observed in this condition is due to infiltration of hepatocytes by

fats, triglycerides, phospholipids, and cholesterol. This fatty degeneration can lead to abdominal pain, dyspepsia, or anorexia. The liver is large and firm on palpation. Lipid infiltration may result from alcoholism, diabetes, obesity, ulcerative colitis, pancreatitis, cardiac insufficiency, or hepatotoxic agents such as DDT, phosphorus, varnish, and paint.

## Hepatoma

Hepatomas (liver tumors) may be primary or secondary. Technically, hepatomas develop from the hepatocytes, and cholangiomas from the bile ducts, but these two types of carcinoma are often found together. Hepatoma is 2-4 times more common in men than in women. The incidence of this disease is fairly low in Europe and America, but quite high in Africa and Asia. About 70% of patients with hepatoma also have cirrhosis. Symptoms of hepatoma include moderate epigastric and right hypochondrial pain, friction rubs or bruit over the liver, metabolic distrubances, ascites, and hemoperitoneum. Jaundice is an uncommon finding.

Secondary tumors are twenty times more common than primary ones. These metastatic deposits from primary tumors located elsewhere tend to appear in the liver due to its processing functions and its dual blood supply (i.e., hepatic artery and portal vein). All types of cancer (except primary cerebral tumors) can cause metastases to the liver. Symptoms may include:

- · those of the original tumor
- fatigue, weight loss, fever, sweating, anorexia
- symptoms of hepatic injury, e.g., hepatomegaly, splenomegaly, a hard, painful liver, or hepatic friction rubs.

#### **ASSOCIATED FACTORS**

In this section, I will briefly discuss some associated factors of clinical interest in hepatic disorders.

I must emphasize that intensity of pain does not necessarily indicate the seriousness of an illness. With hepatoma, for example, liver pain is moderate at the beginning and may be mild when the patient comes for consultation.

Many people develop hepatitis without being aware of it. They first learn about it during a general physical examination or after debilitating functional problems such as general fatigue, depression, or serious hypotonia. Hepatitis remains in some ways a poorly-understood disease, particularly in regard to its relationship with the mind. For example, one can have a stomach disease and maintain a high level of mental and psychological concentration; this is not true with hepatitis, but the reason is unknown. Extremely often in osteopathy, we find severe restrictions (actual fixations) of the liver. It is my belief that hepatitis and/or nervous breakdown is often responsible for this phenomenon.

### Oral contraceptives

In the specialized medical literature, one often reads about the damage which oral contraceptives can cause to the liver. They can lead to hepatic cholestasia with or without symptoms such as intense itching, jaundice, and dark urine. Patients who experience recurring idiopathic jaundice or severe itching during pregnancy have increased risk of developing hepatotoxicity due to oral contraception. During pregnancy, nausea or vomiting is due, among other causes, to high levels of estrogen which diminish the excretory capacity of the liver.

#### Diet

Diet plays a primary role in hepatic me-

tabolism. It is common knowledge that many alcoholics manage to hide their dependence from even their immediate familv and close friends. Women use make-up to hide the external ravages of alcoholism. They, more often than male alcoholics, develop joint pains which are difficult to treat. With patients of either sex who have a sensitive liver, the muscular and ligamentary systems will generally benefit from carefully restricted intake of proteins and fats. This recommendation is based on my observation that people who avoid meat and cheese have, in general, fewer hepatic problems, as well as fewer spinal problems. Perhaps this is because diet plays a large part in determining the level of uric acid in the body. A high level of uric acid is harmful to both the liver and the joints.

## Joint pain

This symptom is fairly common with hepatic injury and is one of many examples of the connection between visceral and musculoskeletal disorders. I remember one patient who suffered from right knee pain which I was unable at first to treat successfully. The knee pain spontaneously resolved for three years, and then returned with increased severity. This patient was suffering from a relapse of type B hepatitis, which she had not revealed at first. The relapse, along with an ordinary small twisting movement of the knee, had brought back the knee pain. Osteopathic treatment helped temporarily, but when she stopped drinking alcohol the knee pain disappeared for good within two months. I would also like to mention right glenohumeral periarthritis which, apart from rare direct trauma, is often the reflection of a hepatobiliary malfunction, discussed below.

#### Vascular aspects

The liver is an important part of the circulatory system, and I believe that external ma-

nipulation of the liver affects its circulation. The circulatory system responds to stimulation of mechanoreceptors and pressure receptors via the nervous system, and to direct stretching of perivascular tissues (which often lose their elasticity when injured).

#### Mental issues

With serious liver problems there is the risk of a hepatic encephalopathy, which can bring about serious behavioral problems. Beside this serious pathology, there are milder mental problems which can be induced by cholestasia. The hepatic patient is often depressed and tires easily, not necessarily in proportion to the seriousness of the disease. Successful treatment of the liver can relieve this type of depression. Oriental medicine postulates a connection between the liver and the mind. Could this connection be primarily due to ammoniemia? Typical emotional problems related to the liver are discussed in more detail at the end of this chapter.

## Skin problems

Dysfunction of the liver has a rapid effect on the skin; itching, xanthoma, xanthelasma, and acne are frequent manifestations. It is therefore important to observe the patient's skin while performing a physical examination. In this respect, it is helpful to have the patient undress as much as possible.

#### OTHER CLINICAL SIGNS

In diagnosis of hepatic dysfunctions, observation is very important. With liver restrictions, the patient carries himself forward bent and in right sidebending in order to relax the perihepatic membranous tensions. There are other signs of functional problems which do not threaten the life of the patient, but which are enough to prevent a decent

quality of life. The most important of these symptoms are:

- hormonal dependence of digestion (in women)
- nightly hyperthermia (at around 2 A.M. for the liver and 4 A.M. for the gallbladder) which is often accompanied by discomfort in the right lateral decubitus position
- sensation of heaviness in the hypochondrium, with chest wall pain, on the right side
- photophobia experienced one or two hours after mealtimes (when the liver is working the hardest)
- facial swelling and flushing, primarily on the right, during the same time period
- bilateral headache often accompanied by neck pain
- chronic sinusitis, sensitive or irritated sinuses, abnormally sharp sense of smell
- hypersensitivity of the eyeball, increased intraocular pressure
- · hypersensitivity of the scalp
- minor disequilibrium and difficulty changing position
- vertigo which is more intense at certain times of the day (on awakening, at the end of the afternoon, and at bedtime)
- · gritty tongue, acetonic breath
- · oily skin, greasy hair, and hair loss
- sleep which leaves one feeling unrested, difficulty in awakening, morning tiredness which continues during the day.

There are some similarities to disorders of the stomach, particularly in relation to sleep and fatigue. However, the stomach seems to affect the more superficial energy. For example, there may be morning tiredness with stomach disorders, but it will dissipate as the day progresses.

# Diagnosis

#### Initial exam

During the initial exam, the patient's answers to your questions are very important. Gastroenterologists believe that most people suffer, at some time, from type A hepatitis. In addition, the other types of hepatitis (see above) are becoming more common due to their association with drug use and sexually-transmitted diseases. The effect on the liver of any of these forms of hepatitis is permanent

In hepatic cases, questioning should address each of these factors: (1) Personal, familial, or hereditary hepatic antecedents. (2) Time spent in the third world (i.e., risk of amebiasis, malaria, or other parasitic diseases). However, be aware that parasites can be contracted in industrialized as well as third world countries. Parasitic disease should be suspected in a patient who frequently scratches the nose, anus, and eyes. (3) Tendency toward hemorrhaging (nasal, ecchymotic, or hemorrhoidal). (4) Possible sources of toxicity (such as chemicals, drugs or alcohol). Be particularly alert for alcoholic addiction which the patient attempts to conceal. Alcoholism touches all levels of society and is prevalent in both men and women. (5) Alimentary and sexual habits.

In my opinion, there is little point in treating people who poison themselves daily with alcohol, cigarettes, drugs, or junk food, as these people are not willing to do the work it takes to help themselves. You should have no illusions about the efficacy of your treatments on such people; usually the beneficial effects will last only a few days. It is similarly difficult to treat people with active sexually-transmitted diseases. These diseases affect the liver and when you try, through manipulation, to induce self-healing it cannot respond effectively because all its energy is being used against the consequences of

the disease. I believe that in these cases it is better for the patient to undergo appropriate drug therapy before beginning manipulative treatment. Often people have sexually-transmitted diseases without knowing it (most commonly *Chlamydia*). If you are working on a hepatic case and are disappointed by the results, ask the patient to undergo laboratory examination to determine whether or not he has a sexually-transmitted disease.

#### Evaluation of symptoms

On percussion and palpation, anterior hepatic dullness can stretch from the fifth intercostal space to the inferior costal margin. Percussion enables one to evaluate positioning, atrophy, hepatomegaly, and the liver's sensitivity to touch. With the stethoscope, hearing friction rubs indicates inflammation and microadhesions of the peritoneal surfaces. These can also be manifested by the hepatic relief movement, which produces a characteristic crackling sound. In the phenomenon known as Murphy's sign, moderate pressure on the gallbladder surface projection produces pain which is also awakened by deep inhalation. However, a subcostal palpation described below is more precise. For the test of hepatojugular reflux, exert a slight pressure on the liver and maintain it for approximately thirty seconds. If swelling of the jugular veins appears, and then disappears when the pressure is lessened, you should think about right ventricular insufficiency. Take note of the abdominal venous dilatations with corresponding collateral circulation from compression of the inferior vena cava leading to engorgement of the portal vein. Cases of serious right cardiac insufficiency will also cause congestion and distortion of the liver.

Some general *digestive problems* such as anorexia, slow and laborious digestion, nausea, vomiting, abdominal distention, and gritty tongue are not very specific for

liver disorders. More distinctive symptoms include:

- morning vomiting of a thick, viscous liquid (common with alcohol toxicity), bitter regurgitations
- alimentary intolerance which often leads to pain after ingestion of fatty foods, eggs, or chocolate
- urgent diarrhea after eating (alternating diarrhea and constipation are often found with bad biliary evacuation, gallstones, or intestinal neoplasms)
- persistent discoloration of stools (grayish, ash, or putty-colored), which signifies inadequate biliary excretion, due to a decrease or lack of stercobilin in the stools. This symptom must be differentiated from the yellowish fatty stools associated with pancreatic insufficiencies, and the frothy yellowish stools from problems of the colon.

Spontaneous acute pains are due to a hepatic colic originating in the gallbladder or common bile duct. These sudden, intense, violent attacks are accompanied by nausea, vomiting, abdominal distention, and hypochondriac pain radiating toward the shoulders and back.

There is a slight increase in temperature. Murphy's sign is positive to indicate a gallbladder problem. This could be due to cholecystitis, infection of the bile ducts, pericholecystitis, pericholedochitis, or an inflammation of the sphincter of Oddi.

Differential diagnosis is difficult regarding:

- ulcers, stomach neoplasms
- acute appendicitis (retrocecal or subhepatic appendix)
- acute pancreatitis (pain tends to radiate more toward the epigastrium, the left thoracolumbar spine, and the left sacroiliac joint)

 right renal colic and all other problems of the right kidney accompanied by pain of the urethra, genitofemoral pain, dysuria, oliguria, or anuresis.

Dull pain is not very precisely localized and is therefore relatively difficult to analyze. It can be referred to the vertebral column, ribs, shoulders, or abdomen, and has several possible causes. If the pain is provoked by stress or consumption of foods such as eggs, cream, pork meat, fats, fried foods, or white wine, consider infection of the gallbladder, or gallstones. Acute infection of the bile ducts is manifested by sharp, pulsating pain accompanied by an increase of temperature. (These signs can also accompany acute hepatitis.) Hepatomegaly is revealed by an unpleasant feeling of weight and painful discomfort on the right side, radiating to the shoulders. Hepatic congestion, accompanied by a sense of oppression, cyanosis, and labored breathing on exertion are often of cardiac origin. Passive congestion with liquid retention is of cardiac origin, whereas active inflammatory congestion often follows hepatitis.

#### Palpation

Hepatic manipulation is often carried out in the seated position using subhepatic manual pressure. It is important that you recognize the various organs in relation to the inferior side of the liver, and that you know how to evaluate its consistency.

From right to left at the front are found: the impressions of the ascending colon, the gallbladder, the quadrate lobe, and the grooves of the ligamentum teres and the stomach. At the back: the right kidney, spigelian lobe, inferior vena cava, and stomach (Illustration 5-1). It is very difficult to separate these elements. After many years of practice I still have problems. The gallbladder and right kidney are often sensitive to palpation.

The liver mass is normally firm and smooth. Hepatic palpation is normally painless except for the gallbladder and, posteriorly, the right kidney. It is essential that you know the different pathological signs that can be felt by hepatic palpation (Dousset, 1964):

- A moderate but discrete hepatomegaly, painless, with multiple small, closely spaced protrusions ("hobnail liver") indicates cirrhosis, often of alcoholic origin.
- Hardness with "chestnut" protrusions, less numerous than in the preceding

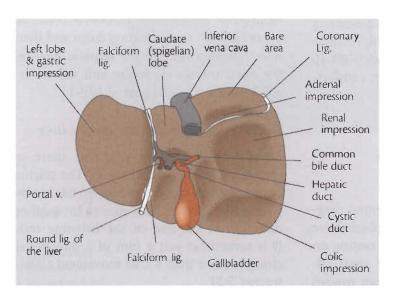

Liver: Inferior Surface

case ("uneven liver"), is characteristic of nodular neoplastic infiltrations.

- A liver covered with grooves ("tied-up liver") indicates a sclerotic framework typical of syphilis.
- The presence of 3-4 regular, round prominences which seem to shake on palpation indicates a hydatid cyst.
- One or more rounded, mobile prominences, very painful on palpation and accompanied by fever and alteration of general condition, means a liver abscess.
- A massive, hardened hepatomegaly which does not move with inhalation could be due to a primary hepatoma.

To conclude, if the liver does not have normal consistency and smoothness, or if it is painful outside the vesicular and renal zones, discuss with the patient the possible causes, and make sure that he undergoes appropriate diagnostic testing to rule out cancer and other serious pathologies.

# Osteopathic Diagnosis

#### **GENERAL LISTENING**

On general listening, the patient (in the seated position) carries out a right sidebending accompanied by a very slight left rotation around an axis which goes through R9-10 on the right. This is also the most comfortable position for hepatitis sufferers.

# LOCAL LISTENING: DIFFERENTIAL DIAGNOSIS

#### Liver

At the beginning of local differential diagnosis, the palm of the hand is applied above the umbilicus, the middle finger resting on the midline, the fingers slightly apart (*Illustration 5-2*). The palm is drawn toward

the right hypochondrium, rotates clockwise, and moves superiorly. The thenar eminence moves slightly into the abdomen and toward the right costal margin.

For the **gallbladder**, the palm only carries out very slight clockwise rotation, while the index finger and thenar eminence are placed on the midclavicular-umbilical line and then deeply under the costal margin.

For the **sphincter** of Oddi and the head of the pancreas, the hand pronates slightly so that the thenar eminence moves in deeply on the midclavicular-umbilical line, 3cm above the umbilicus, and is directed at a 30° angle from the transverse plane. At the end of the movement, the hand is only resting on the thenar eminence. For the **pylorus**, the hand moves toward the xiphoid process, moving slightly to the left or the right depending on the position of the pylorus. As a general rule, the pylorus can be found more frequently on the right, at about 6-7cm above the umbilicus.

For differential diagnosis of the **right kidney**, the thenar eminence moves toward the right (*Illustration 5-4*). However, it does not move upward in a subcostal direction. At the end of the movement it is pulled deeply into the abdomen, 2-3cm to the right of the umbilicus. For the **ascending colon**, the hand, with a significant clockwise rotation, moves toward the ascending colon and then into the abdomen. For the **hepatic flexure**, the hand rotates clockwise and moves toward the most lateral part of R10-11.

## Differential listening tests for the liver

Local listening shows you that there is something wrong with the liver. The origins of the problem can be diverse, which is why your palm often subtly moves in another direction at the end of the listening test. It is sometimes just a hint of a directional change rather than a true movement (*Illustration 5-3*).

#### OSTEOPATHIC DIAGNOSIS

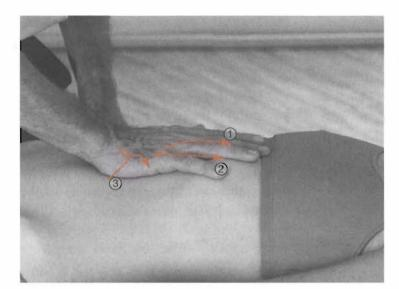

ILLUSTRATION 5-2
Local Differential Diagnosis: Liver

- 1. Liver
- 2. Gallbladder
- 3. Pancreas

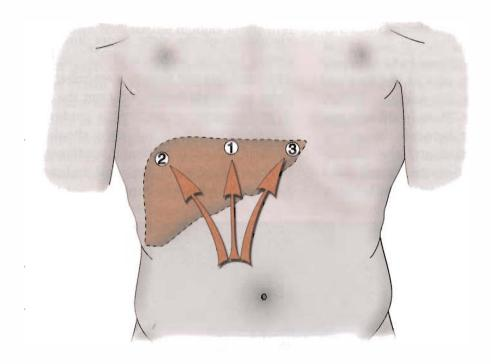

#### **ILLUSTRATION 5-3**

Listening Test for the Liver

- 1. Metabolic liver
- 2. Inflamed liver
- 3. Mechanical liver

These movements can be categorized into three main types (not counting the "emotional liver"):

- When the palm of your hand moves over the gallbladder without sinking in much, this points to a *metabolic liver*. These patients suffer from a liver problem due to indulgent eating, excessive drinking, certain medications, or drug use.
- When the palm of your hand moves to the right lateral side of the liver, this is an *inflamed liver*. You will find this in patients with hepatitis or, more rarely, with parasites. An interesting fact is that this area always has some kind of blemish. The memory of the liver cells is truly astonishing. Be sure not to confuse this result with listening for the hepatic flexure of the colon.
- When the palm of your hand obviously moves to the left side of the liver and even crosses over the midline, this is a mechanical liver. There is either a mechanical conflict between the gastroesophageal junction and the liver, or these patients had severe trauma, like a car accident or a fall on the back.

In *Trauma:* An Osteopathic Approach, Alain Croibier and I explain that, due to the oblique position of the heart, traumatic forces to the thorax mostly move toward the left side of the body. The highly elastic structure of the heart makes these collision forces rebound along the heart's main axis. The left triangular ligament and the spleen are located along the way of these collision forces and suffer the consequences of the trauma.

# Adson-Wright test

With hepatic dysfunction, this test is often positive, the pulse diminishing or disappearing on the right side, even without left rotation of the head. This positive result may be caused by tension of the hepatic fasciae. If the simple act of lifting the liver improves circulation of the right upper limb, you should look for problems of the liver, kidneys, and hepatic flexure. Remember that these organs are suspended from the liver. If participation of the liver is confirmed, systolic pressure on the right should be restored following successful treatment. In the case of a third degree renal prolapse (a kidney which has lost its attachment to the

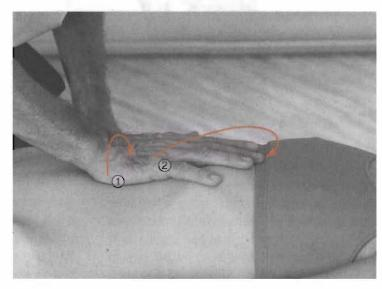

ILLUSTRATION 5-4

Local Differential Listening Test

1. Right kidney
2. Ascending colon (hepatic flexure)

liver), the hepatic lifting technique no longer affects it, and there will be no effect on the Adson-Wright test.

#### DIAGNOSTIC MANIPULATION

The area between the inferior edge of the right ribs and the umbilicus is certainly one of the most complex to investigate and often requires inhibition techniques in order to render a precise diagnosis. I shall only describe some sample techniques, leaving it to the practitioner to apply these principles to the organs which are not mentioned.

#### Inhibition

As one example, let's say your hand is drawn toward the liver without your knowing whether the liver, gallbladder, or hepatic flexure of the colon is involved. With the other hand, look for the motility of the liver and fix it in its neutral position halfway between inspir and expir. If your hand is no longer drawn toward the liver, this could be the source of the problem. Inhibition of the motility in this manner is the most precise method of testing whether a certain organ is or is not the source of a problem.

Now, suppose that inhibiting the liver has no effect on the movement of the hand.

The problem then involves either the gall-bladder or the hepatic flexure. Inhibit the surface projection of the gallbladder found on the midclavicular-umbilical line at its costal intersection. If the palm still moves upward and to the right, you can conclude that there is a problem of the hepatic flexure.

The inhibition technique can seem either simple or complex depending on the ability of your hand. It requires long apprenticeship and, once mastered, enables you to be very precise. If others are unconvinced, this precision can be objectively demonstrated using imaging techniques such as fluoroscopy, ultrasound, or scanning.

### Aggravation/relief

With hepatic injury, the liver is often sensitive and congested. The simple act of limiting its mobility can aid diagnosis. Suppose that you are hesitating between diagnosing a problem of the liver vs. the pancreas. One technique that will help you determine whether the liver is involved is to press with one hand on the posterior angles of R7-9 on the right (*Illustration 5-5*). If there is no problem with the liver, there will be no discomfort. If there is a liver problem, this

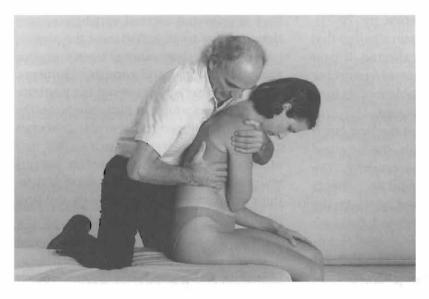

ILLUSTRATION 5-5

Costal Pressure Technique

pressure will be uncomfortable and even painful. Also, in patients with liver problems, as you follow the slight amount of motion that is there, respiration will become more difficult, and the sense of discomfort in the hepatic region will increase. In severe cases, the simple costal pressure causes the patient to hold his breath.

Relief maneuvers are less easily performed than those for the stomach. You can accompany the liver during exhalation and then maintain it. If this relieves hepatic discomfort, you can assume that the liver is the cause. But this would be to ignore all the organs suspended from the liver. I prefer to lift the liver, in conjunction with initial pressure on the posterior and lateral angles of the ribs. With hepatic problems, R7-9 are sensitive to this type of pressure. If the sensitivity disappears as you lift the liver, this supports the idea of hepatic involvement.

#### Lift

Of all the viscera, the liver is certainly the easiest to move completely. The liver lift is performed with the patient in the seated position and the practitioner behind him. Utilizing the direct subcostal approach, put your fingers below the liver and lift it up (see also *Visceral Manipulation*, pp. 70-71). Immediate provocation of pain signifies that the actual hepatic tissue is affected. If pain is felt when the liver is passively returning to its original position, a problem of its ligamentary attachments is indicated.

With serious problems of the liver (such as hepatitis), Glisson's capsule, the liver, and its attachments all become sensitive. The liver lift is particularly useful in patients with chronic hepatic disorders, in whom the liver is heavier than normal and Glisson's capsule less supple; i.e., the liver itself is sensitive and so are its attachments (as they are strained by the increased weight).

# ASSOCIATED SKELETAL RESTRICTIONS

#### Thorax

Restrictions of thoracic vertebrae and ribs are well-known and fairly characteristic with hepatic injury; they typically involve T7-T10 and R7-10. Costovertebral mobility tests are disturbed and compression of the spinal and transverse vertebral processes, or the posterior angles of the ribs, creates liver sensitivity. A primary costothoracic restriction does not permit any movement during mobility tests, whereas a secondary restriction of hepatic origin may permit limited movement. This relationship between the ribs and the liver does not only go in one direction; a direct fall on the ribs can result in lifelong hepatic problems.

#### Cervical vertebrae

Liver problems often result in right or bilateral cervical vertebral restrictions (initially at the level of C4-5), while gallbladder problems usually lead to problems on the left. This ipsilateral restriction can be explained both by the interplay of the right cervical/ pleural fasciae and the irritation of the right vagus and phrenic nerves. I am more and more convinced that relationships between liver injuries and cervical vertebrae restrictions are due to an irritation of the phrenic nerve, which innervates Glisson's capsule and the triangular and coronary ligaments. The phrenic nerve connects to the posterior cervical plexus which, in turn, innervates the capsules of the cervical articular processes and the intertransverse muscles. This may explain why C5-6 are restricted in patients with liver problems. Initially, these restrictions occur more on the right side and later become bilateral.

#### Glenohumeral periarthritis

Glenohumeral periarthritis is found mostly

on the right when related to liver dysfunction. Glenohumeral periarthritis of traumatic origin is less common than that attributable to an organ. The liver attaches itself to the diaphragm and pleura, and the latter is attached to the cervical column and ribs. Any abnormal tension of the liver can be transmitted by this system of attachments and directly irritate the cervical/brachial plexuses and associated fasciae.

To obtain confirmation of hepatic involvement, perform the glenohumeral articulation test (see Chapter 1) while lifting the liver. If the shoulder's mobility is noticeably improved by the lifting, you may conclude that there is a problem of the hepatic fasciae. If inhibition of the hepatic region improves the shoulder's mobility, this indicates a problem of the liver itself. If there is no improvement at the shoulder with either of these techniques, the problem is most likely with some other organ, or with the shoulder itself.

Glenohumeral periarthritis and the phrenic nerve: Similar to the connection mentioned above, the synovial shoulder joint pulls at the sensitive fibers of C4-6, which explains its excitability vis-à-vis the phrenic nerve.

Glenohumeral periarthritis and the hormonal balance: The liver metabolizes estrogen. In fact, it is a very estrogen-dependent organ. When it is full of toxins, this will irritate the cervical spine via the fasciae and nerves and this irritation is transmitted to the sensitive nerves of the shoulder joint. This may explain why glenohumeral periarthritis is so common in menopausal women.

Glenohumeral periarthritis and toxic substances: Intoxication of the liver may be due to alcohol and drug abuse, bad eating habits, and also the use of certain medications. Always be aware that numerous medicines can lead to tendonitis, periarthritis,

and other myalgias. Make it a habit to ask your patients about their regular intake of medicines.

#### Diaphragm

People with hepatic problems often breathe primarily with their left hemidiaphragm. In order to alleviate the discomfort and decrease the amount of work necessary for breathing, the diaphragm seems to respond by relaxing the right phrenohepatic attachments. You can use this phenomenon to evaluate the results of your treatments. At the end of the session, the left and right parts of the thorax should move together smoothly, indicating harmonious diaphragmatic respiration.

#### Sciatica

Although sciatica of purely discal origin does exist (see Chapter I), this disorder is more commonly of visceral origin. In regard to the liver, it is important to separate left vs. right sciaticas. With left sciatica, a significant collateral venous circulation develops as a result of portal hypertension. At the rectosigmoid level, the hemorrhoidal veins are dilated, causing inflammation and congestion of the sacral region. My experience indicates that the epidural veins which depend on the azygous system are also congested and dilated, to such an extent that a left sciatica of venous hepatic origin can occur. These forms of sciatica are very acute and unresponsive to medical treatment or physical therapy. They are not to be manipulated at the lumbosacral region as this can increase the irritation of the local tissues. For left sciatica, perform a Lasègue test with an inhibition point at the sigmoid and then the liver. This is the most efficient technique and can indicate the first region to be manipulated.

Left sciatica is also closely related to dysfunction of the urogenital system (more

about that in Chapter 9). The left kidney is very dependent on the genital venous system which, in turn, is dependent on the portal system.

With right sciatica, hepatic participation may result from disturbance of the hepatic fasciae, right kidney, ascending colon, psoas, or lower limbs. This symptom is often found with fibrosis of the liver and/or its attachments. The Lasègue test is carried out with direct inhibition of the liver, and, when positive, the gain should be considerable. These sciaticas are theoretically easier to treat than those on the left.

#### Lower limbs

Restrictions of the left lower limb correspond more to problems of the hepatic vein and inferior vena cava. They are rarely fascial or mechanical joint restrictions, whereas right restrictions often are. The most common mechanical restrictions in my experience have involved the lateral part of the right lower limb, including the proximal and distal tibiofibular articulations, cuboid, and fifth metatarsal.

# **Treatment**

The osteopathic approach requires looking at each case on an individual basis. It does not allow one to make up a list of simple rules on the order of "hepatitis = such and such a technique" and "cirrhosis = another technique," etc. I treat the liver whenever the hepatic and perihepatic tissues lose their natural elasticity.

Manipulation of the liver clearly has an effect on its metabolism, and on its role in the digestive, endocrine, and immune systems. I have achieved good clinical results with my treatments but, unfortunately, have not yet been able to obtain formal quantitative proof of these effects (e.g., improve-

ment in standard liver function tests after manipulation).

Where there are definite signs of portal hypertension, be very careful with direct manipulation. The vessels and hepatic tissues will be quite fragile. A fever accompanying the classical hepatic symptoms can signify viral hepatitis. I am not certain whether manipulation is advisable in an evolving hepatitis; it is certainly useful in the sequela period. I also recommend great caution in the presence of weight loss, anorexia, mild fevers, cervical adenopathy, hepatomegaly and splenomegaly, hepatic rubs, or irregular and painful subhepatic palpation.

#### LOCAL TREATMENT

Local treatment consists essentially of stretching and stimulating the liver attachments and liberating the bile ducts. For the liver attachments which are deep and subcostal, work via the ribs and the liver itself. For example, to stretch the right triangular ligament, lift the liver by its right extremity and let it return to its original position. The stretching of the ligament will occur during the return phase. Be sure to work on all three planes (frontal, sagittal, and transverse) when treating this ligament.

In the remainder of this section I will describe some new techniques, assuming (as I have throughout this book) that the reader is familiar with those presented in *Visceral Manipulation*.

#### Recoil

An effective recoil technique, with the patient in the seated position, can be carried out while lifting the liver. Stand behind the patient, hands under the right costal margin in a subhepatic position. Gently lift the liver and then quickly let it go. This lifting is performed differently depending on the ligament upon which you are concentrat-

ing. For the coronary ligament, place your fingers on the middle of the liver and push posterosuperiorly. For the left triangular ligament, place the fingers to the left of the midline (as with stomach manipulation) and push the liver posterosuperiorly and to the left. For the right triangular ligament, place the fingers on the right extremity of the liver and lift it posterosuperiorly and to the right. This technique should be repeated 3-4 times at the site of the problem. Recoil is particularly useful for a "frozen" liver which has lost its motility. It has significant proprioceptive actions.

### Indirect techniques

Indirect manipulation can be performed on three planes, using the ribs. For manipulation on the **frontal plane**, with the patient in the supine position, place yourself on her right, with your right hand on the right lateral costal margin and your left hand fixing the right shoulder. Push the bottom right ribs in the direction of the umbilicus until you reach the limit of costal elasticity (*Illustration 5-6*). You can then treat either by pulling the costal margin toward yourself while grasping the edge of the liver in your hands, or by letting the ribs come

back suddenly in recoil. Before applying this technique, mobilize the ribs several times to gain elasticity and to engage the mechanoreceptors. At the end of manipulation, combine the costal maneuver with stretching of the arm in order to increase the stretching effect of the hepatic attachments on the diaphragm and pleurae.

For a variation with the patient in the left lateral decubitus position, place yourself behind her with the table in a low position (adjustable-height tables certainly increase our efficiency). Push the bottom ribs toward the umbilious as with the supine variation. This very efficient technique can also be performed with transverse compression (Illustration 5-7). You work with your body weight. For a third variation, with the patient seated, seat yourself to his left with your hands around and compressing the right inferior aspect of the thorax (Illustration 5-8). The advantage of this technique is that it permits the mobilization of the lateral plane of the liver (which is often restricted after hepatitis) on the ribs.

For indirect manipulation of the liver in the **sagittal plane**, with the patient in the lateral left decubitus position with legs bent, position yourself behind the patient. Place

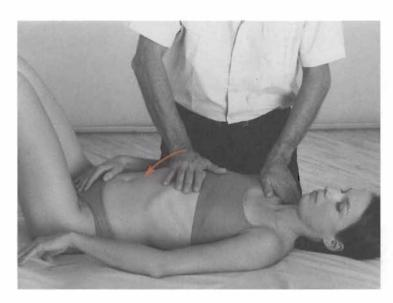

ILLUSTRATION 5-6
Indirect Manipulation of the Liver
(Frontal Plane)

Transverse Compression of the Liver (Lateral Decubitus Position)



your left hand behind the right ribs, facing the posterosuperior part of the liver, while the right hand is on the front of the body, facing the anteroinferior part of the liver (the positions of the hands can be reversed). Your hands will function synchronously, one pushing the ribs and liver anteroinferiorly and the other serving as a fixed point. To add recoil to this technique, wait until the hand which is mobilizing anteroinferiorly is at its maximal extent. With the other, push the ribs posterosuperiorly and then, simultaneously, release both hands (*Illustration*)

5-9). In a variation on this technique, the patient is in the seated position with hands clasped behind the neck. Place your right palm on the posterior angles of the ribs which protect the liver. With your left hand, lift the patient's elbows, bringing the vertebral column and ribs into backward bending while pushing the posterior part of the ribs anterosuperiorly. This technique permits stretching of the posterior attachment zones of the liver, as well as the diaphragm, pleurae, and costal cartilages.

Indirect manipulation of the liver is also

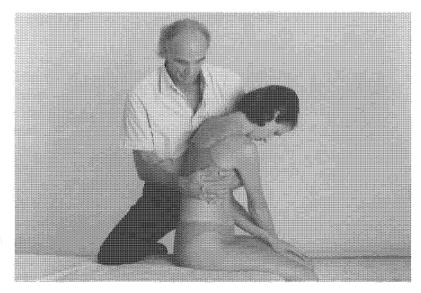

Transverse Compression of the Liver (Seated Position)

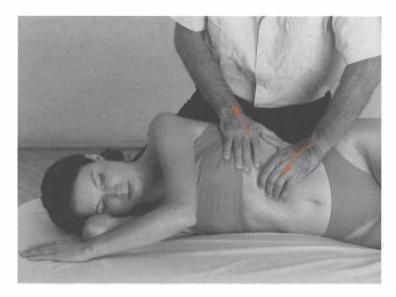

ILLUSTRATION 5-9
Sagittal Manipulation of the Liver (Lateral Decubitus Position)

possible in the *transverse plane*, with the patient in the left lateral decubitus position. This technique consists of pushing the ribs in a superior rather than inferior direction. In order to successfully take the ribs and liver with you, place both thumbs on the posterior part of the right ribs (*Illustration 5-10*). This movement is harder to perform but is an important addition to your repertoire. It strongly engages the liver attachments, particularly the left triangular ligament. For a variation in the seated position, take up the patient's elbows with one hand in order to

bring the upper limbs, ribs, and vertebra into left rotation. The other hand, applying right costal pressure, serves to increase the stretching.

## **COMBINED TECHNIQUE**

With the patient in the supine position, maintain the right side of his thorax against the table and bring the bent lower limbs into left rotation. Alternatively, with the patient in the left lateral decubitus position, use one hand to stretch the right arm pos-

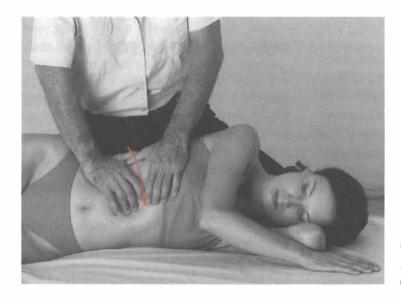

ILLUSTRATION 5-10
Indirect Manipulation of the Liver
(Transverse Plane)

Combined Manipulation of the Liver (Lateral Decubitus Position)



terosuperiorly. With the other hand, push the lower right hemithorax downward and, only afterward, toward the xiphoid process (*Illustration 5-11*). This is also an excellent form of stretching for the liver, diaphragm, and pleurae.

## **VISCOELASTIC TREATMENT**

For this treatment, have the patient assume the supine position, with knees bent. Stand on her right, place your dominant hand on her ribcage, facing the middle portion of the liver, and place the other hand below the posterior ribcage which protects the liver (Illustration 5-12).

Initially, compress the ribs with both hands. When the ribs reach the end of their elasticity, you can feel the resistance of the liver. Imagine squeezing a sponge which will progressively regain its original shape. Little by little, let go of the liver and the ribs. Repeat this technique about ten times. It seems to be very beneficial in patients with depression or low energy.

#### **INDUCTION**

General induction can be performed with

the patient in the seated position. I like this technique because my hands are directly on the liver and the whole body works with me. Apply hepatic subcostal pressure with the fingers, and proceed with the general induction technique (Chapter 1). At the end of the technique, perform a double induction, one by mobilizing the liver and the other by exaggerating the general listening technique. The patient's body will move around the liver. This whole-body technique will free restrictions (if present) of the right kidney, pyloric region, hepatic flexure, extrahepatic bile ducts, lesser omentum, etc.

#### TREATMENT STRATEGY

Treatment of the liver should begin with hepatic lifting techniques which mobilize all the liver attachments and enable you to directly evaluate the hepatic tissue. After 5-6 mobilizations, follow up with recoil and techniques which free the extrahepatic bile ducts, as described in Chapter 6. Retest all the articulations of the liver. If a serious restriction persists, focus on releasing it, and the others will free themselves. Do not forget the lower limbs.

Induction techniques of the liver are

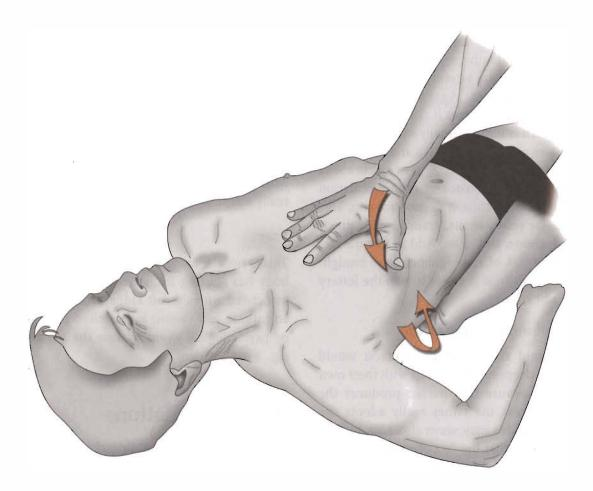

ILLUSTRATION 5-12

Viscoelastic Treatment of the Liver

more effective when all other tissue tensions have already been released. Hepatic restrictions are often accompanied by problems with the coronal and right squamous sutures, and of course the sphenoid bone. The latter changes constantly, following the tensions of the fasciae which connect it to the rest of the body.

# **Emotional Relationships**

## Real self

There is a special relationship between the liver and the "real self," the person that you want to really know one of these days. I do

not refer to egoism here. In fact, the better you know yourself, the better you relate to other people.

## Purpose of life

You may be superficially successful in life, without really successfully living your life. Everyone of us has a purpose and a reason to be here. It may be difficult to figure out the purpose of life in general, but everyone should find out a purpose for their own life. People that have a hard time figuring out their own purpose in life often have liver problems. The reverse is not necessarily true.

# Uniqueness of life

Every person is unique. To make your way through life with serenity, you have to be aware of this fact. Against all odds, you were born. Think about it. The probability of being born is infinitesimally small: A woman produces about 500,000 ova and only one is chosen to produce you. A man ejects about 70 million spermatozoa at each ejaculation and only one is chosen to produce you. This is true for your parents, grandparents, greatgrandparents, and so on. Add to that the fact that only 30% of all pregnancies are brought to term. Really, it is easier to win the lottery than to be born!

## Relationship with the mother

You would think that any person would have the deepest relationship with their own mother, because the mother produces the child whereas the father really adopts the child. This idea may seem shocking to you, but I believe that the fact of carrying a child in your body for nine months and then to give birth to the child cannot be compared to the simple act of contributing to the fertilization of the egg. It is over time that the father comes into a deeper relationship with the child.

## Depression

It is almost automatic: Whenever you see a patient with depression, the listening test will more often than not lead you to the liver. Some people have to use drugs to treat the problem, at least for a while. But if the drugs are taken too long, they will poison the liver and make the depression worse.

#### Anger

The liver is the organ associated with hot, intense anger which even a baby or a young child can experience. It is a feeling that is basic, yet hard to understand, where the

person takes out the anger against others and even against themselves. This kind of feeling generates mild emotional manic-depressive disorders (cyclothymia).

#### Frustration

I am not talking about material frustration, but a more internal feeling of frustration where the person does not live the life he really wants to live.

#### Fear

This is not the same basic fear, which everybody has starting from birth, and which is associated with the left kidney. Instead, it is an intense fear caused by a violent physical or psychological event against the person, e.g., a car accident.

# Recommendations

Be wary of cervical or supraclavicular adenopathies. If these exist, always refer the patient for appropriate evaluation. In a patient who shows hepatic problems without known infection, the observation of hepatomegaly in association with splenomegaly and a hard, irregular, and painful liver necessitates immediate referral to an oncologist.

Benign hepatic injury, on the other hand, is an indication for osteopathic treatment, which will in most cases produce positive results when applied systematically. Because this type of problem is extremely common, we have our work cut out for us!

Some patients are hypersensitive to the presence of sulfites used for preserving certain foods (cider, beer, whiskey, fish, seafood, fast foods, sauerkraut, French fries, canned mushrooms, various fruits and vegetables, etc.). Sulfites are used to prevent foods from changing color and are also found in

many wines. These compounds can cause migraines, urticaria, conjunctivitis, food intolerance, and a variety of other (sometimes puzzling) symptoms. Help your patients to be aware of these possibilities. Sulfites are commonly used, and potentially toxic to the

liver and gallbladder, yet many people know nothing about them. A sensible diet associated with appropriate manipulation of the liver, gallbladder, and bile ducts brings good results for problems due to hepatic malfunction, including those affecting the skin.

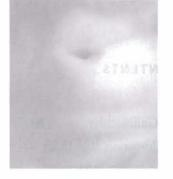

# CHAPTER 6

# The Gallbladder and Bile Ducts

## CHAPTER CONTENTS

```
Physiology and Anatomy ... 109
    Pressures ... 111
Pathology ... 111
    General Symptoms ... 111
    Biliary Colic and Occlusion ... 112
    Gallstones -- 112
         Symptoms and complications ... 113
    Cholecystitis 114
         Acute ... 114
         Chronic ··· 115
    Other Disorders ... 115
    Less-Common Symptoms ... 116
Diagnosis · · · 117
    Palpation ... 117
    Local Differential Diagnosis ... 117
    Inhibition ... 118
    Other Tests ... 118
    Associated Skeletal Restrictions ... 119
Treatment ... 120
```

Release of Restrictions ... 120

# CHAPTER 6 / CONTENTS

Evacuation of Gallbladder ··· 120

Stretching of Common Bile Duct ··· 120

General Induction ··· 121

Direct Technique ··· 122

Recoil ··· 122

Treatment Strategy ··· 122

Hormonal factors ··· 123

Emotional Relationships ··· 124

Everyday problems ··· 124

Everyday worries ··· 124

Practical issues ··· 124

Recommendations ··· 124

Contraindications ··· 124

Advice to the Patient ... 125

# 6 / The Gallbladder and Bile Ducts

I AM DEVOTING a separate chapter to the gallbladder and bile ducts because, in spite of their close anatomical and physiological relationships to the liver, their pathology often affects the body in different ways. Functional problems of the gallbladder are common and frequently show psychological or emotional causes and effects. This organ has the role of accepting overflow in all senses of the word. One could almost say that in some cases a spasm or inflammation of the gallbladder can be a beneficial response in terms of the whole body.

For me, gallbladder problems are similar to duodenitis in that they may not appear serious in the beginning, but must be carefully watched as they can lead to the development of ulcers. A prolonged pathology of the bile ducts can have serious consequences on hepatic integrity. Some disorders which affect both the liver and gallbladder were discussed in the previous chapter.

# Physiology and Anatomy

The gallbladder has a capacity of about 33ml. It stores bile which is produced in the liver, and regulates its passage into the duodenum via the common bile duct. The gallbladder

is partially peritonized, which may explain its sensitivity and mobility. The cystic duct which empties the gallbladder is curved, 3-4cm long, and has a diameter of 3-4mm. It joins the common hepatic duct from the liver to form the common bile duct, which in turn joins the pancreatic duct to enter the duodenum via the duodenal papilla (sometimes called the ampulla or papilla of Vater). The sphincter of Oddi regulates passage of bile through the duodenal papilla.

In order to manipulate the gallbladder effectively, you should be familiar with the orientation of its body, which is from front to back, from left to right, and from bottom to top (*Illustration 6-1*). It is necessary to follow this oblique axis closely in order to obtain good results. Otherwise, your treatments may have an adverse effect.

In adults, the surface projection of the gallbladder is on an imaginary line connecting the umbilicus to the right nipple or mid-clavicle, at its intersection with the costal margin. However, in children it is much more medial. The gallbladder has a variety of anatomical relationships which can lead to restrictions and disruption of proper function (Illustration 6-2).

Sympathetic innervation of the gall-bladder is from the celiac ganglion, and in-

## CHAPTER 6 / THE GALLBLADDER AND BILE DUCTS

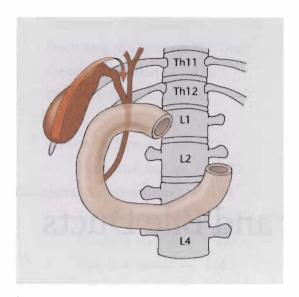

ILLUSTRATION 6-1
Orientation of the Gallbladder

nervation of its peritoneal surface from the phrenic nerve. Sensory nerves of the gall-bladder and bile duct, which can produce a sensation of pain, are stimulated by the tension existing in the walls of these structures. Contraction of smooth muscle in the wall depends on the vagus nerve, i.e., biliary excretion is under parasympathetic control. Secretion of bile in the liver is controlled by the hormones secretin, gastrin, and cholecystokinin (CCK).

The gallbladder concentrates the bile salts and pigments it receives from the liver as much as 40-fold. Half an hour after the appearance of chyme in the duodenum, release of CCK, in combination with gastrin and vagal reflexes, causes emptying of the gallbladder. On average, 15ml of bile are released by contraction of the gallbladder. This contraction increases the pressure in the common bile duct, opening the sphincter of Oddi. Normally, pressure in the pancreatic duct is higher than that of the common bile duct.

The state of the gallbladder depends greatly upon the individual's psychological status. In particular, when a person is upset upon receiving bad news or seeing an accident, the body's first reaction is often an intense contraction of the gallbladder (less often the stomach). With repetition, this phenomenon can lead to inflammation. This correlation between the psyche and gallbladder applies primarily to superficial psychological tensions; when the problem is deeper and stronger, the entire liver reacts.

The common bile duct is 6cm long, very wide in its upper part, and becoming narrower inferiorly. It is deeply set (10-15cm under the skin), and attached to the posteri-

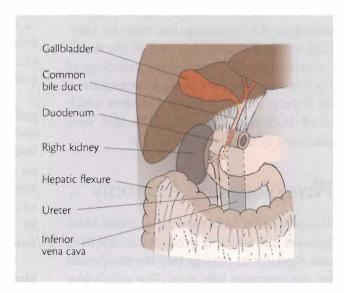

ILLUSTRATION 6-2
Relationships of the Gallbladder
(after Gregoire and Oberlin)

or side of the superior duodenum. This bile duct is sensitive, particularly to rapid distention. The pain fibers, as they run toward the spinal cord, are associated with the sympathetic afferent fibers. Normal, progressive elevation of pressure in the common bile duct causes only occasional vague discomfort. Pain is produced only by sudden elevation of pressure (biliary colic).

An understanding of biliary dyskinesia increases our appreciation of the conditions needed for efficient functioning of the bile ducts: a good duct system, suppleness of surrounding tissues, good tone, and good synchronization of the gallbladder with the sphincter of Oddi. These conditions will be discussed in sequence below.

Diameter of the ducts must be regular, lumen unobstructed, and the walls extensible, elastic, tonic, and able to maintain longitudinal tension. As much as one liter of bile per day may pass through these ducts. You can achieve significant effects on this duct system, i.e., increase traction along the longitudinal axis in order to increase the parietal force of contractility, and release mechanical restrictions by removing fibroses from the fascial environment of the common bile duct, cystic duct, and gallbladder. These manipulations are performed while the organ is under traction (first longitudinal and then transverse).

## **PRESSURES**

Mechanical problems of the gallbladder and bile ducts are hydraulic in nature. Diaphragmatic attraction, which has a major role in liver function, does not have the same effect on the gallbladder. Pressure within the bile capillaries must exceed the resistance of viscosity. Following inflammation, pressure must be even greater to overcome the added resistance of friction within the bile capillaries and the decreased elasticity of the surrounding tissues. In the intervals between

periods of digestion, the resistance of biliary flow, opposed by the sphincter of Oddi, directs most of the bile toward the relaxed gallbladder.

When fasting, the pressure in the lumen of the gallbladder is only  $10 \text{cm} \ \text{H}_2\text{O}$ , the equivalent of abdominal pressure. When the gallbladder contracts following a meal, its pressure is approximately  $30 \text{cm} \ \text{H}_2\text{O}$ . Pressure of biliary secretion in the liver is approximately  $20 \text{cm} \ \text{H}_2\text{O}$ , and that in the common bile duct  $7\text{-}12 \text{cm} \ \text{H}_2\text{O}$ . The pressure necessary for crossing the sphincter of Oddi is about  $15 \text{cm} \ \text{H}_2\text{O}$ . Expulsion of bile by contraction of the gallbladder is necessary to accomplish this. If there are gallstones present, they will go into the common bile duct because of this same force.

Hormonal changes are important in the processes of contraction and stone formation. For example, progesterone slows down parasympathetic motor activity and biliary evacuation, leading to the formation of stones. Rapid liquid absorption by the mucosa of the gallbladder (also under hormonal controls) prevents pressure rising in the bile ducts, but also encourages the formation of stones.

Clearly, the gallbladder is not simply an inert bag that contains bile, but an active structure with important connections to the endocrine and nervous (including psychological) systems. To work efficiently, it must have soft walls that permit rapid absorption of liquids. Manipulation of the gallbladder affects not only excretion of bile, but also its other excretory functions and pressures throughout the biliary system.

# Pathology

## GENERAL SYMPTOMS

I shall discuss throughout this section the symptoms of injury to the gallbladder or

common bile duct in specific and well-defined pathologies. First, I would like to mention some classically-known general symptoms of injury to these organs. Recall that for ulcer sufferers, meals typically relieve the symptoms of discomfort for an hour or so. With mechanical biliary problems, malaise is likewise slightly relieved immediately after eating. Soon, however, the symptoms increase: nausea, heaviness, fine perspiration, fever, and selective aversion for certain smells and tastes (e.g., chocolate, cream, fatty foods). Other general symptoms include stale alkaline-smelling breath (ulcers or gastritis more often cause acid-smelling breath) and right retroscapular pain at the insertion of the levator scapulae on the shoulderblade. This pain is most certainly due to the phrenic nerve connection. A number of less common symptoms will be mentioned later in this section.

## **BILIARY COLIC AND OCCLUSION**

These disorders involve quick and complete obstruction of bile flow by a stone, spasm, or constriction. Colic has a very abrupt onset, can last for hours, and ends fairly quickly, leaving a sensation of soreness. This distinguishes it from intestinal problems, which have a more gradual onset. Also, colic pain is not aggravated by movement, whereas pain of musculoskeletal origin often is. The most frequent cause is a stone in the cystic duct. Pain is felt in the right hypochondrium, with radiation to the right retroscapular area. There is a sensitive point facing the gallbladder caused by inflammation of the adjacent parietal peritoneum.

Spasm of the gallbladder or common bile duct leads to sudden, tearing, transfixing attacks of pain accompanied by nausea, vomiting, abdominal distention, and pain in the right hypochondrium radiating toward the shoulders or the back. The temperature

may be slightly elevated. Murphy's sign is positive for gallbladder problems. One can also consider inflammation of the gallbladder, bile ducts, or surrounding tissues including the sphincter of Oddi. There may be some difficulty in differentiating these diagnoses from:

- · ulcers or stomach tumors
- acute appendicitis attacks (retrocecal or subhepatic appendix)
- acute pancreatitis (pain radiates more toward the epigastrium, left side of the thoracolumbar column, and left sacroiliac joint)
- right renal colic or any right kidney problems accompanied by urethral pain, pain along the path of the genitofemoral nerve, or painful, excessive, or reduced urination.

Occlusion of the lower part of the common bile duct is a rapid and severe disorder accompanied by acute epigastric pain. Bile backs up and causes distention of the tributary ducts, leading to stimulation of the visceral stretch and pressure receptors. Resulting pain may also be perceived around the right scapula or cervical vertebrae. Progressive narrowing of the common bile duct, in contrast to complete occlusion, is painless. With occlusion, jaundice will occur because concentration of conjugated and nonconjugated bilirubin increases in the blood and tissues. Other symptoms include intense itching, fatty stools, tendency to hemorrhage, fever, and chills. In 75% of cases, bile duct infection (cholangitis) is the origin of the problem.

### **GALLSTONES**

This is an extremely common disorder. In the United States, 8% of men and at least 20% of women over the age of 40 are affected by gallstones, and two million cholecystec-

tomies are performed every year. Following the cutting of the vagus nerve to the stomach (abdominal vagotomy), gallstones increase because of massive elimination by the gallbladder, which shares the same innervation. Therefore it is very important to monitor activity of the bile ducts in ulcer patients who have undergone this operation. Gallstones are usually made up of calcium bile salts and cholesterol. Stones made up of cholesterol are more frequently due to a dysfunction of the liver than a dysfunction of the gallbladder because the liver secretes a lithogenous bile saturated with cholesterol. We cannot tell for sure how long it takes for a stone to form, but in vitro, the center of an artificial stone can form in as short a time as a few hours.

Possible causes of stone formation include:

- excess of non-soluble (and/or deficit of soluble) substances
- excessive concentration of bile in the gallbladder, with stasis
- excessively strong tonicity of the sphincter accompanied by weak tonicity of the ducts
- disturbed afferent nerve stimulation, spasms of the bile duct wall, or too great a parietal thickening
- a fibrosed or scarred visceral environment (as may follow an ulcer); the scarring fixes the antropyloric region and duodenum, and contributes to pressure imbalances between bile capillaries
- age, because saturation of bile with cholesterol increases until middle age.
   Frequency of stones is twice as high in women under 50 vs. those over 50.

There have been many studies of the factors which contribute to gallstone formation, but conclusions have been highly variable.

At puberty, as ovarian function begins, the concentration of cholesterol in bile increases. Estrogen-based birth control pills, and estrogen itself, increase the cholesterol saturation of bile. Thus, incidence of gallstones increases for women on the pill or toward the end of pregnancy. My clinical experience has shown that use of oral contraceptives leads to biliary excretion problems associated with acne, overactive sebaceous and sweat glands, dermatitis, greasy hair, etc. Diabetes also increases the likelihood of stone formation.

# Symptoms and complications

Symptoms of gallstones are similar to those of biliary colic. Pain may be absent, or occur mainly in the initial stage, or be severe and accompanied by chills and fever. Utilization of imaging techniques has demonstrated that many people carry enormous stones without realizing it. The gallbladder simply becomes nonfunctional, but without outward symptoms. Migraine headaches sometimes occur during a gallbladder attack. On the other hand, some migraines have no connection with gallstones, but often accompany hiatal hernia or diverticulosis.

Symptoms of stones in the common bile duct include epigastric and thoracic column pain, transitory and moderate jaundice, fever, continuous chills, and vomiting. Sometimes intestinal bacteria (e.g., *E. coli, Streptococcus*) are found in the gallbladder. The patient appears generally healthy apart from symptomatic attacks. When stones are present in the common bile duct, the gallbladder is typically fibrosed and non-distensible, a clear indication for osteopathic treatment.

Possible complications of gallstones include acute or chronic cholecystitis (see below). Chronic cholecystitis is a sclero-inflammatory condition of the gallbladder walls where they attach to the omentum or adjacent organs. Symptoms of acute chole-

cystitis follow a well-established order (in 24-36 hours) of pain, fever, and jaundice. Stones in the common bile duct can bring about pancreatitis or, more rarely, cholangitis, liver abscess, cirrhosis, empyema (accumulation of pus in an organ), or even fistulization or obstruction of the intestine.

In the case of an obstruction of the common bile duct, one finds either a large dilated gallbladder or a small contracted gallbladder, depending on whether the obstruction was produced by a tumor of the pancreatic head or by a biliary stone. This is because the common bile duct does not have a supraduodenal portion, while the terminal portion of the hepatic duct is behind the duodenum. If the obstruction results from a pancreatic tumor (Illustration 6-3), the common bile duct is blocked at the terminal end and bile accumulates in the gallbladder, which becomes distended. If there is a stone in the supraduodenal portion of the hepatic duct, bile cannot reach the gallbladder. Because the organ is then nonfunctional, it contracts (Illustration 6-4). Also, when there is a stone in the bile

Common bile duct

Duodenum

Pancreas

ILLUSTRATION 6-3
Obstruction of the Common Bile Duct by a Pancreatic Tumor (after Testut)

duct, the gallbladder is usually scarred and therefore does not become distended.

This phenomenon is known as Courvoisier's law, named after a French surgeon (1843-1918) who stated that a dilated gall-bladder in a jaundiced subject without biliary colic is likely to result from a neoplastic obstruction of the common bile duct (usually carcinoma of the pancreatic head).

## **CHOLECYSTITIS**

#### Acute

Acute cholecystitis, in 95% of cases, results from a stone located in the cystic duct. The other 5% of cases are due to trauma or effects of surgery. The severe distention of the gallbladder which occurs in this disorder interferes with normal circulation and lymphatic drainage, allowing the proliferation of commensal (and normally harmless) bacteria.

Symptoms include intense pain of the upper right quadrant, nausea and vomiting, fever, mild jaundice, muscular guarding, and pain upon listening and palpation.

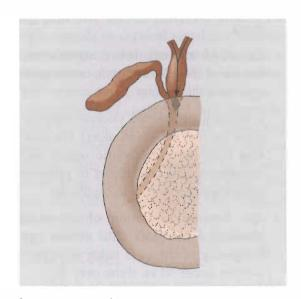

Obstruction of the Common Bile Duct by a Gallstone in the Hepatic Duct (after Testut)

Sometimes symptomatology is moderate, with only a vague pain of the right shoulder. When there is intense epigastric pain with definite jaundice, a stone is almost certainly present. In 50% of cases one can palpate a sensitive mass comprising the distended gallbladder and adhering omentum.

Murphy's sign is pathognomonic for gallbladder dysfunction. It is performed in the following manner: Press just below the right costal margin at the midclavicular-umbilical line (the surface projection of the gallbladder) and have the patient breathe in deeply. An increase of pain accompanied by a sudden holding of the breath is a positive Murphy's sign which signifies a problem with the gallbladder.

Differential diagnosis: Colic pain is perceived low down, does not block respiration, and does not radiate upward, but more toward the lumbosacral region and sacroiliac articulations. The pain of cholecystitis may be confused with that of myocardial infarction, ulcer, pancreatitis, pneumonia of the right inferior lobe, acute nephritis, renal colic, or intestinal occlusion. I must emphasize that cancer of the gallbladder presents no particular symptoms. Be particularly wary of cases with generalized signs of toxicity such as malaise, fever, loss of appetite, weight loss, jaundice, and dark and scanty urine.

### Chronic

Chronic cholecystitis presents as repeated episodes of acute cholecystitis, the mucosa and smooth muscles of the gallbladder being replaced by fibrous tissue. There are frequently adhesions with neighboring structures. The ability of the gallbladder to concentrate bile is impaired. Symptoms of chronic cholecystitis are the same as those of acute cholecystitis, but often with only a slight fever.

Laparoscopic surgical procedures are

more effective than standard surgical procedures, but they do depend on the dexterity of the surgeon. With this procedure, the common complications from surgery can be avoided. Even so, as with open surgery, functional improvement after an operation is far from being the rule. Even if surgical removal of the gallbladder was necessary, the cause of the original biliary colic will still be around. It is important to ask the question, Why were gallstones formed in the first place and what could be done to avoid them?

I am no longer surprised when I encounter gallstone patients who have undergone surgical removal of the gallbladder without notable improvement of their symptoms. The actual stone is not always of great physiological significance, and may not explain all the symptoms. Sometimes, after surgical intervention, the patient feels even worse. Possible explanations include incomplete surgery, residual stones of the common bile duct, other disorders of the gallbladder or bile duct, asymptomatic neoplasm, fistula, etc. Surgical trauma can cause narrowing of the bile ducts or sphincter of Oddi; the former condition can also result from anatomic abnormality or from post-surgical edemas or fibroses.

### OTHER DISORDERS

Biliary cirrhosis is a serious complication of stones arising from negligence on the part of the patient or practitioner, or a missed diagnosis. It is a form of cirrhosis marked by prolonged jaundice due to chronic retention of bile and inflammation of the bile ducts. Hepatic fibrosis is reversible at the beginning but becomes progressively irreversible. Other symptoms are intense itching, jaundice, and portal hypertension.

Acute pancreatitis will be described in Chapter 7. Gallstones are a primary cause; stones with a diameter of 2mm or less are

able to cross the sphincter of Oddi.

Biliary dyskinesia refers to defects in the control of smooth muscle activity of the gallbladder or bile ducts. Normally, the arrival of the bolus in the duodenum triggers increased secretion of CCK, which causes the gallbladder to contract and relaxes the sphincter of Oddi. There are three major types of biliary dyskinesia, all fairly common: evacuation problems (dyskinesia), tone problems (dystonia), and problems of coordination between the gallbladder and sphincter of Oddi (dyssynergia). Nausea, headache, vertigo, diarrhea, and constipation are the principal symptoms. There seems to be a clear psychological component to these problems since they are more common in anxious people. Dietary aggravating factors include alcohol, chocolate, cream, fatty foods, and various medicines. My observations indicate that biliary dyskinesia is also associated with hormonal factors, e.g., high estrogen level.

Cancer of the gallbladder is an insidious cancer found mostly in women over 70 years old. Symptoms include constant pain and a palpable mass in the right upper quadrant, general fatigue, weight loss, and jaundice. This is a relatively rare form of cancer and is usually inoperable by the time it is diagnosed.

Cancer of the bile ducts affects mostly the common bile duct and is slightly more prevalent in men 40-60 years old. Symptoms include progressive jaundice, absence of pain, itching, weight loss, and absence of bile in the stools.

Rarely, biliary obstructions result from parasitic infestations such as ascariasis and schistosomiasis, or from hydatic cysts.

## LESS-COMMON SYMPTOMS

Serious biliary disorders do not require great skill or subtlety to diagnose, as they tend to make themselves obvious. However, some malfunctions are less serious, while still having the potential to detract from "quality of life." I would like you to be aware of several less-common symptoms which are sometimes of biliary origin. This list is based on my experience with thousands of patients:

- left-sided neck pain focused on the muscles which connect the transverse processes of C4-C6 (this may also reflect stomach problems because the stomach and gallbladder share common innervation)
- hypersensitivity of the left scalp and left sinus; the scalp is sensitive when the patient combs his hair
- painful tension of the left eye, frontal/ nasal articulation, and/or left nostril
- difficulty with deep respiration (I suspect that irritation with inhalation occurs because the gallbladder is compressed against adjacent structures, and its sensitive peritoneal attachments are strained. On the other hand, if deep exhalation causes pain, I think more of stretching which irritates the common bile duct and extrahepatic bile ducts.)
- the prone position is uncomfortable, and sleep is episodically disturbed (by contrast, a patient with hepatic problems has deep sleep of a poor quality, is tired in the morning, and takes a long time to wake up)
- general and mental fatigue are limited to the time of the attack (with liver problems, they are severe and persistent)
- hyperthermia sometimes accompanies attacks, typically between 2 A.M. and 4 A.M., whereas the patient usually feels cold upon awakening
- the patient suffers from severe nonmigraine headaches, beginning on the left side and becoming generalized later during the attack

- vertigo (perhaps associated with dysfunction of the phrenic nerve or vertebral and basilar arteries)
- photosensitivity
- · hypersensitive sense of smell
- hypersensitivity to sulfites found in beer, cider, apple puree, chips, etc.
- the patient craves acidic foods and seasons what he eats (e.g., with vinegar, pepper, or mustard).

# Diagnosis

General listening of the gallbladder is difficult to differentiate from that of the liver. The patient forward bends, along with a very slight left rotation and right sidebending. With a hepatic problem, you may notice that the patient carries out the right sidebending first and the forward bending slightly afterward. However, with a long-standing gallbladder disorder the liver itself is usually affected and the separation of the two organs becomes meaningless. For relief, the patient holds the right shoulder slightly downward and forward.

It is always interesting to observe how individuals move and hold themselves; this will usually give you the diagnosis. For example, when traveling, people who are prone to motion sickness assume this forward bending position to prevent too strong a tension on the soft tissues around the gallbladder.

### **PALPATION**

With the patient in the supine position, palpation of the gallbladder is difficult; the seated position is preferable. The bottom of the gallbladder is more anterior and therefore more palpable. It is also easier to explore in the case of a pathology, as seen with Courvoisier's law. To carry out palpation of

the gallbladder, have the patient seated and leaning forward, and apply right subcostal pressure with your right hand. Initially, place the hand at four fingers' width below the costal margin and move it posterosuperiorly and to the left; the precise direction will depend on the axis of the gallbladder. To avoid muscle guarding from the rectus abdominis muscle, palpate using the ulnar edge of the fingers of your right hand on the right lateral edge of this muscle. Place your fingers under the liver and behind the costal projection of the gallbladder.

Normally, the inferior edge of the liver is smooth and painless, whereas the gall-bladder is sensitive or hypersensitive, even in people who have never had biliary problems. This demonstrates the dense innervation which characterizes the gallbladder and its peritoneal attachment. In the beginning, pay attention to this sensitivity because it is otherwise very difficult to distinguish the gallbladder from the liver.

Compress the gallbladder against the inferior surface of the liver. Severe pain, often accompanied by apnea, may signify cholecystitis. Sensitivity without intense pain is more likely to indicate a visceral spasm. It is also possible to feel fibrosis of the gallbladder walls during compression. If the sensitivity felt during compression is increased on recoil, irritation or restriction of the gallbladder walls and peritoneal attachments is indicated. Osteopathic manipulation is often effective with these conditions.

## LOCAL DIFFERENTIAL DIAGNOSIS

For local differential diagnosis, place your right hand on the patient's abdomen, middle finger along the midline and palm on the umbilicus (*Illustration 6-5*). For dysfunctions of the **gallbladder** (arrow 1), the fingers move toward the surface projection of this organ, where the costal margin intersects the right

ILLUSTRATION 6-5
Local Differential Diagnosis:
Gallbladder

Gallbladder
 Right kidney
 Pancreatic axis

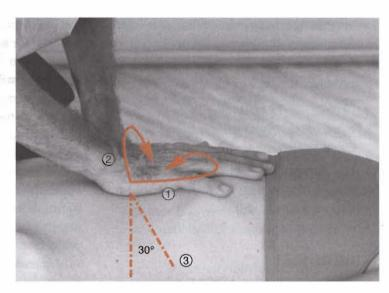

midclavicular-umbilical line. The hand then pronates and the palm also tends to get closer to the surface projections of the gallbladder. For the sphincter of Oddi, the hands do not initially move upward, but directly into pronation. The thenar eminence moves onto the sphincter of Oddi, approximately 3cm above the umbilicus on the midclavicular-umbilical line. For the right kidney (arrow 2), the difference is minimal; rely on the palm of the hand, which moves to the right and remains flat. The hand stabilizes itself in a position 2-3cm to the right of the umbilicus, without moving toward the right costal margin. The palm then pushes deeper towards the breast.

For the **pylorus**, the hand stays on the midline and moves 7-8cm above the umbilicus. The palm then moves to the right or left depending on the position of the pylorus. For the **liver**, the hand moves as for the gallbladder, but without pronating; the palm settles flat onto the right costal margin. For the **pancreas** (arrow 3), the hand's axis moves toward the left costal margin, creating a 30° angle with a transverse plane through the umbilicus. The thenar eminence is found on the sphincter of Oddi at the end of the movement.

## **INHIBITION**

Inhibition techniques are useful in eliminating the possibility of an antropyloric ulcer or hepatic problem. However, they require much practice.

Suppose that your hand moves toward the surface projection of the gallbladder and that you wish to eliminate the possibility of antropyloric involvement. Create an inhibition point on the midline close to the xiphoid process. If your hand is still attracted toward the gallbladder point, the problem lies with this organ.

Liver involvement is usually a sign of a more serious pathology, and this possibility must also be tested. With the other hand placed flat facing the liver, inhibit hepatic motility. If the first hand is still attracted to the gallbladder point, the gallbladder itself is probably the source of the problem. If the hand no longer moves toward the right costal margin, you should suspect participation of the liver.

## **OTHER TESTS**

Instead of compressing the gallbladder on the inferior side of the liver as described above, try stretching the tissues by putting your hands on the common bile duct (or the transverse colon which overlies it) and pushing downward. If the patient feels better, you should suspect inflammation or irritation of the gallbladder.

With gallbladder injury, lateral compression of R9-R10 on the right disturbs inhalation. This painful disturbance may be centered on the anterior surface projection of the gallbladder. Murphy's test consists of exerting pressure on the gallbladder point in order to limit or stop respiration, as a test of significant gallbladder irritation. However, it is difficult to differentiate between the liver and gallbladder using this technique.

The **common bile duct** is deeply placed (15cm below the surface) behind the duodenum; I palpate it via the duodenum. It is usually not possible to differentiate it from surrounding structures. Inflammation of the common bile duct renders it sensitive to stretching, and it can therefore be tested indirectly by lifting the liver. At the end of the movement, bring the patient's thorax into backward bending to increase stretching. If bile duct inflammation is present, the patient will feel discomfort or pain between the liver and umbilicus, slightly to the right of the midline. Unfortunately, such discomfort can also result from problems of the duodenum, pylorus, or right kidney. Manipulation of the common bile duct should always be associated with that of the gallbladder, as discussed later in this chapter.

The surface projection of the **sphincter of Oddi** is found on the midclavicular-umbilical line, two fingers' width above the umbilicus. For a mobility test, place the most sensitive part of your hand (usually either the thenar or hypothenar eminence) on this point and exert pressure with a slight clockwise rotation. Sensitivity toward the end of this movement indicates a problem of the sphincter of Oddi or duodenal papilla. If the

sensitivity occurs sooner, it is more likely to signify a problem of the greater omentum, small intestine, or descending duodenum. Pain on recoil following the compression suggests irritation of the local tissues. For a motility test, press the most sensitive part of your hand slightly into the point, followed by several rotations to move it in as deeply as possible. Relax the pressure a little. Normal listening to the sphincter of Oddi takes the hand into clockwise and counterclockwise rotation, with a fairly slow rhythm. If there is a problem, the palm remains flat and deep, without rotating. Local listening of a sphincter-like area that is closed or has improper motion will reveal a counterclockwise motion, in contrast to the clockwise motion present when the sphincters are open.

# ASSOCIATED SKELETAL RESTRICTIONS

With disorders of the gallbladder and bile ducts, the cervical vertebrae are often restricted on the left at the level of C4-C6. I believe that these restrictions result from impaired function of the phrenic and vagus nerves. Testing of the cervical spine can help you localize biliary problems. Limited movement, with restriction of mobility more on the left side, suggests a gallbladder dysfunction. Right-sided cervical restriction is associated more with hepatic problems. Right-sided costovertebral restrictions, especially of T7-T9, are almost automatic with biliary problems. Never adjust these before you have treated the gallbladder.

The Adson-Wright test will not be positive in minor dysfunctions of the gallbladder. Positive results will be obtained with major disturbances of biliary transit which disrupt intrahepatic circulation. This test is positive with hepatic disorders because of the associated imbalance of membranous tension

and blood circulation. Left and right systolic pressures, however, remain in equilibrium.

# **Treatment**

Appropriate manipulative techniques for the gallbladder and bile ducts were discussed previously (Visceral Manipulation, pp. 75-78), but have since been refined and improved. Manipulation is effective for treatment of biliary stasis, gallbladder spasm, fibrosis, and even scarring and inflammation. The gallbladder is usually treated in four stages:

- · restrictions are released
- the gallbladder is emptied (evacuated)
- · the common bile duct is stretched
- induction (local or general) is performed.

## **RELEASE OF RESTRICTIONS**

To release restrictions of the gallbladder, place the patient in the seated position and approach from a right subcostal position. In the case of muscular guarding, approach from the right lateral edge of the rectus abdominis muscle. Always be aware of the physiological axis of the gallbladder. Move the fingers from back to front and right to left in order to reach the anteroinferior edge of the liver. The sensitivity which is immediately triggered indicates the position of the gallbladder. Sometimes you set off the retroscapular gallbladder trigger point by being on the gallbladder. Push the fingers against the inferior side of the liver as far back as possible to get on the apex, or go underneath the gallbladder and hold it against the inferior surface of the liver. Find areas of tenderness and release them by alternately pressing slightly and relaxing them by gentle fingertip massage until the pain is relieved. After these areas have been released, i.e., ceased to be painful, make circular motions with your fingers over the area of the gall-bladder. In this manner you will methodically feel the entire surface of the gallbladder and will not miss any points.

## **EVACUATION OF GALLBLADDER**

In this stage, keep the patient in the same position and put your fingers on the apex of the gallbladder. Push rhythmically along the axis of the gallbladder to help the bile flow from apex to neck, i.e., first superomedially and then inferomedially (*Illustration 6-6*). With each stroke, go just far enough to engage resistance; you will be able to go a bit farther the next time. Repeat this manipulation until it goes smoothly, usually four or five times, but never more than ten times. In thin patients you can sometimes clearly feel the neck.

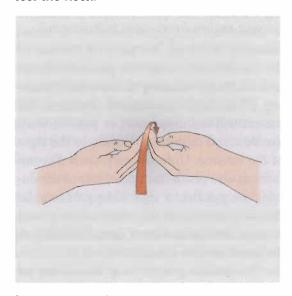

ILLUSTRATION 6-6
Cholecystic Evacuation (Gallbladder Stage)

# STRETCHING OF COMMON BILE DUCT

This stage begins at the moment when the fingers move downward in the direction of

the sphincter of Oddi (Illustration 6-7). For our purposes, one could think of the common bile duct as beginning with the cystic duct. Do not relax manual pressure during this stage. To avoid triggering or increasing spasm of the gallbladder or common bile duct, your manipulation should not cause pain. When your fingers can no longer move downward, keep them in place and bring the patient into backward bending to increase the longitudinal tension of the common bile duct.

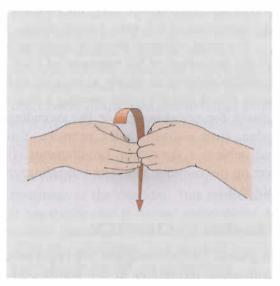

ILLUSTRATION 6-7
Cholecystic Evacuation (Common Bile Duct Stage)

Another very useful technique is performed with the patient in the seated position with the hands clasped behind the neck. Find the sphincter of Oddi, fix it with posteriorly and inferiorly directed pressure, and stretch the common bile duct by using the elbows to backward bend and rotate the patient to the right, and slightly sidebend him to the left. Repeat rhythmically until you can feel the stretching throughout the common bile duct. A variation of this technique is to grasp the gallbladder with one hand, utilizing the subcostal approach, and push the sphincter of Oddi posteriorly, inferiorly, and laterally to achieve the same effect.

## **GENERAL INDUCTION**

Motility of the gallbladder is a see-saw motion where the gallbladder tips posteromedially (toward the midline) during expir and anterolaterally during inspir. To listen to the motility and to perform induction, place the heel of the hand on the costal margin at the level of T9. When inducing the gallbladder at the end of treatment, it is a good idea to induce the liver simultaneously, thus ensuring that they work well together.

General induction around the gallbladder is performed with the patient in the seated position. Place your fingers on the peritonized portion of the gallbladder, i.e., the middle part of the body. Usually there will be painful areas of fibrosis here. Let the body go into general induction around your hands. Initially, the patient will carry out large motions centering around the gallbladder. As your fingers carry out a local induction on the gallbladder, its spasms and the spasms of the sphincter start to decrease. This induction will also free the fibrosed tissues around the structure. Gradually, as spasms of the gallbladder cease and the tissues become less fibrosed and sensitive, the large motions will diminish and stop.

Use this technique even if direct mobilization seems efficient to you; it mobilizes the liver and the gallbladder on all the neighboring structures and allows you to find restrictions you may not have suspected. This situation is common in cases of cholecystitis.

General induction is very useful in treating the fibrosis that usually occurs with chronic gallbladder problems. As the walls thicken, they lose their normal physiological role. Thus, the gallbladder is forced to increase its contractile pressure in order to discharge the bile. This may induce significant spasms which themselves become a problem. In 1981 my colleague Pierre Mercier and I treated a patient with cholestero-

sis (strawberry gallbladder with cholecystitis where the lesion consists of lipoid cells in the wall) using general induction. The thickness of the gallbladder wall was measured (with ultrasound) at the beginning of the session by Dr. Serge Cohen, and remeasured a week later. We were able to document a 50% decrease in the thickness of the wall.

# **DIRECT TECHNIQUE**

A transverse manipulation of the common bile duct can be performed with the patient in the left lateral decubitus position with the right leg bent. This is similar to the technique described for the descending duodenum. This portion of the duodenum should first be stretched to reach the common bile duct, to which it is closely linked.

Place the fingers slightly to the left of the linea alba and push them to the right and inward in the direction of the duodenum (Illustration 6-8). Next, relax the pressure slightly and move the duodenum (1) transversely, (2) longitudinally toward the costal margin, and (3) longitudinally toward the umbilicus and sphincter of Oddi. These three stages result in mobilization of the length of the common bile duct.

## **RECOIL**

These techniques should be applied with the patient in the seated position, because by lifting the liver you stretch the common bile duct and lengthen its longitudinal axis from the liver. You can perform recoil during common bile duct stretching by pushing your fingers toward the umbilicus and quickly letting them go. The effect is concentrated on the sphincter of Oddi. You can also, during bile duct transverse manipulation as described above, "play" the descending duodenum as if it were a guitar string.

The most effective recoil is performed on the projection of the sphincter of Oddi. Push the pisiform as deeply as possible and make it slide laterally while pressing it down toward the costal margin or the ascending colon, then suddenly relax pressure. You will achieve a significant, simultaneous effect on the common bile duct and sphincter of Oddi.

## TREATMENT STRATEGY

In general, I recommend that you begin with gallbladder techniques in the seated position, then proceed to the common bile duct and, lastly, the sphincter of Oddi. I have ex-

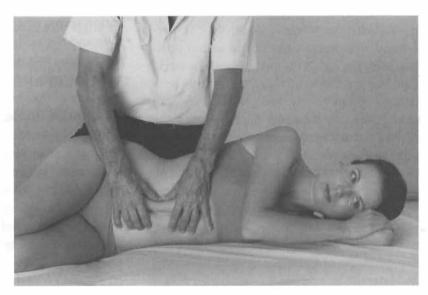

Transverse Manipulation of the Common Bile Duct (Lateral Decubitus Position)

perimented by starting with the sphincter of Oddi instead, but for me beginning with the gallbladder has given better results overall. However, if your experience proves otherwise, do not hesitate to change my plan.

Stimulating the pylorus, duodenojejunal flexure, and ileocecal junction increases the effectiveness of biliary manipulation. Treatment of articular restrictions should take place only after you have systematically released those of the biliary system.

Finish the session with induction and cranial techniques. Gallbladder motility is greatly influenced by restrictions of the surrounding tissues, common bile duct, and sphincter of Oddi; these areas must therefore be treated before induction of the gallbladder. Cranial restrictions due to biliary problems are located on the left frontal/temporal region, whereas restrictions due to hepatic problems are located on the right. Induction of the gallbladder should precede any treatment of the cranium. This relationship is apparently due to fascial connections, to reflexes mediated by the brain centers that affect the gallbladder, and to other mechanisms which are not yet understood.

The status of all connective tissues in and around the gallbladder and bile ducts affects the tone of these biliary organs. Induction has the greatest effect on tone, notably on the spasticity of contractile fibers. A gallbladder spasm can be quickly relaxed by use of this technique. I suspect that the positive effect of articular manipulation on spasms and tone of the biliary system is mediated by the vagus nerve and celiac plexus. The reciprocal and complementary functions of the sympathetic and parasympathetic autonomic systems must be considered in this context. The interactions of these two systems are complex and often subtle; they do not always function in a simple antagonistic fashion.

The digestive system reacts to different stimuli, some mechanical (i.e., food ingestion

and movement) and some involving nervous reflexes originating from reflexogenic zones (see Chapter 1). In order to increase coordination between the gallbladder and sphincter of Oddi, it is necessary to manipulate not only these two organs, but also the pylorus, duodenojejunal flexure, and ileocecal junction. These areas are interdependent; if manipulation of one does not give the desired result, try the others.

Bile salts are strong choleretics (substances which stimulate excretion of bile by the liver). Thus, freeing of the gallbladder will increase hepatic secretion. Stimulation of sensory vagal nerves will also have this effect. These afferent nerves have their origins in the gallbladder and bile ducts, and can be stimulated by tension in the walls of these organs.

# Hormonal factors

I and other clinical practitioners have noted that gallbladder symptoms in women are correlated with periods of ovarian activity. Most symptoms appear in the premenstrual period, and research has shown that more stones are formed during the luteal phase. The stage of the menstrual cycle the patient is in also determines which types of manipulation are appropriate.

During ovulation, female patients often report sensitive or painful breasts, and one frequently finds middle thoracic costovertebral restrictions corresponding to mammary hyperactivity. Manipulation of the midthoracic region at this time only serves to irritate the local tissues, thereby increasing breast tenderness and spasms of the paravertebral and intercostal muscles. You could also destabilize a natural compensation that is working well for the patient. In this situation, test the costochondral articulations. If several of these are restricted and painful, avoid manipulation and have the patient return during another part of her cycle. The

same is true of thoracic, lumbar, and sacroiliac restrictions, i.e., if you discover such restrictions during the period of ovulation, do not treat them immediately. If you do, you run the risk of irritating an area of restriction that will probably resolve of its own accord within a few days.

For the same reason, avoid manipulating the lower lumbar and sacroiliac joints just prior to the period of menstruation. At this time, the pelvic region is congested, the uterus pulls on the sacral attachments, and all ligamentary attachments are taut and sensitive. Manipulation of, e.g., the sacroiliacs, runs the risk of provoking sciatica. It is quite normal to have premenstrual restrictions in these areas. In general, when you find that all the ligamentary attachments in a particular area are sensitive, consider a hormonal or reflexogenic cause.

With men, hormonal variations (e.g., in testosterone level) are less obvious but do exist. Physical changes are less visible from the outside and are more easily overlooked. Men do have well-documented variations in sexual activity, often associated with hormonal variations.

Hormonal influence on gallbladder and bile duct function could explain disorders which the patient has observed to occur in a cyclical (e.g., monthly, equinoctial, annual) fashion. The patient may come for treatment of some secondary symptom (e.g., frequent neck and thoracic pain) and be surprised when visceral manipulation eliminates the problem. As mentioned in Chapter 4, I believe that the endocrine system also has a significant role in disorders of the stomach.

# **Emotional Relationships**

# Everyday problems

The gallbladder does not have the same emotional significance as the liver, but it is

one of the first organs to react when something is not quite right, e.g., when you lose your car keys. This is not a world-shaking event, but it can nevertheless cause you to lose your temper. The gallbladder reacts to everyday stresses.

# Everyday worries

These are, e.g., worries about traveling long distances: Do I have all the necessary documents? Will I be there on time? Will the trip work out as planned? The gallbladder is the organ that deals with traveling and all the worries and stresses involved.

## Practical issues

The gallbladder reacts to very practical stresses and concrete conflicts. Genetics or the proper development of a person's psyche does not play a role with this organ.

# Recommendations

### CONTRAINDICATIONS

Gallstones are not a contraindication for osteopathy. Manipulation could conceivably cause a stone to move into the duodenal papilla, interfering with pancreatic duct function and presenting the risk of pancreatitis. However, this has never been reported, even with the thousands of gallbladder manipulations performed in France by me and others. In general, large stones do not migrate and small stones pass into the duodenum without stopping at the sphincter of Oddi.

In some cases, manipulation has been followed by serious but temporary problems such as nausea, uncontrollable vomiting, mild fever of short duration, pain around the celiac plexus, faintness, etc. In general, however, the positive results I obtained were proportional to the intensity of these temporary problems. For example, a patient in

her forties once consulted me for a problem of arterial hypertension (190/110mm Hg). After manipulation of the gallbladder, common bile duct, and sphincter of Oddi, her body became covered with petechiae (small purplish hemorrhagic spots). For one week, she experienced a rise in temperature and very pronounced fatigue. Then her blood pressure stabilized at 120/70mm Hg, and has remained there for six years. How can one explain such reactions? The liver plays an essential role in the coagulation system through its production of heparin, prothrombin, fibrinogen, etc., but I cannot otherwise find a correlation between the treatment and the observed symptoms in this case.

If manipulation of the gallbladder or bile ducts produces major side effects or unexpected symptoms, do not take risks. Send the patient to a specialist, or prescribe appropriate diagnostic testing. Always pay attention to general signs such as weight loss and fatigue. With development of fever, temporarily stop treatment and attempt to determine the cause of the fever. It may in-

dicate an infection, which should not be allowed to spread in the body.

#### **ADVICE TO THE PATIENT**

Warn your patient about possible strong reactions to treatment. These include vomiting, nausea, hypotension, and sometimes symptoms resembling those of depression. Fortunately, these reactions typically disappear within a few days.

Diet is important, but digestive reactions to foods depend on hormonal processes, emotional state, and extrinsic factors such as climate, country, season, etc. This helps explain the sometimes unpredictable effects of diet upon biliary function.

I must emphasize again the interdependence of the gallbladder and stomach. You may successfully treat a gallbladder disorder only to observe the subsequent appearance of stomach pain. I believe that this phenomenon is due to their common parasympathetic innervation and reciprocal system of compensation and adaptation.



# CHAPTER 7

# The Pancreas and the Spleen

## CHAPTER CONTENTS

```
Pancreas ... 130
     Physiology and Anatomy --- 130
          Attachments ... 130
          Secretory canals ... 130
     Pathology · · · 132
          Acute pancreatitis ... 132
         Chronic pancreatitis ... 133
          Cancer · · · 133
          Functional disorders ... 134
     Osteopathic Diagnosis · · · 134
          Listening · · · 134
         Differential diagnosis ... 134
          Inhibition ... 136
          Associated skeletal restrictions ... 136
     Treatment ... 137
          Local ... 137
          Induction ... 138
         Treatment strategy ... 139
     Recommendations ... 139
```

# CHAPTER 7 / CONTENTS

Spleen ··· 139
Physiology and Anatomy · · · 139
Anatomic relationships ··· 140
Functions · · · 141
Pathology · · · 141
Splenomegaly · · · 142
Examination ··· 142
Percussion · · · 142
Palpation · · · 143
Treatment ··· 143
Viscoelastic treatment of spleen · · · 143
Emotional Relationships of the Pancreas and Spleen · · · 146
Unbearable situations · · · 146
Feelings of mortality ••• 146
Lack of desire to live · · · 146
Prenatal energy · · · 146

# 7 / The Pancreas and the Spleen

IN Visceral Manipulation, we did not describe any techniques for manipulating the pancreas and spleen because those in use at the time had not yet demonstrated their effectiveness. It has taken me more than twenty-five years to better understand the pancreas and the spleen. The spleen is still a bit of a mystery, but I have been able to improve my manipulation techniques to the benefit of my patients, albeit without formal proof of their efficiency.

It is easier to picture the effects of a manipulation of the pancreas because it has secretory canals, the main and accessory pancreatic ducts. Whenever you are working with an organ that has secretory canals, you are aiming at increasing the flow of secretions in this organ. Do you really affect the quality of the secretions? I am convinced of it, but am not able to prove it yet.

I have never been able to conclusively demonstrate effects of osteopathic manipulation on spleen function. This organ has no secretory canals and its physiology is far from being fully understood. The spleen has been used to strengthen the body's immune system, and it is true that some of my

younger patients have had fewer sore throats or inflammation of the bronchioles after osteopathic treatment. How can this be explained? The liver can easily be palpated and mobilized, but the spleen is very difficult to differentiate from its neighboring structures during palpation.

However, one cannot waffle and qualify one's statements endlessly. Actually, the workings of many manipulative techniques are purely a matter of speculation. For example, there is no question that manipulating a vertebra can relieve back pain, but the mechanism of the action remains hypothetical. In conclusion, I will not state that it is impossible to manipulate the spleen, but do ask that you be appropriately modest in your claims and explanations regarding such treatment.

In this chapter, in addition to presenting what little information I have about the spleen, I will describe several diseases of the pancreas and some manipulative techniques which I have developed. The intricate relationship of the pancreas with the hepatobiliary system renders differential diagnosis very subtle, and often impossible.

# **Pancreas**

## PHYSIOLOGY AND ANATOMY

This gland has a close relationship with the duodenum, and their manipulation is typically interrelated. The pancreas is larger in men, with an average weight of 70g and length of 18cm. It is divided into two portions by the transverse mesocolon, the supramesocolic part being the most important. The head and body are essentially fixed. Because the tail is less fixed and is deeply placed, it is difficult to palpate and impossible to differentiate from nearby organs. Attached to the posterior abdominal wall next to the lumbar vertebrae, the body and tail respond to pressure on L1 and L2 at the midline.

For osteopathic purposes, I separate the pancreas into two parts:

- the head and part of the body next to it is the exocrine aspect of the pancreas
- the rest of the body and the tail is the endocrine aspect of the pancreas.

The exocrine aspect of the pancreas is functionally similar to the liver. It reacts well to stimulation of the duodenum and the sphincter of Oddi. The endocrine aspect corresponds to its hormonal activity of regulating glycemia through its release of insulin and glucagons into the bloodstream.

**Note:** The pancreas is a very fragile gland, which does not repair itself after mechanical trauma. Do not use direct techniques on this organ since that may result in pancreatitis. I would even say that *this is probably the only organ which is dangerous to manipulate directly.* 

Innervation of the pancreas comes from the vagus nerve and celiac ganglion. The early pain of a cancer of the pancreatic head is due to malignant infiltration of tissues around the nerves, as well as increased pressures within the secretory ducts.

#### Attachments

Because the pancreas was not described in *Visceral Manipulation*, I will briefly mention some of its attachments and urge you to obtain additional information from your anatomy books. This organ is supported by the duodenum and parietal peritoneum, which press it against the posterior abdominal wall *(Illustration 7-1)*. The body is suspended from the duodenojejunal flexure, and the tail is connected loosely to the spleen by a portion of the omentum. There is a 3cm groove on the posterior side of the pancreatic head which follows the common bile duct; this anatomic relationship is of therapeutic interest.

The head rests upon the bodies of L2 and (partially) L3, which are covered by the right crus of the diaphragm. Between these vertebrae and the pancreas is found adipose tissue enclosing the aorta, inferior vena cava, and right renal vein. In cases of pancreatic tumors, these vessels are compressed, causing edema of the lower limbs. The posterior side of the pancreas, in some individuals, appears to be retroperitoneal, while the anterior side is always peritoneal. In any case, the pancreas is functionally dependent on the peritoneum.

## Secretory canals

The pancreatic duct is located superior to the common bile duct, and the two usually unite before entering the descending duodenum. The two ducts unite at the level of the major duodenal papilla, where they enter the descending duodenum at its posteromedial portion. Sometimes this common duct enlarges to form the ampulla of Vater before entering the duodenum. The smaller accessory duct (duct of Santorini) begins at the level of the neck of the pancreas and enters the duodenum via the minor duodenal papilla, 2-3cm above the major duodenal papilla (Illustration 7-2).

### **PANCREAS**

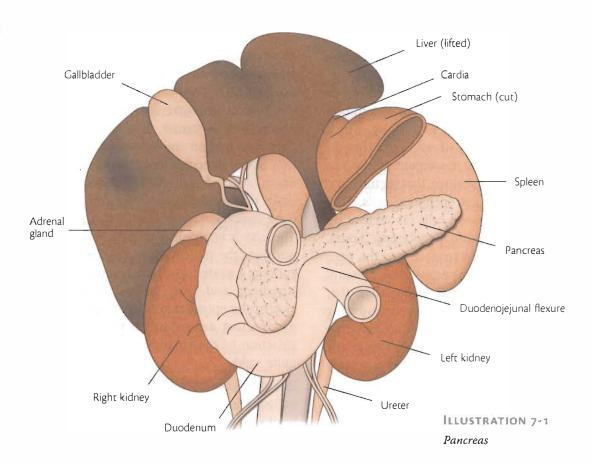

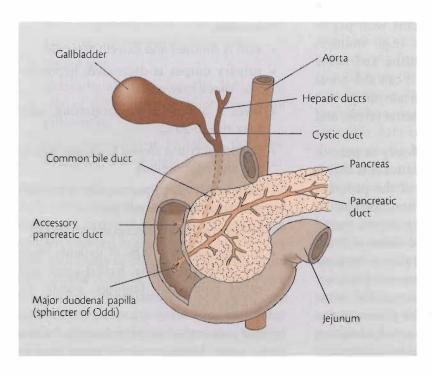

**ILLUSTRATION 7-2**Secretory Canals of the Pancreas (after Testut)

The pancreas can secrete around one liter of digestive juices per day. In fasting periods, there is very little pancreatic secretion. In 70% of people, the common bile duct and pancreatic duct share a common canal (see above), about 5mm long, which presents the possibility of reflux in either direction. An abnormal movement of bile into the pancreas can produce destruction and lipidic necrosis of parenchymal cells. Dissolution of the necrotic cells (as verified on autopsy) occurs within twenty-four hours. In general, such biliary reflux into the pancreas does not occur because the pressure of the pancreatic duct is higher than that of the bile ducts. Exceptions occur during physiological dysfunctions of the cystic or common bile duct, or when pressure inside the ducts is raised by pathological processes such as cholecystitis or stones.

## **PATHOLOGY**

# Acute pancreatitis

This is a condition that usually accompanies other pathologies, by far the most common of which are alcoholism and gallstones. It may also be found in patients with peptic ulcers, infectious diseases (e.g., mumps, hepatitis), hyperparathyroidism, and some connective tissue disorders. It can also occur secondary to trauma or certain drugs (including birth control pills, tetracycline, and commonly-used diuretics).

The most widely-held theory at present for the pathogenesis of this disease is that it results from autodigestion of the pancreas by activation of proteolytic and lipolytic digestive enzymes inside the pancreas rather than the small intestine. Bile reflux into the pancreatic ducts (see above) may be responsible. In the absence of gallstones, I suspect that bile reflux may occur secondary to inflammation or fibrosis of the duodenal papillae. Pancreatitis, which is equally frequent in men and women, is usually self-limiting

and subsides within one week of onset. In extreme cases, e.g., pancreatitis with interstitial edema, necrosis, or hemorrhage, it can be fatal.

Pain is characteristically intense and penetrating in nature. The location of the pain depends on the retroperitoneal position of the pancreas and the portion of the organ affected: tail (left hypochondrium), body (epigastrium), or head (epigastrium, right hypochondrium, and T10-L2 region). The pain is often more intense in the supine position, the patient obtaining relief by assuming a seated position leaning forward, legs bent, and arms crossed and pressing against the epigastrium. Pain is more or less excruciating depending on the level of destruction of the gland; in many cases, it is quite mild.

Other symptoms include:

- constant intense pain radiating to the back, chest, and pelvis
- nausea, vomiting, problems of intestinal transit, fatty stools with undigested fibers
- the patient feels exhausted, agitated, and worried
- skin is mottled and extremities cold
- urinary output is decreased; hypovolemic shock may ensue
- fever is absent in the beginning, later may rise to 39°C
- the epigastrium shows muscular guarding and contractions
- pain is felt on palpation, but is less severe than spontaneous pain
- · bowel sounds are decreased or absent
- in approximately 20% of patients there are pleural effusions, basilar rales, and other pulmonary findings, usually on the left side.

Intense pain in the locations described above is the most common sign of acute pancre-

atitis. Other disorders presenting the same symptom include biliary colic, myocardial infarction, gastroduodenal ulcer, mesenteric infarction, and aortic dissection. Differential diagnosis is most difficult in the case of perforation of a hollow viscera, with the contents released into the peritoneal cavity.

## Chronic pancreatitis

The early course of this disorder is often asymptomatic. It may follow slight bouts of abdominal pain or, occasionally, acute pancreatitis. In about half of the cases there is calcification along the secretory canals or (particularly in patients with a history of alcoholism) in the parenchyma of the pancreas. The acini are replaced by fibrous tissue, with metaplasia and dilatation of the secretory canals. There is an inflammatory focus with necrotic edema and deposits of calcium salts. The islets of Langerhans are preserved. Chronic pancreatitis is found with alcoholism, hyperparathyroidism, hyperlipemia, gastric surgery or, more rarely, cystic fibrosis, trauma, or peptic ulcer.

Symptoms include:

- poor digestion, with undigested fatty material and protein in the stools
- weight loss
- spontaneous pains (on the left in the case of alcoholic patients or those with gallstones)
- mild, intermittent jaundice, diabetes, dyspepsia, and chronic low-grade fever.

Pain presentation is unpredictable. It may be most intense in either the right or left upper quadrants, across the entire upper abdomen, or even referred to the anterior chest. I have seen four cases of chronic pancreatitis in its early stages. One of them came to see me for sudden, unexplainable back pain, and another one for acute lower back pain (that started after working in his garage). Neither of these patients had many additional symp-

toms, apart from tachycardia and a suspicious shortness of breath.

#### Cancer

Pancreatic cancer, the fourth most common cause of cancer death in the United States, has a frequency 50% higher in men than in women. After 40 years of age, diabetics and smokers have the highest risk. The peak incidence is among those over 60 years of age.

Presentation includes epigastric pain plus sharp pain of the supra-umbilical area. with transverse and posterior radiation that is worse in the supine position. The patient feels slight relief when standing or seated with the knees between the arms. Classic symptoms are anorexia, significant weight loss, and persistent jaundice (particularly with cancer of the pancreatic head). Other common signs are intense itching, dark urine, clay-colored stools, disruption of intestinal transit (diarrhea or constipation), and depression with premonition of an important disease before the actual symptoms appear. Sometimes the gallbladder is hypertrophied to the point of being palpable, a result of its attempt to protect the hepatic parenchyma from reflux. Courvoisier's law (see Chapter 6) states that feeling a dilated, non-tender gallbladder in a jaundiced subject can be a sign of obstruction of the common bile duct resulting from carcinoma of the pancreatic head. Death usually follows within six months of this diagnosis. Later symptoms include metastases to the liver, enlargement of the left supraclavicular lymph nodes, splenomegaly, and abundant putty-colored stools which smell badly and are pasty, as they contain little or no bile.

Insidious onset with absence of acute attacks, biliary colics, fever and chills are characteristic of pancreatic cancer. An enlarged gallbladder accompanied by a moderately enlarged, firm, regular liver without other

liver signs (spider angioma, abdominal, collateral venous circulation, and splenomegaly) are classic symptoms.

## Functional disorders

So far in this section, I have described symptoms of serious or fatal illnesses of the pancreas. There are also symptoms of less serious functional problems, many resembling those of the liver:

- hypersensitivity to smells, especially heavy perfumes
- postprandial discomfort with epigastric distress, slight nausea or sweating, and impression of warmth
- postprandial fatigue (especially from high-sugar foods), diminishing with time
- left scapular irritation following a very large meal
- superficial breathing at the end of a meal and during the early stages of digestion
- · upper abdominal discomfort
- slight forward-leaning position
- attraction to spicy and sour foodstuffs, taken in small quantities
- · discolored stools.
- large breakfasts followed by hunger approximately an hour later. This is probably due to the fact that breakfast usually contains a lot of sugary food resulting in more work for the pancreas.

In conclusion, signs of pancreatic disorders are observed mostly after meals. Such disorders tend to tire the patient and produce a musculocutaneous reflex projection mostly toward the left scapula. A "red flag" (for cancer) is weight loss combined with an easily-palpable hypertrophied gallbladder, discolored stools, dark urine, enlarged supraclavicular nodes, and slight jaundice. If a patient has several of these signs, refer him to an oncologist.

## **OSTEOPATHIC DIAGNOSIS**

## Listening

On general listening, the patient puts himself into forward bending (chin on sternum), and then into left sidebending and right rotation. I was once able to experiment with this form of listening on several pancreatic cancer patients and insulin-dependent diabetics who had agreed to change the time of their insulin injection by several hours. Surprisingly, as soon as the latter patients took their insulin, listening no longer brought them into a position of forward bending. I was able to refine the listening technique on pancreatic cancer patients. In conventional medicine, the pancreatic cancer patient is described as being bent forward with the head between the knees in order to relax tensions around the pancreas. General listening often brings the patient very close to this position of relief.

# Differential diagnosis

Place the hypothenar eminence on the sphincter of Oddi, whose projection is found on the midclavicular-umbilical line two or three fingers' width above the umbilicus. The median axis of the hand, represented by the middle finger, is found on a line making a 30° angle with the transverse plane (Illlustration 7-3). In order to reach the body of the pancreas, the hand first moves posteriorly past the sphincter of Oddi and then toward the anterior left costal margin, along the longitudinal axis of the pancreas. With practice, you will feel a "see-saw" or "blotting pad" type movement, i.e., a sequential motion in which the heel of the hand moves first, then the palm, and finally the fingers. This is motion from the head of the pancreas propagating toward the tail. The hand presses mostly with the palm (which is concave) and pads of the fingers. When the fingers move deeper, the palm slightly relaxes,

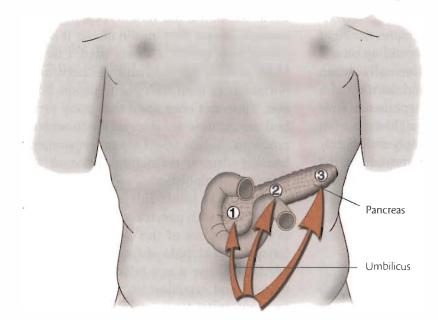

ILLUSTRATION 7-3

Local Differential Diagnosis:
Pancreas

- 1. Head of pancreas (exocrine pancreas)
- 2. Body of pancreas (endocrine pancreas)
- 3. Tail of pancreas (endocrine pancreas)

and vice versa. I have experimented with this local listening technique in diabetics. Prior to their insulin injection, it was easy to feel the "see-saw" motion of the pancreas. Afterwards, it was impossible. This phenomenon provides further evidence that local listening is affected by the state of the organs.

On local listening, your hand moves in deeply, and at the end of its route carries out a slight clockwise/counterclockwise rotation at the pancreatic duct which is comparable to listening of the sphincter of Oddi. This is probably because of the connection between the pancreatic duct and sphincter of Oddi. It is very difficult to differentiate between these except that the hand moves slightly toward the tail of the pancreas at the end of the pancreatic duct movement. It is easier to use osteopathic manipulation for treatment of the head than it is for the body. Local listening of the body is often positive following major childhood infections (bacterial or viral). Others have suggested that vaccinations also have this effect, but without documentation.

For differential diagnosis of the **common** bile duct, the hypothenar eminence remains

on the projection of the sphincter of Oddi, but the ulnar edge of the hand moves onto a line parallel to the midline and slightly to its right. The hand then rests on its ulnar edge and moves posterosuperiorly in a clockwise rotation. This movement, which tends to make the hand move upward, allows differentiation between listening of the hepatobiliary vs. pancreatic structures associated with the sphincter of Oddi.

For the liver, the hand takes the same clockwise direction as for the common bile duct without going in as deeply. At the end of the movement, the palm is on the inferior costal margin. For the gallbladder, the hypothenar eminence leaves the projection of the sphincter of Oddi and is attracted directly (without any rotation) toward the projection of the gallbladder, at the intersection of the midclavicular-umbilical line on R8-9. At the end of the movement, the pisiform is found against the costal margin at this projection. This is different from local listening of the liver where, because of the clockwise rotation that occurs, the entire palm is against the costal margin (see Illustration 5-2).

For the **pylorus**, the hypothenar emi-

nence moves upward and stops two fingers' width below the costal margin, on the right or the left of the midline depending on the position of the pylorus. Generally, when there is a problem it is found on the right. For the **right kidney**, the hypothenar eminence slides laterally to the right 2cm from the umbilicus, moving in deeply and slightly superiorly. At the end of the movement, the axis of the hand is close to the midline, and on an oblique axis running medially to laterally.

### Inhibition

It is difficult to differentiate between pancreatic and hepatobiliary motility. Let us assume that you are undecided between a problem of the gallbladder vs. pancreatic head. Create an inhibition point on the surface projection of the gallbladder and, with the other hand, test the pancreatic/sphincter of Oddi area. If the hand initially does not move but then, with relaxing of the inhibition point, moves toward the gallbladder, a problem of the gallbladder is indicated.

You can also place the hypothenar eminence on the surface projection of the gall-bladder and create an inhibition point on the pancreatic/sphincter of Oddi projection by exerting a clockwise compression and rotation on the latter projection. If the hand on the gallbladder projection stops during the pressure and then moves toward the Oddi projection when pressure is released, you can foresee a problem of the latter area.

## Associated skeletal restrictions

Vertebral column: With pancreatic problems there is a characteristic restriction of T9. There may also be acute back pain around T9-T11, primarily on the left. You can demonstrate the same phenomenon in an insulin-dependent person by testing the vertebral column before and after the patient has taken insulin. I have done this

about ten times; the vertebral column consistently relaxes after insulin intake. It is surprising how quickly T9 frees itself. I do not know whether the mechanism is nervous or hormonal, or both. This phenomenon, however, illustrates once again that many vertebral restrictions are due purely to visceral problems. This is why I always recommend treating visceral restrictions prior to any vertebral manipulation.

Sacroiliac joint: This is often fixed on the left side with pancreatic problems; however, restrictions of this articulation occur for such a multitude of causes that it is not advisable to use it as a reference. The psoas muscles and sacroiliac joints are subject to frequent restrictions mainly because they are innervated by the lumbar nerve plexuses, which also serve most of the abdominal organs. For this reason, I refer to them as the body's "waste basket." For example, at least one sacroiliac joint will typically be fixed in a woman before her menstrual period; the problem guickly resolves afterwards. Acute and, more rarely, chronic low back pain occurs often with pancreatic problems. If there are sciatica problems in this context, they usually occur on the left.

Left glenohumeral articulation: Pancreatic problems often generate a reflex retroscapular projection on the insertion of the levator scapulae muscle. This point is usually on the left, symmetrically opposite that of the gallbladder, and can be attributed to irritation of a branch of the phrenic nerve. A left scapular point usually signifies injury to the pancreatic body; when there is no retroscapular projection of a gallbladder problem, a point on the right can indicate a problem of the exocrine pancreas. I have not been able to show a positive Adson-Wright sign or difference of arterial pressure with pancreatic problems, perhaps because the soft tissues are not affected enough to cause fascial tensions or reflex effects on the subclavian arteries.

## **TREATMENT**

I consider manipulation of the pancreas when motility tests are abnormal and one or more of the following symptoms are present:

- · laborious digestion
- white, putty-like stools containing some undigested food
- digestive intolerance or difficulty in absorbing sugar
- excessive fatigue.

In conventional medical texts there are few descriptions of functional diseases of the pancreas. In my opinion, numerous pancreatic problems are hidden behind or misdiagnosed as functional diseases of the liver, and the boundary between these two is highly variable.

An excellent indication for osteopathic manipulation of the viscera is when secretory canals or their anastomoses cannot ensure normal transit. Such disturbances to transit can be caused by fibrosis or sclerosis of the pancreatic tissues and neighboring structures, or by sclerosis of the sphincter of Oddi with resulting disruption of pancreatic or hepatobiliary secretion.

### Local

It is important to first release all the tissues and organs located anterior to the pancreas, like the greater omentum and the small intestine, before working on the pancreas. The first step in osteopathic treatment of pancreatic problems is manipulation of the duodenum and sphincter of Oddi (Illustration 7-4). As mentioned above, pancreatic secretion can be as high as two liters per day, and this liquid mass must be able to move smoothly from the pancreas to the duodenum through the various ducts and papillae.

Start out stretching the descending du-

odenum by fixing the D1-D2 angle under the liver and lifting it posterosuperiorly. Next, use lateral manipulation to make the descending duodenum move in a transverse plane. Finally, free the sphincter of Oddi by direct and active/passive induction techniques (see Chapter 4). I would also suggest manipulating the right kidney, which can free the posterior part of the descending duodenum. The peritoneal attachments must be released as much as possible, because deep restrictions here are often the cause of visceral restrictions.

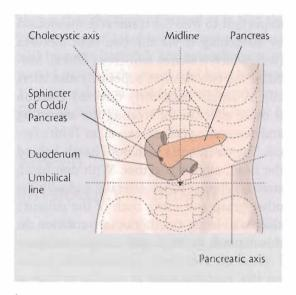

**ILLUSTRATION 7-4**Sphincter of Oddi and Pancreas

After performing several compressions/rotations of the sphincter of Oddi, perform slight direct stretching movements along the axis of the body of the pancreas utilizing the elasticity of the tissues that lie superior to it. These manipulations must be gentle because the pancreas is a fragile organ. This is one of the reasons why I prefer mobilization of the tissues above the pancreas rather than the pancreas itself.

For the **body of the pancreas**, place the pisiform on the projection of the sphincter of Oddi and the remainder of the hand on

## CHAPTER 7 / THE PANCREAS AND THE SPLEEN

the pancreatic axis (which makes an angle of 30° to the transverse plane). Then utilize a direct "see-saw" technique (see below) in which the soft tissues around the head, body, and tail of the pancreas are released in sequence (*Illustration 7-5*). Repeat this technique rhythmically until you feel a release. Finish with induction, trying to include the sphincter of Oddi.

The anterior side of the pancreas is partly covered by the posterior parietal peritoneum and is crossed over by the root of the transverse mesocolon, to which it adheres by its inferior edge (Illustration 7-6). It is important to free the transverse mesocolon by stretching it via the two colic flexures (with which it shares numerous fibers). Mobilize the two flexures superiorly and laterally. A single, superiorly directed traction is more effective for treating the ascending and descending colons, as well as Toldt's fascia. The patient sits with both hands behind the head, elbows together. With one hand, stretch a flexure superolaterally, and with the other grasp and move both of the patient's elbows to bring the thorax into rotation. In this manner, for the hepatic angle, you carry

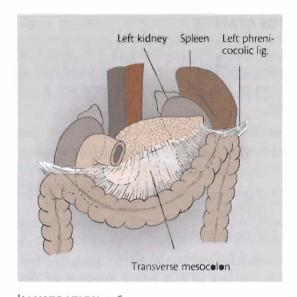

ILLUSTRATION 7-6

Transverse Mesocolon and Pancreas
(After Gregoire and Oberlin)

out a right rotation to stretch the phrenicocolic ligaments and transverse mesocolon.

### Induction

Induction of the pancreas is performed with the heel of the hand placed over the projection of the pancreatic head, and the

ILLUSTRATION 7-5
Induction of the Pancreas

1. Head of pancreas (exocrine pancreas) 2. Body of pancreas (endocrine pancreas) 3. Tail of pancreas (endocrine pancreas)

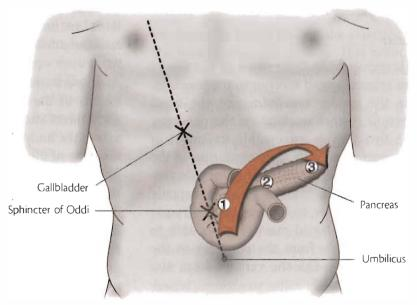

remainder of the hand overlying the body and tail. The technique is performed sequentially with different parts of the hand. In the beginning of expir the heel of the hand is pulled posteriorly, and as it releases, the middle of the hand is pulled down, followed by the fingers. In inspir the process begins at the fingertips and progresses to the heel of the hand. Often one phase of the cycle (either expir or inspir) will predominate. As is always the case with induction, accentuate the phase that predominates, but do not resist the other phase. Repeat the cycle until you feel a release. This type of induction is referred to as a rocking or "see-saw" technique (Illustration 7-5).

## Treatment strategy

There are few techniques which are specific to the pancreas; its position renders it interdependent with other organs such as the duodenum, transverse colon, kidneys, and spleen. Before anything else, I recommend freeing the pancreatic secretory ducts. which communicate with the hepatic bile ducts at the major duodenal papilla. Treatment should be directed next to the pancreas/sphincter of Oddi area, and then the pancreas itself, shifting progressively from direct to induction techniques. After local treatment, manipulate the liver and common bile duct, which seem to have an effect on pancreatic function. For freeing the body and tail of the pancreas, work on the splenic flexure of the colon, the gastrophrenic ligament, and the left kidney. Finish treatment by eliminating spasms in highly reflexogenic zones such as the duodenojejunal flexure and ileocecal junction.

It is difficult to ascertain whether treatment of the pancreas has had an effect or not. A minor dysfunction of this organ often presents no external signs; there is nothing to listen to with a stethoscope, and imaging techniques show nothing. Thus, treatment

must be based on freeing the sphincter of Oddi and normalization of listening techniques.

## RECOMMENDATIONS

Never imply to a diabetic patient that the pancreatic techniques described here will eliminate the need for insulin. Manipulation of the pancreas is effective in treating general digestive problems, but not to the point of regulating significant hyperglycemia.

Sugar is to be avoided by patients with pancreatic problems, but experience has shown that the time of ingestion is also significant. Sugar taken on an empty stomach will be most harmful. My patients have reported particularly severe problems between 11 A.M. and noon, and between 5 and 7 P.M. Foods to be avoided are listed in Chapter 5.

# Spleen

## PHYSIOLOGY AND ANATOMY

As much as possible, you should familiarize yourself with this organ so that you can detect abnormalities when they do occur. It is easy to palpate in most children, but not in adults. Easy palpation in adults indicates splenomegaly, which is a pathological sign. As noted above, the physiology of the spleen is not well understood, and one must be cautious before feeling competent enough to manually treat it efficiently. I have worked on perfecting manipulation techniques specifically designed for the spleen, but I still hesitate to endorse them completely.

Following Still's axiom that function depends on structure, it seems logical to free the anatomical environment of the spleen. We know that any mechanical restraint upsets proper visceral physiology. My recommendation is to treat the spleen indirectly via surrounding structures, e.g., the splenic

flexure, stomach, left kidney, gastrophrenic ligament, diaphragm, and ribs.

The spleen is the softest and least resistant of the glandular organs. It can rupture as a result of trauma, and stitching the spleen is practically impossible. For this reason, it is often removed following trauma.

The spleen is 13cm long, 8cm wide and 3cm thick in men, and generally smaller in women and older people. Its weighs about 180g. It is of a flabby consistency, its edge being narrow and presenting an inferior prolongation along the lateral edge of the left upper quadrant. The parenchyma consists of two types of tissue, white pulp and red pulp, which function as part of the lymphatic and circulatory systems respectively.

## Anatomic relationships

The spleen is located in the posterosuperior part of the abdomen, between the 9th and 11th ribs (*Illustrations 7-7* and *7-8*). Its superior surface is convex, its inferior surface concave. The part that reaches posterosuperiorly is 2cm away from the transverse process of T10. It is bounded laterally, posteriorly, and superiorly by the diaphragm; medially by the posterolateral surface of the stomach; and inferiorly by the left kidney and adrenal gland, transverse mesocolon, left phrenicocolic ligament, and the tail of the pancreas. The left phrenicocolic ligament has a cupshaped depression (Testut, 1922) in which the spleen rests, and is sometimes referred

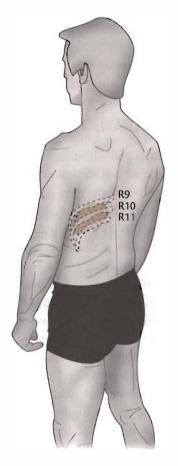

Location of the Spleen

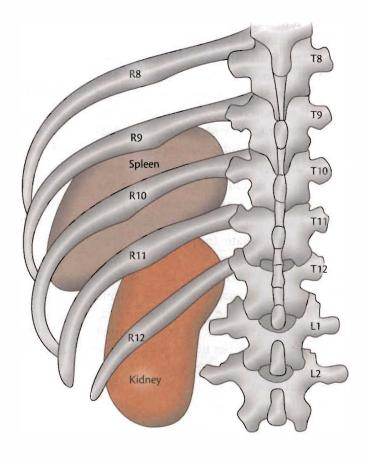

ILLUSTRATION 7-8

Projection of the Spleen on the Posterior Chest Wall

to as the suspensory ligament of the spleen. It is the only connective tissue structure capable of effectively opposing splenic prolapse, as the omental connection of the spleen to the stomach and pancreas cannot really do this (Illustration 7-9). The left phrenicocolic ligament is aided in its supporting role by the left kidney. The axis of the spleen is similar in direction to that of the bottom ribs, i.e., from top to bottom, back to front, and outside to inside. Spatially, the splenic compartment is delimited superiorly by a horizontal plane going through the fifth left intercostal space, which is located above the diaphragmatic dome at the height of T10; inferiorly by a horizontal plane going through the inferior edge of the rib cage, the transverse colon, and its mesentery; laterally by the thoracic wall; and medially by the fundus and the greater curvature of the stomach.

Due to its relative lack of attachments, the spleen is mobile in its compartment and tends to follow the movements of the diaphragm. During inhalation, it moves downward and horizontally. When a person sits down, bends over, etc., the position of the spleen is also shifted. When the stomach is

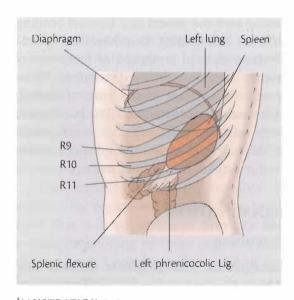

ILLUSTRATION 7-9

Spleen: Posterolateral View

full, it is moved anteroinferiorly. Even the transverse colon, when distended, affects its position.

Blood circulation in the spleen is carried out through the gastrosplenic and splenore-nal ligaments, which is why it is important to manipulate these two structures to improve circulation of the spleen. The spleen is mainly innervated by fibers from the solar plexus (celiac plexus). Autopsies also often reveal nervous fibers coming from neighboring structures.

#### **Functions**

Since the spleen serves a blood storage function within the circulatory system, its volume and weight can vary two-fold. Due to the presence of a small quantity of contractile tissue in the white pulp, it is able to contract and release blood into general circulation. The spleen contains a considerable number of lymphocytes and functions in antibody formation; however, splenectomy does not cause a significant decrease in antibody levels. This organ is important in phagocytosis of bacteria and of worn-out red blood cells and platelets. During embryonic life, the spleen plays an active hematopoietic role, and this function may continue or reappear later, particularly if the hematopoietic activity of the bone marrow is diminished.

The spleen also destroys and expels worn-out red blood cells. The remains are eliminated through phagocytosis by the RES (reticuloendothelial system) of the spleen, liver, and bone marrow.

## **PATHOLOGY**

As noted above, a palpable spleen in an adult is not normal. Always check for splenomegaly and adenopathy. There are about 600 lymph nodes in the body, which normally are difficult or impossible to palpate. You should examine the cervical, sub-clavicular, axillary, and inguinal areas, and sometimes

the epitrochlear, brachial, and popliteal areas, for enlarged nodes. In particular, the left supraclavicular nodes are often hypertrophied with neoplasms and diseases of the spleen. Abnormal sensitivity of the sternum may indicate mediastinitis or mediastinal adenopathy.

# Splenomegaly

This disorder has many possible causes. I will briefly discuss those which the practitioner is most likely to encounter in his practice. Fortunately, these cases are rare. If you can feel the spleen underneath the ninth costal space on the anterior axillary line, send the patient for a thorough work-up. This condition should not be confused with an enlarged kidney or pancreatic tumor; look for fever, adenopathies, and hepatomegaly as well.

Mechanical origin: If you are dealing with an athletic person or one who has suffered a trauma, consider a post-traumatic hematoma. Arterial blood pressure will usually be lower in this case.

Accompanied by adenopathy: These adenopathies can be superficial or deep. They are found with viruses (e.g., infectious mononucleosis, toxoplasmosis), in diseases of the lymph system (lymphoma, leukemia), or in systemic connective tissue diseases (rheumatoid arthritis, lupus, sarcoidosis).

Malignant origin: A large homogenous spleen may result from lymphoma, leukemia, parasitic disease, or idiopathic congestion. A large spleen with lacunae may indicate cysts, metastases, lymphoma, etc.

In my practice, I have seen only a few cases of splenomegaly, most of which were due to infectious mononucleosis. Often the symptom that led the patient to seek treatment was neck pain, originating from the cervical adenopathy which accompanies this disease. With neck pain in children and ado-

lescents, you must check all possible areas of lymphadenopathy. This sign is usually unimportant and follows hyperactivity of the lymph nodes or hormonal dysfunctions, but is occasionally more serious.

Look for petechiae, which develop in certain forms of leukemia. In Hodgkin's disease, you may find a unilateral cervical (more rarely axillary or inguinal) adenopathy. Nodes are initially isolated and mobile (later becoming clustered and fixed) and are usually firm, resistant, and painless.

"Red flags" for malignancies include splenomegaly in varying combinations with general fatigue or weakness, abdominal pain, intense paleness, hepatomegaly, or petechiae. Patients presenting with combinations of these signs should be sent to an oncologist. Rapid diagnosis may prove to be crucial in saving a person's life.

I once saw a patient suffering from Hodgkin's disease whose only symptoms were costovertebral pain (centered on T8-T10) and general weakness. He was referred by the doctor who had performed the biopsy on his nodes. On palpation, the cervical and supraclavicular nodes were slightly enlarged, but the spleen was not palpable. General listening took the patient into forward bending and left sidebending. Costovertebral mobility tests showed limitation of these movements, accompanied by discomfort. However, with increase in the force of testing, there was always some mobility. In contrast, with mechanical fixations no movement is possible. I tried to feel the spleen's motility in this patient, but without success.

## **EXAMINATION**

### Percussion

Localize the area of splenic dullness near R10 at the back of the mid-axillary line, in front of the vertebral column. This zone is often disturbed by air contained in the

stomach, or splenic flexure of the colon. Note any variation in the area of dullness. According to Bates (1980), one can also detect a slight splenomegaly by percussion of the last (usually ninth) intercostal space on the left anterior axillary line, which should normally remain tympanic even after deep inhalation.

#### Palpation

As with the liver, I prefer the seated position with the subcostal approach. Place your fingers on the splenic flexure and move them superolaterally. With a thin patient, where the spleen is easier to approach, ask him to slightly inhale so that the spleen slides downward and inward. Be aware that during this inhalation the patient may contract the abdominal muscles and thus push your fingers away. If you feel the spleen, it will be as a mobile oval mass, between the stomach and splenic flexure. In children the spleen is usually palpable, but in adults, as mentioned previously, the simple fact of feeling it indicates that it is abnormally enlarged.

#### **TREATMENT**

I will describe a few techniques that seem to be beneficial to the spleen. I use them especially for patients with immuno-deficiency disorders and diseases such as Hodgkin's disease, recurrent infections, excessive fatigue, depression. These can also be used any time the body needs a kick-start of its immune system.

You should also test the mobility of neighboring organs and tissues on the principle that a fixed structure prevents the normal functioning of those organs which depend on it. Consider mobilization of the following structures:

• the left phrenicocolic ligament, upon which the spleen rests

- the transverse mesocolon, particularly its left portion, which exchanges fibers with the left phrenicocolic ligament
- the left kidney, which serves to some extent as a support for the spleen, and whose prerenal fascia also shares some fibers with the transverse mesocolon and left phrenicocolic ligament
- the stomach, which is connected to the spleen by a portion of the omentum, and which can affect the spleen through variations in gastric volume.

By freeing restrictions of the structures mentioned above, you may contribute to an improvement of the spleen's physiology, but be modest in your conclusions about the efficacy of your work. As noted several times, a spleen that is easy to palpate is pathological and, like the pancreas, the spleen is quite fragile. You must therefore be especially careful and gentle in your attempts to treat this organ.

#### Viscoelastic treatment of spleen

The viscoelastic treatment seems to be the most effective manipulation for the spleen (*Illustrations 7-10* and *7-11*). Remember, the spleen has a tendency to flee from your fingers during manipulation, slipping away like a wet bar of soap. You need to use the ribs, diaphragm, and your fingers to prevent that from happening.

Have the patient assume the supine position with legs bent. Approach them from the left, place the palm of the right hand on the lateroposterior part of R8-11 to compress them medially. Apply a counter-pressure with your left hand, reaching under the ribs and pressing against the left hypochondriac area. This will move the ribs obliquely upward and to the left (*Illustration 7-12*).

The spleen will not be able to escape the compression of both your hands. As with the viscoelastic manipulation of any other organ,

#### CHAPTER 7 / THE PANCREAS AND THE SPLEEN

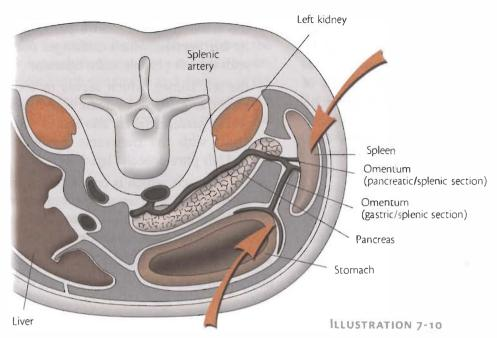

Viscoelastic Treatment of the Spleen: Anatomy

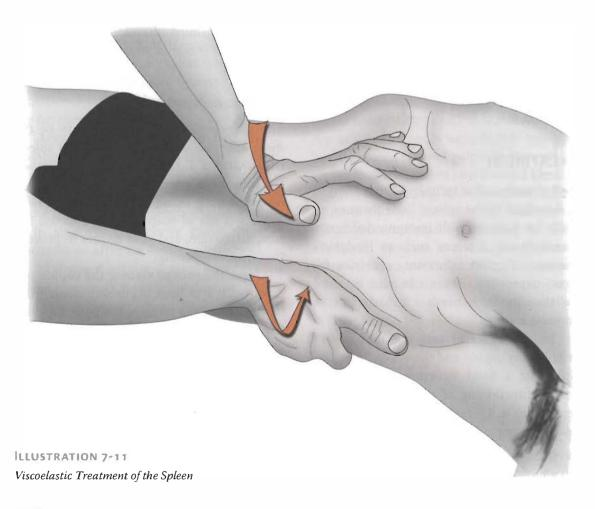

144

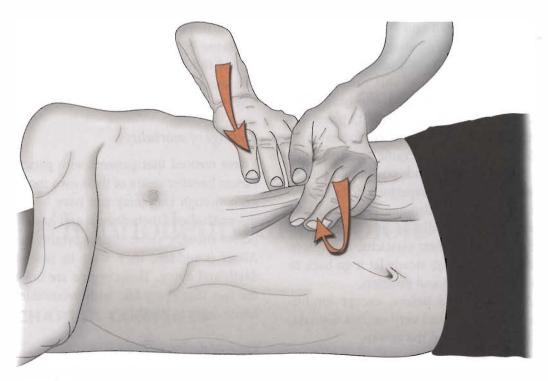

ILLUSTRATION 7-12
Viscoelastic Treatment of the Spleen (Lateral Decubitus Position): 1st Technique

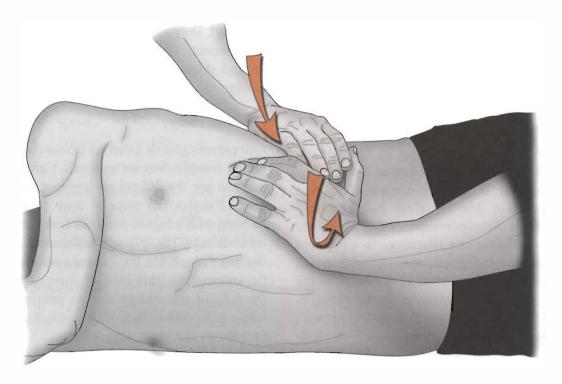

ILLUSTRATION 7-13
Viscoelastic Treatment of the Spleen (Lateral Decubitus Position): 2nd Technique

compress the spleen and let it go gradually. Be careful with the floating ribs and costal cartilages in patients with osteoporosis.

Another variation of this manipulation is with the patient in right side-lying position. Stand behind the patient, place the right hand on R8-10, and compress them medioinferiorly. At the same time, the fingers of your left hand positioned under the ribs move laterosuperiorly (Illustration 7-13). With this technique, you push the spleen against the diaphragm. As the ribs reach the end of their elasticity, the spleen is compressed. Then, slowly let it go back to its original volume and position.

As I have said before, except for immune deficiencies and very serious diseases, it is very hard to feel the spleen.

# Emotional Relationships of the Pancreas and Spleen

I have grouped the pancreas and spleen together, even though I have mainly studied specific emotional issues regarding the pancreas.

#### Unbearable Situations

There are certain stresses in life that are hard to accept, e.g., the loss of a child. One of my patients is a good example of this type of problem. Her daughter had entrusted her with the supervision of her 5-year-old granddaughter one afternoon. In a moment of absentmindedness, she caused a traffic accident which resulted in the death of the girl. It is hard to imagine all the thoughts that would have passed through this patient's mind, the enormous sense of guilt and feel-

ings of responsibility vis-à-vis her daughter, the sense of loss of a girl that was very attached to her. Several days later, this patient was diagnosed with diabetes though there was no family history for this disease!

#### Feelings of mortality

I have noticed that patients with pancreatic cancer became aware of their own mortality, even though they may not have been told the truth about their disease and have never before thought about their mortality before. All of a sudden, they start to talk about death and dying. These organs are linked to the fact that every life, with inexorable certainty, ends in death.

#### Lack of desire to live

Patients with this emotional problem suffer from severe depression and constantly ask themselves What am I here for? Why am I here? What is the purpose of life and of living? They are often sad and it takes a good amount of energy to treat them or be around them. These are dyed-in-the-wool pessimists.

#### Prenatal energy

Our parents give us a certain amount of potential energy when we are born. Certainly, you can see the differences between brothers and sisters, but some of them seem to be born with a higher potential energy than their siblings. The spleen, the pancreas, and the left kidney are the organs responsible for transmitting this kind of energy. With the help of this energy, certain people are better equipped to deal with psychological, emotional, and physical problems.



## CHAPTER 8

# The Jejunoileum and Colon

### CHAPTER CONTENTS

Physiology and Anatomy · · · 149
Pressures and Attachments 149
Reflexes and Digestion 150
Pathology ··· 151
Restrictions · · · 151
Observation of the Abdomen 152
Prolapse · · · 152
Abnormal Stool Production 153
Diarrhea · · · 153
Constipation · · · 154
Jejunoileal Disorders · · · 154
Diverticulosis · · · 154
Obstructive syndrome · · · 154
Mesenteric arterial insufficiency 154
Appendicitis 155
Analysis of pain ··· 155
Differential diagnosis · · · 155
Case history ··· 156
Disorders of the Colon · · · 156
Analysis of pain ··· 157

## **CHAPTER 8 / CONTENTS**

Diverticulosis · · · 157	Treatment · · · 165
Polyposis · · · 157	Hepatic and Splenic Flexures 165
Irritable bowel syndrome ··· 157	Frontal plane 165
	Sagittal plane 166
Inflammatory bowel disease 158	Transverse plane · · · 166
Tumors ··· 158	Toldt's Fascia · · · 167
Anorectal disorders 159	Duodenojejunal Flexure and Mesenteric Root 167
Associated Pathologies and	Ileocecal Junction · · · 168
Symptoms ··· 160	Sigmoid Mesocolon 169
Conclusion ··· 160	Induction of Jejunoileum 169
Diagnosis ··· 161	Treatment Strategy ··· 169
General Listening 161  Local Listening 161	Emotional Relations of the Intestines 170
Inhibition ··· 162	Femininity · 170
Recoil ··· 162	Protection · · · 170
Rectal Exam · · · 162	Role in the family 170
Associated Skeletal	Role as a mother · · · 170
Restrictions 163	Hypochondria · · · 170
Back pain · · · 163	Stability · · · 171
Sciatica ··· 163 Lower limbs ··· 164	Generosity and need for justice ··· 171
Feet ··· 164 Glenohumeral	Lower back pain in children and adolescents 171
articulation · · · 164	Recommendations · · · 173

## 8 / The Jejunoileum and Colon

IN CHAPTER 4. the duodenum was described with the stomach because their association is a clinical reality. Separation of the digestive organs for teaching purposes is always arbitrary. In this chapter, I shall consider the small and large intestines from the duodenojejunal flexure to the anus, a distance of roughly 8 meters. The intestinal tract is very distensible, and may appear several meters longer on autopsy than it actually is in life because of loss of tonus. I cannot describe the environment of the intestine as this would require, effectively, complete recapitulation of abdominal and pelvic anatomy. For this, please refer to your anatomy texts or Visceral Manipulation. Where necessary, I will emphasize certain crucial points.

In osteopathy, it is important to treat the intestinal mass because it is capable of losing its elasticity, of creating adhesions, and of going into spasm (which can last several years). After any surgical opening of the abdomen, intestinal mobility should be checked.

## Physiology and Anatomy

The transverse colon is subject to diaphragmatic attraction. The hepatic and splenic

flexures are suspended from the diaphragm by the phrenicocolic ligaments and are therefore, like the stomach and liver, very dependent upon the diaphragm. I previously mentioned (Chapter 3) a case of migration of the splenic flexure into the thorax after a diaphragmatic hernia. The jejunoileum and sigmoid colon are less affected by diaphragmatic attraction.

#### PRESSURES AND ATTACHMENTS

The **jejunoileum**, attached to the peritoneal wall by the mesenteric root (which passes obliquely from the area of the duodenojejunal flexure to the ileocecal valve) behaves like a pelvic organ. Look at enteric ptoses and you will see that they begin at this line. It is at the level of the duodenojejunal flexure that the small intestine is no longer intimately fixed to the abdominal wall and surrounding viscera. The mesenteric root contains the mesenteric vessels, lymph vessels, and lymph nodes. It is a highly reflexogenic area, and when it contains zones of abnormal tension, significant vasoconstriction may result.

The **transverse colon** is in constant motion, rising when full and descending when empty. For this reason, the organ is difficult

to locate and hold. Fortunately, the transverse mesocolon, which is the part to be treated, is attached at the level of the colic flexures.

The **cecum** is a zone of mechanical conflicts, being pulled between the urogenital and digestive systems. The ileocecal junction is 4cm wide. It acts in some ways as a sphincter, although anatomically it does not have the structure of a sphincter. Pressure on the cecal side is usually around +20cm  $H_2O$  in relation to that in the small intestine, and so the valve is closed. Distention of the ileum decreases this pressure differential by both mechanical and reflexive means, allowing the valve to open when necessary.

The **sigmoid colon** and **rectum** are strongly influenced by the urogenital system. They are held by the sigmoid mesocolon, which plays a role similar to that described above for the mesenteric root. Because of its reflexogenic properties, this mesocolon should be utilized during treatment. Intraluminal pressure in the rectum can, in extreme cases, reach +200cm H<sub>2</sub>O during defecation or contraction of the abdominal muscles for other reasons. Normal pressure during defecation is closer to +50cm H<sub>2</sub>O. The smaller the stools, the greater the effort.

In summary, the pressure exerted on the intestinal tract ranges from -5cm  $\rm H_2O$  near the diaphragm to +25cm  $\rm H_2O$  in the pelvic region. The mean intraluminal pressure is around +10cm  $\rm H_2O$ .

#### REFLEXES AND DIGESTION

The hormone gastrin reinforces the gastroesophageal junction, increases gastric and intestinal motility, and relaxes the ileocecal sphincter. Manipulations of the ileocecal junction and duodenojejunal flexure are useful because they stimulate intestinointestinal, gastrointestinal, and mesosigmoidal reflexes. A useful intestinointestinal reflex is the relaxation of the colon resulting from sudden distention. We can utilize this relaxation to facilitate manipulation of this organ.

The duodenojejunal flexure is sensitive to increases in luminal osmotic pressure, reduction of pH, and concentrations of glycerides and amino acids which slow down gastric peristalsis. For these reasons, this area is of great osteopathic significance. It is interesting to note that stimulation of a point in the intestine can result in contraction proximal to and relaxation distal to that point; this phenomenon can be utilized in the treatment of intestinal spasms.

Autonomic innervation of the intestines is partly via Auerbach's and Meissner's plexuses. The vagus nerve stimulates digestive activity and serves as an antagonist to sympathetic effects on the digestive organs. On average, the colon contracts once, the duodenum twelve times, and the ileum four times per minute. It is difficult to know where a pacemaker could be when so many different rhythms are present. It is also interesting to note the similarity of the rhythm of the duodenum to that of the craniosacral system.

Mesenteric blood flow is considerable, ranging from one liter per minute at rest to four liters per minute after a meal. With limitations of cardiac output, circulation to the digestive system is reduced for the benefit of the brain and kidneys. Digestive circulation can also be disrupted by fibrosis, adhesions of attachments, or colic spasms. I believe that many functional problems result from poor digestive circulation. In such situations, symptoms would increase during digestion.

About 8 liters of water per day enter the small intestine: 1.5 liters from ingestion of liquid, and the remainder from various gastrointestinal secretions. The colon receives 1.5 liter, of which 90% is absorbed by the ascending and transverse portions. Other

substances entering the proximal part of the small intestine include iron, calcium, liposoluble vitamins, fats, and sugars. Major absorption sites are the jejunum (sugar, amino acids), ileum (bile salts, vitamin B 12), and colon (water and electrolytes, mostly in the cecum). The colon receives 500ml of chyme from the terminal ileum, containing undigested and nonabsorbed residues. Clearly, disorders of the intestine cannot be isolated. The general functioning of the body will be affected by such disorders, particularly that of muscles which require precisely balanced electrolyte assimilation. Spasms and tetany of muscles often originate in the intestine. Though our manipulations are local, they will have a general effect, the extent of which we may not always be aware.

## Pathology

Intestinal function depends on diaphragmatic mobility and intestinal peristalsis, both of which are necessary for assimilation and propulsion of chyme. With forced respiration, the colic flexures can move as much as 10cm (normal movement is about 3cm), which produces longitudinal tension of the ascending and descending colons. In functional colon disorders, where there are numerous spasms, stretching is limited because longitudinal tension on the colon produces pain. The body therefore prevents normal stimulation, the intestine is essentially immobilized, and there is disruption of normal digestive physiology.

#### RESTRICTIONS

Longitudinal tension along the ascending and descending colons occurs if there is distention of the colon and the diaphragm has normal movement. If the cecum is fixed because of scarring (due to appendectomy) of its peritoneal ligaments, this longitudinal tension is held by an inferior anchorage point, and increases gradually over time. The posterior insertion of the cecum is part of Toldt's fascia, a dense fascia covering the colon posteriorly and connecting it to the posterior parietal peritoneum. Fibrosis of Toldt's fascia produces an abnormal tension on the peritoneum, leading in turn to vascular spasms, especially of the vessels supplying the colon, small intestine, and greater omentum. Release of the peritoneum will therefore improve local circulation. Pain from restriction of the cecum is more lateral than that of the ileocecal junction.

Restriction of the cecal ligaments can have a significant effect during pregnancy. Normally, the cecum is pushed 10-15cm superiorly by the expanding uterus. When restrictions of the cecal ligaments prevent this, tension in this area increases and can affect the kidney and genitofemoral nerve, leading to urinary difficulties, back pain, and right-sided pain of the labia majora and medial thigh.

Restrictions of the cecum often disturb sleep. There may be pain that begins at 2-3 A.M. and disappears three hours later. Patients with such problems tend to sleep on the right side with the right hip and knee flexed, and to sit cross-legged with the right knee over the left and the trunk rotated to the left. Cecal problems can also lead to knee pain. We have seen this most often in 10 to 14-year-old girls and believe it is related to the hormonal and mechanical effects of the maturing ovaries on this area of the body, where there is already increased tension, causing pressure on the nerves that traverse the lower abdomen and innervate the knee.

Inflammation of the sigmoid colon creates inferior anchorage points of the descending colon. These points eventually limit diaphragmatic mobility and decrease the attractive effect of the diaphragm on all

the abdominal organs, which thereby find their effective weight increased and begin to slide downward (see following section).

Restriction of the colon also has an effect on right renal ptoses. In such cases it is necessary, before anything else, to manipulate the colon because it adheres to the prerenal fascia.

#### **OBSERVATION OF THE ABDOMEN**

Consider the condition of the abdominal wall, and modification of abdominal volume. Hernias, which are not always obvious, can be responsible for pain, major spasms, and vascular reflex phenomena. Hernias may be found on the midline near the umbilicus, in the inguinal regions, and near post-operative scar tissue. They present the risk of a strangulated hernia. One finds either (1) a wound opening or a zone of low resistance surrounded by a fibrous ring where the finger can be inserted and where, upon exertion or coughing, the pushing of an intestinal loop can be felt; or (2) a hernia with the aspect of a small rounded mass which corresponds to a portion of the intestinal loop covered by the peritoneum. In cases of strangulation, the hernia becomes hard and incompressible, does not expand with coughing, and presents intense pain on palpation. Pay attention to occlusions. These frequently show up as small hernias that are not held in place very well.

Always be alert for abdominal respiratory immobility with tachypnea (abnormally rapid respiration) and contraction of the abdominal wall. These may be signs of appendicitis, cholecystitis, acute pancreatitis, or subdiaphragmatic accumulation of pus. Patients with these disorders may consult you initially because of low back pain. A hard "boardlike" stomach is characteristic of peritonitis. It would be surprising if someone came for consultation only after

reaching this stage, but stranger things have happened.

You may observe crawling, worm-like movements which are visible or palpable, and accompanied by painful spasm and distention. This phenomenon results from hyperperistalsis in response to some obstacle in the intestine; its cessation may signify complete occlusion.

We use the term *ballottement* for a procedure in which the fingers of one hand are abruptly plunged into the abdomen and held there; you will find that a freely movable mass will rebound upward. This is similar to the sensation of pushing an ice cube down into a glass and is therefore sometimes referred to in France as the "ice cube" sign. This sign may indicate either an indurated liver with mild ascites, or a visceral tumor with increased peritoneal fluid. When this occurs in the left iliac fossa, you may feel prominences representing fecaliths (hardened fecal material).

#### **PROLAPSE**

Prolapse of the intestine is found with:

- loss of abdominal tonus due to age or sedentary lifestyle
- abdominal or pelvic scarring which disturbs pressure equilibrium and visceral mobility
- any factor which decreases the tonus and distensibility of the organs and affects their attachments (see preceding chapters)
- uterine retroversion.

The latter is the major cause of intestinal prolapse in women. With retroversion, the uterus and associated structures are lowered, and the small intestine moves into the available space. Part of the small intestine moves anterior to the bladder; another part moves behind it, between the uterus and

rectum. When manipulating the urogenital system, you should first disengage the small intestine.

Symptoms of intestinal prolapse are varied. The most clinically useful are:

- left abdominal pain with tenderness on palpation
- general fatigue (less severe than that from liver problems)
- belt-like back pain from T11 to L1 (greater on left side)
- patient cannot lie prone and prefers not to lie on right side
- hypertonic muscle cramps with hypersensitivity of abdominal wall
- feeling of discomfort throughout the entire abdomen (with gastric prolapse there is only midline discomfort).

#### ABNORMAL STOOL PRODUCTION

Normal stool production is roughly 150-200g per day. There are a variety of signs and causes of abnormal function:

- hard stools accompanied by intestinal hypersecretion indicate constipation with stasis and dehydration of fecal matter
- hard stools alternating with fluid containing blood suggest an obstacle or stenosis of the descending or sigmoid colon
- putty-like, spongy or frothy stools, yellow in color, indicate problems (of pancreatic or cecal origin) of colonic fermentation, involving poor assimilation of carbohydrates
- liquid stools are often due to hypersecretion of the descending or sigmoid colon
- postprandial stools containing much partially- or non-digested food indicate a functional disorder of the gastroduodenal mucosa or liver

- greenish stools signify an excess of biliverdin resulting from biliary hypersecretion; in infants, this is the sign of acute gastroenteritis due to cow's milk
- discolored stools (putty-colored, whitish or ashen) signify a deficiency of bile pigments
- stools covered with mucus and false whitish membranes are a symptom of pseudomembranous enterocolitis
- whitish stools containing considerable fatty material indicate pancreatic or hepatic dysfunction.

#### Diarrhea

Chronic diarrhea is often associated with functional digestive problems. Some forms of chronic diarrhea are of infectious origins, e.g., giardiasis and dysentery, and not really within our scope, although patients may benefit from improvement of motility. Chronic functional diarrhea can usually be attributed to:

- · insufficient gastric secretion
- hepatobiliary dysfunction characterized by soft, liquid postprandial stools associated with hyperchlorhydria
- pancreatic insufficiency leading to abundant diarrhea containing excessive fatty material.

Chronic diarrhea with colitis may arise from:

- abnormal fermentation; the patient has three or four bowel movements per day; stools are of a golden yellow color, frothy aspect, and sour smell, often preceded by painful intestinal spasm
- exaggerated fermentation of carbohydrates because of problems of the cecum, ascending and right transverse colons, accompanied by slightly malodorous nocturnal gas production

 putrefaction due to problems of the descending and left transverse colon caused by foods which are too rich in albumins; stools are infrequent, soft, brown, and of a putrid odor.

Notice the difference of smell depending on whether the problem originates in the right or left colon.

#### Constipation

Constipation may originate on the left or right side. Left-sided constipations are better tolerated as they are often of purely mechanical origins. Symptoms include:

- difficult defecation; fecaliths may be detected on rectal exam
- constipation of the sigmoid colon can be felt by abdominal palpation
- left colonic stasis characterized by an accumulation of fecaliths in a chain along the descending colon.

Right-sided constipations are usually due to cecal stasis. Digestion continues because of the activity of anaerobic bacteria, resulting in generation of toxins and associated symptoms such as headache, anorexia, dyspepsia, bad breath, and alteration of skin color. There may also be repeated episodes of fever secondary to infection with *E. coli*. The right iliac fossa is sensitive to palpation because of cecal distention. This form of constipation is persistent, and often interspersed with periods of diarrhea.

### JEJUNOILEAL DISORDERS

#### **Diverticulosis**

This is an acquired disorder which affects the mucosa and the serosa, and becomes more likely with advancing age (see "Disorders of the Colon/Diverticulosis" below). It consists of the development of diverticula (abnormal sacs or pouches) in the intestinal wall,

and may actually occur anywhere from the esophagus to the anus (in the duodenum, it usually occurs near the duodenal papilla). It has few symptoms, except when there is obstruction of the neck of the diverticulum, with diverticulitis (inflammation), hemorrhage, and necrosis of the intestinal wall.

Meckel's diverticulum is a congenital blind pouch sometimes occurring in the ileum. Found in 2% of the population (three times more frequently in men than women), it represents persistence of the omphalomesenteric duct of the embryo. It is usually found in the 50cm segment leading up to the ileocecal valve. Check for it with obstructive syndrome (see below), which can create a palpable mass. It is manifested by slight abdominal cramps in the subumbilical region, often aggravated by eating.

#### Obstructive syndrome

When a smooth muscle opposes a pressure gradient, it stretches itself and then contracts firmly. This process is exaggerated and becomes painful in conditions where there is some obstacle to normal intestinal transit. e.g., tumor, occlusive gallstone (these can be up to 3cm in diameter), annular stricture, etc. Congestion often results from loss of normal circulation. Pain is typically localized around the umbilicus and can result from mesenteric arterial insufficiency (see below) secondary to aortic degeneration. With certain problems of the diaphragmatic hiatus and gastroesophageal junction, there may be fibrosis of some fibers of the diaphragm, leading to compression of the celiac artery.

#### Mesenteric arterial insufficiency

This is a relatively rare disease, most commonly found in elderly persons and associated with vascular deficiency. It is either occlusive in nature (from thrombosis, embolism, etc.) or due to nonocclusive (heart failure, hypotension, etc.) processes. The

symptoms consist of steady, severe, periumbilical pain starting 1–2 hours after eating, accompanied by weight loss. The condition leads to extensive collateral circulation and possibly mesenteric infarct.

#### **APPENDICITIS**

Acute appendicitis, despite all its documented symptoms, remains difficult to diagnose. About 10 years ago, over 1,200 appendectomies were performed daily in France. This trend seems to have declined though. My own opinion is that many cases of appendicitis actually represent misdiagnosed mesenteric adenitis. Nevertheless, a diagnosis of true appendicitis must never be missed or your patient will face serious consequences. Appendectomies are not to be taken lightly since they will always lead to more or less severe adhesions, depending on the patient's susceptibility. Some adhesions may even cause intestinal obstruction eventually. In women, tubular transit may be affected by an appendectomy. This disorder is most frequent between the ages of 5 and 14, or after 55. The primary symptom is periumbilical or epigastric pain of variable intensity. In addition, there is usually anorexia, nausea, and vomiting after the onset of pain. If these signs precede the pain, you should suspect an infection (e.g., gastroenteritis, scarlet fever, or pneumonia).

#### Analysis of pain

The pain is caused first (via a sympathetic pathway) by edematous distention of the serosa. Afterward, increased stimulation of the nervous system leads to the nausea and vomiting. Acute contractions of the walls of the appendix increase the pain.

Sensory innervation of the appendix is from the vagus nerve, which projects the pain onto the periumbilical area. The inflammatory process spreads gradually to the visceral peritoneum, surrounding intestinal loops, and anterior parietal peritoneum. Pain then reaches the right iliac fossa, often accompanied by constipation. Rebound tenderness with relaxation of abdominal pressure (done in a similar fashion to our recoil techniques) is only felt when the peritoneal surfaces are inflamed. A rapid diminution of pain can signify a perforation.

With normal anterior appendicitis, pain will be manifested in the lower right quadrant when the patient lifts his head against resistance. With retrocecal appendicitis, the appendix rests upon and irritates the psoas and internal obturator muscles; pain can be manifested by stretching these muscles.

#### Differential diagnosis

The following disorders may be confused with appendicitis:

- inflammation of an inguinal lymph node
- inflammation of mesenteric lymph nodes (rebound tenderness is less obvious)
- · gastroenteritis
- diaphragmatic irritation from a pulmonary disease
- obstruction of the appendix by a stricture
- fecaliths, worms, or a foreign body
- rupture of a graafian follicle, or ectopic pregnancy
- · torsion of an ovarian cyst or testicle
- inflammation of the ovary or uterine tube (in the latter condition, mobilization of the uterine neck via vaginal insertion of a finger is painful)
- · gallstones
- · pyelonephritis.

Most of these conditions are accompanied by low back pain which is sometimes, at the beginning, the only symptom. Remember the signs of peritonitis: "board-like" abdomen, intense pain on rectal examination of the peritoneum (sometimes referred to as "Douglas' shout"), and abdominal cutaneous hypersensitivity to touch.

Sooner or later you will be faced with a possible diagnosis of appendicitis. When that day arrives, the following procedure is suggested:

- · palpate the painful point
- look for rigidity, muscular guarding, and cutaneous hypersensitivity
- carry out abdominal recoil to manifest an acute point
- stretch the psoas and internal obturator muscles
- during rectal exam, compare pain on both sides.

#### Case history

I would like to describe the case of a 14-yearold patient who consulted us for acute low back pain upon exertion, precipitated while serving during a tennis game. Pain was concentrated around L2, and the muscles were tense and in spasm. The lower back pain was worse with large-scale movements. Tests showed that vertebral mobility was present, despite the pain. Visceral tests demonstrated abnormal mobility and motility of the cecum. When vertebral problems are primary, there is no motion at the joint; when there is some vertebral mobility (even if pain is present), the problem usually represents the reflex manifestation of a visceral restriction. In such situations, e.g., the present case, mobility tests of the spine do not produce much pain. We deduced that when this boy served the ball, he straightened up and pulled the psoas into traction, thereby stretching the retrocecal appendix and creating an acute lumbar spasm. The parents were quite surprised when we recommended exploratory surgery; we had some difficulty persuading them. The operation revealed a retrocecal appendicitis which extended all the way to the iliac fascia and part of the right abdominal fossa.

#### DISORDERS OF THE COLON

Disorders of this complex organ have many possible causes and signs. You may observe abdominal distention caused by accumulation of air. Normally, the colon contains about 100ml of gas, which may be located mostly in the flexures (if the subject is standing), transverse colon (lying down), or rectum (knee-elbow position). The colon is naturally very distensible and can adapt to variations in volume. Patients for whom gaseous distention is painful should eliminate from their diet foods such as beans, cabbage, and cauliflower that contain nonabsorbable carbohydrates, as well as milk (when there is sensitivity to lactose).

Rectal diseases can manifest through modification of the rhythm of defecation, form of the stools (see "Abnormal Stool Production" above), or the presence of pus or blood in the stools. Be alert for occult bleeding, which may signify cancer of the right colon. However, melena (blackish, tar-like stools resulting from interaction of digestive juices and free blood) is rarely of colonic origin. Hemorrhages come from local lesions such as polyps, hemorrhoids, or tumors, or more generalized lesions such as colitis or hereditary telangiectasia (vascular dilatation).

During examination, palpate the colon for shrinking or gaseous distention (i.e., distal obstruction). Spasm or guarding in the iliac fossa often signifies acute diverticulitis. The rectal exam (see "Diagnosis" below) may be useful.

#### Analysis of pain

Pain from colonic disorders is usually more lateral, while that from jejunoileal disorders is more central. Jejunoileal pain is often confused with that of the stomach or left kidney. Ileocecal pain, which affects the ileum as much as the cecum, is more medial than that from the cecum itself. Intestinal prolapse produces more inferior pain, radiating to the urogenital system. Sensory fibers of all parts of the colon follow sympathetic routes toward the inferior ganglia of the celiac plexus. Rectal pain is carried and projected by nerves of the sacral plexus. Colonic pain can result from distention, spasm, inflammation, or peritoneal irritation.

#### Diverticulosis

This common disorder involves small hernias or saclike protrusions (diverticula) of the intestinal mucosa through the surrounding muscular wall. Its frequency increases with age, and ranges between 20% and 50% in the Western population over age 50, with the prevalance in the United States being approximately 50% between the ages of 60 and 80. In 65% of cases it is found in the sigmoid colon, and never in the rectum. Diverticula are more likely to form in the sigmoid colon (which has a narrow luminal diameter and a thick layer of smooth muscle) than in the ascending colon (which is wider with a thinner muscular layer). It is more frequent in the colon than the small intestine. A low-fiber diet is thought to be a major contributing factor. Without fiber to increase the bulk of the stools, intraluminal pressure increases, which favors formation of diverticula. Diverticulosis is often associated with varicose veins, hemorrhoids, hiatal or inguinal hernias, or gallstones. In the cul-de-sac created by a diverticulum, fecal matter stagnates and dries, creating fecaliths. Diverticula do not transform into tumors.

The disease is usually asymptomatic, but can progress to acute diverticulitis (inflammation around the diverticulum). Symptoms include fever, lower abdominal pain aggravated by defecation, and signs of peritoneal irritation (muscle spasm, guarding, and rebound tenderness). It also often results in constipation with stools of reduced size. Rectal bleeding, usually microscopic, occurs in 25% of cases. Perforation with peritonitis and sepsis can occur, especially in the infirm elderly.

#### Polyposis

A polyp is a structure which develops from the mucosa and projects into the lumen. Adenomatous polyps are common, particularly in elderly men whose parents were similarly afflicted. There is a great risk (50%) of malignant transformation of these polyps. The symptoms are subtle: diarrhea, manifest or occult hemorrhage, and intermittent obstruction. In 50% of patients who undergo polypectomy, new polyps appear within ten years. Polyps are found from the ileocecal junction to the anus.

#### Irritable bowel syndrome

This disorder, affecting mostly women between 15 and 45 years of age, is characterized by:

- abdominal pain along the colon
- · variable bowel habits
- · constipation or diarrhea
- extremely small stools (like those of goats) when spasm is strong
- relief of pain by defecation (the most common sign is constipa in the left iliac fossa, which is relieved by defecation)
- · vasomotor instability, headache
- distention, flatulence
- middle and low back pain.

The patient is likely to be an anxious person who sweats easily, does not exhibit guarding of the abdomen, and often has a full and sensitive sigmoid colon in combination with an empty rectum. The diagnosis is supported by a long case history, lack of physical alterations, and association of the symptoms with stress. On X-ray, accented haustration and a tubulated aspect of the descending colon are observed.

We suggest that these patients limit milk, avoid laxatives, sedatives, tobacco and alcohol, and eat food which is rich in fiber. This may require some patient re-education; in France, 45 million boxes of laxatives are sold each year!

#### Inflammatory bowel disease

This term refers to inflammatory diseases of unknown origin that involve the lower intestinal tract. This disease affects both sexes equally, occurring mostly between 15 and 35 years of age. There are two forms, ulcerative colitis and Crohn's disease. The former primarily affects the colon (although there may be some involvement of the terminal ileum) and is slightly more common. Crohn's disease was originally described as just affecting the jejunoileum and is sometimes called regional enteritis. However, it can actually affect any part of the lower digestive tract and frequently occurs in the colon, sometimes without any involvement of the small intestine.

Ulcerative colitis: Ulcerative colitis affects mainly women, with a high incidence rate between the ages of 30 and 50. Symptoms include fairly sudden appearance of bloody diarrhea (possibly with mucus), abnormality of the tonus and extensibility of the colon, and disappearance of haustrations or inversion of segmentation visible on X-ray. Patients have joint pains, oral, ocular, and hepatic changes. This disease carries an increased risk of colon cancer.

Crohn's disease: As noted above, this form of inflammatory bowel disease can strike any part of the digestive system. It involves chronic inflammation affecting all layers of the intestinal wall, as well as the mesentery and regional lymph nodes. One sees shrinking of the lumen and ulceration of the mucosa with scarring and necrotic areas which may become fistulous. This disease can disappear for years or progress in jumps. The reactivity of lymphocytes is reduced, posing a risk of inadequate intestinal immune response. Lymphocytes of the small intestine secrete immunoglobulins, particularly of the IgA subclass.

The major signs include abdominal pain (often increasing after meals), fever, poorly-formed stools or frequent bowel movements, fatigue, anorexia, and sometimes back pain. When the small intestine is involved there is often right lower quadrant pain that is colicky or cramping in nature, and occasionally fistulization.

#### **Tumors**

Tumors of the colon and the rectum account for nearly half of all digestive system neoplasms and, in the United States, approximately 20% of all deaths from cancer. There is a very close relationship between such tumors and (1) adenomatous polyps (particularly where there is a strong hereditary component); (2) chronic inflammatory bowel disease (particularly ulcerative colitis). Overall, two-thirds of colon cancers affect the sigmoid colon (more commonly in females) or rectum (more commonly in males).

Symptoms are initially non-specific, e.g., weight loss, malaise, change in bowel habits, paleness, and anemia. In cancer of the descending colon, the rhythm and size of stools is modified, and the patient has an impression of incomplete evacuation. Seven-

ty percent of patients complain of bleeding (less commonly with right-sided tumors, as the blood becomes mixed with fecal matter). Rectal examination may show invaginations of the rectosigmoid area. With cancers of the cecum or ascending colon there is lower abdominal pain with physical activity. The cecum may be distended by fecal retention in the ascending colon. Avoid strong palpation; there is a risk of perforation.

Diagnosis can be based on:

- · modification of bowel habits
- dyspepsia
- · bleeding, weight loss
- presence of a mass or distention on palpation
- detection on rectal examination of vegetating or hard masses, or ulceration.

For tumors of the rectum, symptoms appear sooner: bleeding, urgent or painful defecation, and even incontinence of stool. Diagnostic difficulty is common in patients with long histories of less serious intestinal disorders (e.g., irritable bowel syndrome or ulcerative colitis); they are less likely to be concerned by such symptoms.

Carcinoids: These are slow-growing tumors that release biologically active substances such as serotonin. They usually begin in the terminal ileum and have a tendency to metastasize to the liver without involving other organs. Primary carcinoid tumors of the appendix do not seem to metastasize, while those of the colon may metastasize but rarely have endocrine functions. The main symptoms are repeated attacks of severe flushing of the head and neck, which may or may not be accompanied by tachycardia and decreased blood pressure. These patients may develop purple telangiectasia in the same area and a plaque-like thickening of the endocardium.

#### Anorectal Disorders

Anorectal pain on defecation indicates anal fissures or hemorrhoids. Anorectal pain independent of defecation may indicate:

- irritation or inflammation of the anus, rectum, or sigmoid colon, characterized by tenesmus (painful tension of the rectal ampulla), with false defecation urges or intense colicky pain in the lower abdomen
- congestion accentuated by a lengthy seated position during hemorrhoidal crises
- · abscesses of the anal border.

Fistulae and abscesses: These may be associated with colitis, Crohn's disease, diverticulitis, or complications of surgery. A fistula is an abnormal tube-like fibrous connection from a normal cavity (especially the anal canal) to another cavity or a free surface. *Anal fissures* are superficial erosions or ulcerations of the epithelial covering of the anal canal; with this condition, defecation provokes pain which goes away in several minutes, comes back again strongly and for a long time, and finally disappears again until the next bowel movement. Anal ulcers result from painful spasms of the sphincter before and after defecation; they are deep and chronic. Abscesses produce pain that is unrelated to bowel movements and may be accompanied by fever.

Hemorrhoids: These are not simple varicose veins, but bunched-up masses of dilated veins in the anus or rectum, involving the local venous plexuses. Hemorrhoid thrombosis is the presence of one or several thrombotic "stones" within hemorrhoids. Such a thrombus is not likely to become an embolus (i.e., be carried off by the blood-stream to block a smaller vessel elsewhere).

Hemorrhoids may be caused by increased pressure of the portal system, pregnancy, liver disorders, increased abdominal

pressure, diarrhea, tumors, or incomplete fecal evacuation. When internal hemorrhoids increase in volume, pain is not common, except in the case of thrombosis, infection, and erosion of the adjacent mucosa. Other possible symptoms include bright red bleeding and anal discomfort, and sometimes hemorrhoidal prolapse, edema, or spasm of the anal sphincter. These prolapses, which are due to lax submucosal connective tissues, can bleed and become infected. External hemorrhoids appear as a sensitive bluish swelling and are often painful.

**Rectal hemorrhage:** This is due to a rupture not of hemorrhoids, but of the anorectal capillaries. Ulceration due to improper use of anal thermometers or other devices is the principal cause.

## ASSOCIATED PATHOLOGIES AND SYMPTOMS

A variety of reflexes and spasmodic conditions are influenced by intestinal problems. Hydronephrosis of the right renal pelvis is a major sequela to inflammatory disorders of the ileum or ileocecal junction; there is also a mechanical relationship between renal prolapse and the cecum. Many intestinal disorders are accompanied by low back pain and/or joint pain (mostly of the knees), demonstrating again that musculoskeletal pain is rarely of purely mechanical origin.

In addition to the specific and obvious symptoms listed in preceding sections, there are other symptoms which may also be related to intestinal problems:

- sensation of heaviness, or spasmodic pain, in the abdomen
- frequent emission of gas, and relief upon defecation
- sensation of a full stomach; discomfort with prolonged forward bending or tight clothes

- · lack of hunger
- coated tongue, bad breath
- fatigue in late afternoon and fatigue with insomnia or restless sleeping in the middle of the night
- the prone position is uncomfortable; sleep does not refresh
- stinging and light-sensitivity of eyes
- · feet and legs feel heavy in the morning
- · shallow respiration.

None of these symptoms are specific, but when associated with other symptoms or with your tests, they may be significant. For some of them a mechanism can easily be proposed, e.g., fatigue is at the time of maximal intestinal activity, which is 3-8 hours after eating, depending on the speed of food metabolism; heavy feet and legs in the morning result from mesenteric venous congestion; shallow respiration is due to the colon restricting the diaphragm. However, for others, e.g., stinging and light-sensitive eyes, there is a clinical correlation with intestinal problems, but no obvious mechanism.

#### CONCLUSION

Disorders of the large and small intestine are extremely varied in their causes, effects, and visceral relationships, since the intestines are in contact with all the other digestive organs, as well as those of the urinary and reproductive systems. Associations with other organs vary depending on the age of the individual. When one thinks of intestinal dysfunction, one often places undue emphasis on its muscular pathology; colonic spasm often originates with vascular problems. The intestine requires efficient circulatory support to ensure its proper physiological functioning. An intestinal injury inevitably

has a major effect on general metabolism, and prevents satisfactory assimilation of substances which are indispensable to good muscular tonus (e.g., calcium, potassium, sodium, selenium, and vitamins).

## Diagnosis

#### **GENERAL LISTENING**

With intestinal disorders, the patient always goes into forward bending, with slight variations depending on the location of the problem. For the flexures the additional movement is an almost pure sidebending, whereas for the ascending and descending colons there is more forward bending, which stops at the level of the restriction and is followed by sidebending. For the hepatic flexure, the movement is finished by a slight left rotation, and for the splenic flexure by a right rotation. For the transverse colon and the superior part of the jejunoileum there is a forward bending, usually with some left rotation for the latter structure. When the inferior parts of the jejunoileum are involved, the degree of forward bending is greater and is very similar to that which occurs with bladder restrictions.

#### LOCAL LISTENING

In this section I will present only a brief overview of the results you may expect from differential diagnosis by local listening. Facility in this technique will require hundreds of hours of clinical practice, with confirmation of your diagnoses by other testing methods.

With the patient in the supine position, place your hand flat on the abdomen, the middle finger on the midline with the heel just superior to the umbilicus (Illustration 8-1). For problems of the hepatic flexure (arrow 1), the hand moves obliquely superiorly and to the right in the direction of the flexure. For the ascending colon (arrow 2), the hand moves laterally to the right, then pronates; the index finger ends up resting on the surface projection of the ascending colon. For the duodenojejunal flexure, the hand pronates immediately, the index finger and hypothenar eminence coming to rest on a line parallel and two fingers' width to the right of the midline. For the right kidney, the heel of the hand moves to the right of the umbilicus, over the inferior pole of the kidney. For the **cecum** (arrow 3), the thenar eminence moves in the direction of the right ASIS and pronates when facing the cecum.

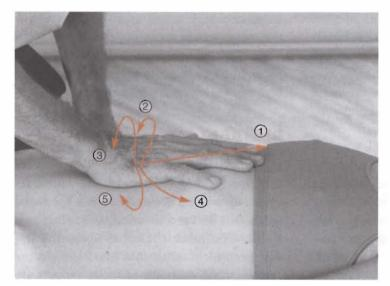

ILLUSTRATION 8-1

Local Differential Diagnosis: Colon

- 1. Hepatic flexure
- 2. Ascending colon
- 3. Cecum
- 4. Splenic flexure
- 5. Duodenojejunal flexure

To review, there are other important structures on the right side of the abdomen. For the **liver**, the fingers move along the midclavicular-umbilical line toward the projection of the liver and rest there. For the **gallbladder**, the thenar eminence settles flat against the inferior costal margin at the midclavicular-umbilical intersection.

For problems of the splenic flexure (arrow 4), the movement is symmetrical with that for the hepatic flexure. At the end of the movement, the ulnar edge of the hand is on the most lateral part of the left hemithorax. By comparison, when picking up the stomach on listening, it is more central. For the duodenojejunal flexure (arrow 5), the heel of the hand moves to a point two or three fingers' width above the umbilicus, on the left midclavicular-umbilical line. For the **descending colon**, the hypothenar eminence moves laterally in this direction and rotates onto its ulnar edge when it gets close. For the rectosigmoid, the heel of the hand moves toward the left ASIS and, at the end of movement, sidebends slightly to the right.

For problems of the **jejunoileum**, the hand may move to the left or right depending on the exact location. If the entire jejunoileum is affected, the hand presses in slightly and the fingers spread out. Because the organ is so large and mobile, local listening of the small intestine is fairly difficult and requires much practice. For the **bladder and reproductive organs**, the heel of the hand remains on the midline and goes directly inferiorly toward the pubic symphysis.

#### INHIBITION

Let us say that, on local listening, your hand moves toward the right costal margin and you hesitate between diagnosing a problem of the gallbladder vs. the hepatic flexure. Create an inhibition point on the surface projection of the gallbladder. If your hand is still attracted by the hepatic flexure, this supports the diagnosis of a problem in this area.

Because the intestines overlap so many other organs, there are countless other opportunities for use of the inhibition technique, which I will leave to your imagination. Many examples have already been provided in preceding chapters, and the principle remains the same.

#### RECOIL

Sensitivity to initial palpation of the intestine indicates that the problem is localized in the organ itself; pain on recoil suggests that it will be found in the ligamentary or peritoneal attachments. Surgeons use this technique to diagnose appendicitis.

With colonic problems, the organ is sensitive, or even painful, on palpation. It may be in spasm or distended with gas. First mobilize it repeatedly until the spasms are released. Carry out a recoil technique by stretching the peritoneal attachments transversely and releasing suddenly. Sensitivity to this technique is an indication for manipulation of Toldt's fascia.

Discomfort with deep and prolonged inhalation may reflect a problem of the intestines (as they are compressed), whereas discomfort accompanying deep exhalation is more likely to indicate a problem of the attachments (which are being stretched).

#### **RECTAL EXAM**

In *Visceral Manipulation* (pp. 193-194), we described a mobility test for the sacrococcygeal area using the rectal route. The rectal exam can be used in osteopathic diagnosis to manifest other clinical symptoms. Fifty-five percent of adenomas are found in the rectosigmoid, and 50% of rectal cancers are

within the area which can be reached by the index finger. These forms of cancer account for 10% of all gastrointestinal cancers.

Exploration should always be painless. Normally, the walls of the rectum will feel crinkled and supple. By moving the index finger toward the pubic symphysis, you may be able to feel the prostate gland or seminal vesicles in males, or the cervix or the base of the bladder in females. With retroversion of the uterus, the cervix may be felt directly anterior to the rectum. The prostate and cervix should not be tender in any way. The rectal exam may also be useful in diagnosing inflammations of the uterus, uterine tubes, ovaries, or peritoneum. Nodules in the Douglas pouch (a peritoneal sac normally lying posterior to the uterus and anterior to the rectum) may signify peritoneal metastases.

The exam can also reveal:

- anal or perianal erosion (in which case penetration of the finger causes intense pain)
- hemorrhoidal swellings, which may be more or less hardened
- the orifice of a fistula
- rectal tumors
- hardening of the wall which, accompanied by swelling, vegetating, bleeding, or painful and hardened ulcerations, suggests cancer of the anus or ampulla
- rectal shrinking, with a maximal anal diameter of 5-6cm (this could be congenital, post-traumatic, inflammatory, or due to rectal cancer or to tumor of the wall, or even to external compression by a neighboring tumor)
- if the glove has stool on it, check for traces of blood, tarry appearance, or a combination of blood and pus (indicating inflammation of the rectum or sigmoid colon).

## ASSOCIATED SKELETAL RESTRICTIONS

#### Back pain

Back pain related to the intestines is found primarily in the upper lumbar region and may come and go in association with digestive activity. Of all the visceral organs, the kidneys and intestines are the most likely to be associated with acute or chronic low back pain. The intestinal smooth muscle can stay in spasm many hours and then relax for no apparent reason. With such colonic disorders, the corresponding section of the spinal cord becomes more sensitive. The threshold for the lumbar paravertebral muscles is lowered, i.e., they tend to contract easily. Acute low back pain can result from the slightest effort. Our clinical experience shows that the precipitating event is often something like, "I picked a matchstick up off the ground." Nonetheless, conventional physicians often attribute this type of pain to physical exertion, and prescribe nonsteroidal anti-inflammatory drugs. These irritate the intestinal mucosa and set up a vicious cycle, which may explain persistent low back pain in cases where no objective signs of a disc disease are present.

The sacroiliac joints, as the body's "waste baskets," are restricted on the left when there are problems with the descending and sigmoid colon, and on the right when there are problems with the cecum and the ascending colon.

#### Sciatica

Chapter 9 will discuss etiologies of right and left sciaticas. Left sciaticas have a vascular contribution and are often accompanied by venous circulation problems affecting the rectosigmoid and lower left limb. We believe that the epidural veins which depend on the azygous system are dilated in this condition, and restrict the intervertebral foramina. One

could reply that sciatica disturbs venous circulation, because the dysfunctional nerve root implies a general circulatory imbalance. For the differential diagnosis, I suggest that you perform the Lasègue test while inhibiting, with posterosuperior pressure, the rectosigmoid area. An increase of 40% in the elevation of the lower limb confirms an intestinal and perhaps vascular problem.

Right sciatica is more often of mechanical origin, usually due to abnormally high tension in the peritoneal attachments of the ileocecal junction. Test the psoas; if it is in spasm and retracted, a mechanical problem is more likely to be the cause. Use the Lasègue test by pushing the cecum posterosuperiorly and slightly medially. Again, a significant increase (more than 30%) in motion implicates the intestine.

#### Lower limbs

In nearly all descriptions of intestinal pathologies (we have only covered a small part), joint pain of the lower limbs is mentioned. This connection could be explained by abnormal mechanical stimulation of the femoral nerve, or by lesional chains (see Chapter 1) of the fasciae which extends in a continuous fashion between the colon, cecum, sacroiliac area, psoas muscle, iliotibial tract, and lower limbs. Chronic colon problems are often accompanied by numbness in the thighs, which varies in intensity depending on colonic rhythm and discomfort.

Think carefully when you ask questions and take histories. Some patients are preoccupied by their intestinal symptoms and overlook others, which often include ulcers, kidney dysfunctions, or (in the present context) joint pain.

Joint problems are of two types: reflex and mechanical. In the reflex type, abnormal stimulation of the nerves causes spasms and irritation of the synovial membrane or knee capsule (which is innervated by the anteromedial branch of the obturator and saphenous nerves). Normal circulation and nutrition of the knee cartilages via surrounding tissues can be disrupted, and the capsule may be painful. In the mechanical type, an imbalance of fascial tensions causes the muscles to contract in an abnormal manner, leading to articular restriction and eventually arthritis or other degenerative conditions.

The left lower limb has a close relationship with the rectosigmoid, particularly in terms of venous circulation. This limb is often affected when there are hemorrhoids and you will notice that varicose veins are often found mostly on the left. This is due to the influence of the intestine and urogenital system on the venous system of the left lower limb. With the urogenital system, restrictions of the cervix also occur mostly on the left. The cervix comes to lie flat against and fixed to the rectum. Add to this the resultant rectosigmoid type of constipation and the result is a double rectal compression which is detrimental to venous circulation of the pelvis and lower limb.

#### Feet

When you examine the feet of patients with colon problems, you will be surprised to find that a lot of them have hallux valgus (bunion) at one or both big toes. This can also be explained by the musculofascial lesional chains.

#### Glenohumeral articulation

In the upper limbs, one finds occasional glenohumeral periarthritis associated with intestinal problems, but less commonly than with disorders of the liver, stomach, or kidneys. This symptom is usually related to problems of the flexures and is variably painful depending upon the degree of colonic irritation. Apply the glenohumeral articulation test (Chapter 1) to confirm

intestinal participation; push the flexures posterosuperiorly and medially. The Adson-Wright and arterial pressure tests are rarely significant in this situation.

#### Treatment

The purpose of manipulation of the intestines is to free sclerosed, fibrosed, and spasmodic areas, and to normalize the pressures of gases, blood, and other fluids. Although lacking any objective laboratory or imaging evidence, our clinical experience leads us to believe that we can influence intestinal metabolism and immune response. The best strategy in local treatment is to concentrate on intestinal attachments, remove fibroses, and increase elasticity. The most reflexogenic zones are the diaphragmatic attachments, mesenteric root, duodenojejunal flexure, ileocecal junction, sigmoid mesocolon, and Toldt's fascia.

#### HEPATIC AND SPLENIC FLEXURES

These flexures must be mobilized in all three planes to ensure the discovery of all possible restrictions.

#### Frontal plane

Place yourself behind the patient, who is seated with legs hanging down, hands resting against his thighs. For the hepatic flexure (*Illustration 8-2*), place your fingers under the ribs laterally on the right with subhepatic pressure, and move them first posterosuperiorly and medially, then anterosuperiorly and medially. Repeat this process rhythmically. For the splenic flexure, place the fingers under the rib cage laterally on the left, and carry out the same technique. We advise using recoil at the beginning of any session where the flexures are being treated; this will facilitate other techniques. Recoil

is particularly effective in treating muscular structures such as the colon.

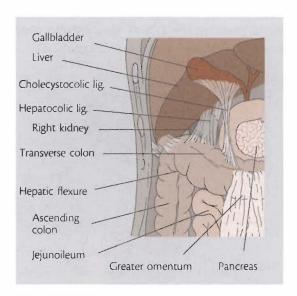

ILLUSTRATION 8-2
Hepatic Flexure (after Testut)

Alternatively, again with the patient in the seated position, fix the hepatic flexure well under your fingers, bringing it as superiorly as possible in order to exert longitudinal traction on the ascending colon (*Illustration 8-3*). Then bring the patient into backward bending to increase stretching. In the case of a restriction of the hepatic flexure, the patient feels the restricted zones well; ask him to describe them to help you fine-tune your techniques. Recoil, releasing your hands when the longitudinal tension of the colon is at its maximum, is also very effective.

For a variation in the lateral decubitus position, the patient rests on the side opposite of that you intend to manipulate. As with the liver and stomach, you should apply the pads of the fingers of both hands subcostally, but in this case the thumbs remain back against the diaphragmatic attachments of the flexures. Push the ribs toward the umbilicus with a clockwise (on the right) or counterclockwise (on the left) motion, then either let them come back passively,

or bring the costal margin toward you. This technique can also be performed by stretching the arm with one hand, and, with the other, pushing the ribs to concentrate your stretching action on the diaphragm.

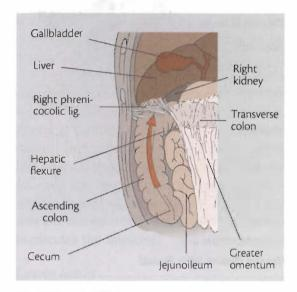

ILLUSTRATION 8-3
Stretching of the Hepatic Flexure: Relationships

### Sagittal plane

The patient is again in the lateral decubitus position. Place one hand on the posterior rib

cage and the other just below, on the anterior costal margin. Both hands work together to bring the inferior aspect of the restricted flexure anteriorly and the superior aspect posteriorly (*Illustration 8-4*). For treatment of the flexures, you focus more on the vertical (superior) motion; for the liver, you use more rotation. After five or six movements, carry out recoil by releasing both hands after they have gone as far as possible.

For a variation in the seated position, the patient has both hands behind the neck. With one hand you fix the flexure posterosuperiorly against the diaphragm. With the other, bring the patient against you with backward bending via the elbows.

#### Transverse plane

The patient assumes the lateral decubitus position. Apply pressure with both hands on the appropriate costal segment, both thumbs pointing posteriorly. Push the ribs toward the xiphoid process and let them return passively. For lateral compression, put the patient in the seated position, sit beside him (opposite the side to be treated), and compress the inferior hemithorax against yourself. Release it either passively or with recoil.

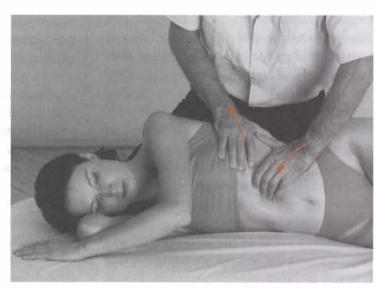

Direct Manipulation of the Splenic Flexure (Lateral Decubitus Position)

#### **TOLDT'S FASCIA**

As previously observed, the colon can fix itself on Toldt's fascia while maintaining apparently normal superficial mobility. Such a restriction is pathogenic because it irritates the posterior parietal peritoneum and renal fascia. After locating the restriction, put both thumbs on the inferolateral part of the colon, and the fingers around the colon. Push the colon toward the midline, then release it. Use recoil prior to this treatment; this will eliminate any secondary restrictions and allow you to concentrate on the points of adhesion. This technique can be performed in the seated or lateral decubitus position.

## DUODENOJEJUNAL FLEXURE AND MESENTERIC ROOT

This area (*Illustration 8-5*) is highly reflexogenic and has a significant influence on the circulatory and muscular systems of the intestine. It should be manipulated from the ends inward. The duodenojejunal flexure is symmetrically opposite the sphincter of Oddi.

With the patient in the left lateral decubitus position, place your thumbs on the medial part of the flexure to the left of the umbilicus. To reach it you must pass by the peritoneum, greater omentum, small intestine, and stomach. Manipulation takes place in an oblique superolateral direction to the left. The flexure can be brought back with the fingers, but often returns to its initial position by itself. Be sure to check the rotation of the flexure at the conclusion of this technique (which may cause it to close), and perform induction if necessary.

For the mesenteric root, place the fingers between the duodenojejunal flexure and cecum. Move them in the direction of the posterior parietal peritoneum. To reach

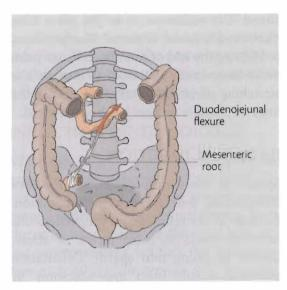

ILLUSTRATION 8-5

Mesenteric Root and Duodenojejunal Flexure

it, you go by the anterior parietal peritoneum, greater omentum, and loops of the small intestine. The mesenteric root should appear as a cord-like structure, which you then stretch superiorly and to the right in a direction perpendicular to its own axis. Pain on recoil often indicates an adhesion caused by infection or mechanical factors. With intestinal prolapse, the mesenteric root is sensitive and taut. Manipulate it five or six times until there is a release. Then go in less deeply and continue so that you also release the mesentery of the small intestine itself.

It goes without saying that with all these manipulations you can use recoil, but it is not enough to simply free the adhesions. Recoil is applied to the mesenteric root in a manner similar to plucking a guitar string. Put your fingers over the middle of the root, stretch it (usually toward the head), and release. Finish these techniques by combined pressure, rotation, and induction of the flexure in order to eliminate any spasm and to obtain a general reflex effect.

Finally, place the patient in the supine position and use the pressure/rotation technique which is applicable to all sphincter

zones. The technique is at the same time direct and induced (*Visceral Manipulation*, p. 154). At the end of rotation, let your palm move transversely to the left to increase the stretching effect. Recoil takes place when the limit of possible motion has been reached.

#### **ILEOCECAL JUNCTION**

Spasms or orientation problems of this area (Illustration 8-6) are extremely common. Because of its reflexogenic properties, this junction reacts to most forms of stress, usually by going into spasm. Orientation problems result from appendectomy or imbalance of adjacent peritoneal tensions. The imbalance creates a mechanical conflict which interferes with the passage of chyme, and may explain the numerous inflammations which appear here. In order to free the ileocecal junction effectively, you must work on its posterolateral, medial, and inferior attachments. The superior ones are treated via manipulation of the colon (see above).

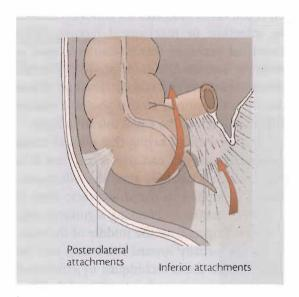

ILLUSTRATION 8-6
Ileocecal Junction (after Testut)

The cecum is fixed to the parietal peritoneum by ligaments or a mesentery. To treat

these **posterolateral attachments**, move your fingers medially between the lateral cecum and medial wall of the ilium until you reach the restricted area. Bring the cecum in the direction of the umbilicus and let it come back again. The cecum often appears to be superficially free while still restricted at a deeper level. Failure to free a restricted cecum can render the remainder of your treatment useless.

The **medial attachments** are almost always sensitive to palpation. Place your fingers on the medial posteroinferior cecum, below the mesenteric root, and then on the medial posterosuperior part above the root. Stretch the ileocecal junction toward the right ASIS, then perpendicularly to the midline, and finally toward the tip of R12.

For the **inferior attachments**, gather up the cecum at its lowest part (lower in women) by going underneath the transverse plane passing through the **su**perior end of the iliac bones. Be very careful not to irritate the right ovary. The approach should not be painful. Mobilize the cecum in a posterosuperior direction.

A combined technique is the most effective for releasing restrictions of the inferior cecum. Have the patient assume the knee/elbow position. Stand to his right, facing his feet. Reach around, grasp the inferior part of the cecum between the fingers and thumb of your right hand, and pull it anterosuperiorly. While maintaining this pressure, stretch the posterior attachments by extending and abducting the right leg. Repeat this smoothly and rhythmically until you feel a release.

With uncomplicated cases of constipation, we often focus on treating the pylorus and ileocecal valve. Once these are moving well (demonstrated by a clockwise rotation on local listening), the entire intestinal tract has essentially good function, and the constipation usually resolves.

We suggest that you finish treatment of the cecum with induction. This is a bit

complex as the superior and inferior parts of the cecum have different motilities. The inferior cecum has a "see-saw" or "blotting paper" anterior/posterior rotation in the sagittal plane (on a transverse axis), while the superior cecum has the same motility as the ascending colon, i.e., a right/left rotation in the transverse plane (on a vertical axis). We perform induction of the cecum in two stages: first the inferior part, and then, only after it has released, the superior part.

#### SIGMOID MESOCOLON

The technique for this peritoneal attachment (Illustration 8-7) was previously introduced (Visceral Manipulation, p. 130), and I shall now complete it. Place your fingers between the left ASIS and sigmoid colon, going as far back as possible to reach the zone of peritoneal insertion. Maintain posterior pressure while moving toward the umbilicus, and then release the pressure. Repeat this process rhythmically. Next, carry out the same technique going from the pubic symphysis above the bladder. To eliminate colonic spasms, perform a recoil technique once or

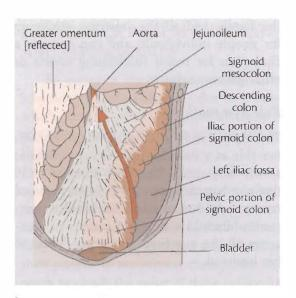

**ILLUSTRATION 8-7**Sigmoid Mesocolon: Direct Stretching

twice at the beginning of treatment; this will quickly release superficial and compensatory tensions. Then relax the posterior pressure so that you mobilize the actual mesocolon rather than its zone of insertion.

#### INDUCTION OF IEIUNOILEUM

With the patient in the supine position, knees bent, place the palm of one hand, facing inferomedially, between the left costal margin and the duodenojejunal flexure. Place the other hand medial to the cecal area facing superomedially (so that the two palms face each other) (Illustration 8-8). Have the hands slide toward each other while picking up the small intestine and the greater omentum. At the end of the movement, it is as if you wanted to lift up the intestinal-omental mass slightly to carry out an induction. This often brings the intestine into anterior rotation-traction. Then you repeat the treatment, but this time place one palm inside the left ASIS and the other below the right ribs, medial to the ascending colon. The lower palm moves superomedially, while the upper palm moves inferomedially.

#### TREATMENT STRATEGY

Manipulate (in this order) the duodenojejunal flexure and ileocecal junction, flexures, mesenteric root, root of the sigmoid mesocolon, and local fixed zones of the colon. While this is somewhat inconsistent with our general guidelines for treating sphincterlike structures (see Chapter 1, "Reflexogenic Zones"), it has in our experience been the most effective strategy.

For a problem of the transverse colon, perform joint manipulation of both flexures. If the junctions of the jejunoileum and colon are difficult to release, release other highly reflexogenic zones (such as the sphincter of Oddi, the gallbladder, or the cardia) and try again.

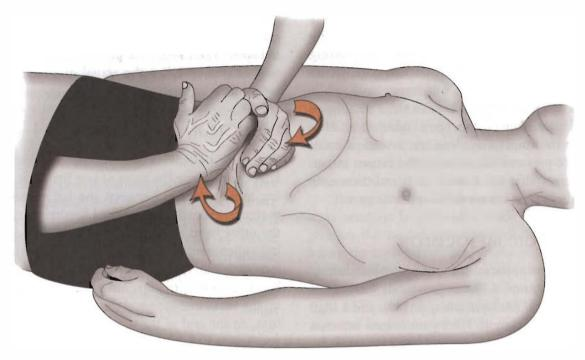

ILLUSTRATION 8-8
Induction of the Small Intestine

# Emotional Relations of the Intestines

### **Femininity**

In contrast to the stomach, which is the organ of masculinity, the intestine is the organ of femininity and feminine potential (and even men are capable of having a feminine aspect to their personality). Statistics show that colon disorders affect women much more than men.

#### Protection

This is a true paradox: the "intestinal" woman has a great need for protection, even though she is often the one protecting others. This is an unconscious mechanism, probably due to the fact that the intestine acts according to the motto: "Freely give, freely you will receive."

### Role in the family

The fact that the woman is the protector gives her a central place in the family. Everything revolves around her. She manages the family and all the relatives, sticks up for people individually, and can become a champion for major fundraising efforts or other generous causes.

#### Role as a mother

This type of woman so totally identifies with her role as a mother that her own husband slowly but surely becomes another child that she has to protect. When the husband comes for a consultation, she often accompanies him and it is her, of course, who answers all the questions that you address to her husband.

### Hypochondria

This person often has problems because she

has to let people know that they should pay attention to her. Her living is ruled by the diseases she believes to have and that she projects also onto her children. The reasons she or someone from her family come to consult you are constipation, or, less often, diarrhea, headaches, back aches, fear of cancer, etc. She is very attached to all those who deal with her: doctor, hairdresser, dentist. If you refer her to another medical professional, she will always come back to you.

#### Stability

This person has a great need for emotional and geographic stability. Every time she moves or travels, she becomes constipated because she has lost her reference points. She needs to know where she is in relation to her "den" and so she does *not* like to travel.

#### Generosity and need for justice

This person is very generous and not only for selfish reasons. In fact, as long as the little world around her is happy, she is happy. She has a great abhorrence for injustice and can expend enormous energies in her quest to help others get their due.

## LOWER BACK PAIN IN CHILDREN AND ADOLESCENTS

Be aware of these pains in children or adolescents. Unless they are due to trauma, which directly affects the osteoarticular or myofascial system, they are not usually due to osteoarticular problems.

When you see a child or adolescent in your practice for trauma treatment, always take their blood pressure in both arms and ask them about the color of their urine. If they are not able to give you an answer, ask their parents to accompany them to the restroom to check the color. If there is blood in the urine, the kidney has been affected, i.e., there were microfractures of the kidney, and

the person has to go for a more extensive medical check-up.

Blood pressure difference in both arms (anisotension) also points to renal trauma.

Final advice: Check for muscular atrophy. If present, do not do any manipulation before the person had X-rays. Patients with muscular atrophy will not show up often in your practice (I saw three cases in 30 years of practice) but the associated pathologies are serious.

### Recommendations

Treatment of the colon, particularly of its flexures, will obviously affect the liver, stomach, and diaphragm. Problems of the ascending and/or descending colons should make you look carefully for a possible relationship with the kidneys. The cecum is linked to the right ovary and right lower limb. The rectosigmoid has connections with the uterus and cervix in women, or the prostate gland in men. Consider its influence on the circulation of the left lower limb.

When treating the intestines, always free the large muscles (e.g., psoas, internal obturator) which insert into the abdomen. Stretching these will often release deeper zones of adhesion.

I must emphasize again the frequency of rectosigmoid cancers. Osteopaths can play an important role in the detection of such tumors because sacrococcygeal and urogenital manipulations involve frequent rectal palpation. You should be able to recognize abnormalities, and appropriately follow up "red flag" symptoms such as abdominal pain with modification of the stools or patterns of defecation, traces of blood in the stools, weight loss, or a vegetating or hardened mass felt on rectal exam.

The intestine is the organ which reflects most visibly the psychological tensions of the patient. It contains 100 million neurons,

#### CHAPTER 8 / THE IEIUNOILEUM AND COLON

which give it an enormous sensitivity. This is truly an organ made for somatization. Its frequent spasms restrict the lumbar vertebrae; however, these must not be manipulated because of the risk of creating a worse problem. For example, if there are restric-

tions of the lumbar paravertebral musculature due to a problem of the colon and you manipulate the lumbar vertebrae directly, you will remove a compensation created by the body. This can result in development of a more severe symptom, e.g., sciatica.



## **CHAPTER 9**

## The Kidneys

#### CHAPTER CONTENTS

```
Physiology and Anatomy ... 175
Pathology ... 177
    Renal Ptosis ... 177
         Causes and relationships ... 177
         Degrees of ptosis ... 179
         Pregnancy and childbirth ... 180
         Right vs. left kidney ... 180
         Symptoms ... 181
    Other Disorders ... 182
         Renal insufficiency ... 182
         Glomerulonephritis ... 183
         Chronic pyelonephritis --- 184
         Kidney stones · · · 184
    Low Back Pain · · · 184
         Low back pain in children and adolescents ... 185
    Associated Pathologies and Symptoms ... 185
Diagnosis ... 186
    Palpation ••• 186
    Listening ... 187
    Differential Diagnosis ... 187
```

## CHAPTER 9 / CONTENTS

Diagnostic Manipulation 188
Associated Skeletal Restrictions 189
Blood Pressure ··· 189
Digestive Symptoms 190
Treatment 190
Recoil · · · 190
Combined Direct Technique 191
General Release Technique 191
Posterior Approach 192
Viscoelastic Treatment of the Kidneys 192
First techinque · · · 192
Second technique 193
Interaction Between the Kidneys 196
Ureteral Calculi · · · 196
Treatment Strategy · · · 197
Emotional Relationships of the Kidneys 197
Left kidney · · · 197
Genetic link · · · 197
Imparting of life 197
Sexuality ··· 197
Deep energy · · · 198
Violence · · · 198
Dominance · · · 198
Right kidney ··· 198
Supporting a weakened liver · · · 198
Lack of personal identity 198
Conflict with the mother 198
Fear 198
Recommendations ··· 199
Advice to the Patient 199
Closing Remarks 199

## 9 / The Kidneys

THE KIDNEYS ARE of particular importance in visceral manipulation. Renal disorders typically have wide repercussions. Being retroperitoneal, these organs are difficult to reach; their treatment therefore requires a high degree of skill. I tell my students, "Before you work on the kidneys, you had better really be *ready* to work on them."

In a healthy subject, the kidney is very difficult to feel and differentiate from surrounding structures. With practice, one learns to recognize its smooth anterior aspect. Osteopathic students often think they are palpating a kidney when they are actually around the level of the duodenum where, by pushing against the mass of viscera and peritoneal attachments, they create a "kidney" themselves. Fortunately, a kidney which requires treatment is comparatively easy to palpate because it often slides anteroinferiorly. Manipulation of the kidney nonetheless demands great manual precision.

## Physiology and Anatomy

There are no fixed attachments of the kidney holding it in place (Visceral Manipulation, p. 140); it depends in a unique fashion upon its environment. The renal artery and vein cannot serve as an attachment

because of their flexibility, and the angle they make with the inferior vena cava and abdominal aorta. The right and left kidneys are supported to some extent by diaphragmatic attraction, which presses them superiorly against the liver and colon, respectively (*Illustration 9-1*). The right kidney is fixed somewhat by the hepatic flexure, and the left kidney to a greater extent by the splenic flexure. This renal/colonic relationship is of pathological significance, as we shall see below.

The medial edges of the kidneys are separated by 10-12cm at the bottom and 6-7cm at the top, which renders their oblique axis to be directed downward and laterally. The right kidney is 3.5cm, and the left 5cm, from the iliac crest on either side. The right and left renal fasciae are connected, providing a mechanism for shared mechanical pathologies (Illustration 9-2).

The fascia of each kidney is divided into an anterior and posterior lamina, or layer (Visceral Manipulation, p. 138). Since these two laminae are not continuous at the inferior pole of the kidney (Illustration 9-3), there is a potential route for the kidney to slide downward. The anterior lamina is reinforced by Toldt's fascia where there is contact with the colon. The two laminae (which

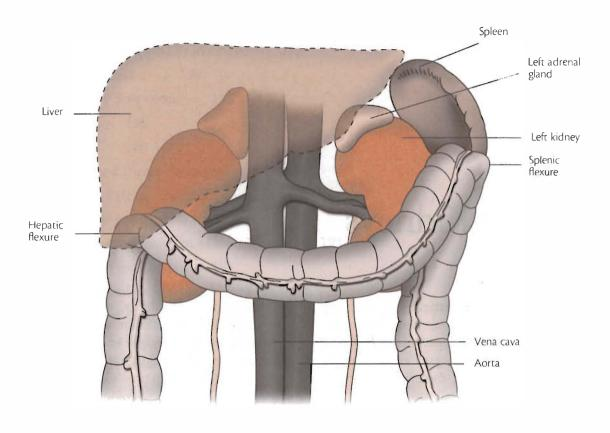

ILLUSTRATION 9-1
Relationship between the Kidneys and the Colon

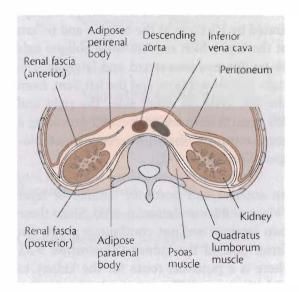

ILLUSTRATION 9-2
Relationships of the Kidneys (Transverse Section)

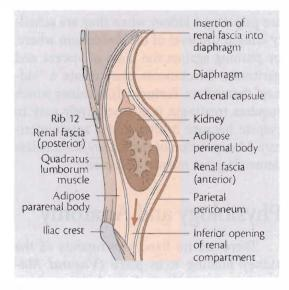

ILLUSTRATION 9-3
Kidney: Sagittal Section (after Testut)

become fused above the adrenal gland) merge with the inferior surface of the diaphragm near the hiatus. Between R11 and R12, the kidneys are directly in contact with the pleural cul-de-sac. Remember that R12, depending on its length, has an extrapleural lateral third.

Between the posterior lamina and the aponeurosis of the quadratus lumborum muscle are found the twelfth intercostal, iliohypogastric, ilioinguinal, lateral femoral cutaneous, genitofemoral, and (lower down) femoral nerves. The distributions and functions of these nerves are significant in the diagnosis of renal restrictions.

Few people are aware of the magnitude of renal metabolic activity:

- each kidney contains about one million functional units called nephrons
- about 1,700 liters of blood (20-25% of total cardiac output) are sent to the kidneys via the renal artery every 24 hours
- from this, 170 liters of filtrate (devoid of cells and proteins) enter the renal parenchyma
- of this, about 99% is reabsorbed into the bloodstream, and the remaining 1-2 liters are eliminated from the body as urine.

## **Pathology**

#### **RENAL PTOSIS**

The primary mechanical pathology of the kidneys is ptosis (or prolapse). This condition is particularly frequent in women. The female renal compartment is not as deep and thus there is more mobility of the kidney with inhalation. Our estimate is that 25% of women over 50 years of age have a renal ptosis, usually on the right. Paradoxically, some kidneys that have descended as far as the pelvis present fewer symptoms than

kidneys which have undergone less drastic ptosis. This phenomenon is comparable to subluxation of a bone; most connections are broken and therefore little information can be transmitted and manifested symptomatically.

#### Causes and relationships

Ptosed or fixed kidneys which have lost their mobility and motility are found more commonly on the right. The cecum and ascending colon are often causative factors. Following appendectomy, a very common operation, the cecum (which is normally fairly mobile) adheres to the parietal peritoneum laterally and posteriorly. The ileocecal junction, which sometimes loses its axis. is likewise restricted. The ascending colon loses its longitudinal mobility, and tension increases along its axis. Immobilized at its lower end, the ascending colon pulls on its upper end, drawing the hepatic flexure downward. As noted above, the anterior lamina of the renal fascia is closely linked to Toldt's fascia, and the right kidney is thus drawn downward as well. Initially, it only loses part of its mobility and motility. However, if this situation continues untreated for several years, significant ptosis inevitably results.

To illustrate the interdependence of the kidney and the cecum, take the example of chronic ileitis. The inflammation of the ileocecal region can cause hydronephrosis (abnormal accumulation of urine) in the right renal pelvis, with injury to the right ureter. To a lesser degree, minor irritation of the cecum can affect the kidney and its surrounding tissues.

The right kidney contacts the inferior surface of the liver, on which it leaves an impression. The liver, for support and mobility, depends on diaphragmatic attraction which, in turn, requires proper pleural elasticity. With various pulmonary disorders, the elas-

tic properties of the lung and pleurae diminish, the diaphragm loses its normal tonus, the liver increases in volume, and the force of intracavitary pressure (*Visceral Manipulatiom*, p. 15) is reduced. The kidney is thus pushed from above by the liver and drawn from below by the cecum.

The female uterus is often retroverted. with the cervix found posteroinferiorly. The consequences of a hysterectomy are similar but more dramatic: the small intestine and some part of the colon (at least the cecum) move down to take the place of the uterus. Both of these conditions enable the mass of intestines and omenta to migrate downward. Not only does this lead to a direct downward attraction of the kidneys, but, as the greater omentum is attached to the transverse mesocolon which is connected in turn to the hepatic flexure, there is pressure placed on the liver which can be transmitted to the kidneys. This is a case of renal ptosis with a colonic origin.

The left kidney, linked to the right kidney by the renal fascia, is dependent on it. However, it does not prolapse as easily. It first loses its motility, then part of its mobility, over several years. It may slide downward, but usually not very far. The lower frequency of left renal ptoses may also be due to the presence of the spleen, which is smaller and therefore less likely to weigh on the kidney than the liver. In addition, scarring or other restrictions of the descending colon are rare. At the same time, the left kidney is one of the organs most often affected by traumas to the rib cage. This is probably due to the fact that the collision forces are transmitted via the great axis of the heart. It is interesting to note that left renal restrictions that do not seem particularly impressive are more poorly tolerated than comparable right renal restrictions.

Other potential causes of ptosis include:

- rapid weight loss (i.e., loss of pararenal adipose tissue)
- nervous depressions and other factors affecting basic tonus (illnesses, medicines, etc.)
- sedentary lifestyle or adverse working conditions (e.g., sitting or standing all day)
- excessive time spent traveling (e.g., in planes or cars)
- surgical intervention, with resulting abdominal atonia and scarring
- urinary infections and kidney stones, which may produce ptosis by a reflex mechanism
- colitis, because of its associated intestinal spasms, can disturb renal mobility and motility; this is often the cause of unexpected treatment failures
- intrauterine devices affect mostly left renal motility (a clinical observation without a proposed mechanism)
- trauma (e.g., chronic coughing, strong vibrations)
- certain congenital factors involving the shape of the renal compartment or unfavorable anatomical relationships (e.g., enlarged liver)
- direct traumas, particularly falls on the coccyx or ribs.

There is a strong clinical relationship between the coccyx and kidneys, although we have no satisfactory theories as to the mechanism involved. The reverse is also observed: renal manipulation, particularly on the left, can free restrictions of the coccyx. Regardless of the etiology of renal ptosis or even which kidney is involved, always treat rib restrictions first before trying to mobilize the kidneys.

Before moving downward, the kidney will get restricted and lose its motility and

mobility, while its normal anatomical relationships are still in place. This is mostly due to intestinal problems, and the patient will have a sense of heaviness in the abdomen, which he will attribute to digestive problems.

## Degrees of ptosis

Renal ptoses can be classified into three degrees of severity. These degrees correspond to the actual anatomical course of the kidney (*Illustration 9-4*).

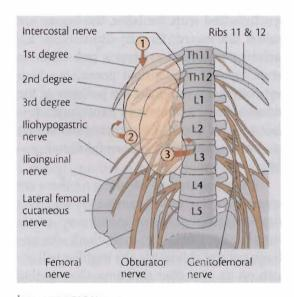

ILLUSTRATION 9-4
Renal Ptosis: Three Degrees

First degree: The kidney, under various mechanical influences, begins a slight downward migration. At this point it should actually be called a restriction, as the kidney has more lost mobility than moved. In the process, it irritates the twelfth intercostal nerve which is between the pararenal body (the layer of adipose tissue partially surrounding the kidney), the aponeurosis of the quadratus lumborum, and the posterior lamina. The patient feels subcostal discomfort and, during the consultation, often puts his hands on the lower ribs to both explain the problem and get temporary relief. Some-

times there is sharp pain in the lower ribs, radiating toward the umbilicus. The patient cannot breathe deeply, and coughing and sneezing are very uncomfortable. The patient may come for consultation after pulmonary X-rays, the symptoms having been mistakenly attributed to a pleural problem. The hemidiaphragm over the kidney is spasmodic and less mobile, as demonstrated by a decrease in chest expansion and depth of respiration on that side.

Second degree: The kidney continues its migration along the "rail" of the psoas. Its inferior edge becomes more anterior and its external rotation is more obvious. It begins to irritate the ilioinguinal and iliohypogastric nerves and (more rarely) the lateral femoral cutaneous nerve, all of which pass close to the pararenal body. The nerves cross over the posterior side of the renal compartment, going obliquely downward and laterally. Considering the nerve distribution in this area, the migrating kidney may also irritate the femoral and obturator nerves. The patient complains of cutaneous hypersensitivity or lower abdominal pain, which can radiate toward the labia majora or ipsilateral scrotum, or even the lateral thighs if the lateral femoral cutaneous nerve is affected. The hyperesthesia may later give way to numbness. The results of conventional medical exams are typically negative, and the patient may be labeled as a hypochondriac. On intravenous pyelography (IVP), one can detect the external rotation of the kidney because the renal artery and vein are more visible. Tension on these vessels by this external rotation must, in our opinion, create vascular spasm. The external rotation can also stress and twist the ureter, often manifested as abdominal tension appearing about 15 minutes after drinking. We believe this can also be a factor in the development of kidney stones.

Third degree: The kidney becomes "subluxated" and loses all contiguity with

the liver or diaphragm. It begins to irritate the femoral nerve. The patient experiences hypersensitivity of the ipsilateral thigh, accompanied by pain from inflammation of the knee capsule; he may complain of knee pain with no history of trauma to the knee. The internal capsular pain increases when the knee is bent, so that kneeling or squatting positions are badly tolerated. X-ray of the knee reveals nothing, and there may be a mistaken diagnosis of arthritis.

The knee pain leads to a spasm of the psoas which tends to bring the lower leg into external rotation, with a change in its axis. Joint pain appearing in the ankle and foot becomes mechanical in nature, although visceral in origin. Initially, the articulations of the feet compensate for the mechanical imbalance and the patient may suffer repeated sprains. When the compensation by the feet is exhausted, the knee is forced to substitute, leading to sprains of the knee, which are much more debilitating (it is less common to recover completely from a knee sprain). You may also come across patients with pain radiating into the hip joint.

In third degree ptosis, the inferior pole is very low and anterior ("pelvic kidney") but the kidney is in internal rotation because it is not under the influence of the psoas. This internal rotation is better tolerated than external rotation, as it does not put so much stress on the large vessels or the ureter. Vascular spasms, when present, are usually less serious. As noted above, the third degree has fewer symptoms than the first or second, and motility may appear essentially normal, but it may make a person more susceptible to urinary infections and intestinal problems.

# Pregnancy and childbirth

As the fetus develops in the pregnant woman, it starts pressing on the kidney. This compression, in conjunction with the movement of the baby near the end of term as it tries to position itself head down, leads to low back pain. Low back pain at the beginning of a pregnancy is more likely due to mechanical tensions pulling at the cervix or uterus proper.

During childbirth, the volume of the abdominopelvic cavity is diminished quite abruptly. Terms and elasticity of muscles and ligaments are, in addition, altered by the effects of various hormones. If delivery is too fast, and accompanied by a heavyhanded obstetrical technique which is not synchronized with the labor, the organs are pulled downward. Certain ligamentous attachments, under too great a pressure, can even rupture. Abdominal pressure, which normally helps maintain the position of the kidneys, breaks down and contributes further to renal ptosis. Our impression is that too hasty a delivery is as harmful as too prolonged a labor.

When the kidneys of young mothers are tested, it is worrisome to note (as we have) a systematic absence of motility up to six months after childbirth. In mothers who undergo natural childbirth, the motility will return on its own after this time. Osteopathic treatment can expedite this process and may be necessary for mothers who had difficulties during labor. This decrease in renal motility is related to the loss of energy, decrease in libido, and depression often seen in new mothers.

# Right vs. left kidney

Clinical symptoms differ depending on which kidney is involved. The right kidney can be called the "digestive kidney." In the beginning, its migration is due to effects of the liver and ascending colon. Ptosis increases intestinal problems because of the reflex spasms and direct mechanical irritations it creates. The patient complains of cecal pain similar to that of appendicitis.

The left kidney could be called the "reproductive kidney." Its restriction or ptosis affects the digestive system comparatively little, apart from a spasm of the duodenojejunal flexure, which the patient perceives as stomach pain. However, it can produce irritation of reproductive organs such as the left ovary or left spermatic cord. Clinically, we have observed an association between sexual dysfunction and the left kidney. That is, left kidney problems affect sexual functions, and sexual problems (of various types) adversely affect function of the left kidney. The urogenital relationship is still obscure, but may involve the embryological development, the circulatory system, and the nervous system. Specifically, a decrease in the motility of the left kidney is often seen in patients with sexual dysfunction. Function of the left kidney also has a significant emotional component. Whenever there is a strong emotional or psychological shock, the motility of the left kidney decreases.

Renal problems may be associated with venous problems of the left testicle or left labium majus. The left ovarian (or testicular) vein opens into the left renal vein, whereas its counterpart on the right opens directly into the inferior vena cava. A renal ptosis on the left side (but not the right) can therefore put this vein at an abnormal angle with the renal vein, leading to restricted venous return accompanied by functional problems. For example, we have observed that it is more common for the cervix to be restricted on the left, and believe that this is related to the venous asymmetry. Other related problems (e.g., discomfort and localized pain) increase in women during the premenstrual period, and in men after sexual activity or defecation.

We have treated several cases of leftsided testicular varicose veins in which the simple act of mobilizing the kidney upward reduced the congestion and discoloration immediately (albeit temporarily). When the varicosities are not too severe, manipulation can have a curative effect. Similarly, there are reflux phenomena involving movement of blood between the ovarian (or testicular) vein and left renal vein, due to changes in venous pressure in this area during sexual activity. These are not caused by problems with renal mechanics, but the symptoms are similar.

### Symptoms

Renal ptosis can present with a variety of signs and symptoms. Some are nonspecific. For example, the patient has difficulty holding the arms up for more than a brief period because of the stretching of the fascial system, which affects the kidneys. As always, you should be observant. The patient characteristically is forward bent and holds his stomach and/or the lower ribs. When he coughs or sneezes, he flexes the ipsilateral thigh to counteract the increase in pressure.

When the kidney moves downward, it brings along only the proximal part of the ureter (which arises from the medial edge of the kidney). The rest of the ureter remains fixed to the parietal peritoneum by fibrous tissue. The elbow which is thus formed has an influence on urinary excretion and fluid dynamics. This resistance to flow may favor the development of kidney stones. In this situation, the longitudinal tension of the ureter is reduced, compromising its smooth muscle tone. Also, traction exerted on the peritoneum by the ptosed kidney contributes to the production of spasms of the intestine. This abnormally increased intestinal tonus can compress the ureter and also reverse urinary flow. In some instances, this will result in low back pain.

Many other signs have been mentioned already, but I would like to summarize selected ones here, with a few additions:

- sensation of discomfort and weight in the lower abdomen, often aggravated by inhalation or other abdominal efforts
- the intestinal phase of digestion is laborious and prolonged due to spasms caused by the kidney, producing a slight sick feeling which is aggravated by foods that place special demands on the intestines (cabbage, cucumbers, fatty foods, etc.)
- deep abdominal discomfort about 15 minutes after fluid intake, particularly if the patient drinks too much and too quickly
- narrow belts (which aggravate the mechanical restrictions) are poorly tolerated, whereas the patient may selectively prefer wide belts, especially with second degree ptosis
- accentuation of problems at the end of the day or after prolonged labor
- low back pain following a characteristic pattern: it is felt upon awakening, and improves within 10-30 minutes after standing up. In the late afternoon the pain returns and progresses until it is difficult to tolerate by evening. Within 10 minutes after going to bed the pain disappears. The early morning back pain can be explained by renal congestion during the night. During the day, the kidney performs a lot of movements, which assist in its function of elimination. However, during the night, it is only affected by some very small diaphragmatic movements.
- slight thigh and knee discomfort (more of a hypersensitivity or numbness than a true pain), increasing during the day
- sciatica originating from chronic contractions of the lumbar musculature, in combination with other factors. Sciatica secondary to renal problems is rarer on

- the left than the right and also more difficult to treat. The Lasègue test can be used to confirm involvement of the kidney.
- systolic arterial pressure is often lower on the side of the ptosed kidney, even if the patient is hypertensive. When you find an elevated systolic pressure in a hypertensive patient, freeing the kidney can sometimes decrease this pressure.

### **OTHER DISORDERS**

Although ptoses are common and worthy of attention, we must remember that many other diseases of the kidney do exist. In this section, I will briefly describe a number of less-common renal disorders which present a variety of symptoms and etiologies.

## Renal insufficiency

Acute: Acute renal insufficiency applies to cases of markedly decreased urinary output secondary to injury of the renal parenchyma. Renal blood flow can fall by as much as half its normal value. Possible causes include:

- tubular necrosis following a trauma or severe illness, in association with shock or intense renal vasoconstriction, all of which lead to decreased perfusion of the kidneys
- hemolysis and hypotension following surgical intervention
- injury with severe muscle damage leading to large release of myoglobin (which is nephrotoxic), plus vasoconstriction and shock
- childbirth
- formation of casts which block the tubular lumens.

Clinical symptoms include anuria (no urination) or oliguria (scanty urination),

murky or blood-stained urine, nausea, prolonged drowsiness, muscular weakness, thirst, cardiovascular or pulmonary complications, septicemia (usually from *Staphylococcus*), anemia, and convulsions.

Differential diagnosis should consider obstruction of the ureters or bladder (which can also prevent urine formation), malignant growths, and idiopathic fibrosis around the ureters.

Chronic: This condition involves a reduction in functional renal tissue. There are fewer active nephrons, and these tend to undergo hypertrophy. Symptoms include increased urea excretion and initial polyuria (excessive urine production), diminishing gradually as renal insufficiency sets in. The patient drinks and excretes more water in order to eliminate the normal quantities of solutes, resulting in polyuria, polydipsia (excessive thirst), and nocturia (excessive urination at night). The latter phenomenon provokes sensations of intense thirst or hunger before or upon awakening, which can then turn into nausea and vomiting. To prevent this, advise the patient to drink after nocturnal urination.

Because of urinary excretion, vomiting, and diarrhea, the patient tends to lose sodium, resulting in signs such as dry mouth, loss of normal skin tone, tiredness, nausea, fainting, cramps, muscular fibrillation, and occasionally convulsions.

Other clinical symptoms of chronic renal insufficiency can be listed as follows:

- weakness, tiredness, insomnia, dyspnea, anorexia, headache
- persistent nausea, bad taste in the mouth, pallor, drowsiness, hiccoughs
- · itching of the limbs, retinopathy
- · hypertension, pulmonary edema
- digestive symptoms (inflammation of the parotid gland, ulcers of the buccal

- mucosa due to the presence of urea in the saliva, acidosis, dehydration)
- neuromuscular signs (nocturnal muscular cramps from lack of calcium)
- hematological signs (anemia resulting from hemolysis and reduced bone marrow function)
- cutaneous signs (olive-colored skin due to accumulation of pigments similar to carotene, dry skin, calcium deposits, itching)
- infectious complications.

## Glomerulonephritis

Acute: Glomerulonephritis is an inflammation of the kidneys in which the glomeruli are primarily affected. The acute form follows a group A beta-hemolytic streptococcal infection that usually manifests in the form of an acute pharyngitis. It may also follow other bacterial, viral, or parasitic infections such as bacterial endocarditis, sepsis, hepatitis, typhoid fever, mumps, measles, or mononucleosis. In the latter cases, the problem is usually milder than in the poststreptococcal variety. With this disorder, the kidnevs are of a normal or increased size, their surface is dotted with small hemorrhages. and the renal pyramids are congested. After recovery, the kidneys may be fibrosed and atrophied. Clinical symptoms include:

- · sore throat
- fever
- initial malaise followed by general fatigue and anorexia
- · scanty and dark urine
- · swelling of the ankles and eyelids
- · dyspnea, abdominal pain, nausea
- hypertension, headache, possible convulsions.

Chronic: Chronic glomerulonephritis is actually a collection of disorders which affect the glomerular capillaries and provoke cicatricial (scarring) modifications. The disease is more frequent in men under 40 years of age, and follows acute glomerulonephritis or simple latent infection. It can be present without symptoms for as long as 10 years. Possible symptoms include general fatigue, anemia, dyspnea, hypertension, oliguria, presence of proteins and red blood cells in the urine, normal-sized kidneys, renal insufficiency, and pulmonary edema. In renal artery stenosis, the kidney is smaller than normal; in renal artery thrombosis, it is bigger than normal.

## Chronic pyelonephritis

This chronic form of nephritis, affecting primarily the interstitial tissue, seems to result from recurrent bacterial infections. While some patients have anatomical urinary tract abnormalities (e.g., obstruction, or reflux from the bladder into the ureters), the urinary tract usually appears normal. The urine in the bladder is usually sterile, but when it is not, bacteria are able to travel from the bladder to the kidney via the column of urine which connects these two organs.

This disorder originates from pyelitis (inflammation of the renal pelvis) in children, a urinary infection during pregnancy, or, more rarely, an acute form of pyelonephritis. It may progress very slowly. Symptoms, which are highly variable and sometimes absent, include episodes of unexplained fever accompanied by low back pain, cloudy urine, albumin in the urine, general fatigue and listlessness, anorexia, and hypertension. The kidneys are often fibrous and of differing sizes.

# Kidney stones

Kidney stones (or renal lithiasis) are

manifested by extremely painful attacks which originate in the flank or back and radiate to the lower abdomen, genital organs, and/or medial thighs. Sometimes the pain resembles that of biliary colic, appendicitis, gastro-duodenal ulcer, or low back pain. Chronic dehydration and sedentary lifestyle are frequent causes. Hyperparathyroidism, excessive milk or vitamin D intake, or a highly alkaline diet (all tending to produce hypercalciuria, or excessive calcium in the urine) can also be involved. Less common symptoms are pain on urination and the presence of blood or albumin in the urine.

### LOW BACK PAIN

This is certainly the most common presenting symptom in our practice. The more patients we treat, the more we realize that low back pain hides a multitude of dysfunctions. We have seen at least twenty cases of low back pain due to renal problems in young people. In a typical case, the patient first reported sore throat which resolved with standard antibiotic therapy. Several weeks later, low back pain appeared, along with pain in the lower limbs (particularly the knees). Scanning, IVP, and biochemical examinations were negative. The patient was tired and arterial pressure was slightly elevated. Examination showed that the kidneys had lost their motility. Manipulation of the lumbar spine gave no results, but the problem resolved following visceral manipulation.

For these cases, spinal manipulation is not only unhelpful, but can exacerbate the problem by further irritating the affected structures. Induction of the kidneys and liver is sometimes helpful (we often send these patients to see a homeopath or acupuncturist). As mentioned, pyelonephritis or glomerulonephritis can evolve very gradually over a long period, with no symptoms for several years.

In female patients who seek treatment for low back pain, the actual problem sometimes turns out to be reflux from the bladder into the ureters. Also one should always check for muscular atrophy in patients with low back pain. If present, do not do any manipulation before the person has had appropriate imaging studies. It is rare to see patients with muscular atrophy (I have only seen three cases in 30 years of practice), but the associated pathologies are serious.

# Low back pain in children and adolescents

Pay attention to these problems in children or adolescents. They are not usually due to osteoarticular problems, unless there is a clear history of trauma affecting the musculoskeletal system, but are usually reflections of visceral problems. If the child is chronically fatigued, listless, tires easily, or is a late developer, the problem could be chronic pyelonephritis.

When you see a child or adolescent in your practice for the aftermath of trauma, always take their blood pressure in both arms (uneven blood pressure) and ask them about the color of their urine. A difference in blood pressure between the arms, or blood in the urine, can indicate renal trauma. Whenever there is any doubt, it is prudent to send these children for a more extensive medical check-up.

# ASSOCIATED PATHOLOGIES AND SYMPTOMS

Besides the primary renal disorders discussed above, I would like to mention a few related pathological considerations, and give an overview of symptoms which are of interest in the context of visceral manipulation.

Abnormalities of the renal pelvis in an overly mobile kidney provoke hydronephrosis because of a partial (and sometimes in-

termittent) obstruction of the ureter. Thus, ptosis of a mobile kidney inevitably brings about problems of urinary circulation. The pain of hydronephrosis is aggravated by exercise and increased fluid intake, and is alleviated by the supine position. Interestingly, the same is true of a ptosis.

Among the symptoms of a polycystic kidney is posteroinferior abdominal pain, caused by the weight of the kidney pulling on its vascular and nervous attachments and on adjacent structures. This pain increases with exercise and decreases with rest. Again, these signs remind us of a ptosis. Do not hesitate to send your patient for outside consultation if you are less than totally confident in your diagnosis.

Following are some common symptoms which often reflect minor renal dysfunction and respond well to visceral manipulation. Always check renal mobility and motility if any of these signs are present:

- intense early morning or late night thirst, sometimes enough to wake the patient
- hunger on arising, sometimes giving way to nausea or malaise
- low back pain on awakening, improving soon after standing up
- exaggerated reflexes, muscular weakness, intermittent tetany
- · darkened or cloudy urine
- intense itching, particularly of the lower limbs
- gingivitis, chronic aphthous ulcers, minor infections of the oral cavity
- · fatigue or lethargy
- · indigestion with slow transit
- variations in blood pressure
- low back and abdominal discomfort during the day
- · flaky, dehydrated skin.

# Diagnosis

As usual, simple observation can provide significant diagnostic clues. A patient with renal restrictions will tend to forward bend and sidebend toward the side of the restriction. With one hand, he holds the posterolateral trunk or lower abdomen. He is uncomfortable standing still. The legs are taut and he often flexes the ipsilateral thigh.

### **PALPATION**

Palpation of a kidney is not easy. As mentioned at the beginning of the chapter, students and inexperienced practitioners often believe they are touching the inferior pole of a kidney when they are actually collecting and shaping a portion of the intestinal mass, or feeling the bend between the descending and inferior duodenum. Fortunately for our purposes, a ptosed kidney is easier to reach than a non-ptosed one because it has moved anteriorly. Your approach should be gentle to avoid creating intestinal contractions which could disrupt your techniques and cause discomfort for the patient.

To palpate the right kidney, with the patient in the supine position, place your-

self on her right and look for the ascending colon. Surround it with your thumbs on its lateral edge and with your fingers on its medial edge. Next, move medially by placing both thumbs on the medial edge of the ascending colon and the fingers on the lateral edge of the descending duodenum (Illustration 9-5). If you are successful, the kidney will be felt deeply between the thumbs and fingers. Place the hypothenar eminence in the gap between the duodenum and colon, and push it in deeply. If the kidney is in a normal position, you should be able to feel its anterior surface (which is smooth and bulging), without feeling the inferior edge. The impression is like feeling a bar of soap.

If the kidney is ptosed, you will be able to reach the inferior pole by moving your pressure inferiorly. With a second degree ptosis, you will feel more of the anteromedial part of the kidney, because of its external rotation. With a very slender patient with poor muscle tone, you may be able to feel the inferior edge. On palpation of a third degree ptosis, instead of having the inferior edge under the heel of your hand, you will feel the upper part or even the superior edge, and the kidney will feel extremely mobile. Any time you find the inferior edge of

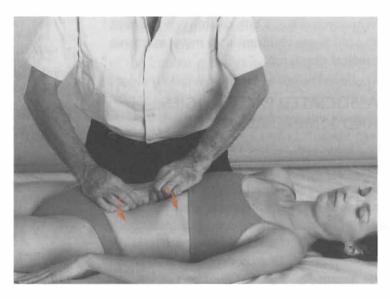

ILLUSTRATION 9-5
Palpation of the Right Kidney

the kidney under the line connecting the two ASISs, the kidney will be easy to palpate because it is so superficial.

The left kidney is found about 2cm higher than the right. To palpate it, start by finding the surface projection of the duodenojejunal flexure, which is symmetrically opposite that of the sphincter of Oddi. This flexure is a fixed point often used as a landmark in radiology. It is deep to the peritoneum, omentum, small intestine, and stomach, and appears as a round mass about the size of a quarter. Place the thenar or hypothenar eminence just inferior to this point and push it posteriorly as far as possible. Move your pressure inferiorly and you will feel the anterior left renal mass.

### LISTENING

On general listening, the patient first sidebends toward the side of the restricted kidney and, only afterward, rotates toward that side and forward bends. The degree of forward bending is usually related to the degree of ptosis. There are some cases where the patient moves into flexion and sidebending. Unfortunately, the kidney is a retroperitoneal organ and it is difficult to obtain precise diagnostic information by general listening.

Local listening enables you to differentiate the degree of ptosis, primarily by focusing on whether there is internal or external rotation. Place your hand over the surface projection of the kidney (usually with the heel of the hand at the level of the umbilicus). Press the hand slightly posteriorly and then concentrate on attracting the tissues into your palm (inhalation aids in this process). Absence of motion usually indicates that the kidney is either restricted or fixed, but can be normal. This "frozen" state is common in first degree ptoses. External rotation of your hand indicates second degree

ptosis. Internal rotation is most commonly due to third degree ptosis, but can also result from problems of the renal pelvis (e.g., kidney stones).

Listening to the motility of the kidney is accomplished by using less pressure, but extending the sense of touch through your hands. It permits you to differentiate between a "frozen" kidney and a normal kidney without restriction; in either case, there is no motion on local listening. A kidney without restriction will have normal motility, with good expir and inspir. A frozen kidney will not only have no motion on local listening, it will also have no motility. Our experience suggests that utilization of both local listening and listening for motility is essential for satisfactory diagnosis and formulation of treatment. Palpation for mobility alone cannot correctly evaluate the rotation of the kidney.

### **DIFFERENTIAL DIAGNOSIS**

With the patient in the supine position, legs bent, place the heel of your hand just below the umbilicus, middle finger on the midline (Illustration 9-6). With a renal problem (arrow 1), the palm is pulled laterally to the right or left (depending on the affected kidney), comes to a standstill, and then moves deeply posteriorly, before moving slightly superomedially. In the presence of renal ptosis, the palm moves initially away from the midline, then inferolaterally for a second degree, or inferomedially for a third degree ptosis. This is the best diagnostic means of differentiating the degree of ptosis.

For the **sphincter of Oddi**, the thenar eminence carries out a pronation rather than a transverse movement, moves obliquely upward on the right midclavicular-umbilical line, and stops two or three fingers' width

ILLUSTRATION 9-6 Local Differential Diagnosis: Left Side

1. Left kidney 2. Duodenojejunal flexure 3. Gastric fundus

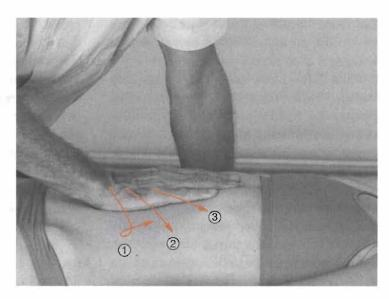

above the umbilicus. For the **descending duodenum**, the thenar eminence turns onto its radial edge, the thumb resting 2cm to the right of the umbilicus, on a line parallel to the midline. For the **pylorus**, the palm, which is attracted upward, situates itself two or three fingers' width below the xiphoid process, to the left or the right depending on the position of the pylorus. For the **gall-bladder and liver**, the palm flattens against the right costal margin, middle finger on the midclavicular-umbilical line.

For the **right ureter**, the hand turns onto its radial edge slightly to the right of the umbilicus, and moves inferiorly. In the case of a calculus, the radial edge of the thenar eminence moves posteriorly with a slight clockwise rotation. We suggest that you practice locating calculi which have already been found independently by scanning or IVP. For the **cecum**, the palm moves inferiorly and to the right.

The **duodenojejunal flexure** presents the most difficult differential diagnosis (arrow 2) because it is located directly in front of the left kidney and is often in spasm. For a dysfunction of this flexure, the hypothenar eminence slides superiorly and to the left. The palm pushes in with a slight

clockwise rotation, whereas for the kidney it moves more posteriorly and then superiorly. For the **gastric fundus** (arrow 3), the hand leaves the umbilical region and moves superiorly and to the left, toward the costal margin. For the **pancreas**, the middle finger leaves the midline and moves superiorly and to the left, creating a 30° angle with a transverse plane passing through the umbilicus.

### DIAGNOSTIC MANIPULATION

As shown previously for other organs, manipulation can be used to clarify the diagnosis. The aggravation technique for the right kidney is performed with the patient in the seated position and slightly kyphosed. Place your fingers below the right costal margin, flat under the liver and as far posteriorly as possible, and push the abdominal mass inferiorly. In the case of a ptosis, the patient will feel discomfort or posterior costal pain, sometimes with radiation toward the lower abdomen.

The corresponding relief technique consists of bringing the liver posterosuperiorly. However, this technique will be useless with a third degree ptosis because the loss of any renal connection with the liver and diaphragm prevents the lifting from having any effect.

Costal pressure can also be used as an aggravation technique. The patient sits with his hands behind the neck. With one hand, lift the elbows to put him into straight backward bending, and, with the other, apply direct anterior pressure on the posterior angle of R11. With a renal problem, the patient feels discomfort or pain in the lumbar or abdominal areas and holds his breath. However, a mechanical costovertebral restriction can give the same result.

You need to know if you are dealing with an injury to the actual renal parenchyma or the renal attachments. Palpation of a kidney can be sensitive, or even slightly uncomfortable, but should not be painful or produce a protective reflex. If it does, be wary as there can be a problem or you are using too much force. Perform a recoil technique by pushing the inferior pole of the kidney superiorly along the longitudinal renal axis as far as you can, and then release it quickly. Sensitivity to this technique indicates a problem with the ligamentary renal attachments.

# ASSOCIATED SKELETAL RESTRICTIONS

With first and second degree ptoses, there are restrictions at the level of T7 and T11 and their ribs. In third degree ptosis, there is no connection with the diaphragm and therefore no thoracic restrictions. With the first and second degrees, there may be restrictions of L1-L3 resulting from irritation of the psoas muscle and the iliohypogastric, ilioinguinal, and genitofemoral nerves, plus the effects of peritoneal stretching and stress on the arterial and venous vessels of the kidney.

There may be involvement of the knee because of its innervation by the femoral nerve (in reality it is the saphenous nerve, a deep branch of the femoral nerve), and the navicular, first cuneiforms, and fifth metatarsal bones because they are reflexogenic (i.e., trigger points). The lower limbs may also be involved in kidney disorders secondary to poor biomechanics or problems caused by contractions of the psoas muscle.

We have found it extremely helpful to work on the lower limbs every time we work on a kidney (or the cecum or sigmoid colon). Otherwise, the effect of treatment will be more temporary. Try putting one hand on the superior surface of the foot and perform local listening, following the palm until it comes to rest. If it moves, it usually goes toward either the tibia or fibula. Check to see if this restriction is related to a kidney problem, using the other hand to inhibit the kidney by pushing up on it slightly. If the leg restriction disappears, it is secondary to a kidney problem; if there is no change, it is a local phenomenon.

One may find glenohumeral periarthritis of renal origin. These are, however, much less frequent than periarthritis cases linked to hepatobiliary problems. On the right, this is more likely to be associated with abnormal tension of the fascial system, or, on the left, of reflex origin. Perform the glenohumeral articulation test (see Chapter 1) with one hand, and with the other perform a relief technique or utilize an inhibition point. Improvement of mobility confirms renal participation.

### **BLOOD PRESSURE**

In general, with mechanical renal injury, ipsilateral arterial pressure decreases. Confusingly, blood pressure tends to increase with problems of the parenchyma, but the side of the mechanically affected kidney will still have a relatively lower pressure. An additional complication occurs with hydrone-phrosis, where the kidney is ptosed but arterial pressure is raised.

The Adson-Wright test is often positive on the affected side with first and second degree ptosis. This test can be used to confirm renal disorders. It can also be performed before and after manipulation as a means of confirming your results.

### **DIGESTIVE SYMPTOMS**

With kidney dysfunctions, adjacent portions of the intestine are affected directly by mechanical irritation, and also indirectly by reflex mechanisms. The patient feels discomfort during the intestinal phase of digestion, in the late afternoon, and around 1-2 A.M. A "pseudo-digestive" sign is abdominal pain of renal origin which is exaggerated after drinking because the renal pelvises become distended.

# **Treatment**

Our goal in treatment is not simply to "pull up" the kidney, i.e., change its position. As always in visceral manipulation, we wish to improve motility and mobility. In Chapter 1, I described some dramatic increases in renal mobility achieved by Jacques Marie Michallet with manipulation (see Appendix I). Nevertheless, we have altered the position of the kidney in some cases. Unfortunately, we cannot use ultrasound to document a ptosis, unless it is very severe. Another goal is to release any surrounding visceral restrictions or fibrotic attachments. By this means, vascular and urinary circulation are improved.

Before manipulating a restricted kidney, perform stretching techniques to release adhesions of the posterior lamina (part of the renal fascia) on the quadratus lumborum, or of the anterior lamina on the psoas muscle. This will save you a lot of time. Besides, these muscles are often in spasm due to mechanical irritation of their nerves.

### RECOIL

Recoil techniques are used primarily to treat "frozen" kidneys, i.e., kidneys which seem to have no mobility and do not respond to the usual direct techniques (*Visceral Manipulation*, pp. 146-147). Try these techniques again after recoil has been applied 2-3 times. If there is still no improvement in mobility, the principal problem is not with the kidney.

The patient is supine, with his legs more or less bent depending on abdominal tension. Lengthening the psoas slightly can help make the kidney more anterior (and therefore easier to find), but may also make it less mobile. The inferior pole of the right kidney is usually around the level of the umbilicus between the ascending colon and duodenum; the left kidney is most easily found just posteroinferior to the duodenojejunal flexure.

For a ptosed kidney, touch the inferior pole with your hypothenar eminence and push it superomedially as far as possible. This technique is aimed not at repositioning the kidney, but at engaging its attachments and surrounding structures, and facilitating its motion. There are variations in the direction of the movement depending on the degree of ptosis being treated.

For first degree ptosis, recoil consists of pushing superomedially and slightly posteriorly as far as possible, and then quickly releasing your pressure. For second degree ptosis, the hand sidebends and externally rotates; recoil consists of pushing superomedially and (for the right kidney) from right to left in the same manner.

For third degree ptosis, successful manipulation is difficult. The kidney has descended to the point where it is no longer subject to the external rotation produced by the psoas. It rests on its medial edge, finds itself in internal rotation, and thus loses its oblique inferolateral direction. The

latter phenomenon can be observed with IVP, where the vascular attachment of the kidney is less evident. The recoil technique for a third degree ptosis involves applying pressure from bottom to top, from medial to lateral, and from front to back. In case of difficulty, you can initially accentuate internal rotation by pushing in the direction of the lesion (this is true for any of these recoil techniques). However, pain resulting from too much force will prevent the necessary post-manipulative relaxation.

# **COMBINED DIRECT TECHNIQUE**

The patient is in the supine position, with the leg on the affected side resting on your shoulder (*Illustration 9-7*). For a second degree ptosis, mobilize the kidney by bringing it posterosuperiorly and medially. By moving your shoulder, you can adjust the tension of the psoas, thus varying the rotation of the kidney and how far it comes anteriorly. This combined technique enables us to utilize the "rail" of the psoas, and produce small isometric contractions of this muscle against resistance. With your free hand, hold the leg on the shoulder and ask the patient to lift it slightly. At the moment when contraction stops, mobilize the kidney, taking

advantage of the relaxation which follows muscular activity.

In another variation of this manipulation, the patient is in the original position. You use both hands to compress the kidney, let go very slightly, and then mobilize by following the listening through the neighboring tissues.

# **GENERAL RELEASE TECHNIQUE**

If you are unable to obtain results after several tries using the specific techniques described above, try the knee/elbow general release technique, which we also use for the intestinal mass. The patient rests on his knees and forearms, thus bringing the abdomen anteriorly and slightly superiorly. You stand to the side and, reaching with one hand around the back, place the two hands so that the heels are just lateral to the edges of the rectus abdominis muscle on each side.

Bring your hands toward each other while pushing the abdominal mass posteriorly (i.e., toward the ceiling) in order to obtain a good hold. Keep your hands tightly together and stretch the abdominal contents anterosuperiorly. This will create deep ab-



ILLUSTRATION 9-7
Combined Direct
Manipulation of the Kidney

dominal traction which engages the posterior parietal peritoneum and retroperitoneal organs. The other directions that your hands take will depend on the restrictions in the abdomen. Repeat three or four times. This technique can be used with recoil.

### **POSTERIOR APPROACH**

There is a weak lumbar point which makes it possible to approach the kidney posteriorly with minimal interference from intervening soft tissues; this is Grynfeltt's (or Lasshaft's) space, where aponeuroses of the internal and external abdominal oblique muscles are absent (Illustration 9-8). Place the patient in the supine or lateral decubitus position with legs bent. Place one or two fingers against the posterior aspect of R12 and move them simultaneously anteriorly and toward the iliac crest. When you meet a slight amount of resistance, mobilize the kidney anterosuperiorly and anteroinferiorly, using the anterior hand to accentuate this movement. The inferior edge of the kidney is found on a horizontal plane going through the transverse process of L3. The fingers mobilize the kidney via the latissimus dorsi muscle and the fibrous connective tissue layer representing the fused aponeuroses of the serratus posterior, internal and external oblique, and transversalis muscles. Against the posteroinferior portion of R12, three fingers' width from the spine, is the twelfth intercostal nerve; in the middle of Grynfeltt's space you can feel the ilioinguinal and iliohypogastric nerves.

This region is an efficient "trigger" zone, i.e., a very precise reflexogenic zone that can be used to start, accelerate, and/or increase the effects of a treatment. For example, if you are working on the stomach with little or no effect, use this trigger zone on the left and things will start to happen (or happen more quickly).

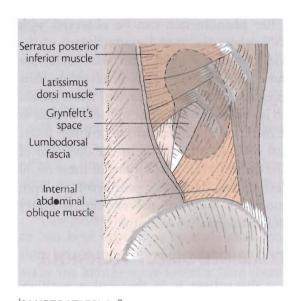

ILLUSTRATION 9-8
Grynfeltt's Space (after Gregoire and Oberlin)

Between R11/R12, the kidney is in direct contact with the pleural cul-de-sac, another trigger zone. To utilize this zone during treatment, apply pressure at three fingers' width from the spine, against the lateral border of the paravertebral muscles.

# VISCOELASTIC TREATMENT OF THE KIDNEYS

# First techinque

Have the patient assume the supine position with legs bent, and approach the kidney by both the anterior and posterior routes (*Illustration 9-9*). The viscoelastic technique is the same as that described above: you want to compress the organ and then let it go progressively.

The structures surrounding the kidney usually cause a compression on the kidney. Approach the kidney very gently. You should never use a straight line when you approach an organ, and that is particularly true here. When you feel tension, go around it. When you feel a spasm, wait until it goes away or make it relax.

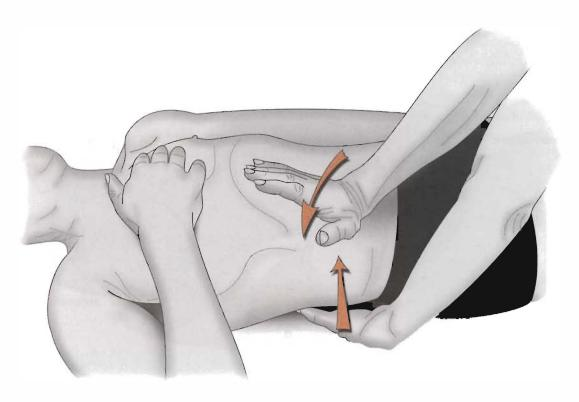

ILLUSTRATION 9-9
Viscoelastic Treatment of the Right Kidney (1st Technique)

# Second technique

The goal for the right kidney is to press it against the inferior surface of the liver and to let it come back and thereby release any excess tensions (Illustrations 9-10 through 9-12). The patient lies supine with her legs bent. Place the palm of the superior hand on the middle anterior surface of the liver. Place the inferior hand between the descending duodenum and ascending colon, approaching the kidney via the abdominal route. With this technique, you play with the viscoelasticity of the kidney, and you coordinate and harmonize its relationship with the liver. This excellent technique will have an immediate positive effect on the patient's energy.

The goal for the left kidney is to press it against the spleen. The patient is in the same position as for the right kidney. Apply left anterolateral costal pressure with the superior hand with the pressure directed toward the spleen (*Illustration 9-13*). The palm of the inferior hand finds the inferior pole of the kidney just below and deep to the duodenojejunal flexure.

This is a maneuver where the compression of the kidney is less evident. However, it is a very efficient technique for harmonizing the relationship of the left kidney with the spleen, pancreas, splenic flexure, and duodenum. After using these viscoelastic techniques on the kidneys, finish the treatment with induction of the kidneys.

Apart from their effect on the dynamic among the organs, it is my belief that these maneuvers also stimulate the immune system.

# **CHAPTER 9 / THE KIDNEYS**

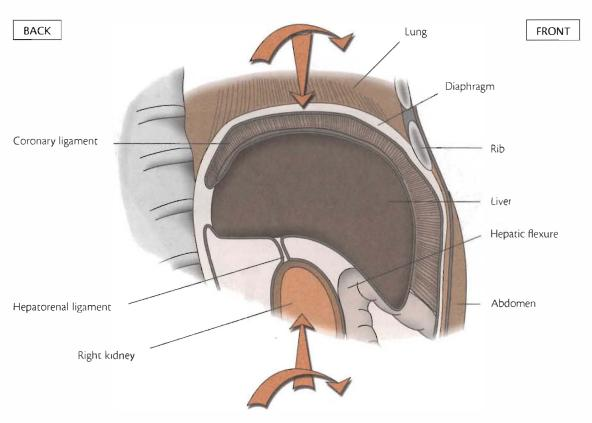

ILLUSTRATION 9-10
Viscoelastic Treatment of the Liver-Kidney Unit

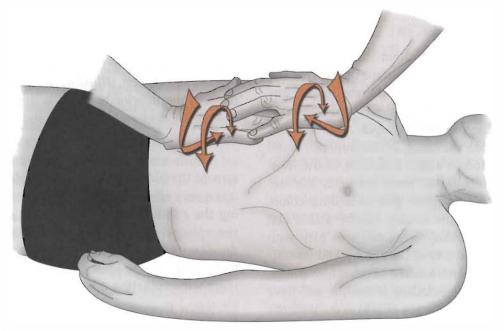

ILLUSTRATION 9-11
Coordinated Manipulation of Right Kidney/Liver (1st part of 2nd Technique)

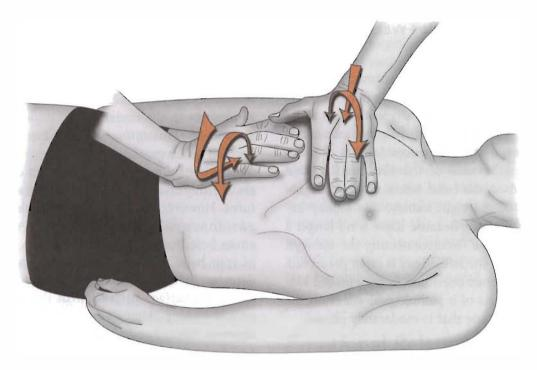

ILLUSTRATION 9-12

Coordinated Manipulation of Right Kidney/Liver (2nd part of 2nd Technique)

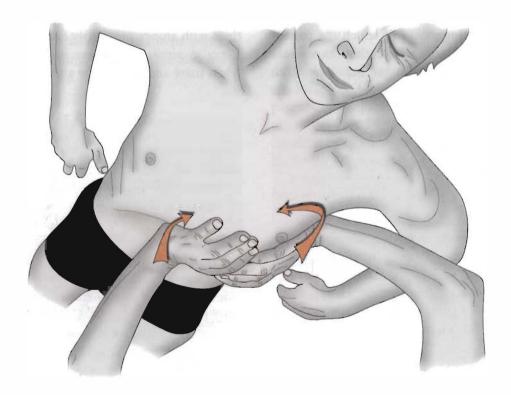

ILLUSTRATION 9-13
Coordinated Manipulation of Left Kidney/Spleen

# INTERACTION BETWEEN THE KIDNEYS

The two kidneys are connected by the renal fascia. Any factor restricting one will therefore affect the other. With right renal ptosis, the left kidney maintains a normal position. However, it does lose its motility, perhaps because of the abnormal tension exerted on the renal fascia. In third degree ptosis of the right kidney, this kidney becomes ectopic. Because there is no longer a "fascial brake" interconnecting the kidneys, motility of the left kidney is often preserved. As mentioned previously, a very ptosed kidney has less of a pathological effect on the body than one that is moderately ptosed.

### **URETERAL CALCULI**

Many people who come to see us for low back pain turn out to be suffering from kidney stones. These are usually not large calculi, but tiny stones of which the patient is unaware. Nonetheless, they can cause significant pain in the lumbar area. With ureteral calculi (stones which lodge in the

ureters), we can sometimes provide successful treatment, but not with serious attacks involving such extreme pain that it is not possible to get close enough to touch, much less treat, the patient. There are several narrow points in the ureter where stones may get caught (*Illustration 9-14*). These points are also reflexogenic.

On palpation, it is not possible to differentiate the ureter from surrounding structures. However, stones can often be detected with manual thermal evaluation. A stone emits heat that you can feel with the palm of your hand. Similarly, stones can often be detected by using listening. Place the hand along the surface projection of the ureter, on a line going obliquely from the tenth and eleventh costochondral cartilages to a point two fingers' width lateral to the pubic symphysis (Illustration 9-15). Where there is a stone, the palm is strongly attracted posteriorly, and carries out a slight clockwise rotation. We have been able to verify this many tines with stones previously documented by X-ray. A similar clockwise rotation occurs when there are cysts in the abdomen or pelvis.

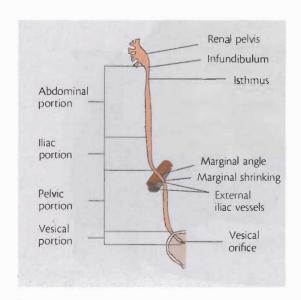

ILLUSTRATION 9-14
Narrow Points in the Ureter

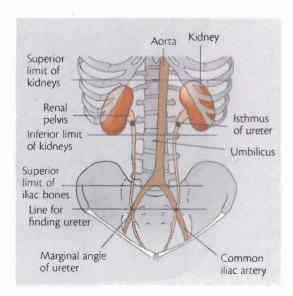

ILLUSTRATION 9-15
Landmarks for Locating Renal Calculi

Just below its origin, the ureter has a diameter of approximately 1cm. At the "neck" of the ureter, 1.5cm from its origin, its width decreases to 4mm. This is where most stones are encountered. A second narrow point is found where the ureter crosses over the iliac vessels, on the line connecting the two ASISs. The third narrowing is found at the junction of the ureter with the bladder, which can be directly manipulated via the vagina in women.

Ureteral calculi can be treated in two ways. In the direct technique, you start by marking the position of the stone, and then perform a compression/rotation at that point with the heel of the hand. At the end of the movement, push inferiorly to stretch the ureter, reinforcing its tone and peristaltic function.

In the indirect technique, the patient sits down with both hands crossed behind the neck. With one hand, hold both elbows; with the other, exert pressure just above the position of the stone. Bring the patient into backward bending, stretching the abdominal point downward.

### TREATMENT STRATEGY

The right ("digestive") kidney is associated with the liver, descending duodenum, ascending colon, and cecum. The tension of these organs must be normalized prior to manipulation of this kidney. Pay particular attention to the cecum, which often has a causative role in renal restrictions. Test the posterior attachments of the cecum and the ileocecal junction, which is often in spasm.

Before directly working on the left ("reproductive") kidney, free the duodenojejunal flexure, which is often taut and may produce restrictions of the kidney by reflex mechanisms. It is also a good idea to check the stomach attachments, and the motility of the ovaries.

Always finish manipulation with a combined technique on both kidneys at the same time, using direct manipulation followed by induction. In this, the hands perform a simultaneous movement in which the fingers join together superiorly, and the palms separate inferiorly. While testing and treating mobility in this way, pushing up on the right kidney should result in transmitting a feeling of pressure to the left kidney, and vice versa. When doing induction, it is extremely important to leave the kidneys with good motion in both the expir and inspir phases, and to have the motions in sync. This combined technique has an overall stimulating effect on the patient.

# Emotional Relationships of the Kidneys

### **LEFT KIDNEY**

### Genetic link

This is one of the organs that links us to our ancestors. Our conscious roots do not reach far into the past. Usually we know our parents, grandparents, and sometimes even our great-grandparents (due to longer life expectancy). Our real roots go much farther back

## Imparting of life

When you give birth to a child, you basically transmit your own life onto another person. However, even if you do not have children, the potential to have them is what really counts. It is a well-known fact that some people without offspring have a better "parent" nature deep down inside them than do real parents.

### Sexuality

We have to distinguish between the "real" sexuality, i.e., the potential to a fulfill-

ing sex life, from the act of sex itself. Some people without an active sex life have a more developed sexual potential than others who have frequent sex partners. When I talk about a sexual potential, I refer to the possibility of "becoming one" physically, of having an intimate communion.

## Deep energy

This energy, together with that of the pancreas and spleen, helps us fight off serious diseases. Deep energy is in contrast to superficial energy, which you lose quickly after one night without sleep or after a nasty cold, but which can also be restored very easily.

This energy is deep within us. It becomes active only during serious diseases or deep depression and is not easy to restore. In fact, lack of this energy can put our lives in serious danger.

### Violence

Some express this violence in a very impulsive manner. It is always there, under the surface, but they try at all cost to suppress it or level it. It often comes out without real reason and is expressed outward against self or others. It does not have to be followed by an aggressive act.

### Dominance

We are talking here about controlling behavior toward others or the desire to control and dominate others. If the desire is not satisfied, this leads to a very deep sense of frustration.

### **RIGHT KIDNEY**

# Supporting a weakened liver

We have already seen how the liver is

involved in all sorts of emotions. When it is not able to deal with them, e.g., when a person is battling a major depression, the kidney comes to its aid.

## Lack of personal identity

This is often found in people who have an identity complex and troubles with realizing the "real me" inside. People with an identity complex tend to become one with others because they really do not know themselves. These people always belittle themselves.

# Conflict with the mother

The mother-child relationship in these people has some aspects of excess, being either too close or not close enough. Either the child is totally identified with the mother so that it is never able to develop its own personality, which leads to the self-esteem problems described above, or the child is always rebellious, with similar results. In either case, the personality does not have a chance to develop properly. Similar kinds of conflicts with the mother also appear with intestinal problems.

### Fear

The fear that this person feels is not usually a real fear, a fear of some problem, situation, or disease. Instead, it is a more basic fear that is not attached to anything in particular. When this fear is very strong, it is usually related to both kidneys.

We have already encountered fear in relation to the liver. However, the fear of the liver is linked to a physical or psychological event, whereas the fear of the right kidney is an existential fear without any real reason. It could be the memory of a particularly difficult birthing experience or of a constriction in utero.

# Recommendations

With a ptosis, although the kidney is easy to palpate and the surrounding structures are sensitive, the kidney itself is rarely very painful. When a kidney is painful, consider hydronephrosis or a polycystic condition. Be very cautious with a kidney which is both sensitive (or painful) and also easy to palpate.

Never try to manipulate a kidney when there is fever or hematuria (blood in the urine). If the cause of the hematuria is known and not considered dangerous, you can work on the kidney after about a month; if the cause is unknown, refer the patient for a thorough clinical work-up.

Many digestive symptoms can actually reflect minor renal dysfunctions. A right renal ptosis, e.g., gives numerous signs which could be incorrectly attributed to the cecum. Do not count on your patient's explanations for guidance.

Problems of the reproductive system often accompany a restriction of the left kidney, and vice versa, primarily via their interdependent venous system. For example, there are many documented cases in which the presence of an intrauterine device affects the motility of the left kidney. With impotence problems in males, always test the motility of the left kidney.

Renal restrictions are often associated with costal restrictions, and almost always with problems of the coccyx. Consider treating a restricted rib before mobilizing the kidneys, especially in children, who are less likely to have primary restrictions of the kidney. Although we have not identified a definite link between the skull and the kidneys, we have observed in our practice that cranial restrictions presenting with concomitant kidney restrictions are usually posterior, and resolve quickly after treatment of the kidneys.

Tell your patients with kidney issues to limit their consumption of animal products. Especially in the evening, they should avoid red meat, cheese, and fatty foods.

Always measure arterial pressure before and after renal manipulation. An inappropriate or poorly-executed technique may be revealed by a significant modification (i.e., imbalance between the two arms, hypotension, or hypertension), in which case you should consider alternative techniques.

### **ADVICE TO THE PATIENT**

Urge a patient with a kidney problem to drink, but not in just any way he pleases. He should drink often, but in small amounts each time. Because it is difficult for people to change their habits, you should repeat this advice as often as necessary until it is consistently followed. Drinking too much at one time causes dilatation of the renal pelvis and ureters. This is often painful and makes the patient think that he is not "digesting" the water, so that he subsequently avoids drinking. In addition, the liquid should be warm. Warm water is assimilated easily, whereas cold water tends to "shock" the stomach, resulting in spasms or diminished peristaltic transit. Timing is also a factor: patients who ingest liquid two hours after a large meal, when intestinal activity is at its peak, will digest their food less well.

# **Closing Remarks**

We have demonstrated in our practice that visceral manipulation is able to successfully relieve a multitude of structural and functional problems. Like all osteopathic methods, its success depends on the ability of our hands and mind. Our hands must be able to analyze the body's messages, and to sense and release abnormal tensions in the tissues.

# CHAPTER 9 / THE KIDNEYS

As practitioners of this exacting discipline, we must have an understanding of the basic medical sciences, but it is the hands which distinguish the outstanding from the mediocre practitioner.

# Bibliography

- Barral J-P, Mathieu J-P, Mercier P. *Diagnostic articulaire vertebral.* Charleroi: S.B.O.R.T.M., 1981.
- Barral J-P, Mercier P. Visceral Manipulation, Rev. Ed. Seattle: Eastland Press, 2005.
- Bochuberg C. Traitement ostéopathique des rhinites et sinusites chroniques. Paris: Maloine, 1986.
- Braunwald E, et al., eds. *Harrison's Principles of Internal Medicine*. New York: McGraw Hill, 1987.

Chauffour, Guillot. Le Lien mécanique ostéopathique. Paris: Maloine, 1985.

Contamin R, Bernard P, Ferrieux J. Gynécologie générale. Paris: Vigot, 1977.

Cruveilhier J. Traité d'anatomie humaine. Paris: Octave Doin, 1852.

Davenport HW. Physiologic de l'appareil digestif, 2nd ed. Paris: Masson, 1976.

Delmas A. Voies et centres nerveux, 10th ed. Paris: Masson, 1975.

Dousset H. L'Examen du malade en clientéle, 6th ed. Paris: Maloine, 1972.

Gregoire R, Oberlin S. Précis d'anatomie. Paris: J.P. Baillère, 1973.

Herman J, Cier JF. Précis de physiologic. Paris: Masson, 1977.

Issartel L & M. L'Ostéopathie exactement. Paris: Robert Laffont, 1983.

Kahle W, Leonhardt H, Platzer W. *Anatomie des viscères*. Paris: Flammarion, 1978.

### BIBLIOGRAPHY

Kamina P. Anatomic gynécologique obstétricale. Paris: Maloine, 1984.

Korr I. The Neurobiologic Mechanisms in Manipulative Theory. New York: Plenum, 1978.

Laborit H. L'Inhibition de l'action. biologie, physiologie, psychologie, sociologie. Paris: Masson, 1981.

Lansac J, Lecornte P. Gynécologie pour le practicien. Villeurbanne: S.I.M.E.P., 1981.

Malinas Y, Favier M. Gynécologie-Obstétrique. Paris, Masson, 1979.

Renaud R, Sermet J, Ritter J, Bohler JL, Eberst B, Gamerre M, Jacquemin B, Serment G. Les Incontinences urinaires chez la femme. Paris: Masson, 1982.

Robert JG, Palmer R, Boury-Heyler C, Cohen J. Précis de gynécologie. Paris: Masson, 1974.

Rouvier H. Anatomie humaine. Paris: Masson, 1967.

Scali P, Warrell DW. Les Prolapsus vaginaux et l'incontinence urinaire chez la femme. Paris: Masson, 1980.

Taurelle R. Obstétrique. Paris: France Médical Edition, 1980.

Testut L. Traité d'anatomie humaine. Paris: Octave Doin, 1889.

Testut L, Jacob O. Anatomie topographique. Paris: Gaston Doin, 1922.

de Tourris H, Henrion R, Delecour M. Gynécologie et obstétrique. Paris: Masson, 1979.

Upledger JE, Vredevoogd JD. Craniosacral Therapy. Seattle: Eastland Press, 1983.

Waligora H, Perlemuter L. Anatomie. Paris: Masson, 1975.

Williams P, Warwick R, eds. Gray's Anatomy. Edinburgh: Livingstone, 1980.

Wright S. Physiologie appliquée à la màdecine, 2nd ed. Paris: Flammarion, 1974.

# List of Illustrations

# **CHAPTER ONE**

1-1	General Listening: Standing Position 8
1-2	General Listening Seated: Diagnostic Angle 9
1-3	General Listening Seated: 2nd Method · · · 10
1-4	Listening: Lower Limbs · · · 12
1-5	Inter-scalene Passage (after Lazorthes) 13
1-6	Completed Adson-Wright Test ··· 15
1-7	Completed Lasègue Test · · · 17
1-8	Gastric Prolapse (Standing Position) · · · 18
1-9	Gastric Prolapse (Supine Position) 18
1-10	Right Renal Prolapse · · · 19
1-11	Viscoelastic Manipulation of an Organ ··· 24
CHAP	TER TWO
2-1	Greater Omentum (after Testut) 34
2-2	Peritoneum-Omentum Distensibility Test (Seated Position) ••• 36
2-3	Peritoneum-Omentum Motility Test (Supine Position) 37
2-4	Peritoneum-Omentum Stretching (Knee/Elbow Position) 38
CHAP	TER THREE
3-1	Diaphragmatic Hiatus (Normal Relationships) · · · 45
3-2a	Sliding (Esophageal) Hiatus Hernia · · · 45
3-2b	Unfolding (Pariesophageal) Hiatus Hernia 46

### LIST OF ILLUSTRATIONS

3-3	Aggravation lechnique 51
3-4	Relief Technique ··· 52
3-5	Local Direct Technique · · · 54
СНА	PTER FOUR
4-1	Pressures on the Stomach ··· 62
4-2	Local Differential Diagnosis: Stomach · · · 68
4-3	Local Differential Diagnosis: Duodenojejunal Flexure 68
4-4	Direct Frontal Technique (Lateral Decubitus Position) 73
4-5	Direct Frontal Technique with Double Lateral Pressure 73
4-6	Direct Frontal Technique (Seated Position) 74
4-7	Direct Sagittal Technique (Lateral Decubitus Position) 74
4-8	Direct Transverse Technique (Lateral Decubitus Position) · · · 75
4-9	Pylorus: Reference Marks 75
4-10	Pylorus: Compression/Rotation · · · 76
CHA	PTER FIVE
5-1	Liver: Inferior Surface 91
5-2	Local Differential Diagnosis: Liver 93
5-3	Listening Test of the Liver 93
5-4	Local Differential Listening Test ··· 94
5-5	Costal Pressure Technique · · · 95
5-6	Indirect Manipulation of the Liver (Frontal Plane) 99
5-7	Transverse Compression of the Liver (Lateral Decubitus Position) 100
5-8	Transverse Compression of the Liver (Seated Position) · · · 100
5-9	Sagittal Manipulation of the Liver (Lateral Decubitus Position) 101
5-10	Indirect Manipulation of the Liver (Transverse Plane) · · · 101
5-11	Combined Manipulation of the Liver (Lateral Decubitus Position) 102
5-12	Viscoelastic Treatment of the Liver 103

# **CHAPTER SIX**

6-1	Orientation of the Gallbladder ··· 110
6-2	Relationships of the Gallbladder (after Gregoire and Oberlin) 110
6-3	Obstruction of the Common Bile Duct by a Pancreatic Tumor (after Testut) · · · 114
6-4	Obstruction of the Common Bile Duct by a Gallstone in the Hepatic Duct (after Testut) ··· 114
6-5	Local Differential Diagnosis: Gallbladder · · · 118
6-6	Cholecystic Evacuation (Gallbladder Stage) · · · 120
6-7	Cholecystic Evacuation (Common Bile Duct Stage) 121
6-8	Transverse Manipulation of the Common Bile Duct (Lateral Decubitus Position) 122
СНА	PTER SEVEN
7-1	Pancreas · · · 131
7-2	Secretory Canals of the Pancreas (after Testut) · · · 131
7-3	Local Differential Diagnosis: Pancreas · · · 135
7-4	Sphincter of Oddi and Pancreas · · · 137
7-5	Induction of the Pancreas 138
7-6	Transverse Mesocolon and Pancreas (after Gregoire and Oberlin) ··· 138
7-7	Location of the Spleen ··· 140
7-8	Projection of the Spleen on the Posterior Chest Wall 140
7-9	Spleen: Posterolateral View 141
7-10	Viscoelastic Treatment of the Spleen: Anatomy · · · 144
7-11	Viscoelastic Treatment of the Spleen 144
7-12	Viscoelastic Treatment of the Spleen (Lateral Decubitus Position): 1st Technique · · · 145
7-13	Viscoelastic Treatment of the Spleen (Lateral Decubitus Position): 2nd Technique · · · 145

### LIST OF ILLUSTRATIONS

# **CHAPTER EIGHT**

8-1	Local Differential Diagnosis: Colon · · · 161		
8-2	Hepatic Flexure (after Testut) 165		
8-3	Stretching of the Hepatic Flexure: Relationships 166		
8-4	Direct Manipulation of the Splenic Flexure (Lateral Decubitus Position) · · · 166		
8-5	Mesenteric Root and Duodenojejunal Flexure 167		
8-6	Ileocecal Junction (after Testut) 168		
8-7	Sigmoid Mesocolon: Direct Stretching 169		
8-8	Induction of the Small Intestine · · · 170		
CHAF	PTER NINE		
9-1	Relationship between the Kidneys and the Colon ••• 176		
9-2	Relationships of the Kidneys (Transverse Section) 176		
9-3	Kidney: Sagittal Section (after Testut) ··· 176		
9-4	Renal Ptosis: Three Degrees · · · 179		
9-5	Palpation of the Right Kidney 186		
9-6	Local Differential Diagnosis: Left Side 188		
9-7	Combined Direct Manipulation of the Kidney 191		
9-8	Grynfeltt's Space (after Gregoire and Oberlin) 192		
9-9	Viscoelastic Treatment of the Right Kidney (1st Technique) 193		
9-10	Viscoelastic Treatment of the Liver-Kidney Unit 194		
9-11	Coordinated Manipulation of Right Kidney/Liver (1st part of 2nd Technique) ··· 194		
9-12	Coordinated Manipulation of Right Kidney/Liver (2nd part of 2nd Technique) 195		
9-13	Coordinated Manipulation of Left Kidney/Spleen ··· 195		
9-14	Narrow Points in the Ureter 196		
9-15	Landmarks for Locating Renal Calculi 196		

# Index

**Bold** page numbers refer to illustrations.

page mambers refer to mustrations.	acute pancreatitis and, 132	В
A	chronic pancreatitis and, 132	
A	Alimentary intolerance, 90	Babies, problems with inter-scalene passage,
	Ambition, in stomach disorders, 78	14
Abdomen	Ammoniemia, 85	Back pain, and skeletal restrictions of jejunoi-
local listening techniques, 10	Anatomic relationships	leum and colon, 163
observation to deduce intestinal problems,	kidneys, 176	Backward bending, exposing restrictions
152	spleen, 140–141	using, 20
sloshing sound, 64		Backward movement, in general emotional
Abdominal distention, 61	Anatomy, vii	listening, 23
Abscesses	gallbladder and bile ducts, 109–111	Bad news, gallbladder contractions and, 110
anal, 159	gastroesophageal junction, 43–44	Barbituates, hepatic toxicity of, 85
intestinal, 159	greater omentum, 34	Bayliss' law, 21
Acidic breath, in gastroesophageal junction	jejunoileum and colon, 149	Becker, Rollin, 3
disorders, 46, 47	pressures and attachments, 149–150	Belching, in gastric prolapse, 64
Acquired thoracic kyphosis, 48	reflexes and digestion, 150–151	Bile
Active chronic hepatitis, 85	kidneys, 175–177	transit problems and stomach, 71
Acute appendicitis, 90	liver, 81–83	•
differential diagnosis, 112	pancreas, 130	vomiting of, 61
	attachments, 130	Bile ducts, 107, 109. See also Gallbladder
Acute cholecystitis, 113, 114–115	secretory canals, 130–132	anatomy and physiology, 109-111
Acute diverticulitis, 157	pylorus, 75	cancer, 116
Acute lumbar pain, 4	spleen, 139–140	liberating, 98
as symptom of visceral pathology, viii	stomach and duodenum, 59-61	Bile salts, concentration by gallbladder, 110
Acute pains, in liver pathology, 90	Anemia	Biliary cirrhosis, 85, 115
Acute pancreatitis, 90, 115-116, 132-133	in chronic renal insufficiency, 183	Biliary colic, 111, 112
differential diagnosis, 112	in colon tumors, 158	Biliary dyskinesia, 116
Acute pharyngitis, preceding glomerulone-	Aneurysms, abdominal aortic, 28	Biliary excretion, inadequate, 90
phritis, 183–184	Anger, issues in liver pathology, 104	Biliary occlusion, 112
Acute renal insufficiency, 182-183	Animalproducts, limiting consumption in	Biliary reflux, into pancreas, 132
Adaptation, 4	kidney problems. 199	Biliary secretion, 83
Adenoniatous polyps, 158	Ankle flexion test, 12	Biliary stasis, 84
Adenopathy, splenomegaly in, 142	Anorectal disorders, 159–160	Biliverdin excess, 153
Adhesions, in greater omentum, 34	Anterior appendicitis, 155	Birth control pills. See also Oral contraceptives
Adipose tissue	Antibiotic therapy, low back pain after, 184	and gallstone formation, 113
in greater omentum, 33	Antral gastritis, 65	liver restrictions from, 8
role in kidney function, 21	Anxiety	Bladder
Adson-Wright test, 13-15	in irritable bowel syndrome, 158	improved secretions after visceral
in gastric disorders, 70	right kidney and, 198	manipulation, 4
in liver pathology, 94–95	Appendectomy, renal ptosis following, 177	local differential listening, 162
negative results in gallbladder dysfunction,	Appendicitis, 155	Blood pressure
119	analysis of pain in, 155	•
in renal ptosis, 190	case history, 156	causes of unequal, 15–16
use in gastroesophageal junction disorders,	differential diagnosis, 155–156	diagnostic uses of, 15
53	Appendix, induction in children with immune	hypertension, 16
	system problems, 27	hypotension, 16
Aerophagy, 61	Artificial restrictions, honing palpatory skills	and kidney problems, 189–190
Aggravation technique	using, 12	reductions in side of ptosed kidney, 189
for gastric prolapse, 70	Ascending colon, 92	in renal ptosis, 182
gastroesophageal junction disorders, 51	local listening, 161	stabilization by gallbladder manipulation,
liver, 95-96	Ascites, 85	125
for right kidney, 188	Asymmetrical blood pressure, 15	Bone marrow, relationship to splenic activity,
Aggression, and stomach disorders, 78	Attachments	141
Alcohol	greater omentum, 33, 38	Bone pain, due to osteomalacia, 86
avoiding in gastroesophageal junction	jejunoileum and colon, 149-150	Bowel sounds, in acute pancreatitis, 132
disorders, 56	kidneys, 175	Brachial neuralgia, in gastroesophageal
in stomach disorders, 78	pancreas, 130	junction disorders, 53
Alcoholic cirrhosis, 85	stomach,59	Bruising tendencies, 85
Alcoholic gastritis, 61	Auerbach plexus, 49, 150	Bunions, in patients with colon problems, 164

Alcoholism

C	local listening, 161–162	Cranial trauma, and gastroesophageal junction
	recoil, 162	disorders, 49
Cancer	rectal exam, 162-163	Cranio-visceral relationships, 23-24
of bile ducts, 116	emotional relations, 170	Craniosacral rhythms, similarity to duodenal
of gallbladder, 116	family role, 170	rhythms, 150
gastric, 62, 77–78	femininity, 170	Critical zones, 6
gastric pain characteristics, 67	generosity, 171	Crohn's disease, 158
Carbohydrates, exaggerated fermentation	hypochondria, 170–171	Cruveilhier-Baumgarten syndrome, 50
of, 153	mother role, 170	Cyclical pain, in ulcers, 67
Carcinoids, 159	need for justice, 171	
Cardia, induction, in gastroesophageal	protection, 170	D
junction disorders, 55	stability, 171	
Cardiac notch angle, 44	local differential diagnosis, 161	Deep energy, left kidney and, 198
Cardioesophageal laceration, 49-50	pathology, 151, 156	Delayed development, kidney manipulation
Cardiospasm, 49	abdominal observation to deduce, 152	for, 26
Case histories, appendicitis, 156	abnormal stool production, 153-154	Depression, 88
Cecal stasis, in right-sided constipation, 154	analysis of pain in, 157	as cause of renal ptosis, 178
Cecum, 150	anorectal disorders, 159–160	and hypotension, 16
anatomy and physiology, 150	associated pathologies and symptoms,	issues in liver pathology, 104
as cause of renal ptosis, 177	160	left kidney and ability to fight off, 198
as cause of renal restrictions, 197	carcinoids, 159	relationship to spleen and pancreas, 146
local listening, 161	diverticulosis, 157	role in gastric prolapse, 63
restrictions and insomnia, 151	fistulae and abscesses, 159	role in liver pathology, 83
Celiac plexus disorders, diagnosis, 50-51	hemorrhoids, 159–160	role of right kidney in combating, 198
Cervical column restrictions	inflammatory bowel disease, 158	temporary after gallbladder manipulation,
and gallbladder problems, 119	irritable bowel syndrome, 157-158	125
and gastroesophageal junction disorders, 52	polyposis, 157	Descending colon, local listening, 162
Cervical neck pain, in gastroesophageal	prolapse, 152–153	Descending duodenum
junction disorders, 53	restrictions, 151–152	differential diagnosis, 188
Cervical sprains, and asymmetrical blood	tumors, 158–159	stretching in pancreatic disorders, 137 Diabetes
pressure, 15–16	recommendations, 171–172	
Cervical vertebrae, restrictions associated with	relationship to kidneys, 175, 176	emotional relationships to, 146 and gallstone formation, 113
liver, 96	and renal prolapse, 178	recommendations, 139
Cervix	sigmoid, 150	Diagnosis
restrictions and left kidney, 181	transverse, 149–150	gallbladder and bile ducts, 117
restrictions with sigmoid problems, 164 Chauffour, Paul, 21	Toldt's fascia, 167	associated skeletal restrictions, 119–120
	treatment, 165	local differential diagnosis, 117–118
Chest pain, association with stomach, 71	duodenojejunal flexure and mesenteric	miscellaneous tests, 118–119
Children, treatment stratogies, 26, 27	root, 167–168	palpation, 117
Children, treatment strategies, 26–27 Chocolate, avoiding in gastroesophageal	hepatic and splenic flexures, 165-166	gastroesophageal junction disorders, 50–51
junction disorders, 56	ileocecal junction, 168–169	greater omentum, 35–37
Cholangitis, 112	sigmoid mesocolon, 169	jejunoileum and colon, 161
Cholecystic evacuation, <b>120</b>	treatment strategy, 169	associated skeletal restrictions, 163-165
common bile duct stage, 121	Colon cancer, 158–159	general listening, 161
Cholecystitis, 114	Combined technique	inhibition, 162
acute, 114–115	in kidney pathology, 191	local listening, 161-162
chronic, 115	kidneys, 191	recoil, 162
Cholecystokinin, 110, 116	liver manipulation in lateral decubitus	rectal exam, 162-163
Chronic cholecystitis, 113, 115	position, 102	kidneys, 186
Chronic congestive heart failure, 85	in liver pathology, 101–102	associated skeletal restrictions, 189
Chronic gastritis, 65	Common bile duct, 83, 109, 119	blood pressure and, 189-190
Chronic pancreatitis, 133	differential diagnosis, 135	diagnostic manipulation, 188-189
Chronic pyelonephritis, 184	improved secretions after visceral	differential diagnosis, 187-188
Chronic renal insufficiency, 183	manipulation, 4	digestive symptoms, 190
Chronic sinusitis, in children, 27	obstruction by gallstone, 114	listening, 187
Circulatory system, red pulp of spleen and,	obstruction by pancreatic tumor, 114	palpation, 186-187
140	stretching, 120–121	liver
Cirrhosis, 85	transverse manipulation, 122	Adson-Wright test, 94-95
alcoholic, 85	Common hepatic duct, 109	associated skeletal restrictions, 96-98
biliary, 86	Compensation, 4	diagnostic manipulation, 95-96
Clinical signs, vii	to chronic stresses, 29	differential listening tests, 92–94
liver, 83–84	Compression phase, in viscoelasticity, 24	evaluation of symptoms, 90-91
of serious illness, viii	Constination, 154	general listening, 92
Coagulation disorders, 85	Contraindications, 28–29 to manipulation of gallbladder, 124–125	initial exam, 89–90
liver role in, 125		local listening, 92–95
Coccyx, relationship to kidneys, 178	to manipulation of gastroesophageal	palpation, 91–92
Coffee, as aid to evacuation of stomach, 78	junction, 50	pancreas
Colon, 147, 149	Costovertebral articulations, restrictions effect	associated skeletal restrictions, 136
anatomy and physiology, 149	on stomach, 60	differential diagnosis, 134–136
pressures and dispersion, 150, 151	Costovertebral mobility tests, 96	inhibition, 135
reflexes and digestion, 150–151	Coughing, worsening of epigastric pain with,	listening, 134
diagnosis, 161	46 Courvoisier's law, 114, 133	parietal peritoneum, 35–37
associated skeletal restrictions, 163–165 general listening, 161	Cranial restrictions, and digestive problems in	stomach and duodenum associated skeletal restrictions, 70
inhibition, 162	children, 26	diagnostic manipulation, 69–70

direct frontal techniques, 72-73	Direct manipulation techniques, vii	liver
induction, 72	contraindication for pancreas, 130	anger, 104
local differential diagnosis, 67-69	direct frontal technique	depression, 104
miscellaneous considerations, 70-71	with double lateral, 73	fear, 104
Diagnostic angle, 7	lateral decubitus position, 73	frustration, 104
general listening with patient seated, 9	scated position, 74	life purpose, 103
Diagnostic manipulation	direct sagittal technique, 74	real self, 103
gastroesophageal junction disorders, 51	lateral decubitus position, 74	relationship with mother, 104
aggravation technique, 51	direct transverse technique, lateral decubi-	uniqueness of life, 104
relief technique, 52	tus position, 75	pancreas and spleen, 146
kidneys, 188–189	gallbladder and bile ducts, 122	consciousness of mortality. 146
liver, 95	gastroesophageal junction disorders, <b>54</b>	lack of desire to live, 146
aggravation/relief, 95-96	treating ureteral calculi by, 197 Distantlesions, 49	prenatal energy, 146
inhibition, 95	Distanties (Ms, 49) Distanties (Ms, 49)	unbearable situations, 146 practicalissues, 124
lift, 96	Diverticulosis, 154, 157	stomach and duodenum, 78
Diagnostic tests and methods, vii, 6	Dominance, left kidney and, 198	Emotions
Adson-Wright Test, 13–15	Doppler testing, effects of visceral manipula-	and cranio-visceral relationships, 23–24
blood pressure, 15	tion shown by, 14	relationship to organs, 22
causes of unequal, 15–16	Douglas pouch, examination in ulcer, 67	and viscoelasticity, 24–25
hypertension, 16	Drug-induced hepatitis, 85	Epigastric pain, 61
hypotension, 16	Drug-induced pancreatitis, 132	Esophageal cancer, 48, 50
general listening. 6–7	Dull pain, 91	Esophageal diverticulum, 61
completing, 8	Duodenal reflux, 65	Esophageal hiatus hernia, 45
diagnostic angle, 7	Duodenal rhythms, similarity to craniosacral	Esophageal perforation, 50
inhibition points, 7–8	rhythms, 150	Esophageal reflux, 46-47
patient scated first method, 9	Duodenal ulcer, 61–62, 66. See also Ulcer	etiology, 48-49
second method, 9–10	Duodenojejunal flexure, 150, 167	symptoms, 47–48
	and biliary manipulation, 123	Estrogen
glenohumeral articulation test, 17–18 Lasègue test, 16–17	differential diagnosis, 188	and gallstone formation, 113
local listening, 10–13	local differential diagnosis, 68	and liver excretory capacity, 87
manual thermal evaluation, 18	local listening, 161-162 treating spasms of, 5	Étiology, esophageal reflux, 48-49
radiography, 18–19	treatment methods, 167–168	Excretions, 4
recoil, 19–20	Duodenum, 57, 59	effects of abnormal pressures on, 5
responsibility in diagnosis, 20	anatomy and physiology, 59–61	Excretory canals. See Secretory canals
Diaph <b>rag</b> m	diagnosis	Exhalation
effect of greater omentum prolapse on, 34	associated skeletal restrictions, 70	and pain in hiatal hernia, 51
and intestinal attraction, 159	diagnostic manipulation, 69-70	while extending sense of touch, 7
loss of tonus in renal ptosis, 178	local differential diagnosis, 67-69	Existential anxiety, right kidney and, 198
permanent motion of, 43	miscellaneous considerations, 70-71	Expir movement, increasing through local
restrictions associated with liver, 97	emotional relationships, 78	induction, 21
Diaphragmatic hiatus, 45	induction, 77	₽*
Diarrhea, after eating, 90	pathology	F
Diet	general symptoms, 61–62	Family role relationship to intestings 170
and diverticulosis, 157	ulcers, 66–67	Family role, relationship to intestines, 170 Fatigue
and gallstone formation, 116	patient advice, 78	
and kidney problems, 199	recommendations, 77–78	in gallbladder <i>vs.</i> liver problems, 116 in intestinal prolapse, 153
and renal ptosis, 182	remarks, 77	in pancreatic disorders, 137
role in liver pathology, 87-88	sphincter of Oddi treatment, 77 treatment, 76–77	Fatty foods, and gallbladder problems, 112
and uric acid levels, 88	Dysphagia, 48	Fear
Dietary recommendations, in gastroesopha-	Dysphagia, ro	issues in liver pathology, 104
geal junction disorders, 56	Ε	right kidney and, 198
Differential diagnosis, vii	E	Fecaliths, 154
acute pancreatitis, 133	Eating liabits, and gastric prolapse, 63	Femininity, relationship to intestines, 170
appendicitis, 155–156	Elasticity	First-degree renal ptosis, 179
colon, <b>161</b>	consequences of loss, 3	diagnosis of, 186
descending duodenum, 188	and health of tissue, 6	skeletal restrictions in, 189
difficulties with pancreas, 129	Emotional induction, 23	treatment, 190
duodenojejunal flexure, <b>68</b> , 188	Emotional listening, 22	Fistulae, anal, 159
gallbladder and bile ducts, 117–118, 118,	general, 22–23	Fixations
188	local, 23	antropyloric region following ulcers, 76
gastric fundus, 188	Emotional relationships	of greater omentum, 34
gastroesophagealjunction disorders, 46, 50 kidneys, 187–188	everyday stresses/worries, 124	pathology in combination with prolapse, 19
left kidney, 188	gallbladder and bile duct, 124	Flatulence, 61
liver, 92–95, <b>93</b> , 188	jejunoileum and colon, 170	in gastric prolapse, 64
pancreas, 134–136, 135, 188	femininity, 170	Fluoroscopy, visualizing effects of visceral manipulation by, 4
pylorus, 188	generosity and need for justice, 171 hypochondria, 170–171	Foot restrictions, 25
sphingter of Oddi, 187–188	mother role, 170	relationship to jejunoileum and colon,
stomach, 68	need for stability, 171	164–165
Digestive kidney, 180	protection, 170	Forward hending
Digestive system	role in family, 170	in diagnosis of stomach restrictions, 67
effects of junction zone manipulation on, 5	kidneys	as diagnostic angle, 7
jejunoileum and colon, 150-151	left kidney, 197–198	with functional pancreatic disorders, 134
symptoms in kidney problems, 190	right kidney, 198	in gastric prolapse, 64
	-	-

## INDEX

and gastroesophageal junction disorders, 52	Gastric cancer, 67	relationship to spleen/pancreas, 146
in intestinal disorders, 161	Gastric cardia, 5	and stomach disorders, 78
in kidney pathologies, 181, 186	connections to glenohumeral joint, 17	Gynecological problems, signs in general
in liver pathology, 88	Gastric fundus, differential diagnosis, 188	emotional listening, 24
in local pancreatic listening, 134	Gastric prolapse, 62–63	
pyrosis with, 47	local treatment, 71-72	Н
worsening of epigastric pain with, 46	radiological views	11
Forward movement, in general emotional	standing position, 18	Hallux valgus, in patients with colon
listening, 23	supine position, 18	problems, 164
Frequency of treatment, 26	symptoms, 64	Hands, importance of practitioner sensitivity,
for releasing restrictions, 28	Gastric ulcer, 66. See also Ulcer	200
Frozen kidneys, 190	Gastrin, 60, 110, 150	HCI, and red blood cell formation, 60
Frustration, issues in liver pathology, 104	Gastritis, chronic, 65	Headaches
Functional disorders, pancreas, 134	Gastroesophageal junction, 5, 41, 43	after large meals, 64
Functional dyspepsia, 65	advice for patients, 56	association with stomach, 71
Functional illness, progression to organic	anatomy and physiology, 43-44	in gallbladder problems, 116
illness, viii	diagnosis, 50-51	in gastroesophageal junction disorders, 46
Future, signs of patient emphasis on, 23	associated skeletal restrictions, 52-53	Heart
, <u>0</u> p,	diagnostic manipulation, 51-52	
G	miscellaneous considerations, 53	connections to glenohumeral joint, 17
U	pathology, 44-45	relationship with stomach, 59
Callbladda 107 100	cardioesophageal laceration, 49	Heartburn, 46
Gallbladder, 107, 109	cardiospasm, 49	Heat emission, by kidney stones, 196
anatomical relationships, 110	Cruveilhier-Baumgarten syndrome, 50	Heavy legs, association with intestines, 160
anatomy and physiology, 109	esophageal cancer, 50	Hematemesis, 61–62
pressures, 111	esophageal perforations, 50	Hematopoesis, role of spleen in, 141
contraindications to treatment, 124–125	esophageal reflux, 46–49	Hemorrhoids, 5, 159–160
as critical zone, 6	hiatal hernia, 45–46	portal hypertension and, 86
diagnosis, 117	miscellaneous disorders, 49-50	Hepatic cholestasia, 87
associated skeletal restrictions, 119-120	subphrenic absccss, 50	Hepatic congestion, 91
inhibition, 118	recommendations, 55–56	Hepatic dullness, 82
local differential diagnosis, 117–118	treatment, 54	Hepatic encephalopathy, 85
miscellaneous tests, 118-119	direct technique, 54	mentalissues associated with, 88
palpation, 117	general induction of liver, 55	Hepatic flexure, 81, 149, <b>165</b>
differential diagnosis, 92, <b>93,</b> 135, 188	induction of cardia, 55	local differential listening test, 92, 161
dull pain in, 91	recoil, 54	parasites with tenderness in children, 27
emotional relationships, 124	Gastrophrenic ligament, 59, 74	stretching of, 166
evacuation of, 120	induction, 72	treatment of, 165
four stages of treatment, 120	Gender differences	frontal plane, 165-166
improved secretions after visceral	in biliary cirrhosis, 85	sagittal plane, 166
manipulation, 4	and emotions in stomach pathologies, 78	transve <b>rse</b> plane, 166
increasing coordination with sphincter of	in R1 angle, 13	Hepatic lifting techniques, 102
Oddi, 123	in renal ptosis, 177	Hepatitis, 84
interdependence with stomach, 125	General emotional listening, 22–23	symptoms and etiology, 84-85
and left-sided cervical restrictions, 96	General induction, 21–22	Hepatobiliary system
local listening, 162	gallbladder and bile ducts, 121–122	connections to glenohumeral joint, 17
orientation, 110	General listening, 6–7	dysfunctions in diarrhea, 153
pathology, 111	corroborating results of, 11–12	Hepatoma, 87
acute pancreatitis, 115-116	diagnostic angle, 7	Hepatomegaly, 85, 91
bile duct cancer, 116	inhibition points and, 7–8	with splenomegaly, 104
biliary cirrhosis, 115	jejunoileum and colon, 161	Hernias, 152
biliary colic and occlusion, 112	limitations with kidneys, 187	role of greater omentum in intestinal, 34
biliary dyskinesia, 116	liver, 92	Hiatal hernias, 45
cancer, 116	repeating after each phase of treatment, 12	abdominal pressures and development of, 5
cholecystitis, 114-115		clinical signs, 46
gallstones, 112-114	seated position, 9, 10 standing position, 8	diaphragmatic hiatus, 45
general symptoms, 111–112	General release technique, kidneys, 191–192	sliding hiatus hernia, 45
less-common symptoms, 116–117		vagal irritations with, 53
patient advice, 125	Generosity, relationship to intestines, 171	Hodgkin's disease, petechiae, 142
recommendations, 124–125	Genetic link, left kidney and, 197	Hormonal alterations
relationship to stomach, 77	Glenohumeral articulation test, 17–18	effects on gallbladder and bile ducts, 123
sulfite toxicity to, 105	in liver pathology, 97	and gallstone formation, 111
treatment, 120	and pancreatic restrictions, 136	and gastric prolapse, 63
direct technique, 122	Glenohumeral periarthritis, 17, 70, 88	and glenohumeral periarthritis, 97
evacuation, 120	and gastroesophageal junction disorders, 53	liver sensitivity to, 85
general induction, 121–122	of renal origin, 189 restrictions associated with liver, 96–97	prior to menstruation, 56
recoil, 122		role in gastroesophageal junction disorders,
	Glomerulonephritis, 183–184	
release of restrictions, 120	Glycemia, regulation by pancreas, 130	46–47, 48–49
stretching of common bile duct, 120–121	Gradual release, in visceral viscoelasticity, 24	Hydatid cyst, 92
treatment strategy, 122–124	Greater omentum, 33–34	Hydronephrosis, 185, 199
Gallstones, 112–113	anatomical diagram, <b>34</b>	Hyperchlorhydric dyspepsia, 61, 66
acute pancreatitis and, 132	local listening, 35–36	Hyperperistalsis, 152
chemical composition, 113	mechanical problems, 34	Hypertension, kidney restrictions in, 16
obstruction of common bile duct by, 114	treatment, 37–39	Hyperthermia, in gallbladder problems, 116
role of hormonal changes in, 111	Grynfeltt's triangle, 35, 37, 38, 192	Hypertrophic pyloric stenosis, 65–66
symptoms and complications, 113–114	Guilt	Hypochlorhydric dyspepsia, 65

Hypochondria, relationship to intestines,	Iron deficiency, and hypotension, 16	pathology
170–171	Irritable bowel syndrome, 157–158	associated pathologies and symptoms,
Hyporexia, 64	IUDs, and hypotension, 16	185
Hypotension, causes of, 16	T. Control of the Con	chronic pyelonephritis, 184 glomerulonephritis, 183–184
I .	J	low back pain, 184–185
I	Town dies 112	renal insufficiency, 182–183
Identity problems, right kidney and, 198	Jaundice, 112 in biliary cirrhosis, 115	renal ptosis, 177–182
Ileocecal junction	Jejunoileum, 147, 149, 159	recommendations, 199
attachments, 168	anatomy and physiology, 149	relationship to coccyx, 178
and biliary manipulation, 123	pressures and attachments, 149	relationship to colon, 175, 176, 178
as critical zone, 6	reflexes and digestion, 150-151	sagittal section, 176
manipulating to treat duodenojejunal	diagnosis	treatment, 190–191
flexure spasms, 5	associated skeletal restrictions, 163-165	combined direct technique, 191
omental restriction around, 37, 38	general listening, 161	general release technique, 191–192 and kidney-to-kidney interaction, 196
treatment methods, 168–169	inhibition, 162	posterior approach, 192
Immune system problems in children, 27	local listening, 161–162	treatment strategy, 197
in Crohn's disease, 158	recoil, 162 rectal exam, 162–163	ureteral calculi, 196-197
greater omentum and, 33–34	emotional relations, 170–171	viscoelastic, 192-195
spleen and, 129	induction of, 169	ultrasound studies of visceral manipulation,
and viscoelastic treatment of kidneys, 193	and lower back pain in children and	27
Imparting of life, left kidney and, 197	adolescents, 171	Knee-elbow position
Indications, vii	pathology, 151	in general release of kidneys, 191
Indirect manipulation techniques, vii	abnormal stool production, 153-154	in treatment of peritoneum-omentum,
liver frontal plane, 99	appendicitis, 155-156	<b>38,</b> 39
in liver pathology, 99–101	associated pathologies and symptoms,	1
Induction, 21	160	L
cardia, in gastroesophageal junction disorders, 55	deduction by observation, 152	Labbe's triangle, 59
general, 21–22	diverticulosis, 154	Laparoscopic surgery, for chronic cholecys-
greater omentum, 39	mesenteric arterial insufficiency, 154–155 obstructive syndrome, 154	titis, 115
liver, 102	prolapse, 152–153	Lasègue test, 16-17, 164
in gastroesophageal junction disorders,	restrictions, 151–152	for left sciatica, 97
55	recommendations, 171–172	in right sciatica, 98
local, 21	treatment, 165	Lateral decubitus position
pancreas, <b>138</b> , 138–139	duodenojejunal flexure and mesenteric	approaching Grynfeltt's space in, 192
parietal peritoneum, 39	root, 167–168	duodenal treatment in, 76–77
pylorus, 76 Infectious mononucleosis, splenomegaly	hepatic and splenic flexures, 165-166	hepatic and splenic flexure treatment in, 165
from, 142	ileocecal junction, 168-169	indirect liver techniques in, 99 pyloris treatment in, 75
Inferior cranial relationships, 23–24	induction, 169	transverse compression of common bile
Inflamed liver, 92, 93	Toldt's fascia, 167	duct in, 122
Inflammatory bowel disease, 158	treatment strategy, 169 Joint pain, role of liver in, 88	transverse compression of liver in, 100
Inguinal hernias, abnormal pressures and	Junction zones, 5	for viscoelastic treatment of spleen, 145
development of, 5	Justice, intestines and need for, 171	Lateral recumbent position, psoas stretching
Inguinal lymph nodes, inflammation of, 155	,	in, 55
Inhalation	K	Left cervical/brachial neuralgia, association
gastroesophageal junction in, 43	6.4	with stomach, 71 Left kidney, 181
during general listening, 7 during local listening, 10	Kidney restrictions, 8	coordinated manipulation with spleen, 195
Inhibition, 7–8	in hypertension, 16	emotional relationships
jejunoileum and colon, 162	left kidney tendencies, 27	deep energy, 198
liver, 95	Kidney stones, 181, 184	dominance, 198
pancreas, 136	Kidneys, 173, 175	genetic link, 197
use in Lasègue test, 16	absence of motility in new mothers, 180	imparting of life, 197
Innervation, liver, 82	absence of solid attachments, 21	sexual potential, 197-198
Insomnia, and cecum restrictions, 151	advice to patient, 199 anatomical relationships, 176	violence, 198
Inter-scalene passage, 13, 14	anatomy and physiology, 175–177	mobilizing in spleen treatment, 143 palpation, 18
Intestinal obstruction, 155 Intestinal pathologies	combined direct manipulation, 191	relationship to spleen, 141
clinical signs and early diagnosis of, viii	diagnosis, 186	sexual dysfunction and, 181
mother energies and similarities to right	associated skeletal restrictions, 189	tendency toward restrictions, 27
kidney problems, 198	blood pressure, 189-190	transmission of prenatal energy in, 146
Intestinal prolapse, 152-153	diagnostic manipulation, 188-189	viscoelastic treatment of, 193
Intestines. See also Colon; Jejunoileum	differential diagnosis, 92, 187-188	Left neck pain, and gallbladder problems, 116
distensibility of, 149	digestive symptoms and, 190	Left sacroiliac articulation, restrictions and
Intraabdominal pressure, 43	listening, 187	gastroesophageal junction disorders, 52
Intrathoracic pressure, 43, 44	palpation, 186–187 emotional relationships, 197–198	Left sciatica, and portal hypertension, 97
Intrauterine devices effects on motility of left kidney, 199	external rotation, 179, 187	Leg pain, visceral involvement with, 20 Lesional chains, 3–4
and left renal ptosis, 178	in second degree ptosis, 11	Lesshaft's space, 35
Intravenous pyelography (IVP), determination	importance of treating in children, 26	Leukemia, petechiae in, 142
of renal ptosis by, 179	internal rotation, 180, 187	Life purpose, issues in liver pathology, 103
Intrinsic factor, 60	in third degree ptosis, 11	Lift technique, liver, 96
Ipsilateral relationships, 23	local listening techniques, 11	Lipid infiltration, 86–87

Lipid-soluble vitamins, malabsorption of, 85	pancreas, 134	N
Liver, 79, 81 anatomy and physiology, 81–83	parietal peritoneum, 35–36 Low back pain	
carcinoid metastases to, 159	in children and adolescents, 171, 185	Nausea
combined manipulation in lateral decubitus	differential	after gallbladder manipulation, 124, 125
position, 102	due to renal congestion, 182	with aggravation technique, 51
connection to stomach via lesser omentum,	kidney relationships to, 184-185	in gallbladder problems, 112 Nonicteric hepatitis, 84-85
59	lifestyle recommendations, 28-29	rometere reputation of ob
coordinated manipulation with right kidney,	upon awakening, 182	0
195	Lower abdomen, normal pressures, 5	0
diagnosis, 89 associated skeletal restrictions, 96–98	Lower esophageal sphincter, 43  Lower limb restrictions, 8	Obstructive syndrome, 154
diagnostic manipulation, 95–96	associated with liver, 98	Occiput, role in gynecological problems, 24
evaluation of symptoms, 90-91	relationship to jejunoileum and colon, 164	Oral contraceptives. See also Birth control pills
general listening, 92	in renal ptosis, 189	role in liver pathology, 87
initial exam, 89–90	Lower limbs, listening techniques, 12	Oranges, time of ingestion, 78 Order of treatment, 25
local listening differential diagnosis, 92–95	Lumbar restrictions, and gastroesophageal	Organ mobility, restoring in prolapse, 19
differential diagnosis, 118, 135	junction disorders, 52	Organic illness, progression from functional
emotional relationships, 103	Luteal phase, and gallstone formation, 123 Lymphatic system, white pulp of spleen and,	illness, viii
anger, 104	140	Organs, relationship with emotions, 22
depression, 104	110	Oriental medicine, role of liver in, 88
fear, 104	M	Osteopathic diagnosis, vii
frustration, 104	141	Ovarian function, and gallstone formation, 113, 123
life purpose, 103	Male climacteric, gastroesophageal junction	Ovum, role of serous fluid in transport of, 35
real self, 103	disorders in, 48-49	Ovam, role of serous naturn transport of, 55
relationship with mother, 104 uniqueness of life, 104	Mallory-Weiss syndrome, 49-50	P
indirect manipulation in transverse plane,	Manual thermal evaluation, 18	
101	Maternal relationship, issues in liver pathol-	Pain
induction in gastroesophageal junction	ogy, 104 Mechanical liver, 92 <b>, 93</b>	analysis
disorders, 55	Mechanical restrictions, using Adson-Wright	in appendicitis, 155
inferior surface, 91	test to find, 14	in colon disorders, 157
listening test, 93	Mechanical stresses	liver-related, 90–91 Palpatory skil <b>ls</b>
local differential listening test, 94 pathology, 89	on bladder, 43	acquiring reproducible, 11
associated factors, 87–88	on gastroesophageal junction, 43	gallbladder and bile ducts, 117
cirrhosis, 85–86	Meckel's diverticulum, 154	in kidney diagnosis, 186-187
general clinical signs, 83-84	Medications, glenohumeral periarthritis and,	liver, 91-92
hepatitis, 84-85	97 Maissnar's playus 49, 150	spleen, 143
hepatoma, 87	Meissner's plexus, 49, 150 Melena, 156	Pancreas, 127, 129
lipid infiltration, 86–87	Menopause	anatomy and physiology, 130, 131, 132
miscellaneous clinical signs, 88–89 portal hypertension, 86	gastroesophageal junction disorders and,	attachments, 130 connections to glenohumeral joint, 17
recommendations, 104–105	48-49	diagnosis, 134
right kidney support for weakened, 198	glenohumeral periarthritis in, 97	associated skeletal restrictions, 136
sagittal manipulation in lateral decubitus	Menstruation, sacroiliac fixations prior to, 136	differential, 134-136
position, 101	Mental issues	inhibition, 136
secondary tumors, 87	in hepatitis, 87 role of liver in, 88	listening, 134
transverse compression	Mercier, Pierre, 44	differential di <b>ag</b> nosis <b>, 93,</b> 118, 188 emotional relationships, 1 <b>46</b>
lateral decubitus position, 100 seated position, 100	Mesenteric root, 167	head of, 92, 130
treatment, 98	treatment methods, 167-168	induction techniques, 72
combined technique, 101-102	Mesothelium, 34	migration into thorax, 4
local treatment, 98-101	Metabolic liver, 92, 93	pathology, 132
strate <b>gy</b> , 102–103	Michallet, Jacques-Marie, 27–28	acute pancreatitis, 131-133
viscoelastic treatment, 102	Middle abdomen, normal pressures, 5 Migraines, and gallstones, 113	cancer, 133-134
viscoelastic treatment, 103, 194 Liver restrictions	Mobility	chronic pancreatitis, 133 functional disorders, 134
absence of motility, 11	in gastric disorders, 72	recommendations, 139
in children, 26	importance over organ position, 82	relationship to hepatobiliary system, 129
due to birth control pills, 8	improving in kidneys, 190	secretory canals, 130, 132
in expir, 11	and treatment of gastric prolapse, 71-72	treatment, 137
in inspir, 11	Mobility tests, vii	induction, 138-139
shown by inferior cranial relationships,	Mobilization, of greater omentum, 38	local, 137–138
23–24	Mortality, relationship to pancreas, 146 Mother conflicts, right kidney and, 198	treatment strategy, 139 Pancreatic body, 130, 134
Liver tumors. See Hepatoma Local emotional listening, 23	Mother role, relationship to intestines, 170	manipulating, 137–138
Local induction, 21	Motility tests, vii	Pancreatic carcinoma, 114, 133–134
Local listening, 10–13	gallbladder, 121	Pancreatic duct pressure, 110
combining inhibition points with, 11	greater omentum and parietal peritoneum,	Pancreatic tail, 130
effect of state of organs on, 135	37	Pancreatic tumor, of common bile duct, 114
greater omentum, 35–36	pancreas, 136	Paraesophageal hiatus hernia, 45
jejunoileum and colon, 161–162	Murphy's sign, 90, 119	Parasites, signs in children, 27
kidneys, 187 liver, 92–95	in gallbladder problems, 112 steps in performing, 115	Parent nature, relationships to kidneys, 197 Parietal peritoneum, 6, 14
, >2	steps in performing, 115	rancial peritoneum, o, 14

anatomy, 34–35	antra) gastritis, 65	gastric prolapse in, 63
local listening, 35–36 mechanical problems, 35	bleeding, 61–62 cancer, 67	gastroesophageal junction disorders in, 48 induction of peritoneum-omentum in, 39
treatment, 37–39	chronic gastritis, 65	role in liver pathology, 83
athological areas, thermal differences in, 18	duodenal reflex, 65	Prenatal energy, organs transmitting, 146
athology	functional dyspepsia, 65	Pressures, 4-5
Cruveilhier-Baumgarten syndrome, 50	gastric prolapse, 62–64	gallbladder and bile ducts, 111
gallbladder and bile ducts, 111	general symptoms, 61–62	at gastroesophageal junction, 43
acute pancreatitis, 115–116 biliary cirrhosis, 115	hypertrophic pyloric stenosis, 65–66 stomach pains, 64	jejunoileum and colon, 149–150 on stomach, 59, <b>62</b>
biliary colic and occlusion, 112	ulcer, 66	Progesterone, and gallstone formation, 111
biliary dyskinesia, 116	vomiting, 61	Projectile vomiting, 61
cancer, 116	Patient advice	Prolapses
cholecystitis, 114-115	gallbladder and bile duct, 125	with fixations, 19
gallstones, 112–114	gastroesophageal junction disorders, 56	greater omentum, 34
general symptoms, 111–112	kidneys, 199 stomach and duodenum, 78	jejunoileum and colon, 152–153 stomach, 34
less-common symptoms, 116–117 gastroesophageal junction, 44–45	Patient position	Prone position
cardioesophageal laceration, 49–50	during general listening, 7	difficulties in intestinal prolapse, 153
cardiospasm, 49	for general listening, 8-10	discomfort in gallbladder problems, 116
esophageal cancer, 50	Pelvis, normal pressures, 5	psoas stretching in, 55
esophageal perforation, 50	Peptic esophagitis, 48	Prostate examination, viii
esophageal reflux, 46-49	Percussion, of spleen, 142–143	Protection need for, 170
hiatal hernia, 45–46	Peripheral nerves, 6 Peritoneal attachments, 6	relationship to intestines, 170
subphrenic abscess, 50	Peritoneum, 31, 33	signs of patient need for, 23
jejunoileum and colon, 151, 156 and abdominal observation, 152	diagnosis of restrictions, 35	Pseudo-angina, in gastroesophageal junction
abnormal stool production, 153–154	distensibility test, 36	disorders, 48
anorectal disorders, 159-160	listening, 35–36	Psoas muscles
appendicitis, 155-156	motility test, 37	involvement in gastroesophageal junction disorders, 52-53
associated pathologies and symptoms,	greater omentum, 33–34 mechanical problems, 34	stretching for gastroesophageal junction
160	parietal peritoneum, 34–35	disorders, 55
Carcinoids, 159	treatment, 37–39	use in kidney treatment, 191
Crohn's disease, 158 diverticulosis, 154, 157	induction of peritoneum-omentum, 39	Psychological problems
fistulae and abscesses, 159	Peritonitis, signs of, 156	with absence of liver motility, 11
hemorrhoids, 159–160	Persistent chronic hepatitis, 85	and gallbladder dysfunction, 109, 110 Pyelonephritis, 184
inflammatory bowel disease, 158	Petechiae, in leukemia, 142 Phagocytosis, role of spleen in, 141	Pyloric spasm, effects on gastric mobil-
irritable bowel syndrome, 157-158	Phrenic nerve, 59	ity/motility, 74
Meckel's diverticulum, 154	and glenohumeral periarthritis, 97	Pyloric stenosis, 27, 65
mesenteric arterial insufficiency, 154–155 obstructive syndrome, 154	Phrenocolic ligaments, 34	Pylorus, 5
pain analysis in, 157	mobilization in spleen treatment, 143	anatomic reference marks, <b>75</b>
polyposis, 157	Physician positioning	and biliary manipulation, 123 compression/rotation technique, <b>76</b>
prolapse, 152-153	for duodenal induction, 72 relative to patient, 3, 6	differential diagnosis, 92, 118, 135–136, 188
rectal hemorrhage, 160	Physiology	direct technique, 74-76
restrictions, 151–152	gallbladder and bile ducts, 109–111	improved secretions after visceral
tumors, 158–159	gastroesphageal junction, 43-44	manipulation. 4
ulcerative colitis, 158 kidneys, 177	jejunoileum and colon, 149	induction, 76
associated pathologies and symptoms,	pressures and attachments, 149–150	Pyrosis, 46
185	reflexes and digestion, 150–151 kidneys, 175–177	R
chronic pyelonephritis, 184	liver, 81–83	K
glomerulonephritis, 183-184	pancreas, 130-132	Radiography, confirmatory uses of, 18-19
kidney stones, 184	spleen, 139-140	Real self, issues in liver pathology, 103103
low back pain, 184–185	stomach and duodenum, 59-61	Recoil
renal insufficiency, 182–183 renal ptosis, 177–182	Polycystic kidneys, 199	as diagnostic method, 19–20
liver, 89	Polydipsia, in chronic renal insufficiency, 183 Polyposis, 157	of gallbladder, 122 in gästroesophageal junction disorders,
associated factors, 87-88	Polyuria, in chronic renal insufficiency, 182	51, 54
cirrhosis, 85-86	Portal hypertension, 85, 86	jejunoileum and colon, 162
general clinical signs, 83-84	cautions with direct manipulation in, 98	in liver pathology, 98-99
hepatitis, 84–85	Portal vein, consequences of abnormal	in peritonitis, 156
hepatoma, 87 lipid infiltration, 86–87	pressures, 5	of pylorus, 75
miscellaneous clinical signs, 88–89	Positional pain, in gastric prolapse, 67 Postpartum period	in stomach disorders, 72, 73 for third-degree renal ptosis, 191
portal hypertension, 86	gastric prolapse in, 63	as treatment method, 20
pancreas, 132	gastroesophageal junction disorders in, 48	in treatment of peritoneum, 39
acute pancreatitis, 132-133	Postprandial fatigue, 134	Recommendations
cancer, 133-134	Postural tone, effects of depression, 63	gallbladder and bile duct
chronic pancreatitis, 133	Posture abnormalities, in gastroesophageal	advice to patient, 125
functional disorders, 134	junction disorders, 53	contraindications to treatment, 124–125
spleen, 141–142 splenomegaly, 142	Pregnancy as cause of renal ptosis, 180	gastroesophageal junction disorders, 55–56 jejunoileum and colon, 171–172
stometh and duadenum	as cause of reflar prosis, 100	kidneys 199

Lipid-soluble vitamins, malabsorption of, 85	pancreas, 134	N
Liver, 79, 81	parietal peritoneum, 35-36	
anatomy and physiology, 81–83 carcinoid metastases to, 159	Low back pain	Nausea
combined manipulation in lateral decubitus	in children and adolescents, 171, 185 differential diagnosis, 15	after gallbladder manipulation, 124, 125
position, 102	due to renal congestion, 182	with aggravation technique, 51
connection to stomach via lesser omentum,	kidney relationships to, 184–185	in gallbladder problems, 112
59	lifestyle recommendations, 28-29	Nonicteric hepatitis, 84–85
coordinated manipulation with right kidney,	upon awakening, 182	0
195	Lower abdomen, normal pressures, 5	O
diagnosis, 89	Lower esophageal sphincter, 43	Obstructive syndrome, 154
associated skeletal restrictions, 96–98 diagnostic manipulation, 95–96	Lower limb restrictions, 8	Occiput, role in gynecological problems, 24
evaluation of symptoms, 90–91	associated with liver, 98 relationship to jejunoileum and colon, 164	Oral contraceptives. See also Birth control pill
general listening, 92	in renal ptosis, 189	role in liver pathology, 87
initial exam, 89-90	Lower limbs, listening techniques, 12	Oranges, time of ingestion, 78
local listening differential diagnosis,	Lumbar restrictions, and gastroesophageal	Order of treatment, 25 Organ mobility, restoring in prolapse, 19
92–95	junction disorders, 52	Organic illness, progression from functional
differential diagnosis, 118, 135 emotional relationships, 103	Luteal phase, and gallstone formation, 123	illness, viii
anger, 104	Lymphatic system, white pulp of spleen and, 140	Organs, relationship with emotions, 22
depression, 104	140	Oriental medicine, role of liver in, 88
fear, 104	M	Osteopathic diagnosis, vii
frustration, 104	141	Ovarian function, and gallstone formation,
life purpose, 103	Male climacteric, gastroesophageal junction	113, 123 Ovum, role of serous fluid in transport of, 35
real self, 103	disorders in, 48-49	Ovam, tole of scrous hald in transport of, 55
relationship with mother, 104 uniqueness of life, 104	Mallory-Weiss syndrome, 49-50	P
indirect manipulation in transverse plane,	Manual thermal evaluation, 18	•
101	Maternal relationship, issues in liver pathol-	Pain
induction in gastroesophageal junction	ogy, 104 Mechanical liver, 92, <b>93</b>	analysis
disorders, 55	Mechanical restrictions, using Adson-Wright	in appendicitis, 155
inferior surface, 91	test to find, 14	in colon disorders, 157
listening test, 93 local differential listening test, 94	Mechanical stresses	liver-related, 90–91 Palpatory skills
pathology, 89	on bladder, 43	acquiring reproducible, 11
associated factors, 87–88	on gastroesophageal junction, 43	gallbladder and bile ducts, 117
cirrhosis, 85-86	Meckel's diverticulum, 154	in kidney diagnosis, 186–187
general clinical signs, 83-84	Medications, glenohumeral periarthritis and, 97	liver, 91–92
hepatitis, 84–85	Meissner's plexus, 49, 150	spleen, 143
hepatoma, 87 lipid infiltration, 86–87	Melena, 156	Pancreas, 127, 129 anatomy and physiology, 130. <b>131</b> , 132
miscellaneous clinical signs, 88–89	Menopause	attachments, 130
portal hypertension, 86	gastroesophageal junction disorders and,	connections to glenohumeral joint, 17
recommendations, 104-105	48-49	diagnosis, 134
right kidney support for weakened, 198	glenohumeral periarthritis in, 97 Menstruation, sacroiliae fixations prior to, 136	associated skeletal restrictions, 136
sagittal manipulation in lateral decubitus	Mental issues	differential, 134–136
position, <b>101</b> secondary tumors, 87	in hepatitis, 87	inhibition, 136 listening, 134
transverse compression	role of liver in, 88	differential diagnosis, 93, 118, 188
lateral decubitus position, 100	Mercier, Pierre, 44	emotional relationships, 146
seated position, 100	Mesenteric root, 167	head of, 92, 130
treatment, 98	treatment methods, 167–168	induction techniques, 72
combined technique, 101–102	Mesothelium, 34 Metabolic liver, 92, <b>93</b>	migration into thorax, 4
local treatment, 98–101 strategy, 102–103	Michallet, Jacques-Marie, 27–28	pathology, 132 acute pancreatitis, 131–133
viscoelastic treatment, 102	Middle abdomen, normal pressures, 5	cancer, 133–134
viscoelastic treatment, 103, 194	Migraines, and gallstones, 113	chronic pancreatitis, 133
Liver restrictions	Mobility	functional disorders, 134
absence of motility, 11	in gastric disorders, 72	recommendations, 139
in children, 26	importance over organ position, 82	relationship to hepatobiliary system, 129
due to birth control pills, 8	improving in kidneys, 190 and treatment of gastric prolapse, 71–72	secretory canals, 130, 132 treatment, 137
in expir, 11 in inspir, 11	Mobility tests, vii	induction, 138–139
shown by inferior cranial relationships,	Mobilization, of greater omentum, 38	local, 137–138
23-24	Mortality, relationship to pancreas, 146	treatment strategy, 139
Liver tumors. See Hepatoma	Mother conflicts, right kidney and, 198	Pancreatic body, 130, 134
Local emotional listening, 23	Mother role, relationship to intestines, 170	manipulating, 137–138
Local induction, 21	Motility tests, vii	Pancreatic carcinoma, 114, 133–134
Local listening, 10–13 combining inhibition points with, 11	gallbladder, 121 greater omentum and parietal peritoneum,	Pancreatic duct pressure, 110 Pancreatic tail, 130
effect of state of organs on, 135	37	Pancreatic tumor, of common bile duct, 114
greater omentum, 35–36	pancreas, 136	Paraesophageal hiatus hernia, 45
jejunoileum and colon, 161-162	Murphy's sign, 90, 119	Parasites, signs in children, 27
kidneys, 187	in gallbladder problems, 112	Parent nature, relationships to kidneys, 197
liver, 92–95	steps in performing, 115	Parietal peritoneum, 6, 14

anatomy, 34-35	antral gastritis, 65	gastric prolapse in, 63
local listening, 35–36	bleeding, 61–62	gastroesophageal junction disorders in, 48
mechanical problems, 35	cancer, 67	induction of peritoneum-omentum in, 39
treatment, 37–39	chronic gastritis, 65	role in liver pathology, 83
Pathological areas, thermal differences in, 18	duodenal reflex, 65	Prenatal energy, organs transmitting, 146 Pressures, 4–5
Pathology Consilhing Research to and to a 50	functional dyspepsia, 65 gastric prolapse, 62–64	gallbladder and bile ducts, 111
Cruveilhier-Baumgarten syndrome, 50	gastric prolapse, 62–64 general symptoms, 61–62	at gastroesophageal junction, 43
gallbladder and bile ducts, 111 acute pancreatitis, 115–116	hypertrophic pyloric stenosis, 65–66	jejunoileum and colon, 149–150
biliary cirrhosis, 115	stomach pains, 64	on stomach, 59, <b>62</b>
biliary colic and occlusion, 112	ulcer, 66	Progesterone, and gallstone formation, 111
biliary dyskinesia, 116	vomiting, 61	Projectile vomiting, 61
cancer, 116	Patient advice	Prolapses
cholecystitis, 114–115	gallbladder and bile duct, 125	with fixations, 19
gallstones, 112–114	gastroesophageal junction disorders, 56	greater omentum, 34
general symptoms, 111-112	kidneys, 199	jejunoileum and colon, 152-153
less-common symptoms, 116–117	stomach and duodenum, 78	stomach, 34
gastroesophageal junction, 44-45	Patient position	Prone position
cardioesophageal laceration, 49-50	during general listening, 7	difficulties in intestinal prolapse, 153
cardiospasm, 49	for general listening, 8-10	discomfort in gallbladder problems, 116
esophageal cancer, 50	Pelvis, normal pressures, 5	psoas stretching in, 55
esophageal perforation, 50	Peptic esophagitis, 48	Prostate examination, viii
esophageal reflux, 46-49	Percussion, of spleen, 142–143	Protection
hiatal hernia, 45-46	Peripheral nerves, 6	need for, 170
subphrenic abscess, 50	Peritoneal attachments, 6	relationship to intestines, 170
jejunoileum and colon, 151, 156	Peritoneum, 31, 33	signs of patient need for, 23
and abdominal observation, 152	diagnosis of restrictions, 35	Pseudo-angina, in gastroesophageal junction
abnormal stool production, 153-154	distensibility test, 36	disorders, 48 Psoas muscles
anorectal disorders, 159-160	listening, 35–36	
appendicitis, 155-156	motility test, 37	involvement in gastroesophageal junction disorders, 52–53
associated pathologies and symptoms,	greater omentum, 33–34	stretching for gastroesophageal junction
160	mechanical problems, 34 parietal peritoneum, 34-35	disorders, 55
carcinoids, 159	treatment, 37–39	use in kidney treatment, 191
Crohn's disease, 158	induction of peritoneum-omentum, 39	Psychological problems
diverticulosis, 154, 157	Peritonitis, signs of, 156	with absence of liver motility, 11
fistulae and abscesses, 159	Persistent chronic hepatitis, 85	and gallbladder dysfunction, 109, 110
hemorrhoids, 159-160	Petechiae, in leukemia, 142	Pyelonephritis, 184
inflammatory bowel disease, 158	Phagocytosis, role of spleen in, 141	Pyloric spasm, effects on gastric mobil-
irritable bowel syndrome, 157-158	Phrenic nerve, 59	ity/motility, 74
Meckel's diverticulum, 154	and glenohumeral periarthritis, 97	Pyloric stenosis, 27, 65
mesenteric arterial insufficiency, 154–155	Phrenocolic ligaments, 34	Pylorus, 5
obstructive syndrome, 154	mobilization in spleen treatment, 143	anatomic reference marks, 75
pain analysis in, 157	Physician positioning	and biliary manipulation, 123
polyposis, 157	for duodenal induction, 72	compression/rotation technique, 76
prolapse, 152–153	relative to patient, 3, 6	differential diagnosis, 92, 118, 135-136, 18
rectal hemorrhage, 160	Physiology	direct technique, 74-76
restrictions, 151–152	gallbladder and bile ducts, 109-111	improved secretions after visceral
tumors, 158–159 ulcerative colitis, 158	gastroesphageal junction, 43-44	manipulation, 4
kidneys, 177	jejunoileum and colon, 149	induction, 76
associated pathologies and symptoms,	pressures and attachments, 149-150	Pyrosis, 46
185	reflexes and digestion, 150-151	D
chronic pyelonephritis, 184	kidneys, 175–177	R
glomerulonephritis, 183–184	liver, 81–83	B. II
kidney stones, 184	pancreas, 130–132	Radiography, confirmatory uses of, 18–19
low back pain, 184–185	spleen, 139–140	Real self, issues in liver pathology, 103103
renal insufficiency, 182–183	stomach and duodenum, 59–61	Recoil
renal ptosis, 177–182	Polycystic kidneys, 199	as diagnostic method, 19–20
liver, 89	Polydipsia, in chronic renal insufficiency, 183 Polyposis, 157	of gallbladder, 122 in gastroesophageal junction disorders,
associated factors, 87-88	Polyuria, in chronic renal insufficiency, 182	51, 54
cirrhosis, 85–86	Portal hypertension, 85, 86	jejunoileum and colon, 162
general clinical signs, 83-84	cautions with direct manipulation in, 98	in liver pathology, 98–99
hepatitis, 84-85	Portal vein, consequences of abnormal	in peritonitis, 156
hepatoma, 87	pressures, 5	of pylorus, 75
lipid infiltration, 86-87	Positional pain, in gastric prolapse, 67	in stomach disorders, 72, 73
miscellaneous clinical signs, 88-89	Postpartum period	for third-degree renal ptosis, 191
portal hypertension, 86	gastric prolapse in, 63	as treatment method, 20
pancreas, 132	gastroesophageal junction disorders in, 48	in treatment of peritoneum, 39
acute pancreatitis, 132-133	Postprandial fatigue, 134	Recommendations
cancer, 133-134	Postural tone, effects of depression, 63	gallbladder and bile duct
chronic pancreatitis, 133	Posture abnormalities, in gastroesophageal	advice to patient, 125
functional disorders, 134	junction disorders, 53	contraindications to treatment, 124-125
spleen, 141-142	Pregnancy	gastroesophageal junction disorders, 55-56
splenomegaly, 142	as cause of renal ptosis, 180	jejunoileum and colon, 171–172
stomach and duodenum	esophageal reflux in, 47	kidneys, 199

liver, 104-105	Right renal colic, 91	Sigmoid colon, anatomy and physiology, 150
pancreas, 139	Right sciatica, causes of, 98	Sigmoid mesocolon
stomach and duodenum, 77-78	Rommeveaux, Louis, 14	direct stretching, 169
Rectal area, as sphincter-like junction, 5		treatment methods, 169
Rectal exam, 162-163	5	Skeletal restrictions
Rectal hemorrhage, 160		association with gallbladder and bile ducts,
Rectal route	Sacro-coccygeal joint, rectal manipulation	119-120
cervical manipulation via, viii	of, viii	association with liver, 96
sacro-coccygeal joint manipulation via, viii	Sacrococcygeal articulation, restrictions of, 25	cervical vertebrae, 96
Rectosigmoid, local listening, 162	Sacroiliac joint	diaphragm, 97
Rectosigmoid cancers, role of osteopaths in	avoiding manipulation prior to menstrua-	glenohumeral periarthritis, 96–97
detection of, 171	tion, 124	jejunoileum and colon, 163
Rectum, anatomy and physiology, 150	premenstrual fixations, 136	back pain, 163
Rectus abdominis muscle, use in diagnosis of	restrictions in intestinal dysfunction, 163	feet, 164
omentum restrictions, 35	restrictions in pancreatic dysfunction, 136	glenohumeral articulation, 164–165
Red blood cell formation, HCl and intrinsic	Sagittal plane, indirect liver techniques in,	lower limbs, 164
factor role in, 60	99, 101	sciatica, 163–164
Reflexogenic zones, 5-6 jejunoileum and colon, 150-151	Scalp hypersensitivity, and gallbladder	kidney related, 189
Reflux mechanisms, 46–47	problems, 116	lower limbs, 98 pancreas, 136
Regurgitation, 46, 48	Scars	sciatica, 97–98
Relief technique	and liver adhesions, 83	thorax, 96
for gastroesophageal junction disorders, 52	locating on fully dressed patients, 11	Skin problems, role of liver in, 88
liver, 95–96	Schistosomiasis, role in liver cirrhosis, 85	Skull, normal pressures, 5
for right kidney, 188	Sciatica	Sleep disorders, in gallbladder problems, 116
Renal calculi, landmarks for locating, 196	after manipulation of lumbar restrictions,	Sliding hiatus hernia, 45
Renal insufficiency	172	Small intestine, 149. See also Jejunoileum
acute, 182–183	in renal ptosis, 182	effects of peritoneal lesions on, 37
chronic, 183	restrictions associated with liver, 97–98	hernias of, 34
Renallithiasis, 184	and skeletal restrictions of jejunoileum and	induction, 170
Renal ptosis, 16, 28, 94-95, 177	colon, 163–164	prolapse with retroverted uterus, 152
causes and relationships, 177-179	test for, 16	Smells, hypersensitivity to, 134
degrees of, 179-180	Seated position	Soft tissue fibrosis, and asymmetrical blood
first degree, 179	aggravation technique for gastroesophageal junction disorders, 51	pressure, 15
left vs. right kidney, 180–181	in cardiac induction, 55	Somato-emotional techniques, 22
in pregnancy and childbirth, 180	for general listening, 7	Sore throats, in children, 27
radiological view, 19	for hepatic manipulation, 91	Sotto-Hall test, 13
second degree, 179	for hepatic recoil, 53	Spasms
symptoms, 181–182	for palpation of spleen, 143	relaxing with recoil treatment, 20
third degree, 179–180	peritoneum-omentum distensibility test, 36	relief by manipulation of junction zones, 5
three degrees of, 179	recoil technique for stomach, 73	Sphincter-like functions
Renal restrictions, with thirst on awakening,	stretching of peritoneum-omentum in, 38	duodenojejunal flexure, 167–168
20	transverse compression of liver in, 100	of gastroesophageal junction, 43, 46
Reproductive kidney, 181	Second-degree renal ptosis, 179	hormonal inhibition in pregnancy, 47
left kidney as, 199	palpatory diagnosis of, 186	of pylorus, 60
Reproductive organs, local listening, 162 Restrictions	skeletal restrictions in, 189	reduction with acquired thoracic kyphosis,
	treatment, 190	48 Sphingtor of Oddi 5, 72, 02, 116, 110
associations with gastroesophageal junction disorders, 52–53	Secretin, 110	Sphincter of Oddi, 5, 72, 92, 116, 119 as critical <b>zone</b> , 6
as beginning of lesional chains, 3	Secretions, 5	differential diagnosis, 118, 187–188
costovertebral articulations of stomach, 60	effects of abnormal pressures on, 5	increasing coordination with gallbladder,
defined, 3	Secretory canals	123
delayed effect of freeing, 28	freeing restrictions of pancreatic, 139	manipulating in pancreatic disorders, 137
diagnosis, greater omentum and parietal	frequency of treatment, 26	and pancreas, 137
peritoneum, 35-37	pancreas, 129, 130, 131, 132	relationship to gallbladder, 111
diagnostic angle, 7	stretching and improved secretions of, 4	treatment of, 77
due to hepatitis, 87	See-saw technique	Sphincter zones, 5
exposing via diaphragmatic movement, 20	with ileocecal junction, 169	Spleen, 127, 129
jejunoileum and colon, 151–152	in pancreatic manipulation, 138, 139	anatomy and physiology, 139-140
release of, gallbladder and bile ducts, 120	Sensory nerves, 6	anatomic relationships, 140-141
Retrocecal appendicitis, 155	affecting parietal peritoneum, 36	functions, 141
Right kidney, 180	Serious illness	coordinated manipulation with left kidney,
coordinated manipulation with liver, 195	behind insignificant clinical indications, vii	195
differential diagnosis from pancreas, 136	gastroesophageal junction disorders red	emotional relationships, 146
emotional relationships	flags, 55–56	examination, 142
fear/existential anxiety, 198	left kidney and ability to resist, 198	palpation, 143
lack of identity, 198	responsibility to diagnose early, viii	percussion, 142–143
mother conflicts, 198	signs in stomach disorders, 77–78 Sexual dysfunction, left kidney and, 181	indirect manipulation of, 139
support for weakened liver, 198 fixation to hepatic flexure, 175	Sexual potential, left kidney and, 197–198	location, 140
	Sexually transmitted diseases, 90	pathology, 141–142
local differential listening test, <b>94.</b> 161 palpation, <b>186</b>	Shock, repercussions to left kidney, 181	splenomegaly, 142 posterolateral view, 141
stretching in pancreatic disorders, 137	Shock absorption	projection on posterior chest wall, <b>140</b>
tendency to prolapse, 27	by gastroesophageal junction, 43	treatment, 143
viscoelastic treatment of	by greater omentum, 33	viscoelastic, 143, 146
first technique, 193	Sideways movement, in general emotional	viscoelastic treatment, 144, 145
second technique, 194	listening, 23	white and red pulp functions, 140
	U.	

Splenic dullness, 142-143	for duodenojejunal flexure treatment,	direct technique, 54
Splenic flexure, 149	167–168	liver induction, 55
direct manipulation, lateral decubitus	for emotional induction, 23	recoil, 54
position, 166	liver palpation in, 82	greater omentum, 37–39
local listening, 162	in stomach diagnosis, 67	induction, 21
migration into thorax, 44	for viscoelastic treatment of kidneys, 192	general, 21–22
parasites and tenderness in children, 27	viscoclastic treatment of liver in, 102	local, 21
treatment of, 165	for viscoelastic treatment of spleen, 143	jejunoileum and colon, 165
frontal plane, 165-166	Surgical adhesions	duodenojejunal flexure and mesenteric
sagittal plane, 166	effects on esophageal hiatus, 48	root, 167–168
transverse plane, 166	and gastroesophageal junction disorders, 49	hepatic and splenic flexures, 165–166
Splenomegaly, 104, 139	in peritoneum, 35	ileocecal junction, 168–169
with adenopathy, 142	Symptoms	induction of jejunoileum, 169
	distant locations of, 4	signioid mesocolon, 169
malignant origin, 142	esophageal reflux, 47–48	Toldt's fascia, 167
mechanical origin, 142	1 0	
in pancreatic cancer, 133	of gastric prolapse, 63	treatment strategy, 169
Stability, need for and relationship to	hepatitis, 84–85	kidneys, 190–191
intestines, 171	as long-term results of loss of elasticity, 3	combined direct technique, 191
Standing position	of serious latent illness, viii	general release technique, 191–192
for general emotional listening, 22-23	_	and kidney interactions, 196
tor general listening, 7	T	posterior approach, 192
Stomach, 57, 59		ureteral calculi, 196–197
anatomy and physiology, 59-61	T4 restriction	viscoelastic treatment, 192–195
diagnosis	after cutting of umbilical cord, 26	liver
associated skeletal restrictions, 70	and gastroesophageal junction disorders, 53	combined technique, 101-102
diagnostic manipulation, 69-70	Thermal evaluation, 18	indirect techniques, 99-101
local differential diagnosis, 67-69	Thighs	induction, 102
miscellaneous considerations, 70-71	discomfort in renal ptosis, 182	local treatment, 98-101
emotional relationships, 78	hypersensitivity in renal ptosis, 180	recoil, 98-99
interdependence with gallbladder, 125		treatment strategy, 102-103
lesser curvature induction, 72	numbness in chronic colon problems, 164	viscoelastic treatment, 102
local differential diagnosis, 68	Third-degree renal ptosis, 179–180	pancreas, 137
	ectopic right kidney in, 196	induction, 138–139
migration towards esophagus, 44	lack of skeletal restrictions in, 189	local, 137–138
mobilizing in spleen treatment, 143	palpatory diagnosis of, 186	
pains, 64	skeletal restrictions in, 189	treatment strategy, 139
pathology	treatment, 190	parietal peritoneum, 37–39
chronic gastritis, 65	uselessness of relief technique in, 188	pylorus
functional dyspepsia, 65	Thoracic outlet, restrictions, 14	direct technique, 74–76
gastric prolapse, 62-64	Thoracic restrictions, and gastroesophageal	induction, 76
general symptoms, 61-62	junction disorders, 52	recoil, 20–21
hypertrophic pyloric stenosis, 65-66	Thorax	spleen, 143
stomach pains, 64	normal pressures, 5	viscoelastic treatment, 143-146
ulcers, 66-67	restrictions associated with liver, 96	stomach and duodenum, 76–77
patient advice, 78	Thymus, induction in children with sore	direct frontal techniques, 72-74
prolapse of, 34	throats, 27	gastric prolapse, 71-72
recommendations, 77-78	Tight clothing, avoiding in stomach disorders,	indications, 71
relation to gallbladder, 77	78	induction, 72, 77
treatment	Tissue memory, example of T4 restriction at	local treatment, 71-72
direct frontal techniques, 72–74	birth, 26	mobilization, 72
indications, 72	Toldt's fascia	recoil, 72
		sphincter of Oddi, 77
induction, 72	fibrosis of, 151	Treatment strategy, 25–26
local treatment, 71–72	indications for manipulation of, 162	for children, 26–27
Stool discoloration, in insufficient biliary	treatment of, 167	
excretion, 90	Toxic substances, role in liver pathology, 83	gallbladder and bile ducts, 122–123
Stool production	Transverse colon, 81, 149	and Jacques-Marie Michallet's research,
abnormal, 153	anatomy and physiology, 149-150	27-28
constipation, 154	Transverse mesocolon, 138	jejunoileum and colon, 169
diarrhea, 153-154	manipulating in pancreatic disorders, 138	kidneys, 19
Stress	mobilization in spleen treatment, 143	liver pathology, 102–103
and gallbladder, 124	Transverse plane, indirect liver manipulation	pancreas, 139
ileocecal junction reactions to, 168	in, 101	recommendations and contraindications,
somatization at critical zones, 6	Transverse process restrictions, 15	28–29
Stretching	Traube's semilunar space, 60	Triangular ligament, 77
of common bile duct, 120-121	Trauma, and gastric prolapse, 63	Trigger zone, Grynfeltt's space as, 192
of critical zones, 6	Travel, role of gallbladder in, 124	Tumors, intestinal, 158-159
effects on excretory canals, 4	Treatment methods, 20	Type A blood, gastric cancer and, 67
of hepatic flexure, 166	gallbladder and bile duct, 120	
peritoneum-greater omentum, 37, 38	direct technique, 122	U
of vagus nerve, 53	evacuation of gallbladder, 120	O
Subclavian artery, compression of, 13		Ulcer, 66–67
	general induction, 121–122	
Subphrenic abscess, 50	recoil, 122	confusion with gastric tumors, 77–78
Sugar	release of restrictions, 120	differential diagnosis, 90, 112
avoiding on empty stomach, 78	stretching of common bile duct, 120–121	relationship of gallbladder problems to, 109
time of ingestion, 139	treatment strategy, 122–124	Ulcerative colitis, 158
Sulfites, hypersensitivity to, 104	gastroesophageal junction disorders, 54	Unbearable situations, relationship to
Supine position	cardia induction, 55	pancreas, 146

### INDEX

Unequal blood pressure, 15-16 Unfolding hiatus hernia, 45 Uniqueness of life, issues in liver pathology, 104 Upledger, John, 22 Upperabdomen, normal pressures, 5 Upper esophageal sphincter, 5 Ureter beneficial effects of stretching, 4 differential diagnosis, 188 narrow points, 196, 197 Ureteral calculi, treatment, 196 Urine color, with lower back pain in children, 171 Urogenital system, left sciatica and, 97-98 Uterine retroversion and intestinal prolapse, 152 and renal ptosis, 178 role in gastric prolapse, 63 Uterine tubes, improved secretions after visceral manipulation, 4



Vagus nerve, 16
appendix innervation by, 155
gallstone development after vagotomy, 113
and gastroesophageal junction, 44
Vascular functions
greater omentum, 33
of liver, 81
role of liver in, 88
Vertebral manipulation, order in treatment, 25
Vertebral restrictions, pancreas associations, 136
Violence, left kidney and, 198
Visceral manipulation
effects continuing over time, 26
ultrasound studies of kidney, 27
visualizing effects with fluoroscopy, 4

as cause of asymmetrical blood pressure, 16 using Adson-Wright test to find, 14

Visceral restrictions

W

Warm drinks, in kidney pathologies, 199 Wilson's disease, 85 Worries, and gallbladder, 124

Visceral viscoelasticity, techniques for, 24-25

Viscoelastic treatment

first technique, 192

liver-kidney unit, 194

in liver pathology, 102

second technique, 193, 194

as delayed elasticity of organs, 24

in stomach/duodenum disorders, 61

techniques for visceral, 24-25

kidneys, 192

of liver, 103

Viscoelasticity

morning, 90

Vomiting